Axial (+3) Image



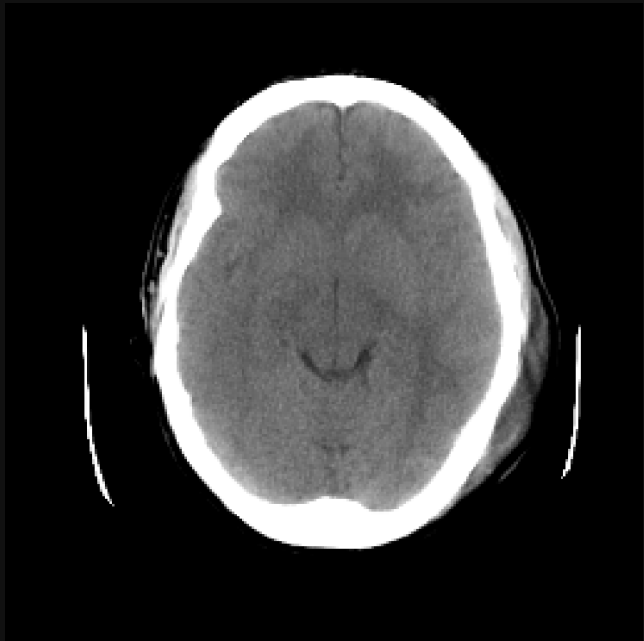

Axial (+3) Ground Truth



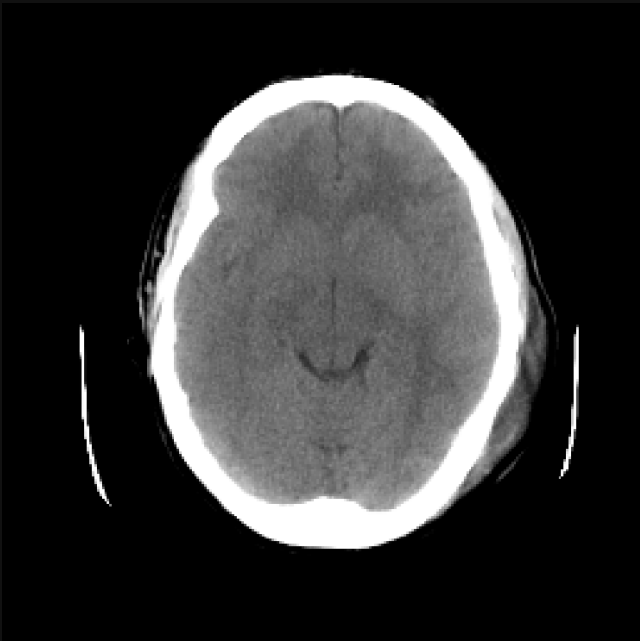

Axial (+3) Eval Composite



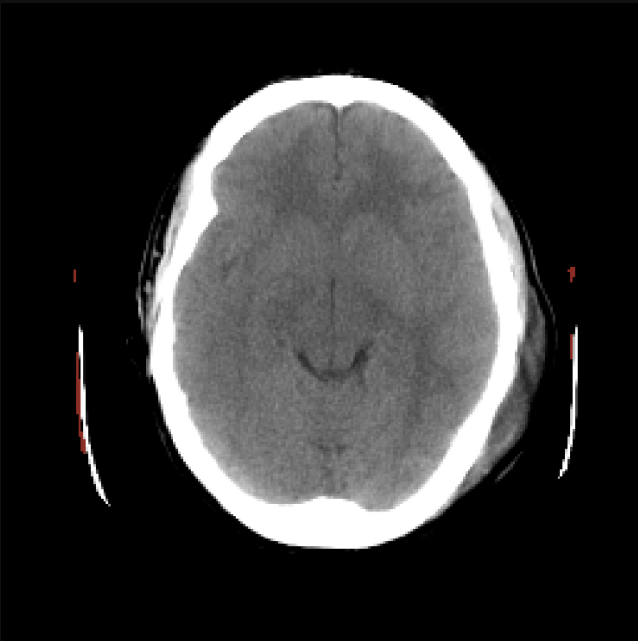

Patient: BHSD_0031
Dice: 0.0000 | IoU: 0.0000
Prec: 0.0000 | Rec: 0.0000 | Spec: 0.9997
TP:0 FP:1461 FN:107 TN:4192736

GT Vol: 0.51 mL | Pred Vol: 6.97 mL
RVD: +1265.4%
HD95: 172.30 mm | ASSD: 122.04 mm

Lesions GT/Pred: 2/9
Lesion Sens/Prec: 0.00/0.00

Optimal Thresh: 0.30 (Dice 0.0000)

Diagnosis:
No lesion detected. A small lesion (GT volume 0.51 mL) — low Dice here is partly a size-effect artifact, not purely a model failure. Multi-focal case: missed 2 of 2 distinct hemorrhage foci entirely, despite decent voxel-level overlap on the detected ones. Boundary distance is large (HD95=172.3mm) indicating localized regions of substantial disagreement even where bulk overlap looks fine.

Axial (Center) Image



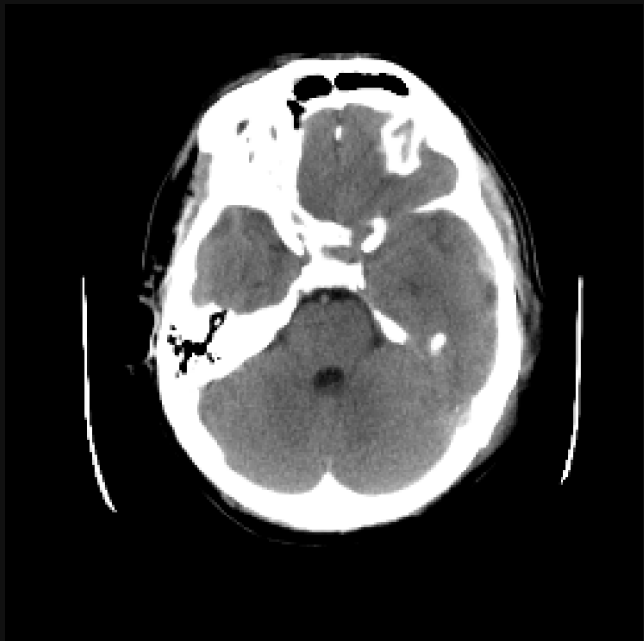

Axial (Center) Ground Truth



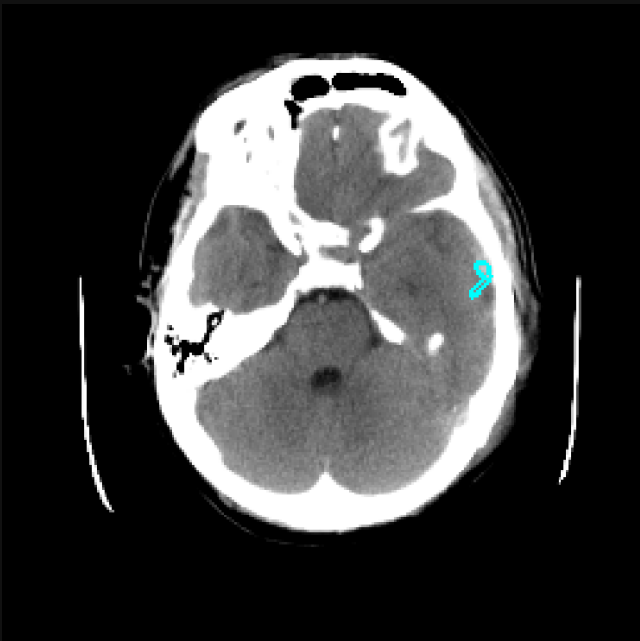

Axial (Center) Eval Composite



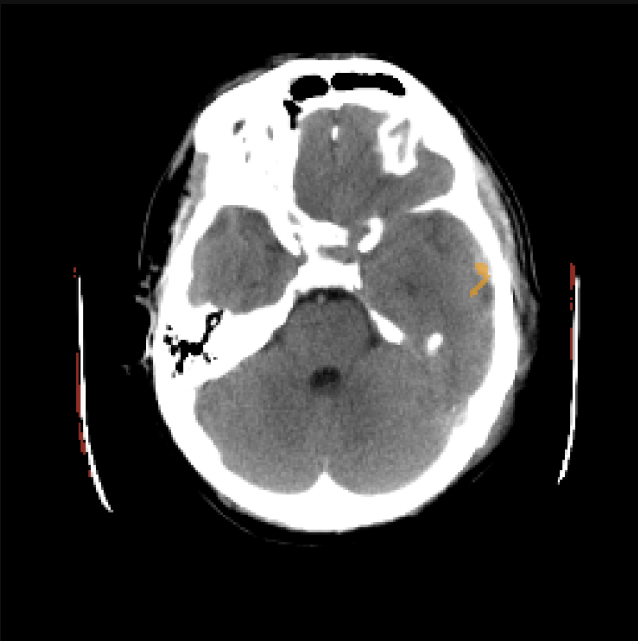

Axial (-3) Image



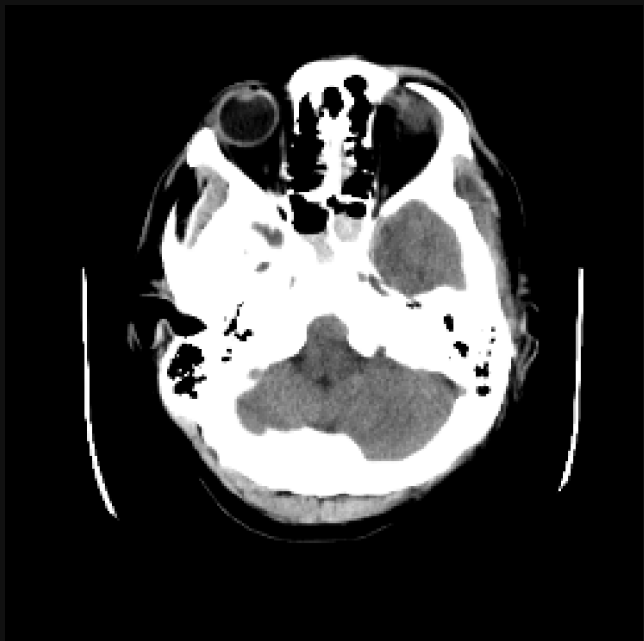

Axial (-3) Ground Truth



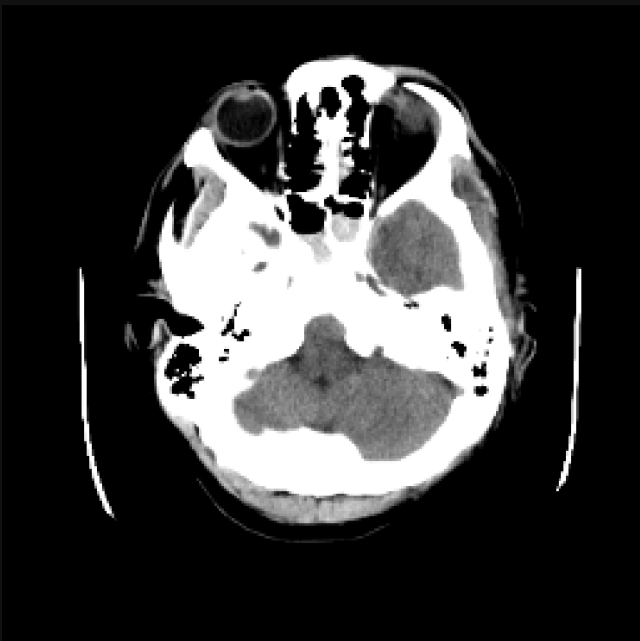

Axial (-3) Eval Composite

