Axial (+3) Image



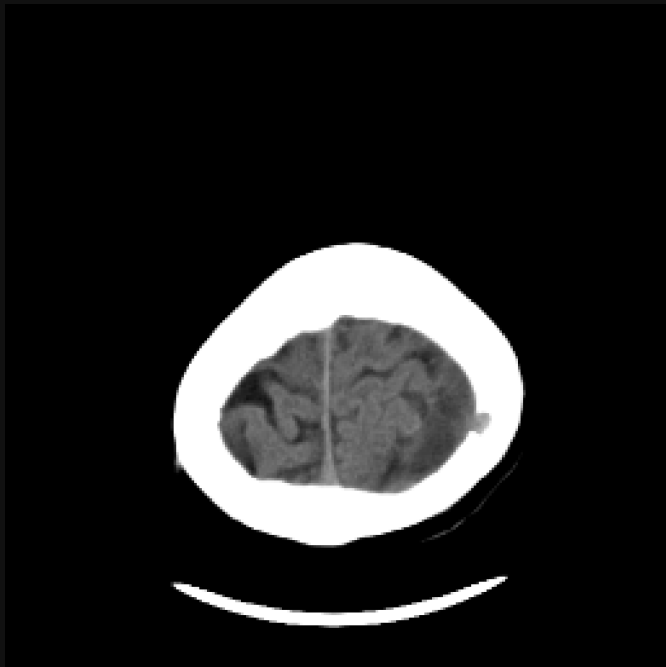

Axial (+3) Ground Truth



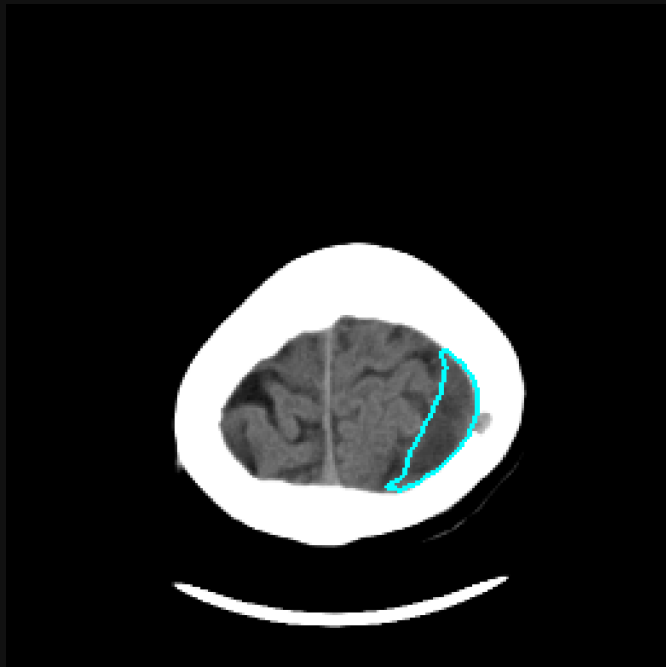

Axial (+3) Eval Composite



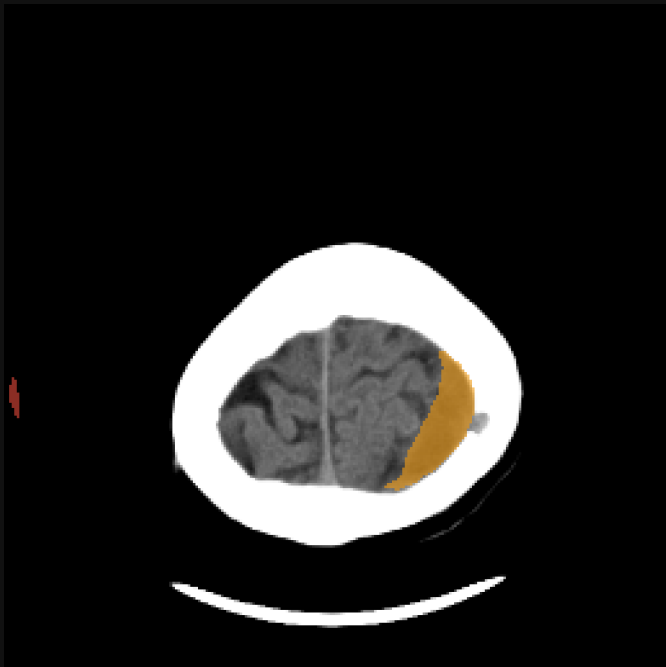

Patient: BHSD_0032
Dice: 0.0000 | IoU: 0.0000
Prec: 0.0000 | Rec: 0.0000 | Spec: 0.9997
TP:0 FP:1361 FN:17789 TN:4175154

GT Vol: 84.82 mL | Pred Vol: 6.49 mL
RVD: -92.3%
HD95: 180.99 mm | ASSD: 146.98 mm

Lesions GT/Pred: 1/4
Lesion Sens/Prec: 0.00/0.00

Optimal Thresh: 0.30 (Dice 0.0000)

Diagnosis:
Severe under-segmentation; missed significant hemorrhage volume.
Boundary distance is large (HD95=181.0mm), indicating localized regions of poor boundary agreement even where bulk overlap looks fine.

Legend:
Green: True Positive
Blue: False Positive
Blue: False Negative
Red: Ground Truth

Axial (Center) Image



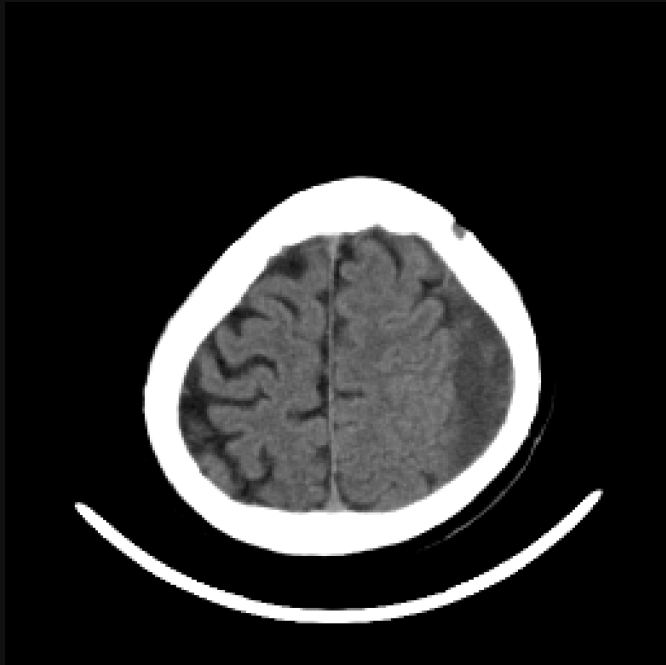

Axial (Center) Ground Truth



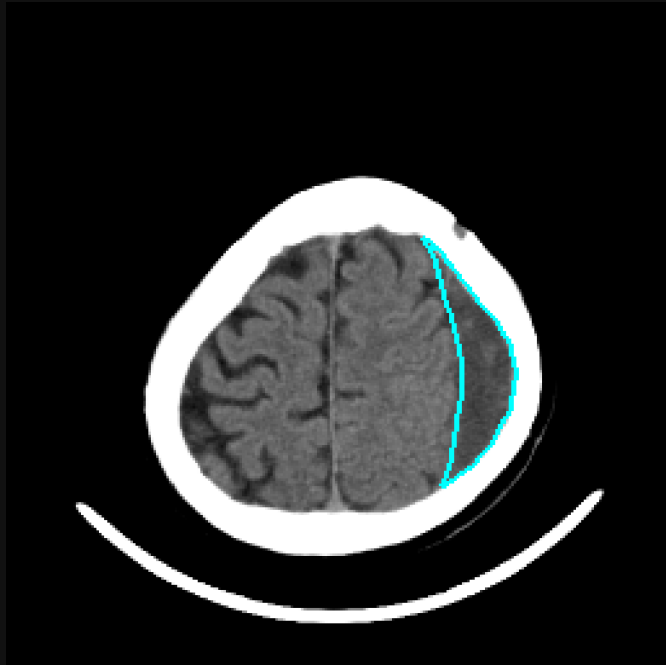

Axial (Center) Eval Composite



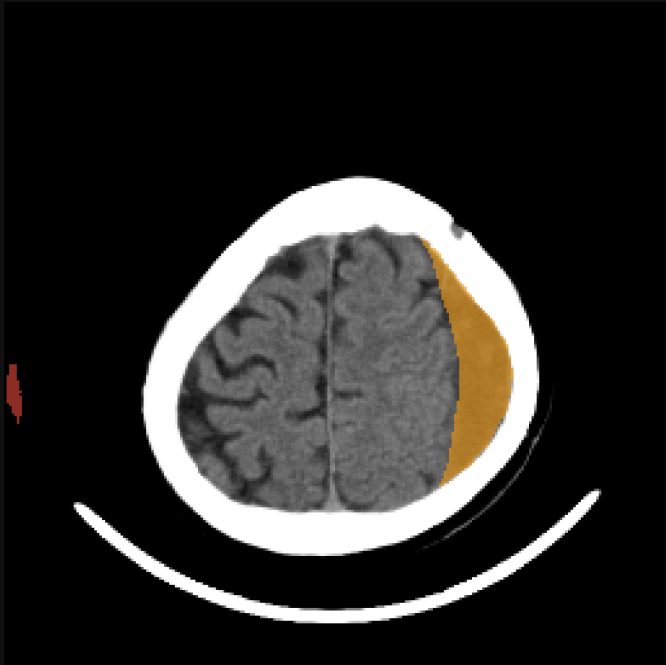

Axial (-3) Image



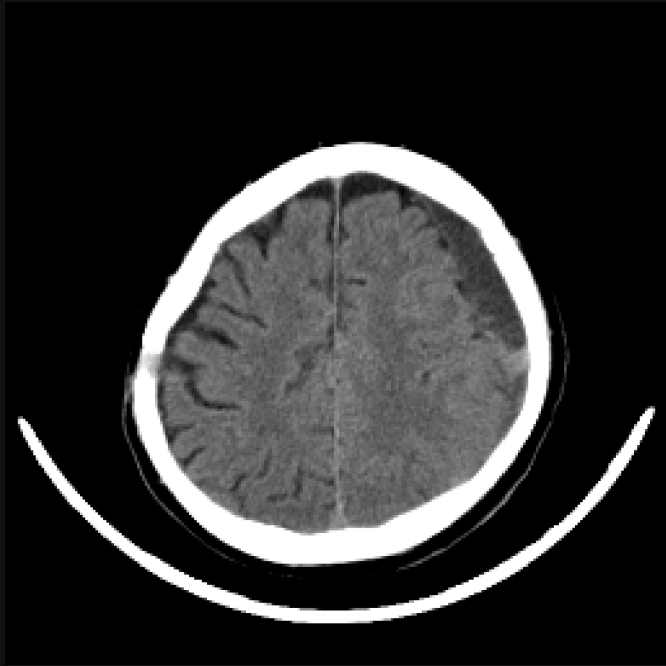

Axial (-3) Ground Truth



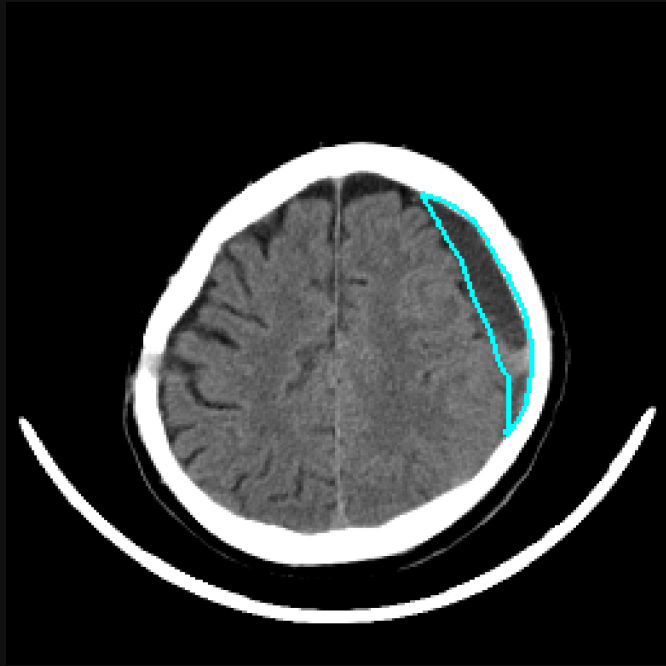

Axial (-3) Eval Composite

