Axial (+3) Image



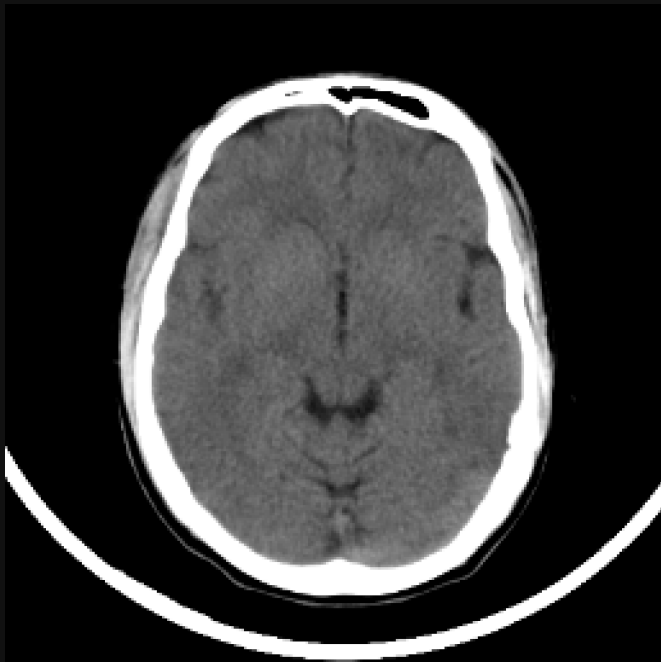

Axial (+3) Ground Truth



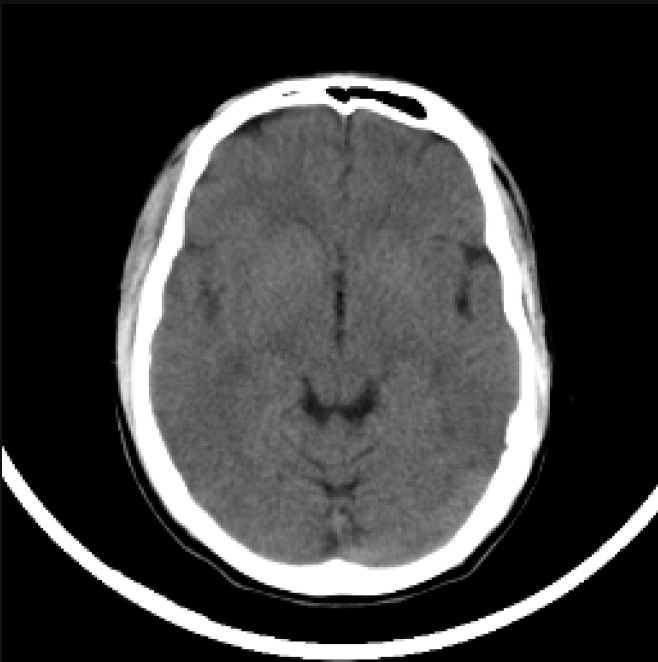

Axial (+3) Eval Composite



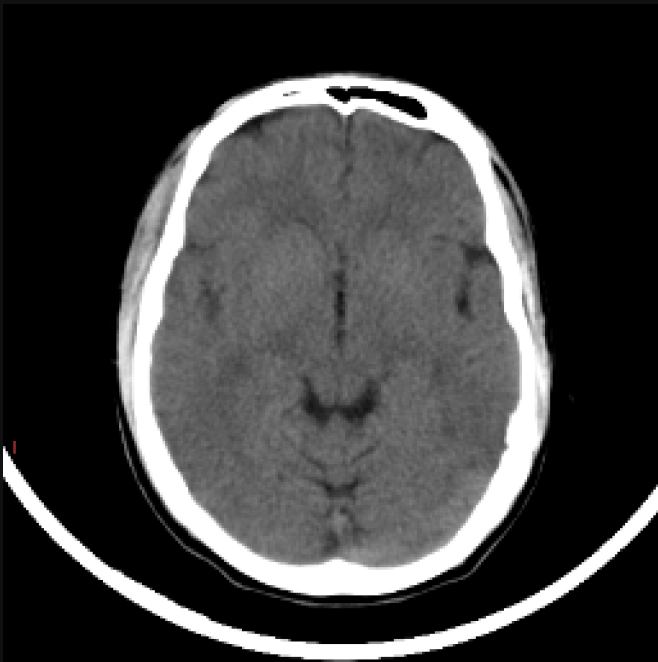

Patient: BHSD_0033
Dice: 0.0000 | IoU: 0.0000
Prec: 0.0000 | Rec: 0.0000 | Spec: 0.9988
TP:0 FP:5001 FN:181 TN:4189122

GT Vol: 0.67 mL | Pred Vol: 18.64 mL
RVD: +2663.0%
HD95: 87.21 mm | ASSD: 71.14 mm

Lesions GT/Pred: 1/8
Lesion Sens/Prec: 0.00/0.00

Optimal Thresh: 0.30 (Dice 0.0000)

Diagnosis:
Model struggled on a small lesion (GT volume 0.67 mL) — low Dice here is partly a size-effect artifact, not purely a model failure. Boundary distance is large (HD95=87.2mm), indicating localized regions of substantial disagreement even where bulk overlap looks fine.

  True Positive
  False Positive
  False Negative
  Ground Truth

Axial (Center) Image



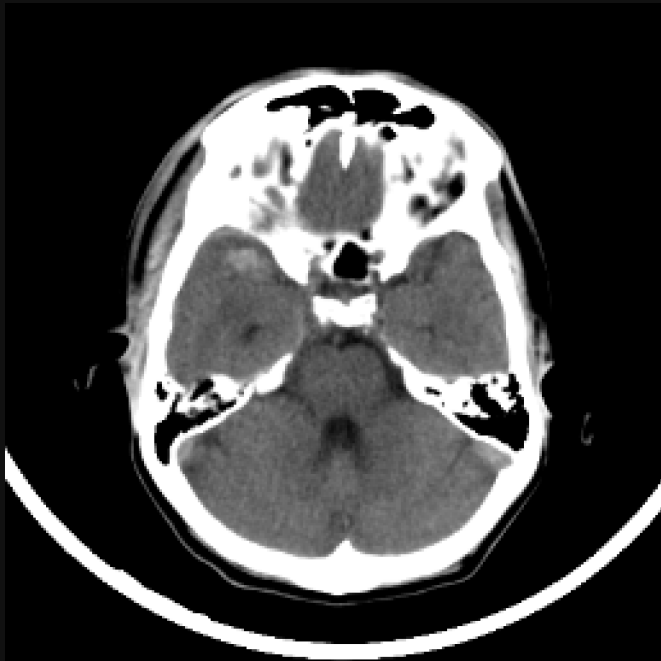

Axial (Center) Ground Truth



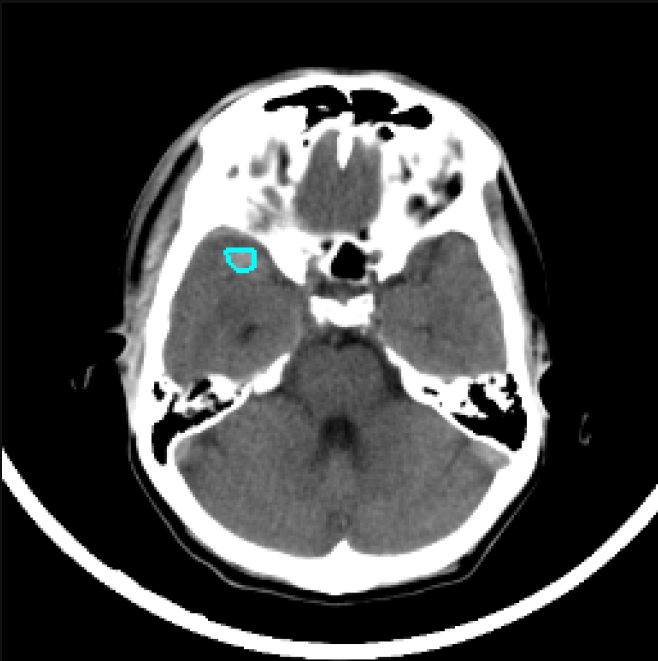

Axial (Center) Eval Composite



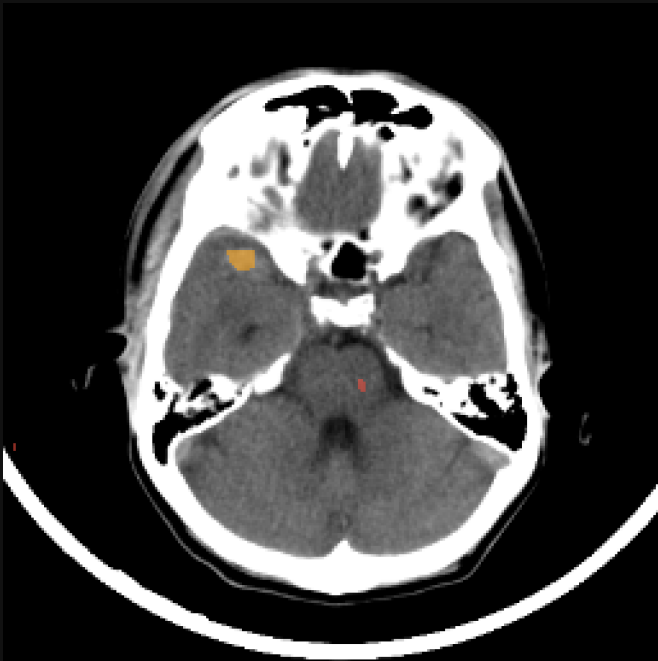

Axial (-3) Image



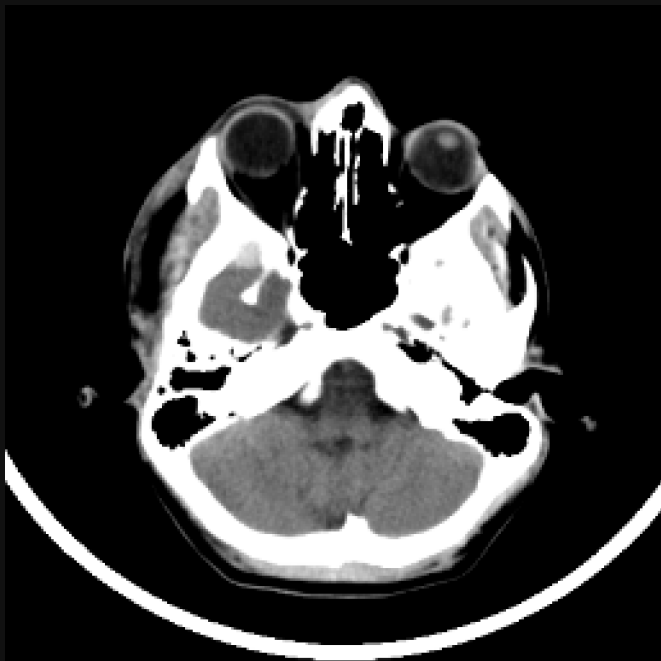

Axial (-3) Ground Truth



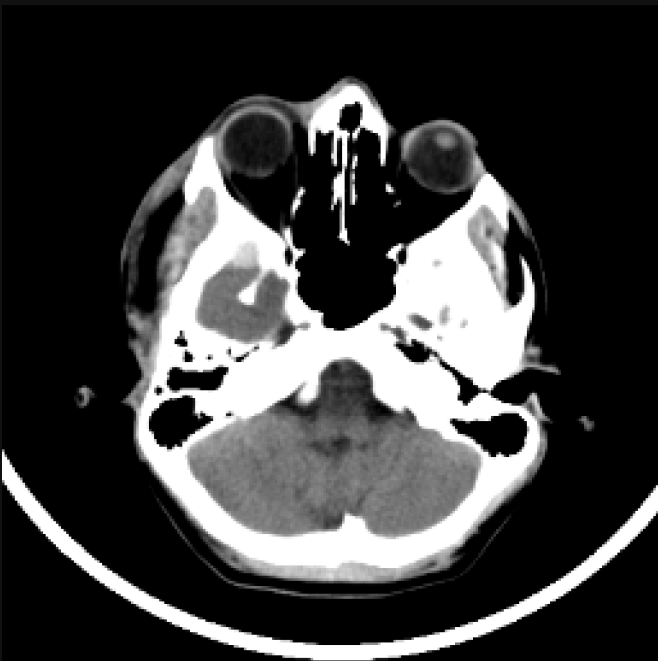

Axial (-3) Eval Composite

