Axial (+3) Image



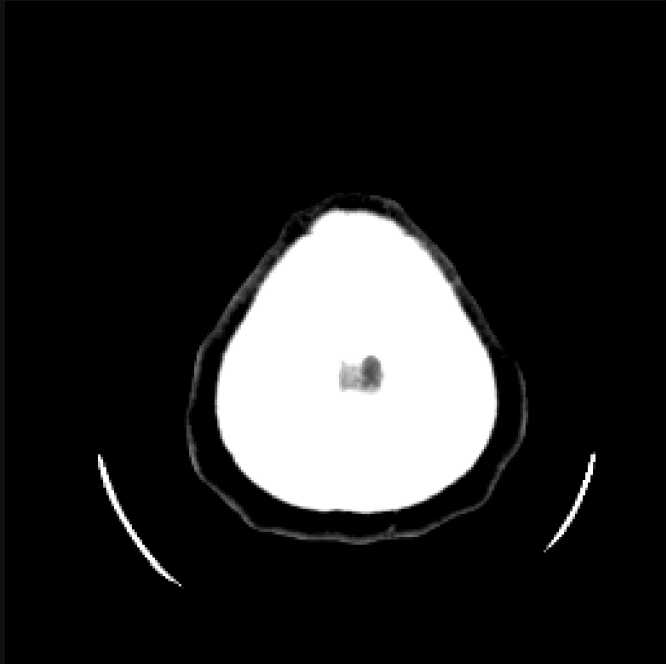

Axial (+3) Ground Truth



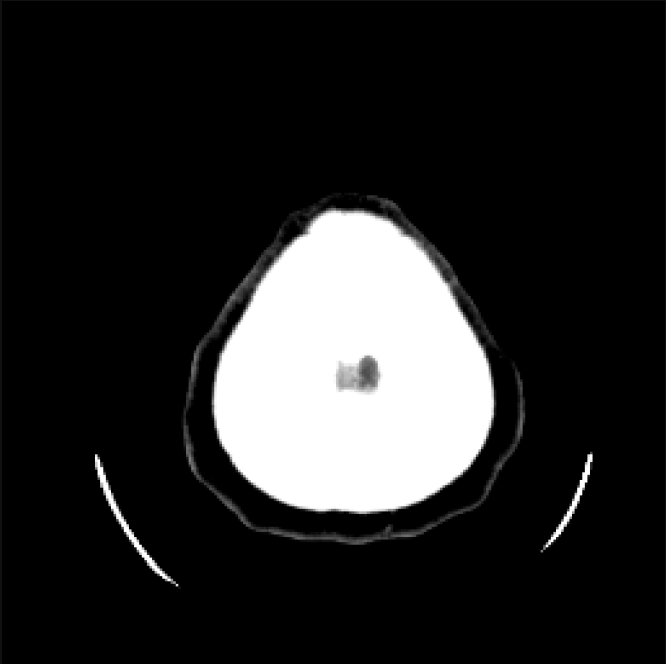

Axial (+3) Eval Composite



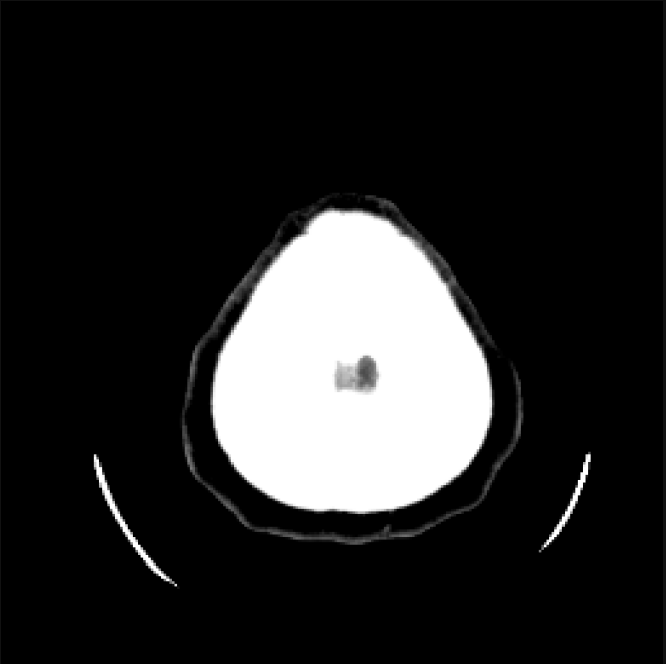

Patient: BHSD_0035
Dice: 0.0000 | IoU: 0.0000
Prec: 0.0000 | Rec: 0.0000 | Spec: 0.9998
TP:0 FP:1044 FN:4434 TN:4188826

GT Vol: 21.14 mL | Pred Vol: 4.98 mL
RVD: -76.5%
HD95: 104.19 mm | ASSD: 62.25 mm

Lesions GT/Pred: 1/3
Lesion Sens/Prec: 0.00/0.00

Optimal Thresh: 0.30 (Dice 0.0000)

Diagnosis:
Severe under-segmentation; missed significant hemorrhage volume.
Boundary distance is large (HD95=104.2mm), indicating localized regions
of no boundary agreement even where bulk overlap looks fine.

False Positive

False Negative

Ground Truth

Axial (Center) Image



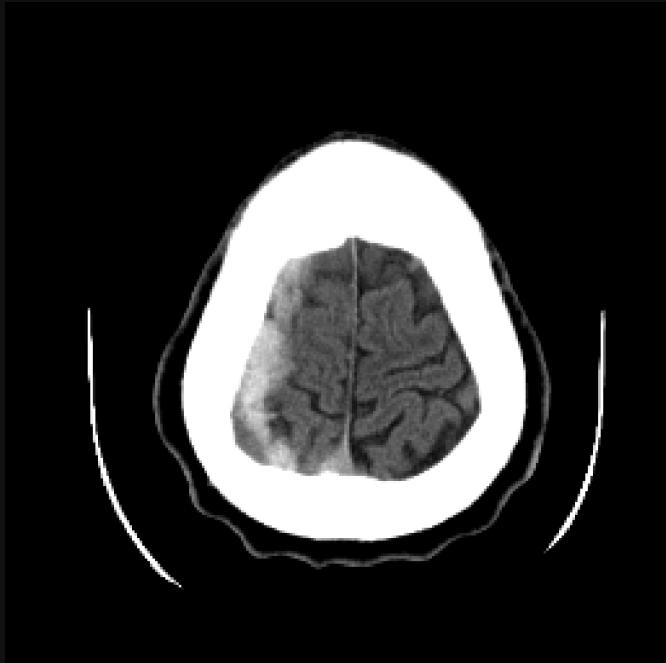

Axial (Center) Ground Truth



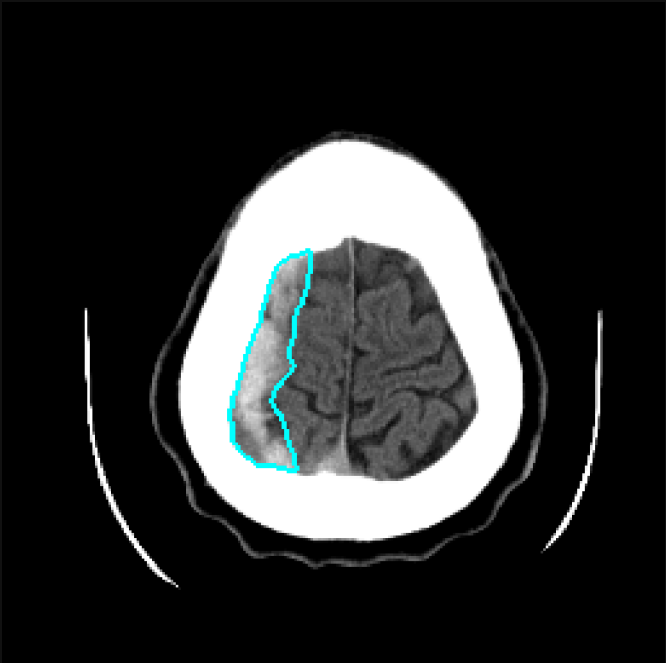

Axial (Center) Eval Composite



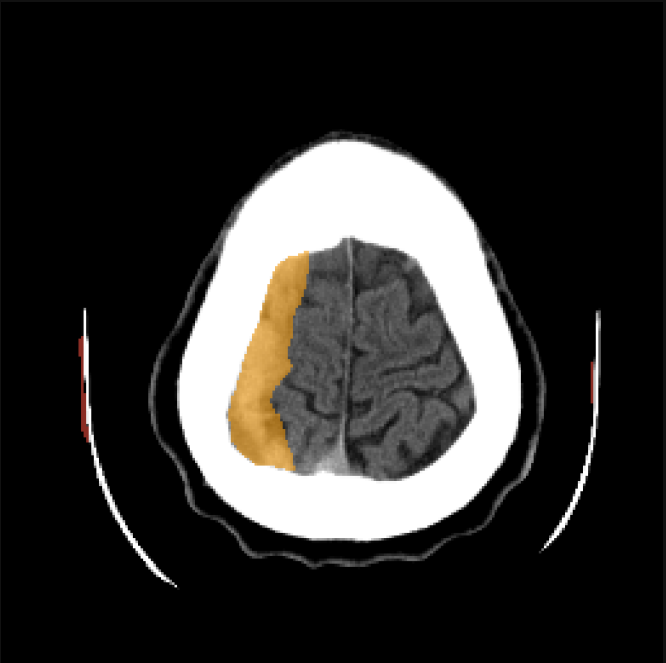

Axial (-3) Image



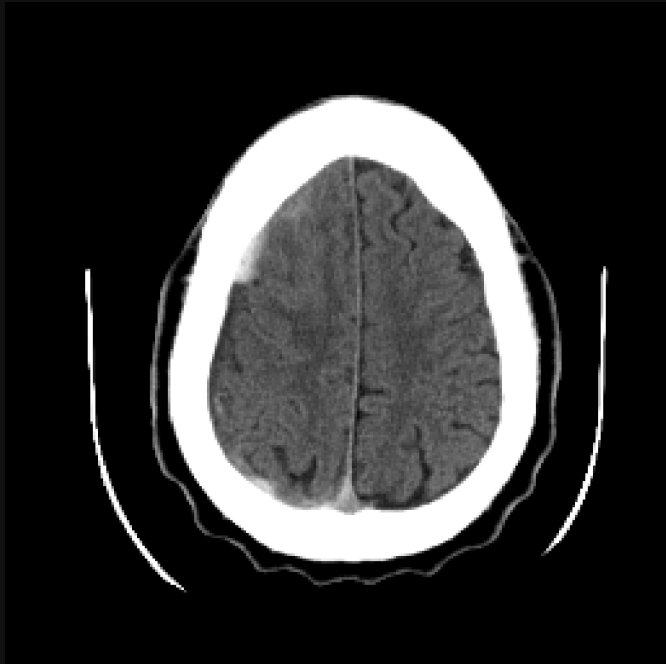

Axial (-3) Ground Truth



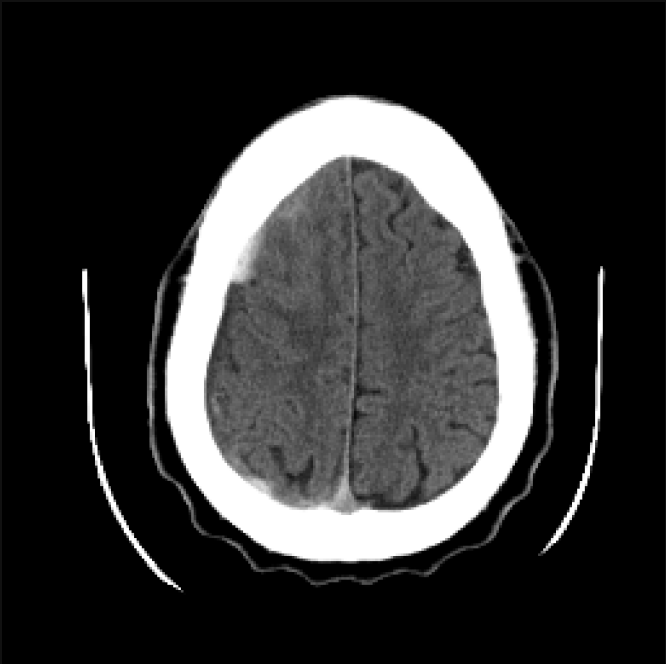

Axial (-3) Eval Composite

