Axial (+3) Image



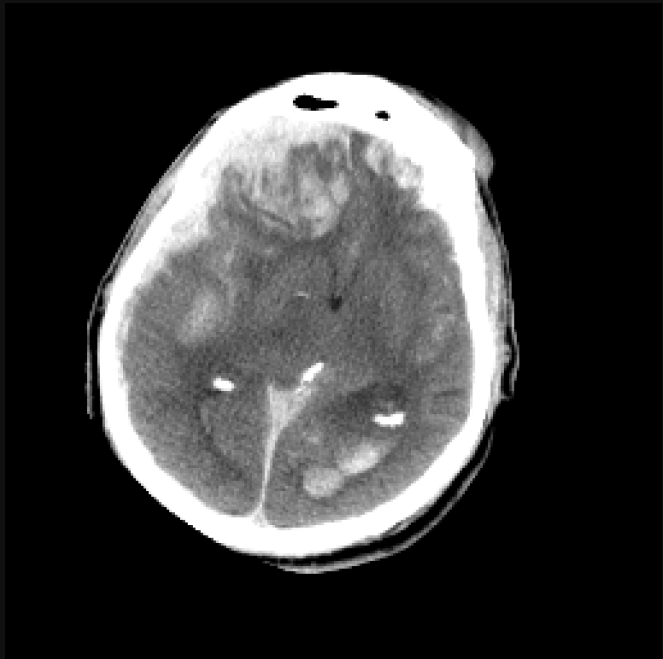

Axial (+3) Ground Truth



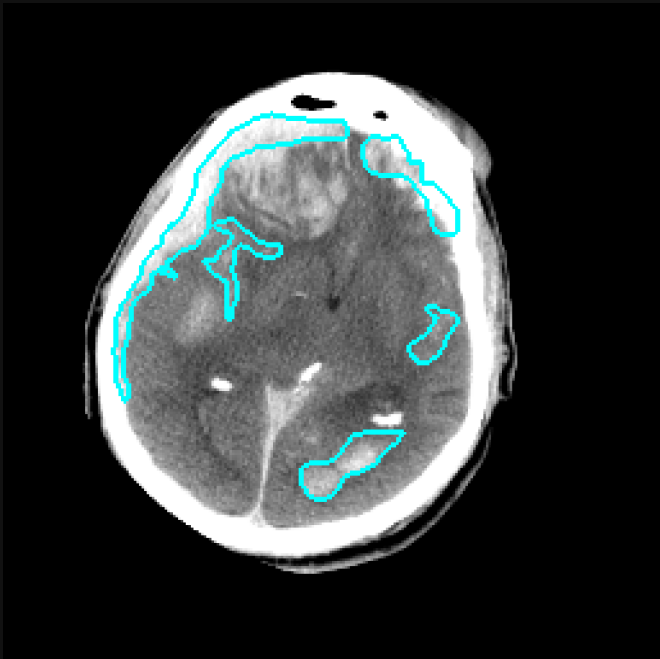

Axial (+3) Eval Composite



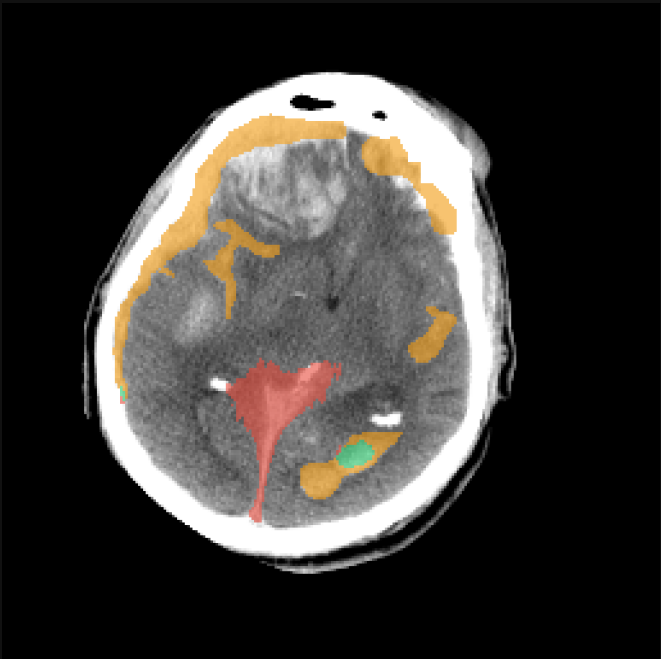

Patient: BHSD_0036
Dice: 0.2321 | IoU: 0.1313
Prec: 0.4912 | Rec: 0.1519 | Spec: 0.9986
TP:5753 FP:5960 FN:32114 TN:4150477

GT Vol: 180.56 mL | Pred Vol: 55.85 mL
RVD: -69.1%
HD95: 75.62 mm | ASSD: 7.21 mm

Lesions GT/Pred: 14/4
Lesion Sens/Prec: 0.07/0.50

Optimal Thresh: 0.30 (Dice 0.2375)

Diagnosis:
Severe under-segmentation; missed significant hemorrhage volume.
Multi-focal case: missed 13 of 14 distinct hemorrhage foci entirely, despite decent pixel-level overlap on the detected ones. Boundary distance is large (HD95=75.6mm), indicating localized regions of substantial disagreement even where bulk overlap looks fine.

Legend:
True Positive
False Positive
False Negative
Ground Truth

Axial (Center) Image



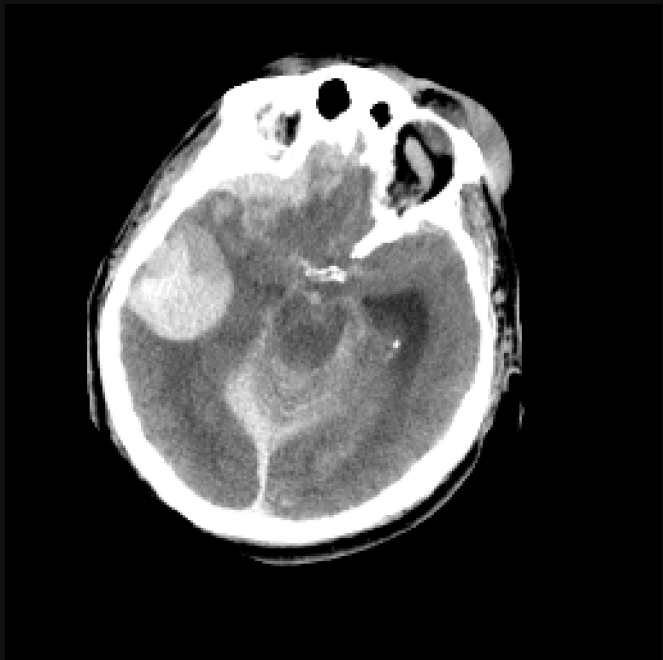

Axial (Center) Ground Truth



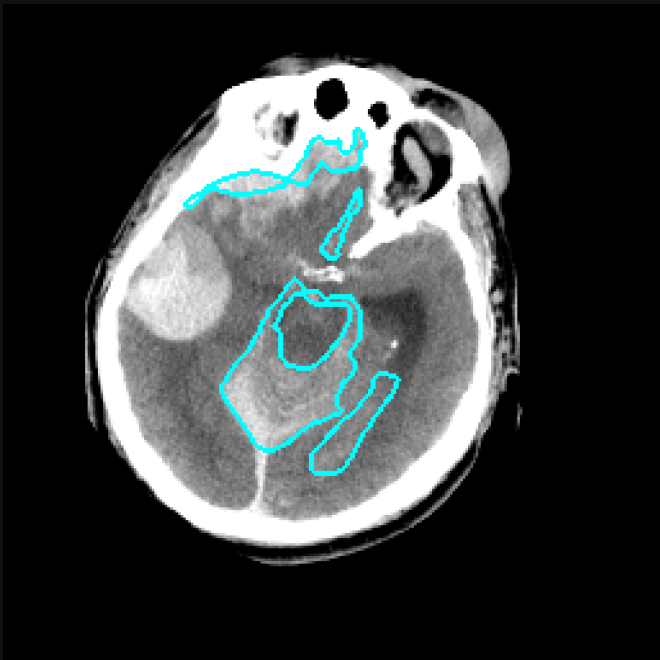

Axial (Center) Eval Composite



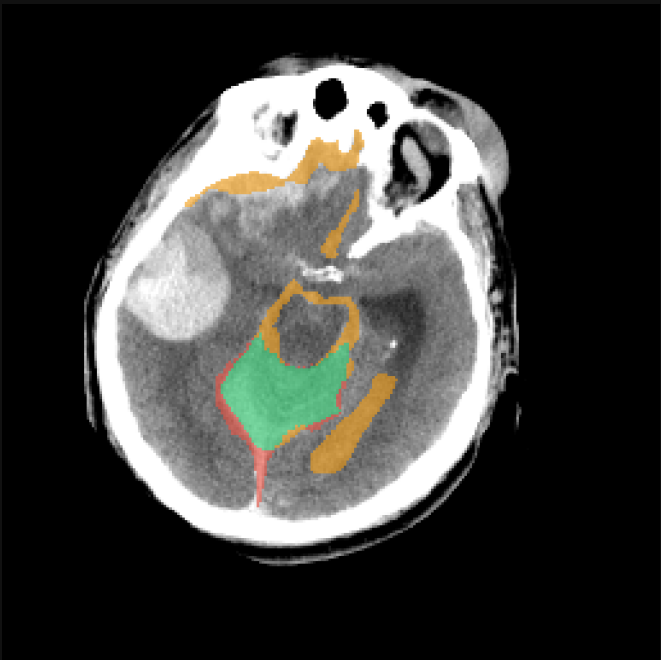

Axial (-3) Image



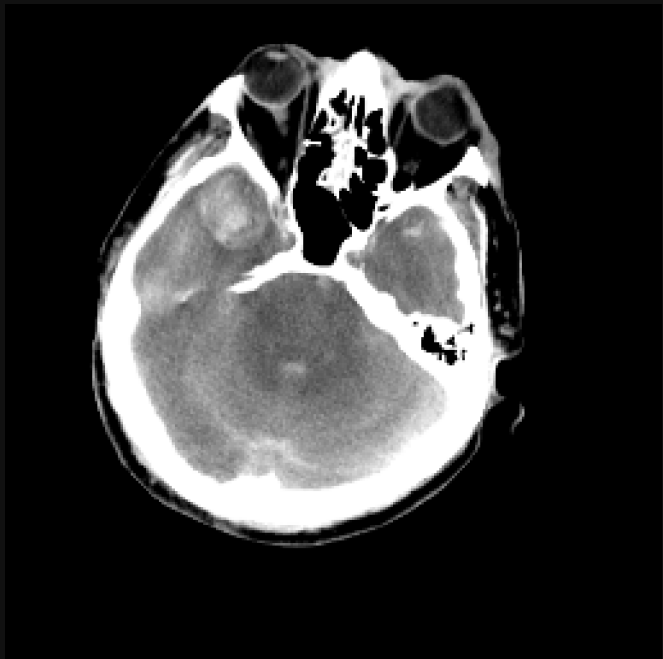

Axial (-3) Ground Truth



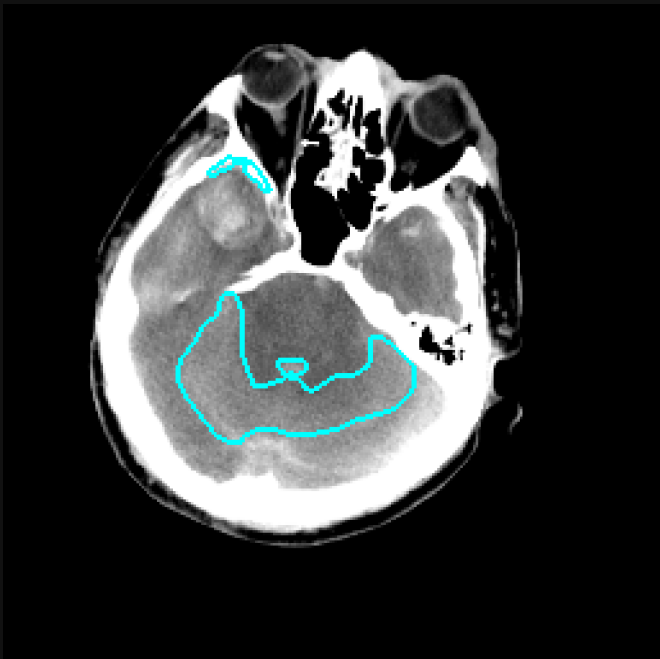

Axial (-3) Eval Composite

