Axial (+3) Image



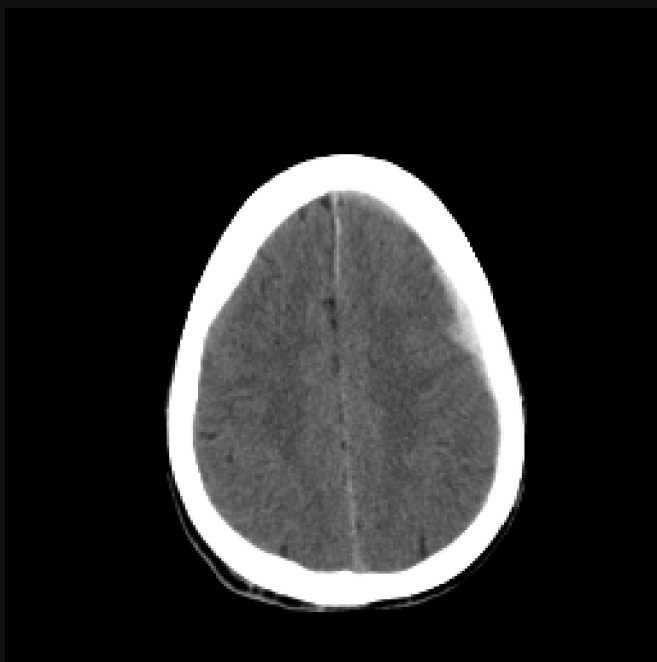

Axial (+3) Ground Truth



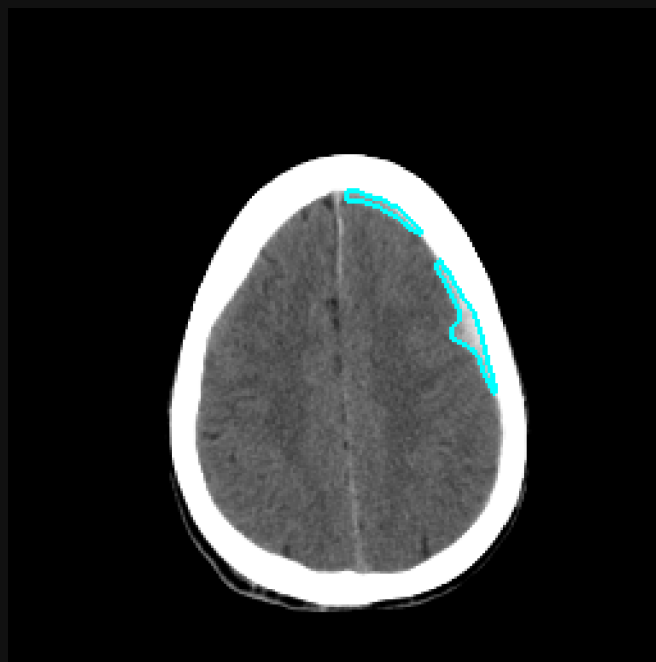

Axial (+3) Eval Composite



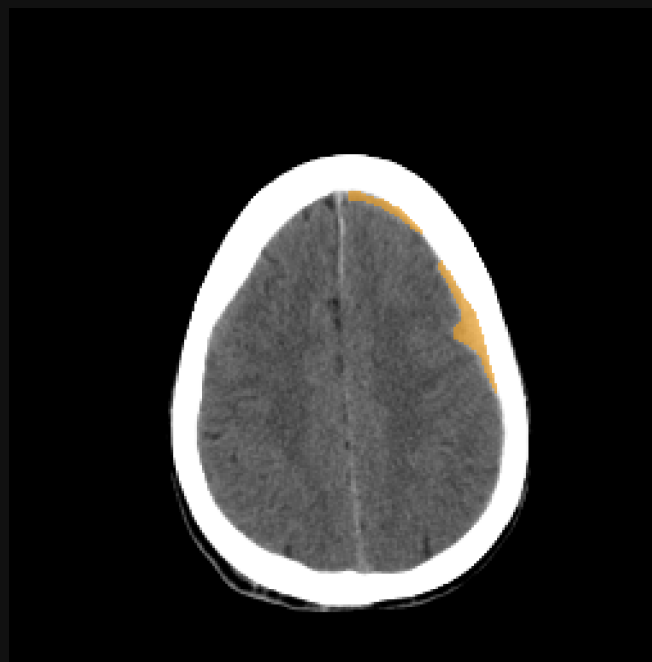

Patient: BHSD_0039
Dice: 0.0448 | IoU: 0.0229
Prec: 0.0375 | Rec: 0.0555 | Spec: 0.9983
TP:270 FP:6923 FN:4593 TN:4182518

GT Vol: 23.19 mL | Pred Vol: 34.30 mL
RVD: +47.9%
HD95: 118.11 mm | ASSD: 98.68 mm

Lesions GT/Pred: 4/3
Lesion Sens/Prec: 0.00/0.00

Optimal Thresh: 0.30 (Dice 0.0544)

Diagnosis:

Severe over-segmentation; spurious false-positive clusters present. Main focus missed 4 of 4 distinct hemorrhage foci entirely, despite **False Positive** overlap on the detected ones. Boundary distance is large (HD95=118.1mm), indicating localized regions of substantial disagreement even where bulk overlap looks fine.

Axial (Center) Image



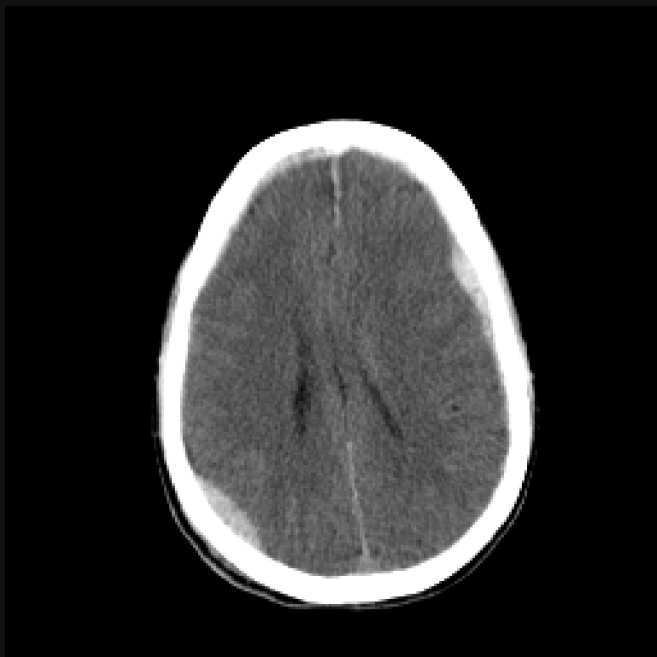

Axial (Center) Ground Truth



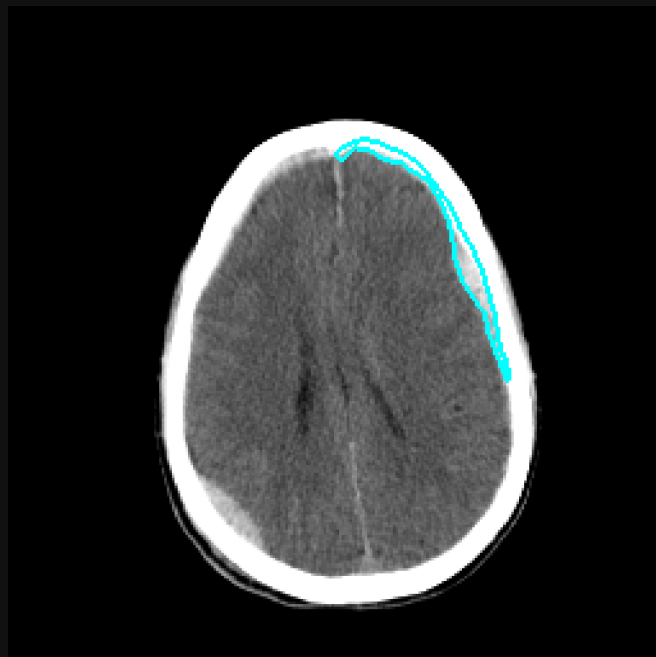

Axial (Center) Eval Composite



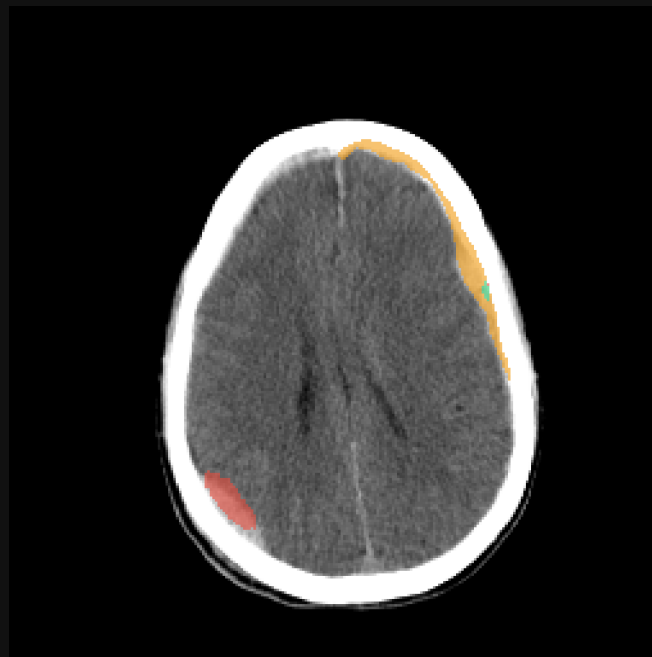

Axial (-3) Image



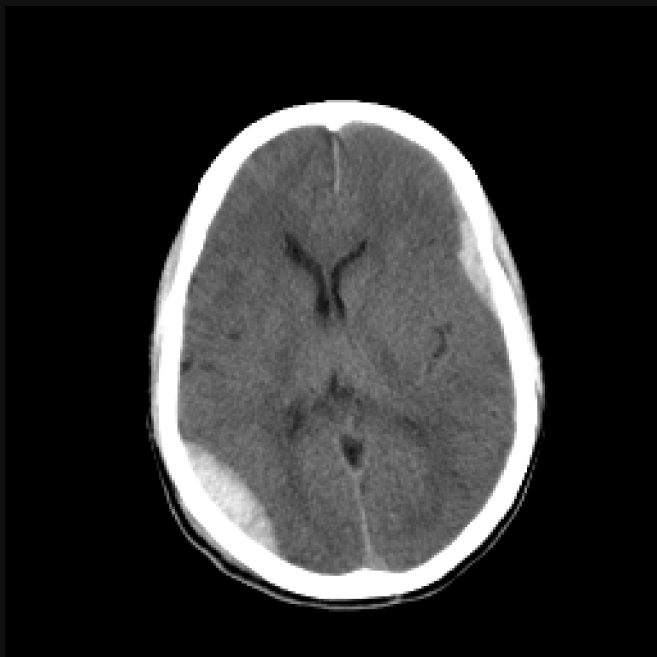

Axial (-3) Ground Truth



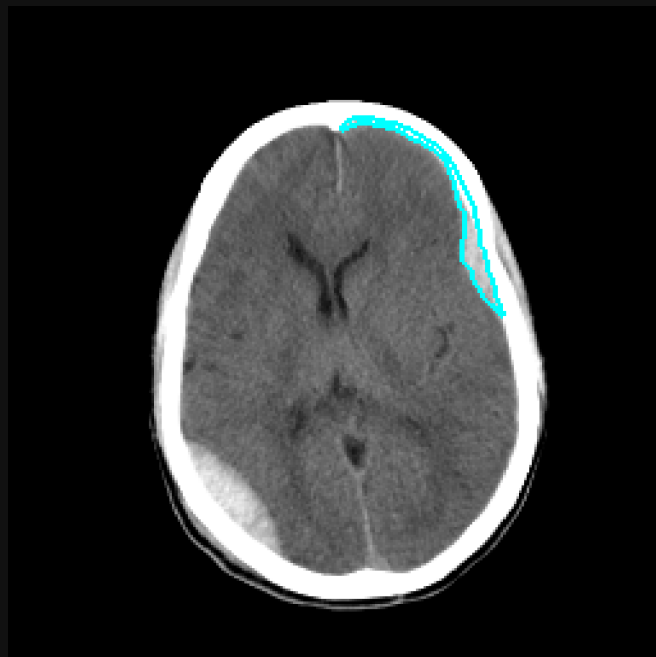

Axial (-3) Eval Composite

