

Axial (+3) Image



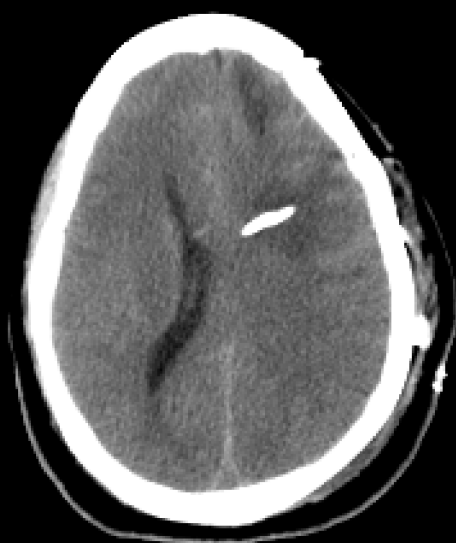

Axial (+3) Ground Truth



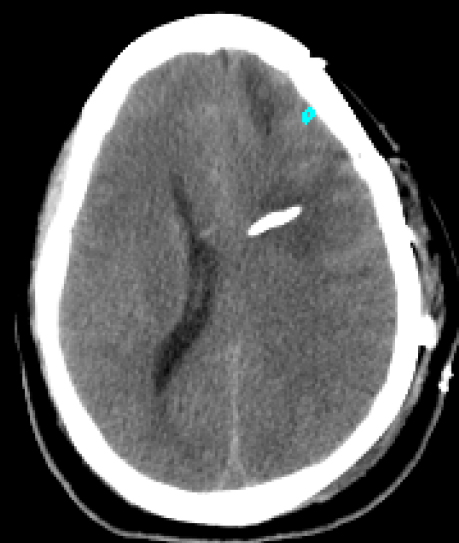

Axial (+3) Eval Composite



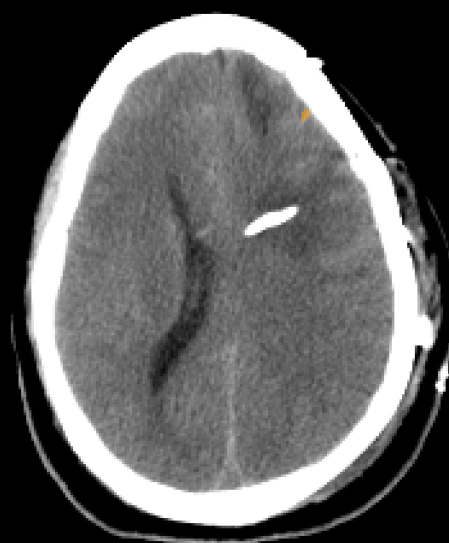

Patient: BHSD_0040
Dice: 0.0000 | IoU: 0.0000
Prec: 0.0000 | Rec: 0.0000 | Spec: 0.9997
TP:0 FP:1164 FN:503 TN:4192637

GT Vol: 2.40 mL | Pred Vol: 5.55 mL
RVD: +131.4%
HD95: 121.04 mm | ASSD: 90.27 mm

Lesions GT/Pred: 6/6
Lesion Sens/Prec: 0.00/0.00

Optimal Thresh: 0.30 (Dice 0.0000)

Diagnosis:
Severe over-segmentation; spurious false-positive clusters present.
Model for HD95 missed 6 of 6 distinct hemorrhage foci entirely, despite
discrepancy in false positive overlap on the detected ones. Boundary distance is
large (HD95 = 121.0mm), indicating localized regions of substantial
disagreement even where bulk overlap looks fine.

Axial (Center) Image



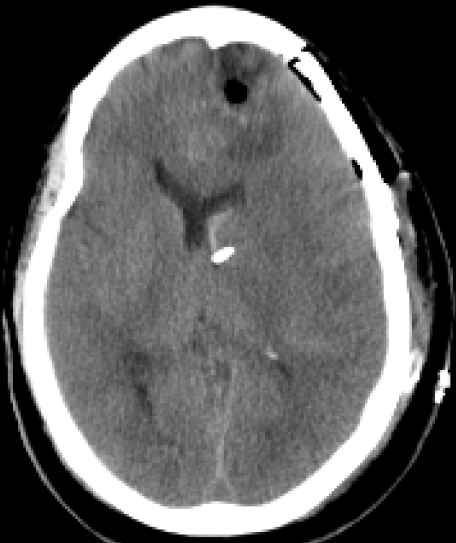

Axial (Center) Ground Truth



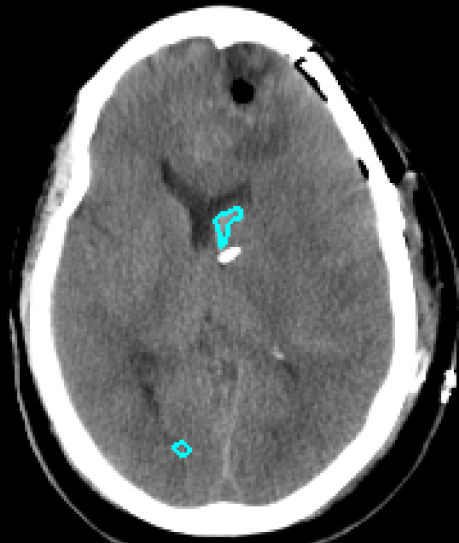

Axial (Center) Eval Composite



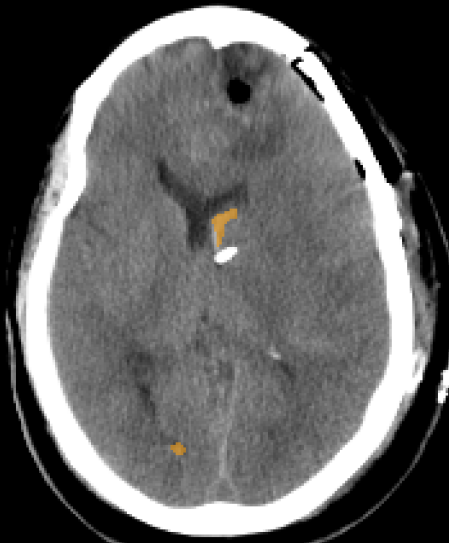

Axial (-3) Image



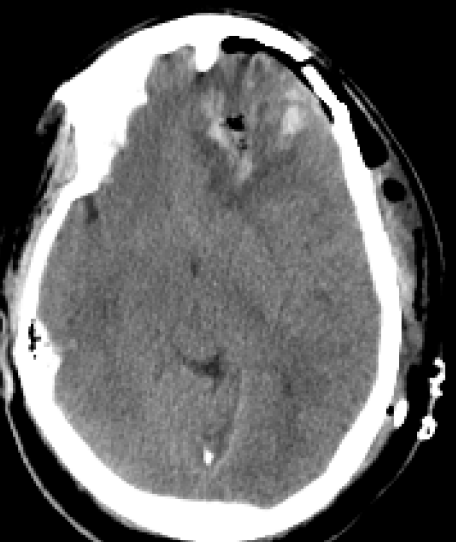

Axial (-3) Ground Truth



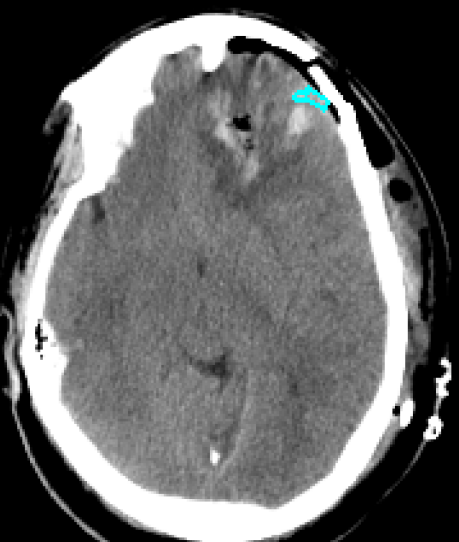

Axial (-3) Eval Composite

