

Axial (+3) Image



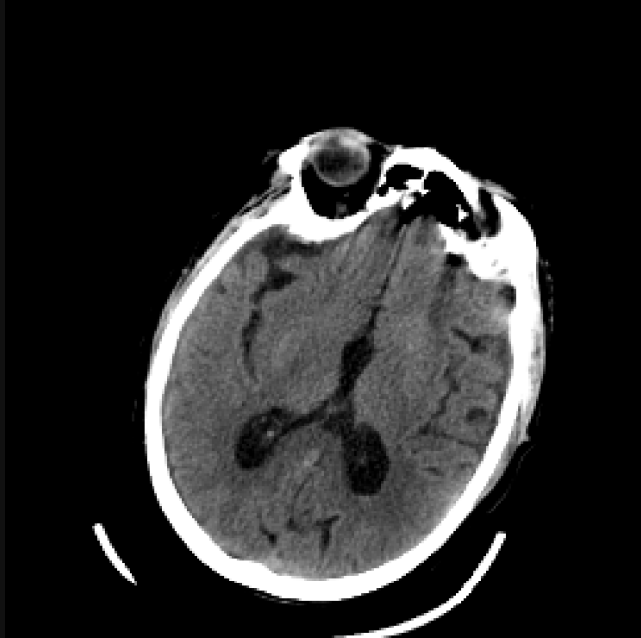

Axial (+3) Ground Truth



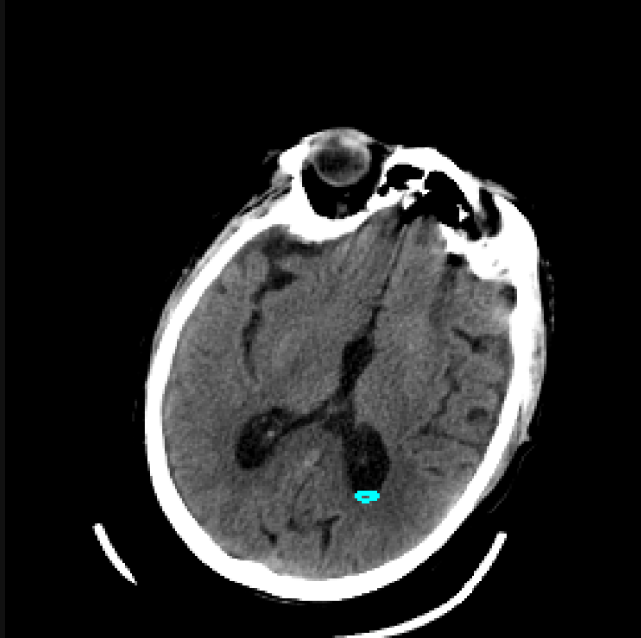

Axial (+3) Eval Composite



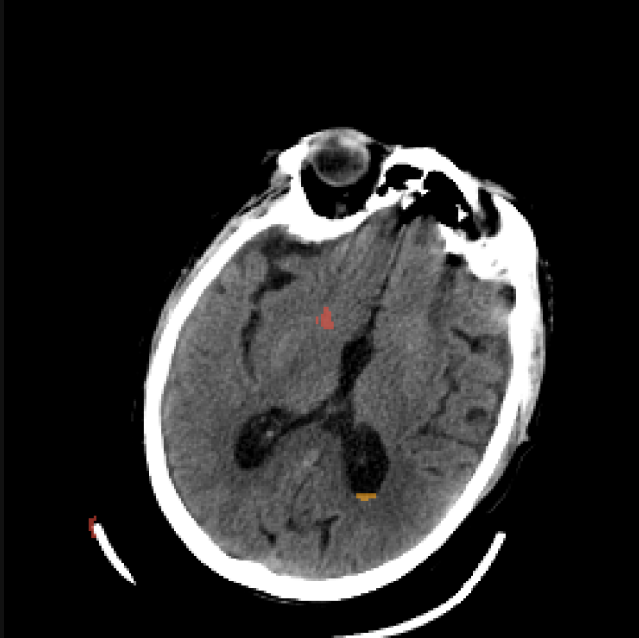

Patient: BHSD_0041
Dice: 0.0000 | IoU: 0.0000
Prec: 0.0000 | Rec: 0.0000 | Spec: 0.9999
TP:0 FP:397 FN:161 TN:4193746

GT Vol: 0.79 mL | Pred Vol: 1.95 mL
RVD: +146.6%
HD95: 83.17 mm | ASSD: 67.45 mm

Lesions GT/Pred: 2/4
Lesion Sens/Prec: 0.00/0.00

Optimal Thresh: 0.30 (Dice 0.0000)

Diagnosis:
True Positive: 1 (small lesion, GT volume 0.79 mL) — low Dice here is partly a size-effect artifact, not purely a model failure. Multi-focal case: missed 2 of 2 distinct hemorrhage foci entirely, despite decent voxel-level overlap on the detected ones. Boundary distance is large (HD95=83.2mm), indicating localized regions of substantial disagreement even where bulk overlap looks fine.

Axial (Center) Image



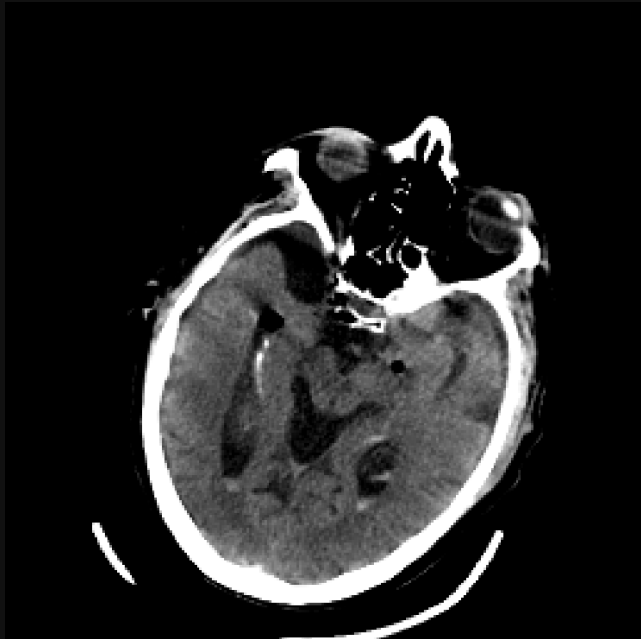

Axial (Center) Ground Truth



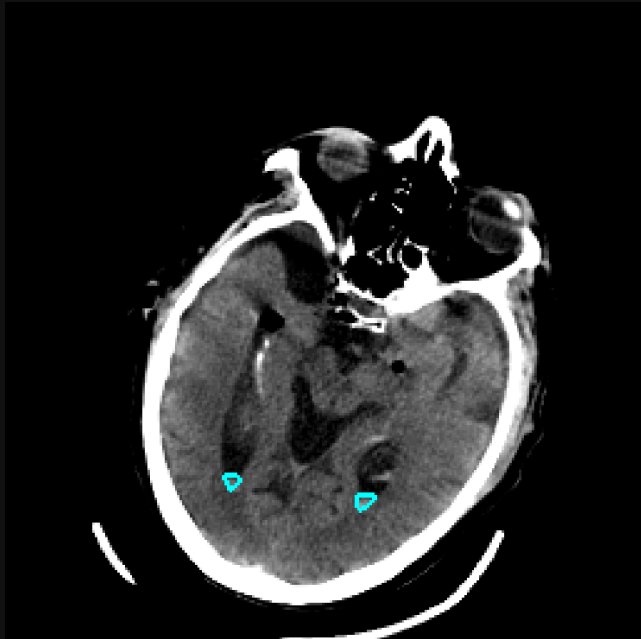

Axial (Center) Eval Composite



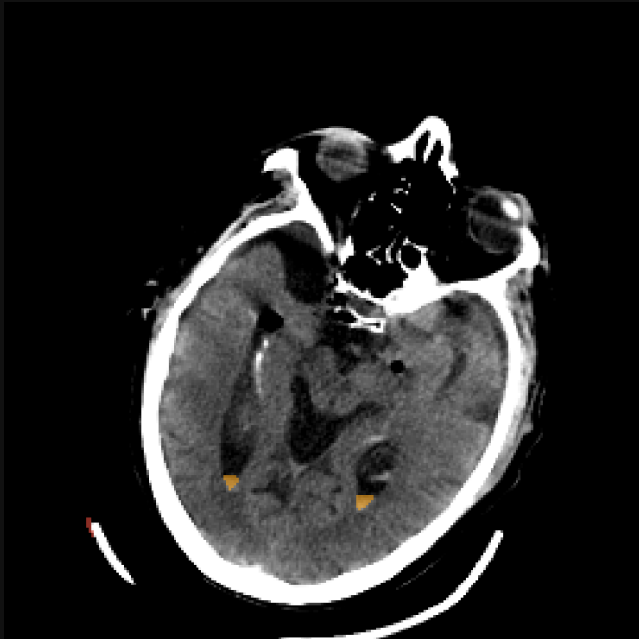

Axial (-3) Image



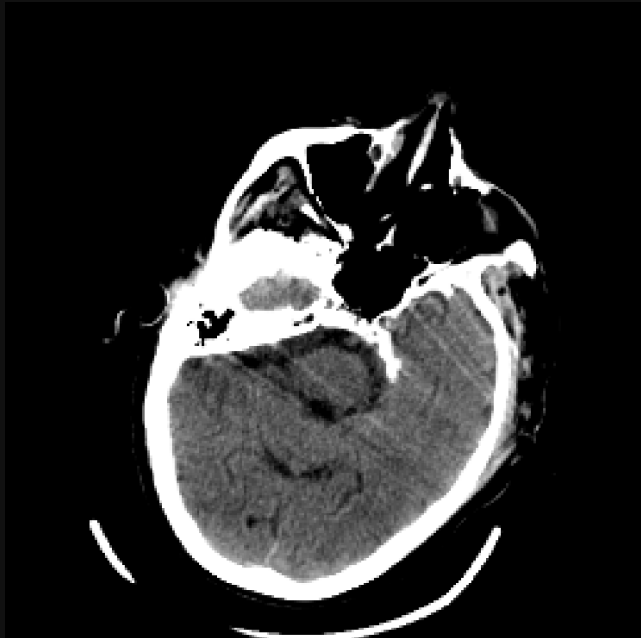

Axial (-3) Ground Truth



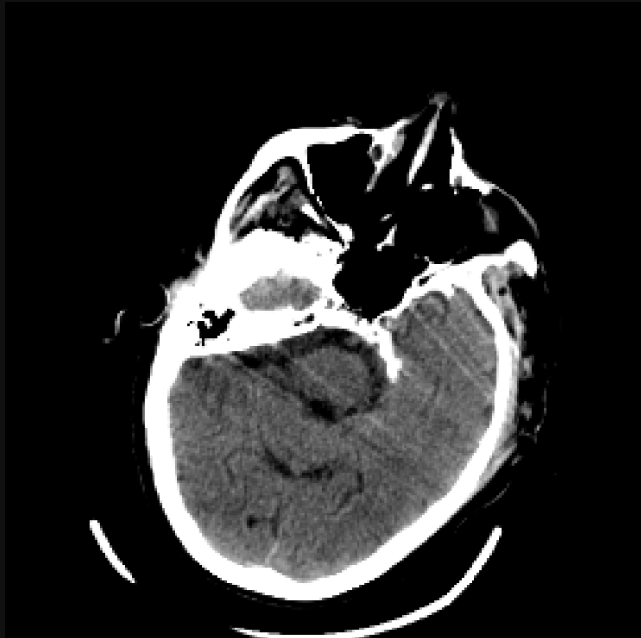

Axial (-3) Eval Composite

