Axial (+3) Image



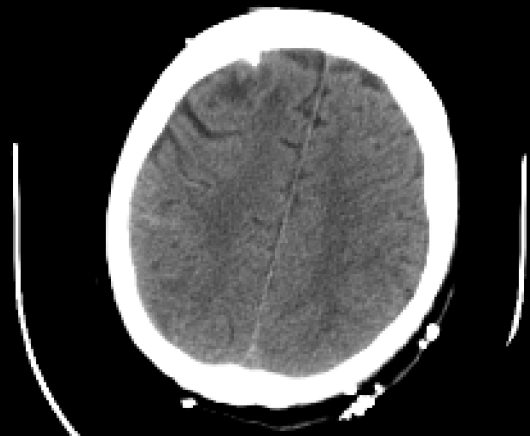

Axial (+3) Ground Truth



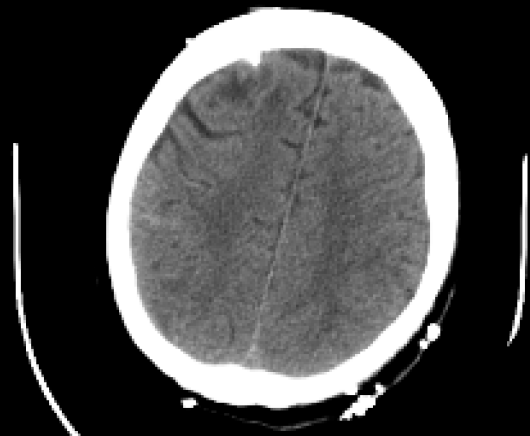

Axial (+3) Eval Composite



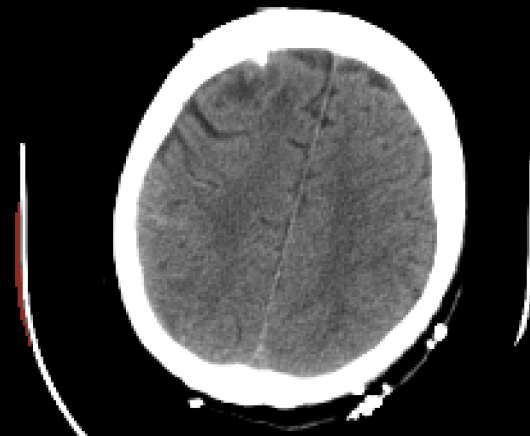

Patient: BHSD_0043
Dice: 0.1380 | IoU: 0.0741
Prec: 0.0945 | Rec: 0.2563 | Spec: 0.9997
TP:143 FP:1371 FN:415 TN:4192375

GT Vol: 2.66 mL | Pred Vol: 7.22 mL
RVD: +171.3%
HD95: 76.67 mm | ASSD: 51.66 mm

Lesions GT/Pred: 4/3
Lesion Sens/Prec: 0.25/0.33

Optimal Thresh: 0.70 (Dice 0.1443)

Diagnosis:
Severe over-segmentation; spurious false-positive clusters present.
Multi-focal positive missed 3 of 4 distinct hemorrhage foci entirely, despite
confident false-positive overlap on the detected ones. Boundary distance is
large (HD95 = 76.7mm), indicating localized regions of substantial
disagreement even where bulk overlap looks fine.

Axial (Center) Image



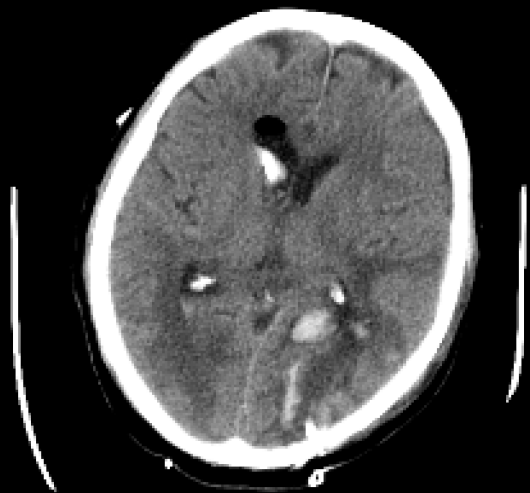

Axial (Center) Ground Truth



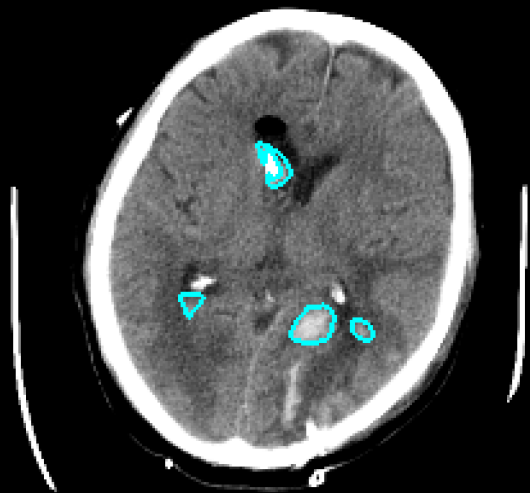

Axial (Center) Eval Composite



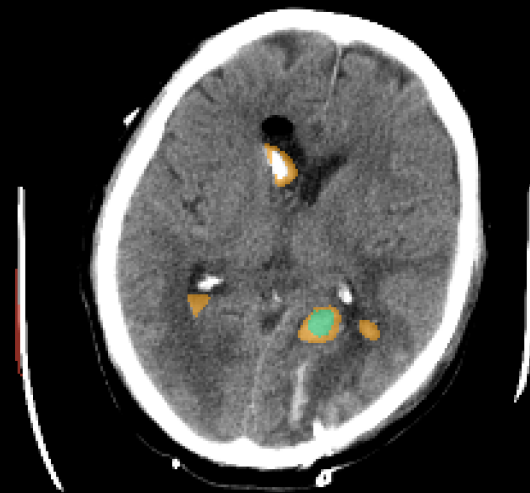

Axial (-3) Image



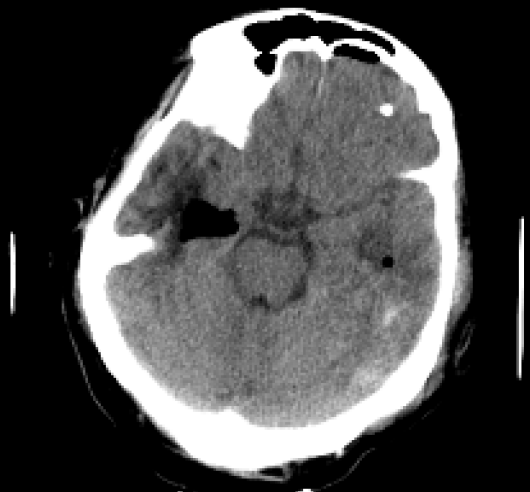

Axial (-3) Ground Truth



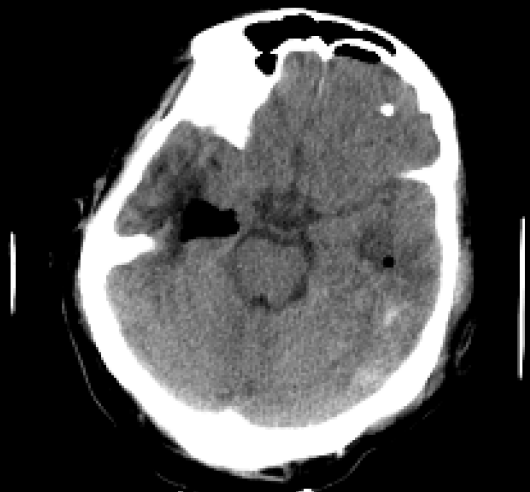

Axial (-3) Eval Composite

