Axial (+3) Image



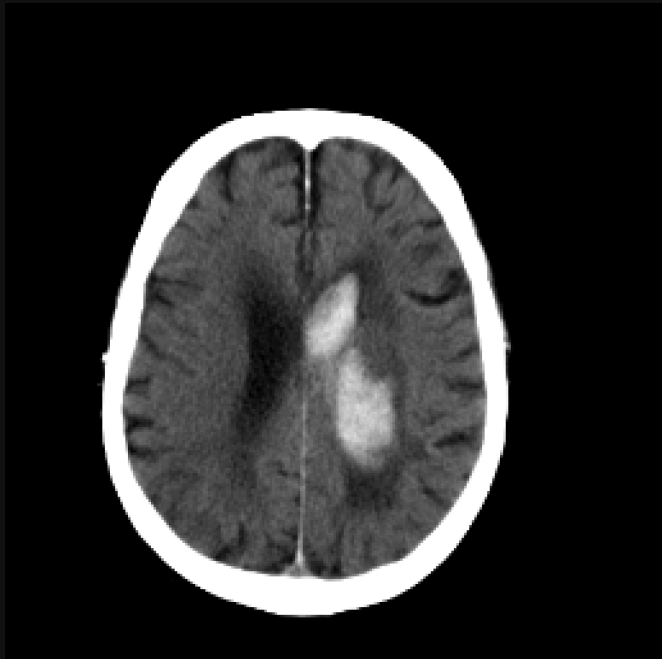

Axial (+3) Ground Truth



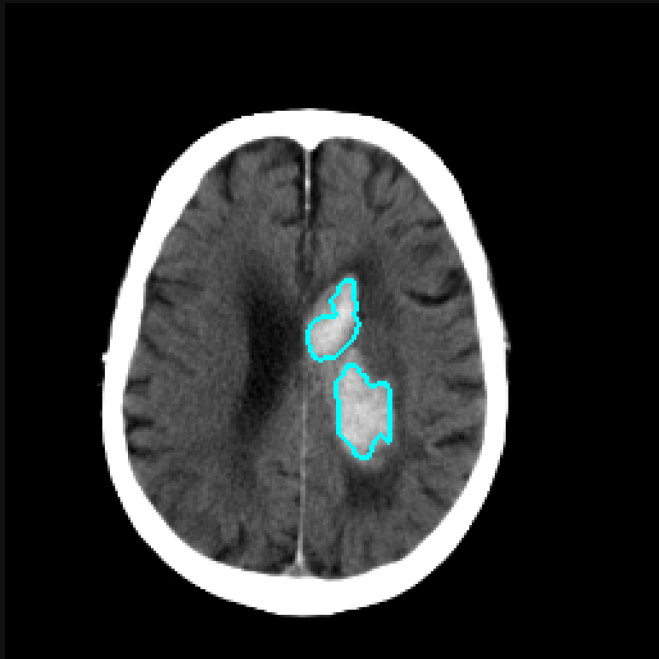

Axial (+3) Eval Composite



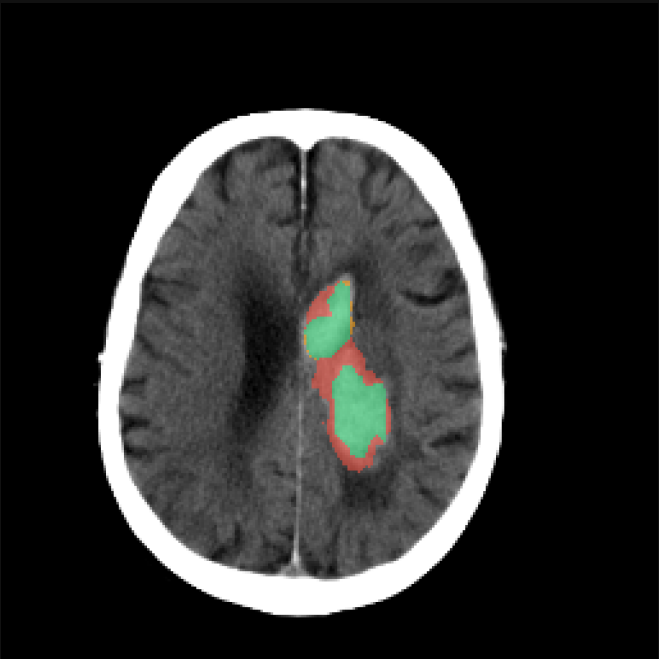

Patient: BHSD_0045
Dice: 0.7084 | IoU: 0.5485
Prec: 0.5920 | Rec: 0.8817 | Spec: 0.9985
TP:8873 FP:6114 FN:1190 TN:4178127

GT Vol: 44.22 mL | Pred Vol: 65.86 mL
RVD: +48.9%
HD95: 19.24 mm | ASSD: 3.19 mm

Lesions GT/Pred: 4/1
Lesion Sens/Prec: 0.25/1.00

Optimal Thresh: 0.70 (Dice 0.7183)

Diagnosis:
Tendency toward over-segmentation and false-positive boundaries.
Multi-focal Case: Missed 3 of 4 distinct hemorrhage foci entirely, despite
distant False Positive overlap on the detected ones. Boundary distance is
large (HD95=19.2mm), indicating localized regions of substantial
disagreement even where bulk overlap looks fine.

Legend:
True Positive
False Positive
False Negative
Ground Truth

Axial (Center) Image



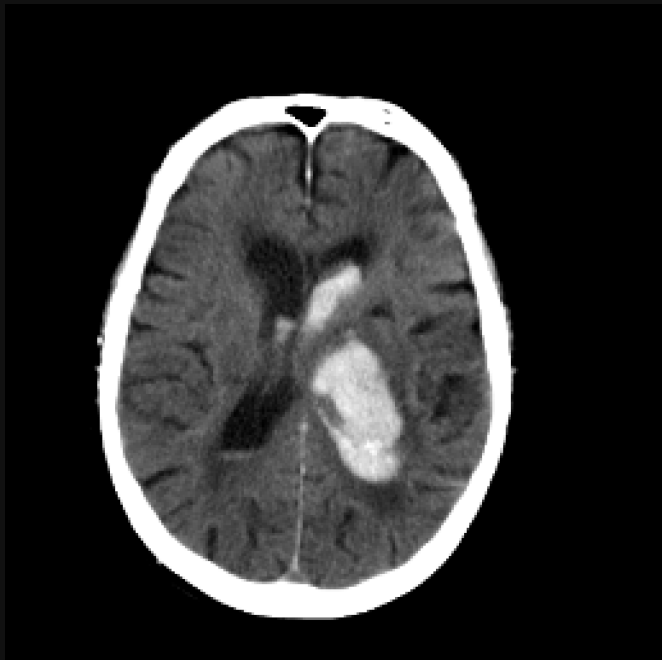

Axial (Center) Ground Truth



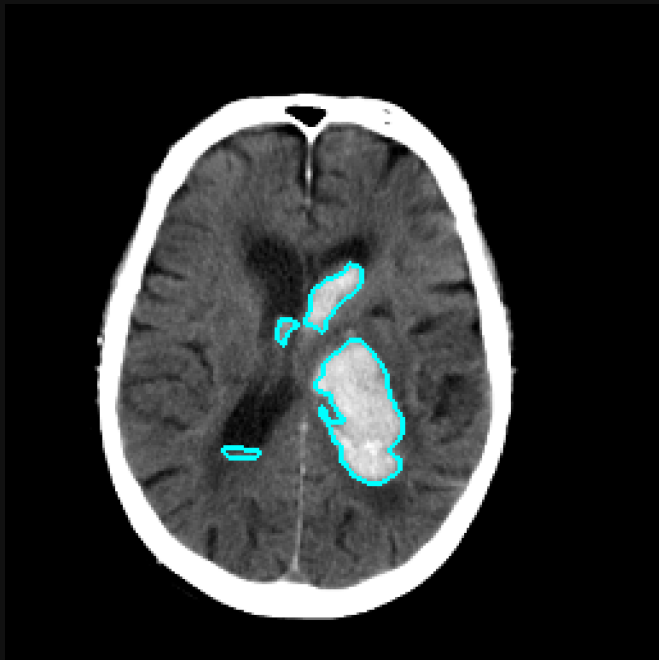

Axial (Center) Eval Composite



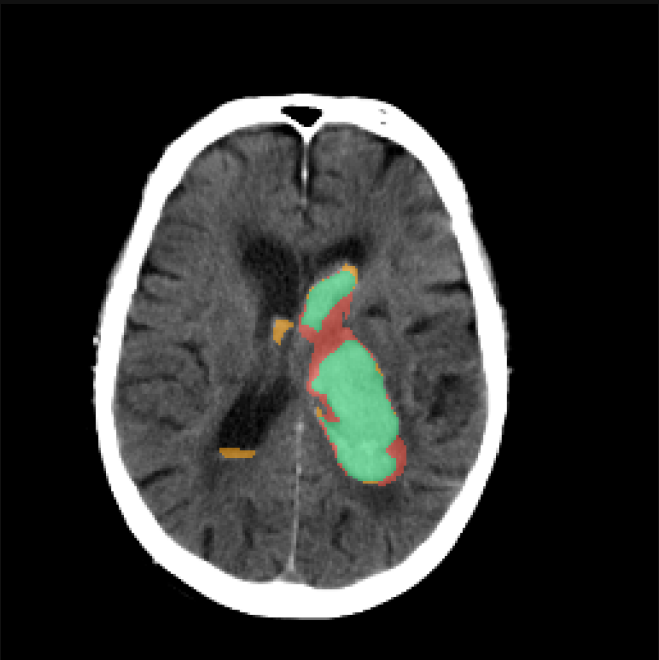

Axial (-3) Image



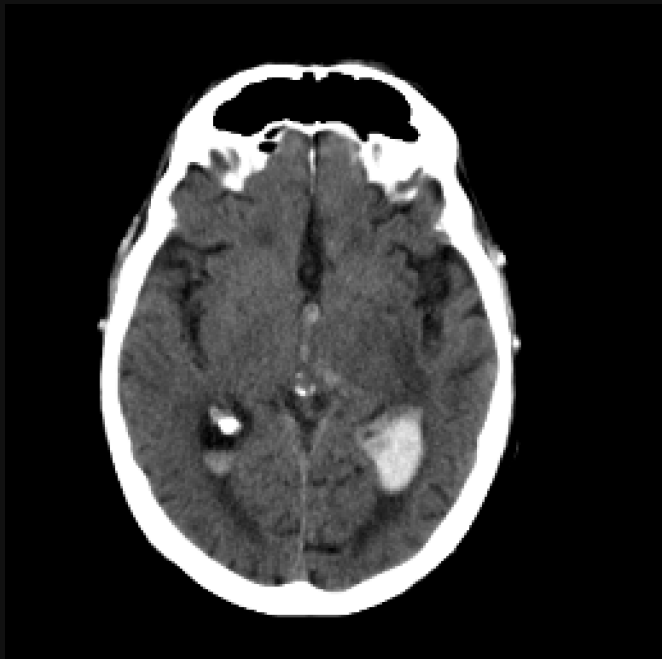

Axial (-3) Ground Truth



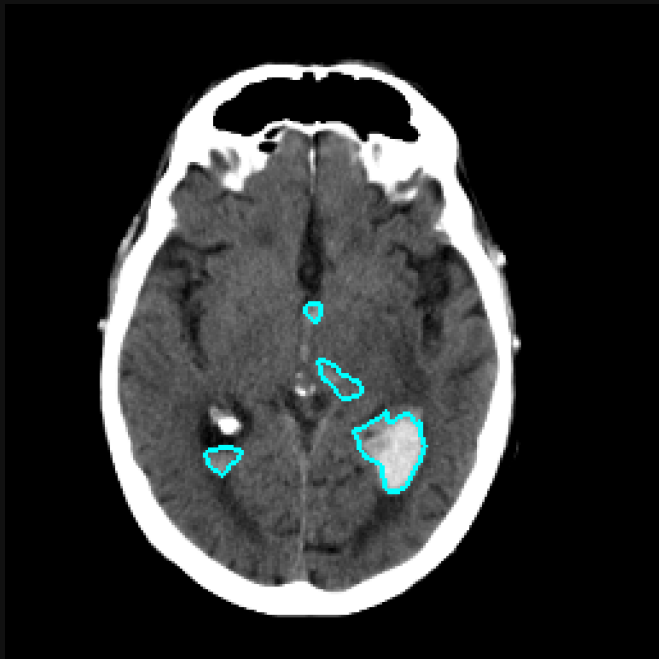

Axial (-3) Eval Composite

