Axial (+3) Image



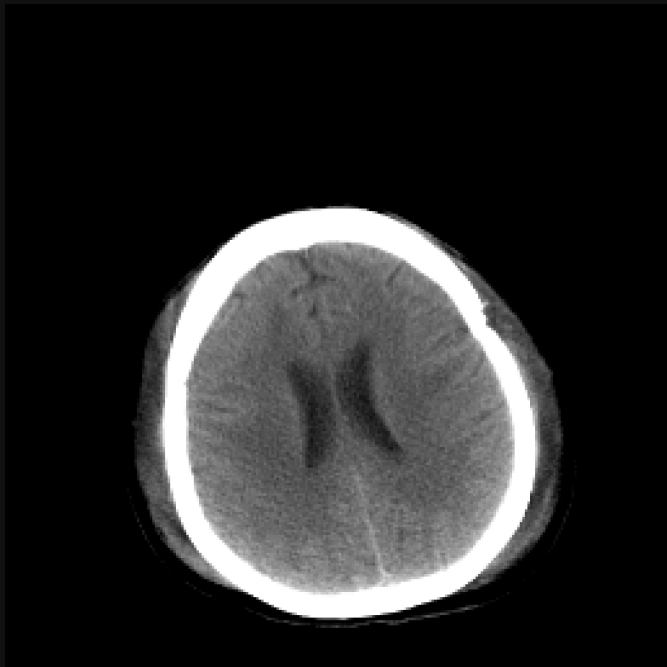

Axial (+3) Ground Truth



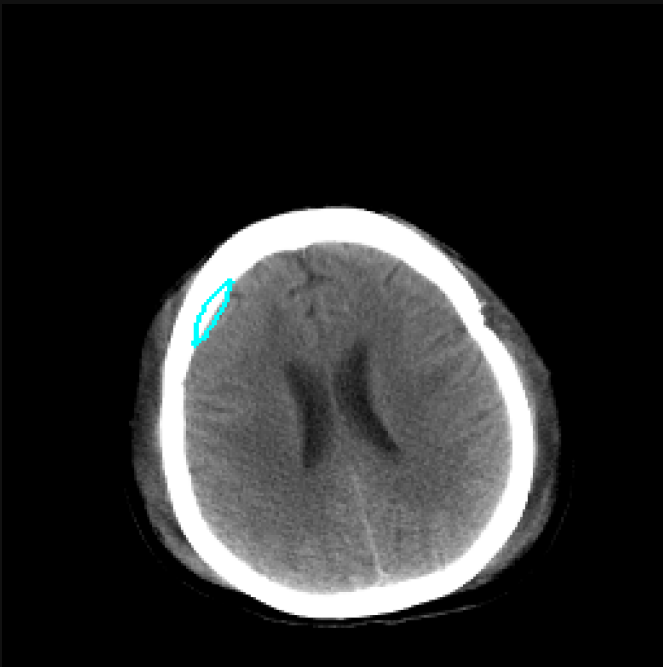

Axial (+3) Eval Composite



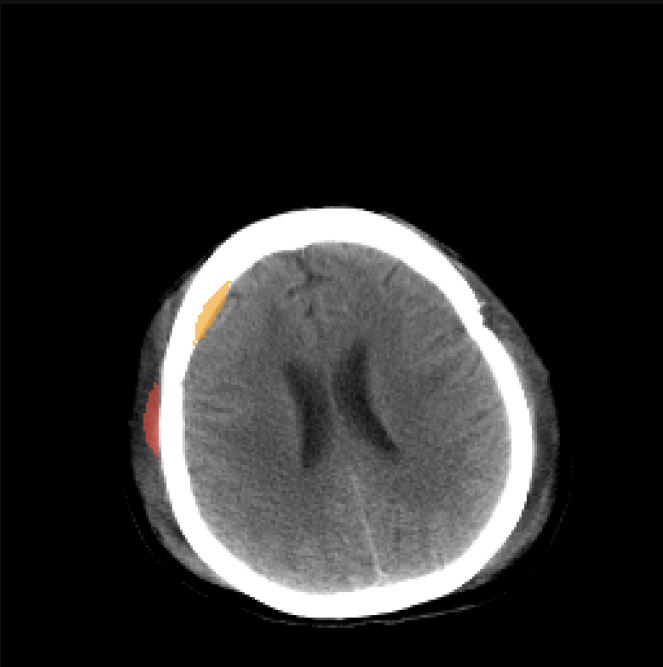

Patient: BHSD\_0046  
Dice: 0.0000 | IoU: 0.0000  
Prec: 0.0000 | Rec: 0.0000 | Spec: 0.9993  
TP:0 FP:2972 FN:706 TN:4190626

GT Vol: 3.37 mL | Pred Vol: 14.17 mL  
RVD: +321.0%  
HD95: 87.61 mm | ASSD: 45.54 mm

Lesions GT/Pred: 1/4  
Lesion Sens/Prec: 0.00/0.00

Optimal Thresh: 0.30 (Dice 0.0000)

Diagnosis:  
Severe over-segmentation; spurious false-positive clusters present.  
Boundary distance is large (HD95=87.6mm), indicating localized regions of  
substantial mis-segment even where bulk overlap looks fine.

- True Positive
- False Positive
- False Negative
- Ground Truth

Axial (Center) Image



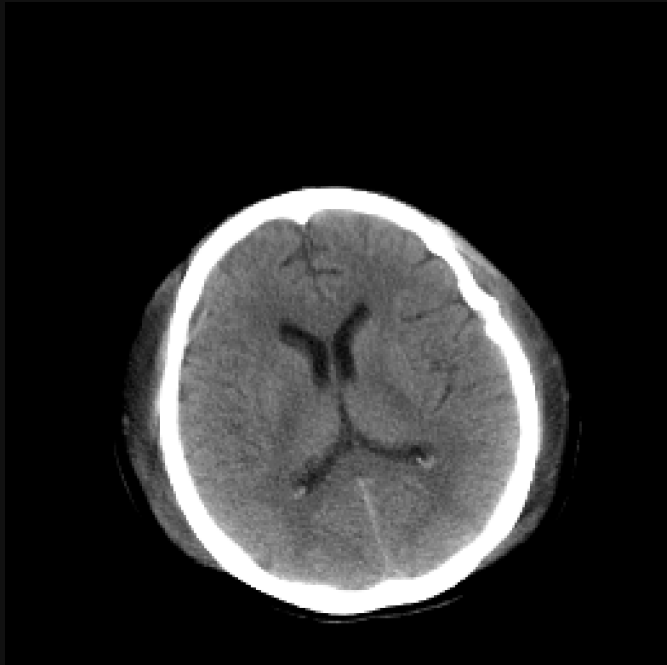

Axial (Center) Ground Truth



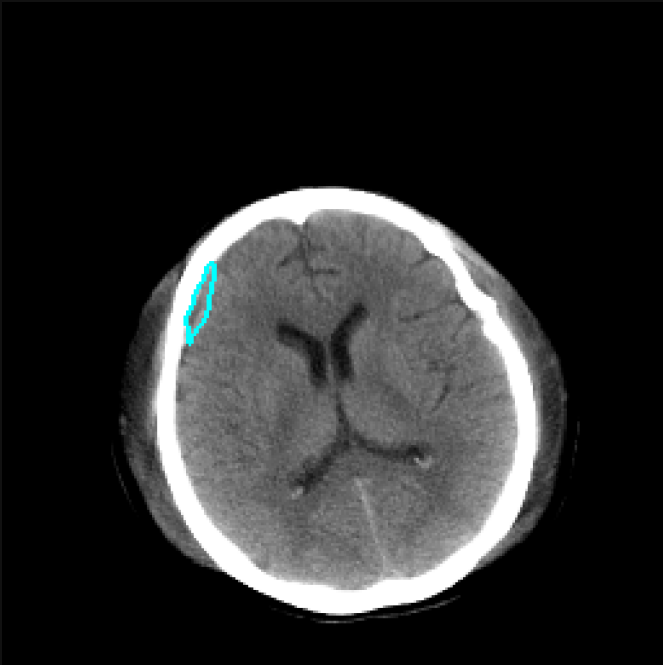

Axial (Center) Eval Composite



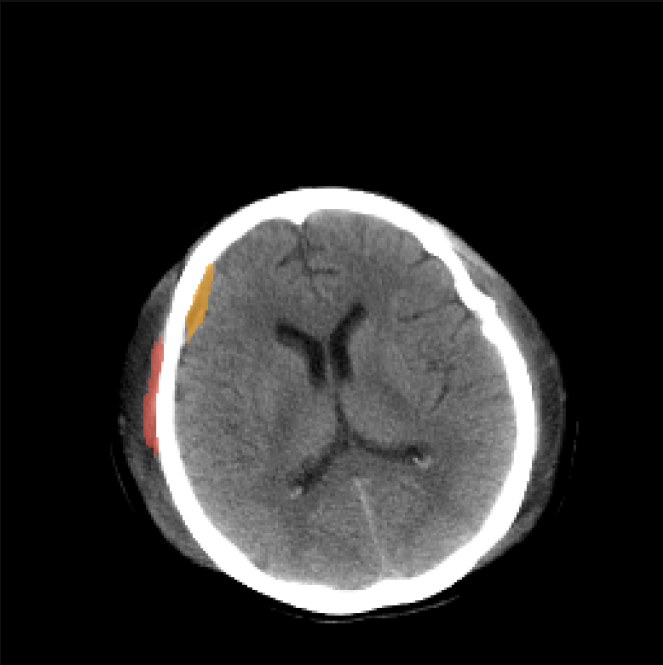

Axial (-3) Image



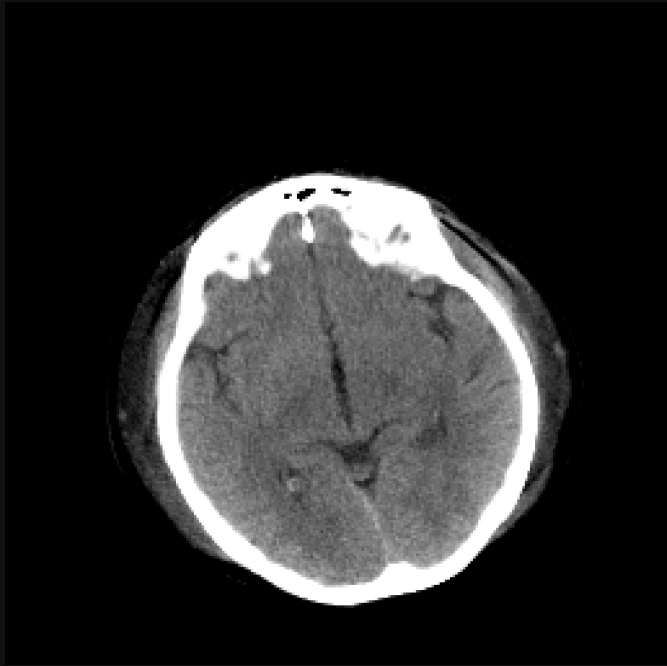

Axial (-3) Ground Truth



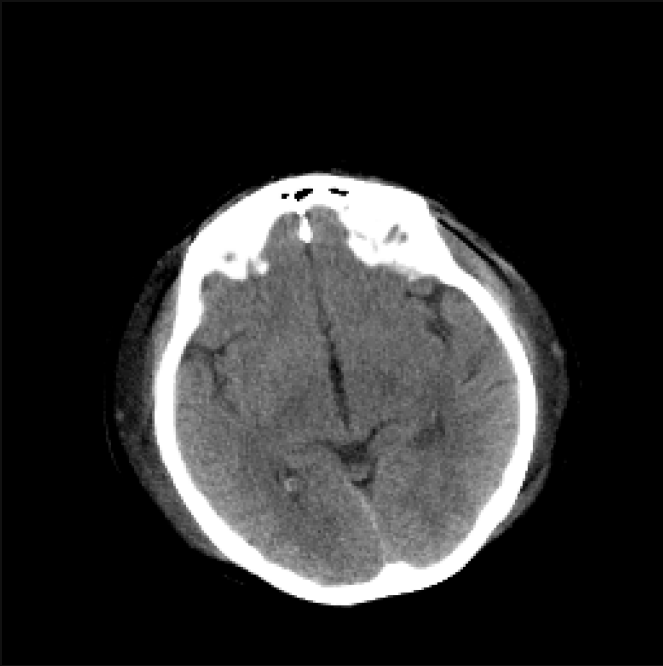

Axial (-3) Eval Composite

