Axial (+3) Image



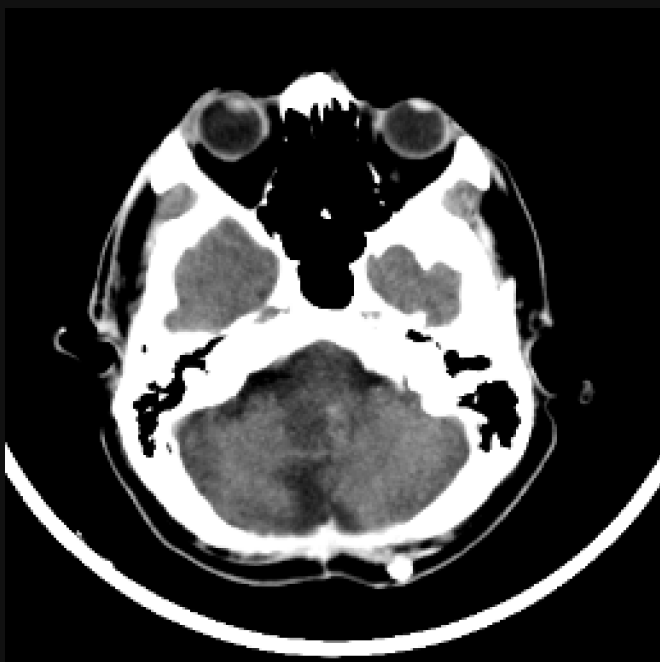

Axial (+3) Ground Truth



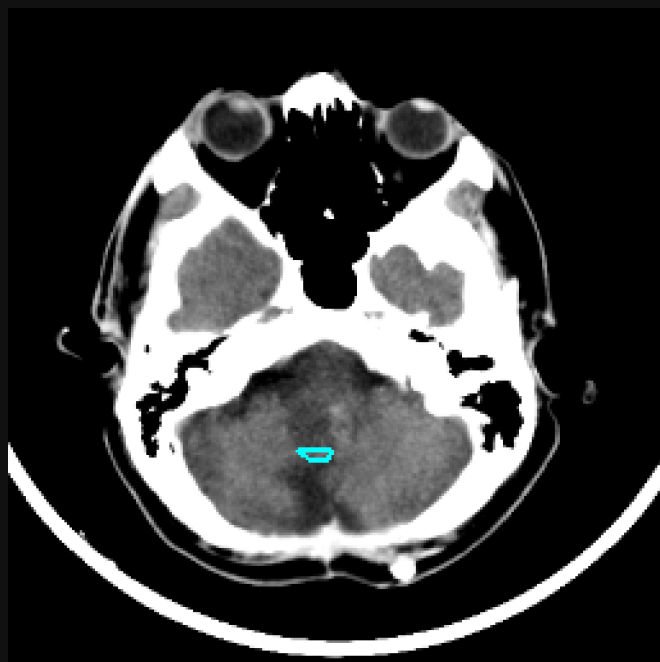

Axial (+3) Eval Composite



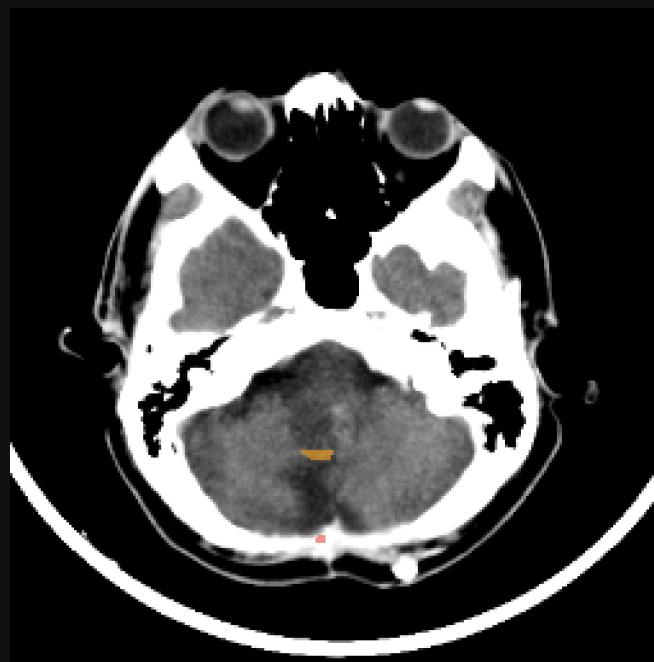

Patient: BHSD_0047
Dice: 0.0000 | IoU: 0.0000
Prec: 0.0000 | Rec: 0.0000 | Spec: 0.9998
TP:0 FP:740 FN:502 TN:4193062

GT Vol: 2.01 mL | Pred Vol: 2.96 mL
RVD: +47.4%
HD95: 108.42 mm | ASSD: 39.37 mm

Lesions GT/Pred: 4/6
Lesion Sens/Prec: 0.00/0.00

Optimal Thresh: 0.30 (Dice 0.0000)

Diagnosis:
Severe over-segmentation; spurious false-positive clusters present.
Model for Positive: Missed 4 of 4 distinct hemorrhage foci entirely, despite
Model for Negative: False positive overlap on the detected ones. Boundary distance is
large (HD95 = 108.4mm), indicating localized regions of substantial
disagreement even where bulk overlap looks fine.

Axial (Center) Image



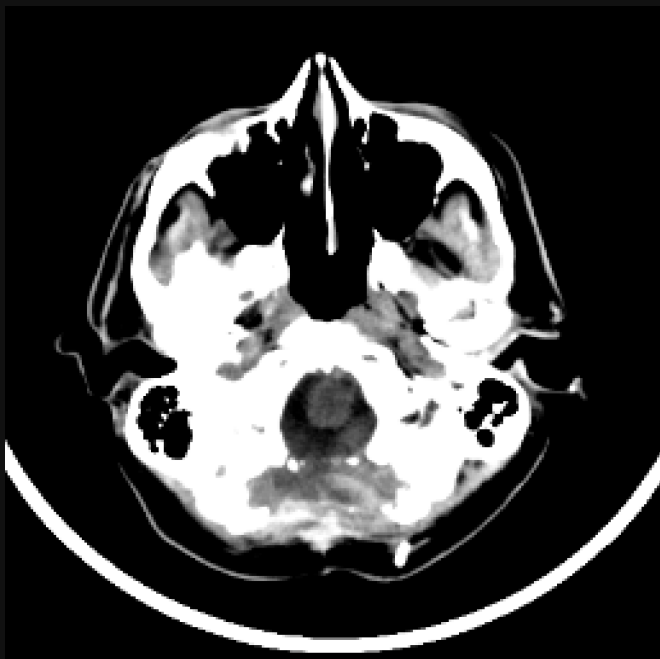

Axial (Center) Ground Truth



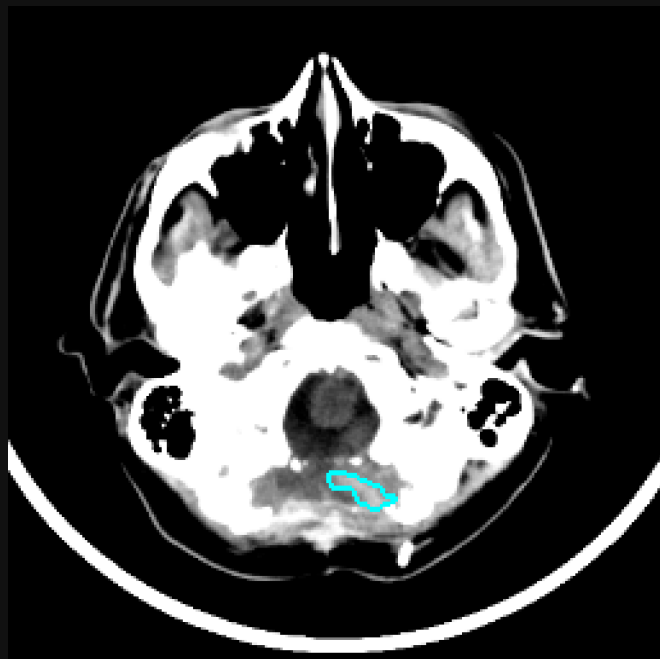

Axial (Center) Eval Composite



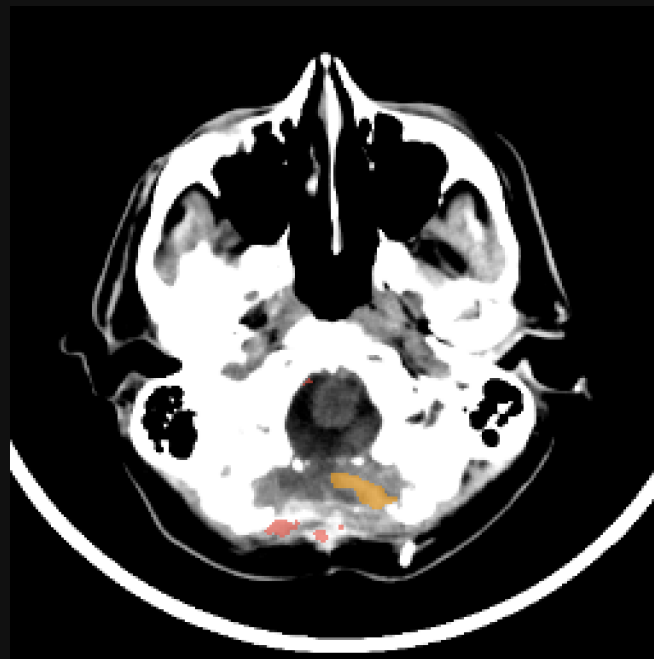

Axial (-3) Image



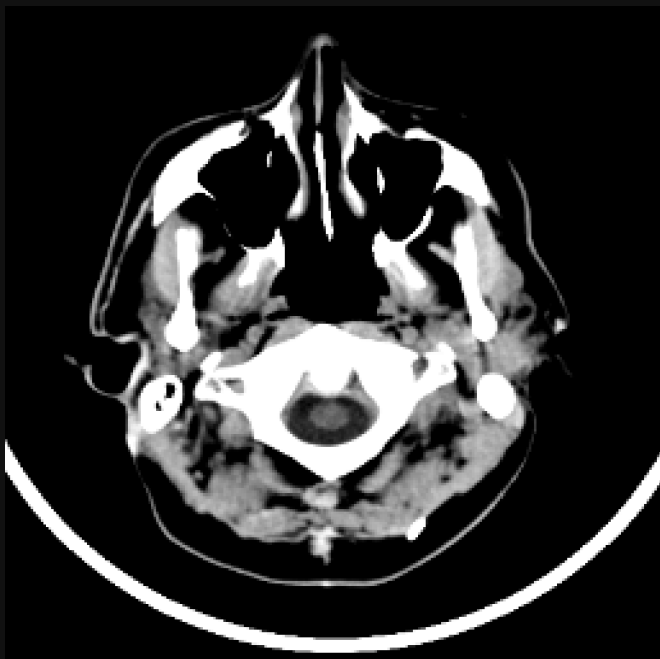

Axial (-3) Ground Truth



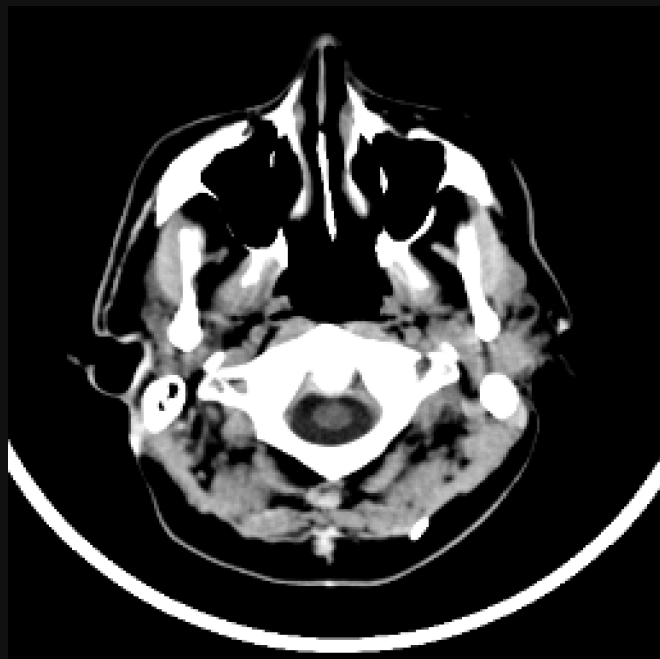

Axial (-3) Eval Composite

