Axial (+3) Image



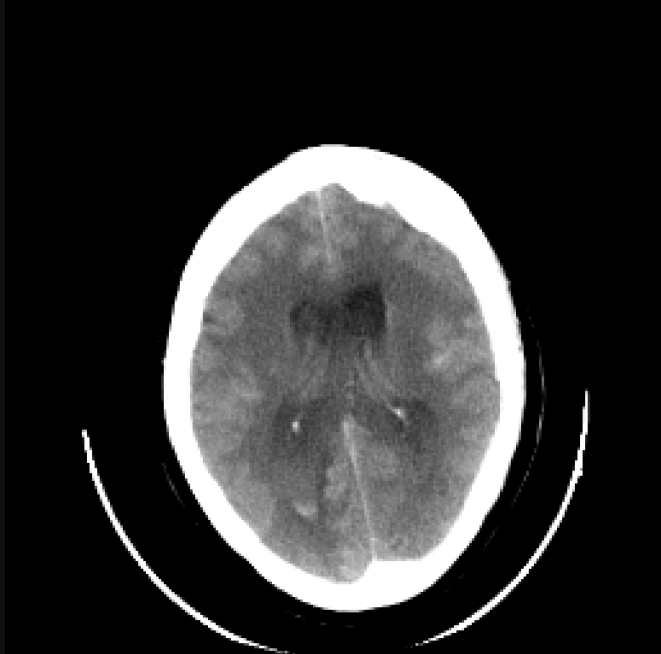

Axial (+3) Ground Truth



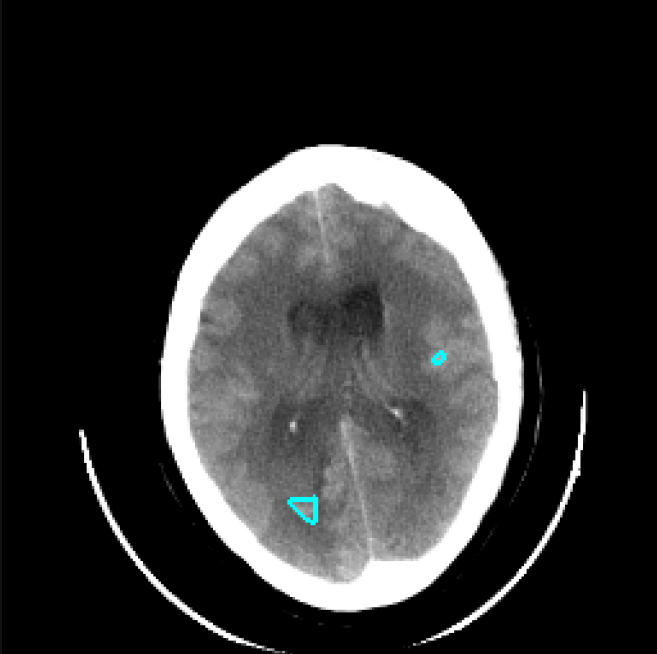

Axial (+3) Eval Composite



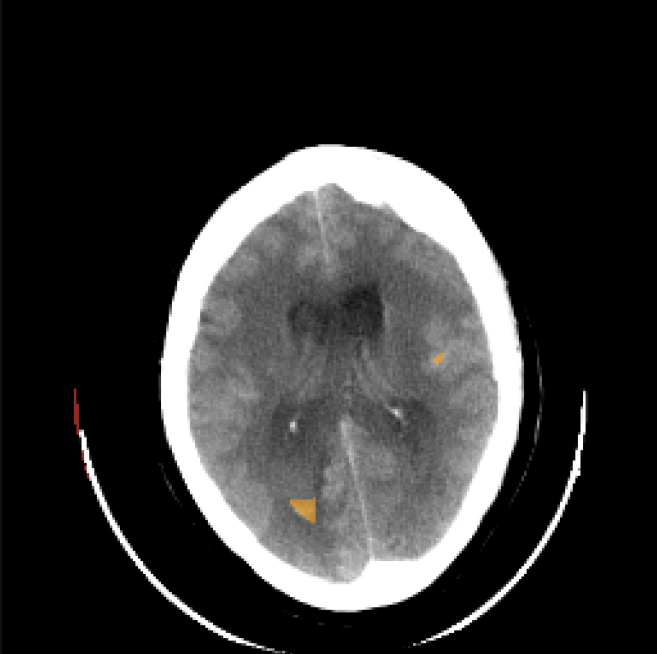

Patient: BHSD_0048
Dice: 0.0564 | IoU: 0.0290
Prec: 0.0417 | Rec: 0.0869 | Spec: 0.9980
TP:356 FP:8182 FN:3741 TN:4182025

GT Vol: 19.54 mL | Pred Vol: 40.71 mL
RVD: +108.4%
HD95: 71.45 mm | ASSD: 22.87 mm

Lesions GT/Pred: 10/7
Lesion Sens/Prec: 0.30/0.33

Optimal Thresh: 0.50 (Dice 0.0564)

Diagnosis:
Severe over-segmentation; spurious false-positive clusters present.
Multi-focal case: missed 7 of 10 distinct hemorrhage foci entirely, despite decent false-positive overlap on the detected ones. Boundary distance is large (HD95=71.4mm), indicating localized regions of substantial disagreement even where bulk overlap looks fine.

True Positive
False Positive
False Negative
Ground Truth

Axial (Center) Image



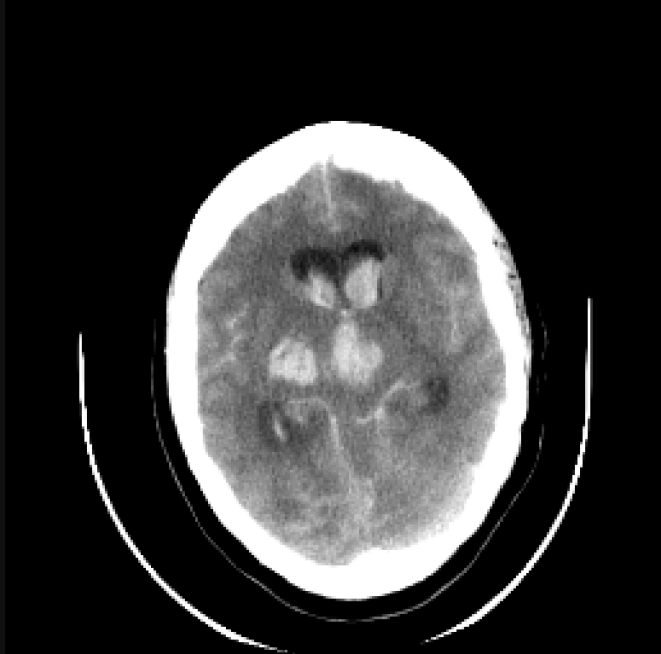

Axial (Center) Ground Truth



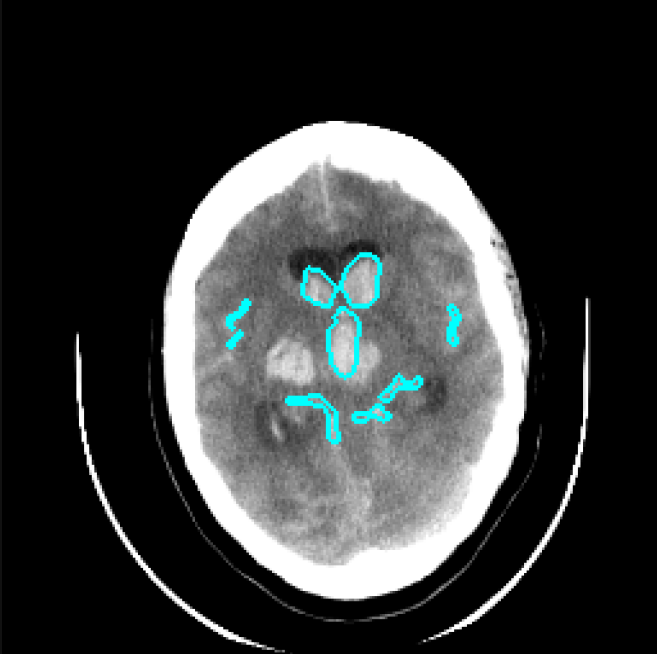

Axial (Center) Eval Composite



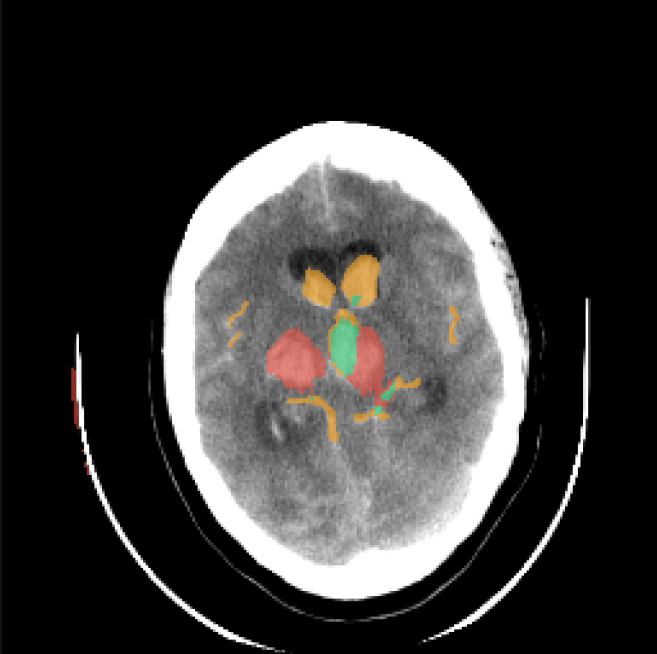

Axial (-3) Image



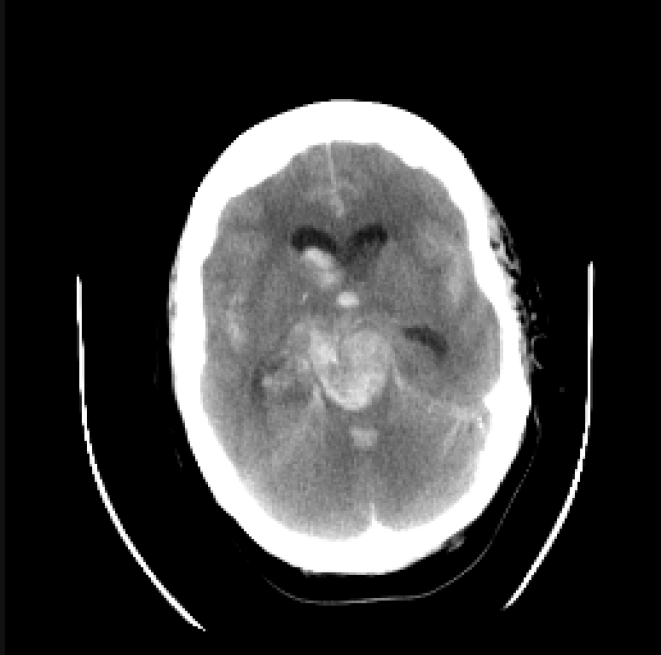

Axial (-3) Ground Truth



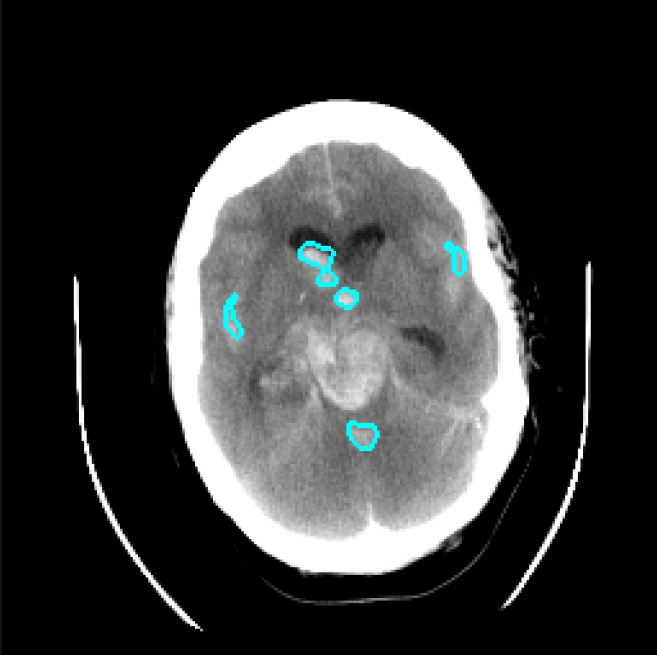

Axial (-3) Eval Composite

