

Axial (+3) Image



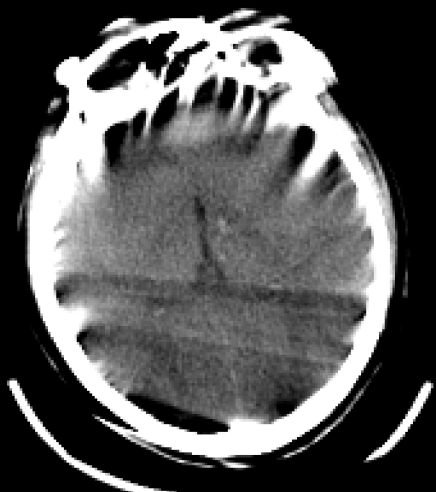

Axial (+3) Ground Truth



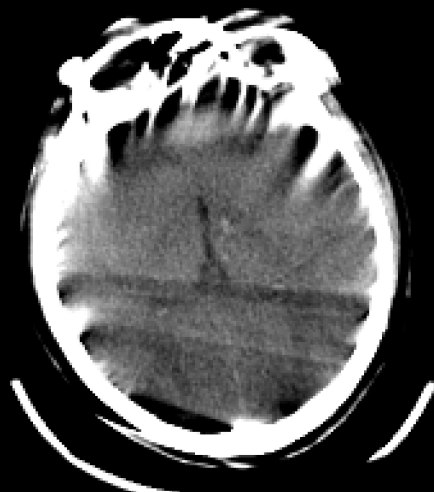

Axial (+3) Eval Composite



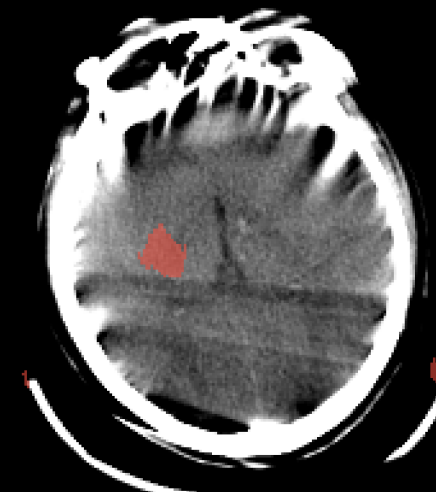

Patient: BHSD_0049
Dice: 0.0000 | IoU: 0.0000
Prec: 0.0000 | Rec: 0.0000 | Spec: 0.9998
TP:0 FP:942 FN:687 TN:4192675

GT Vol: 3.37 mL | Pred Vol: 4.62 mL
RVD: +37.1%
HD95: 100.40 mm | ASSD: 52.28 mm

Lesions GT/Pred: 2/4
Lesion Sens/Prec: 0.00/0.00

Optimal Thresh: 0.30 (Dice 0.0000)

Diagnosis:
Severe over-segmentation; spurious false-positive clusters present.
Main force-positive missed 2 of 2 distinct hemorrhage foci entirely, despite
contrast-enhanced overlap on the detected ones. Boundary distance is
large (HD95=100.4mm), indicating localized regions of substantial
disagreement even where bulk overlap looks fine.

Axial (Center) Image



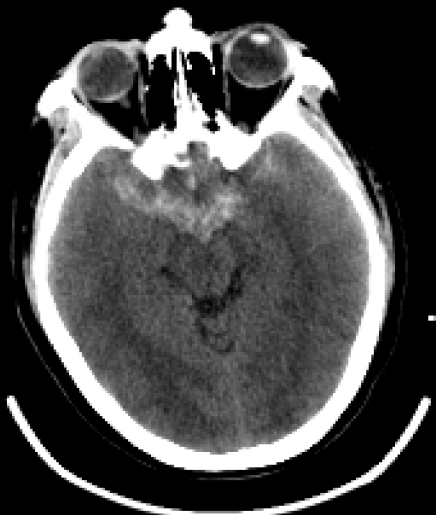

Axial (Center) Ground Truth



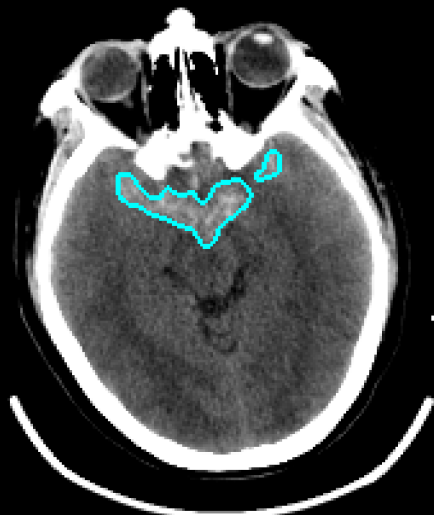

Axial (Center) Eval Composite



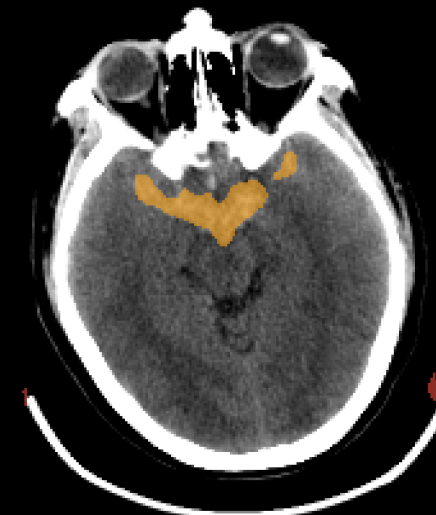

Axial (-3) Image



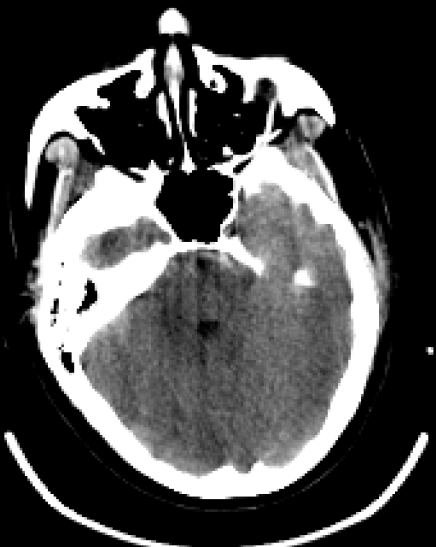

Axial (-3) Ground Truth



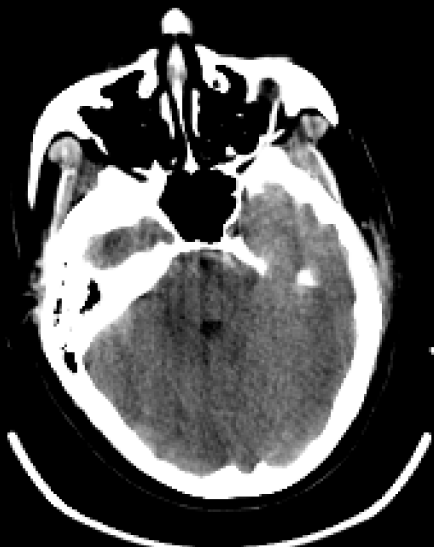

Axial (-3) Eval Composite

