

Axial (+3) Image



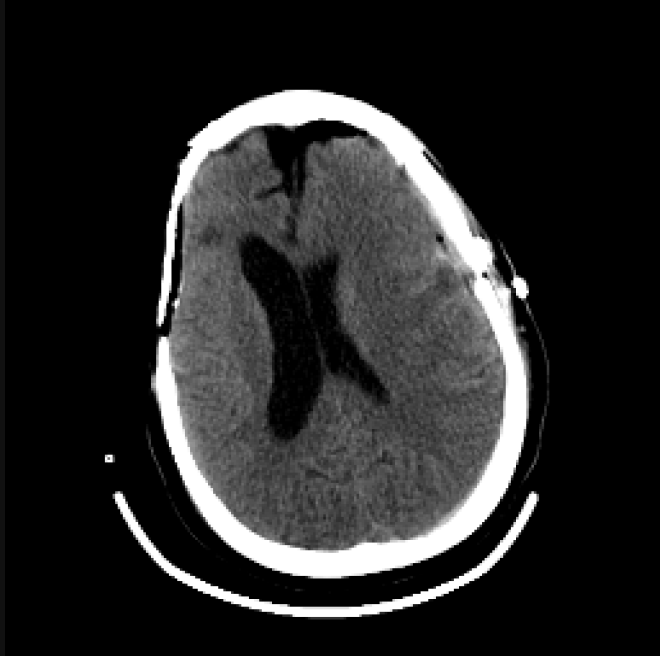

Axial (+3) Ground Truth



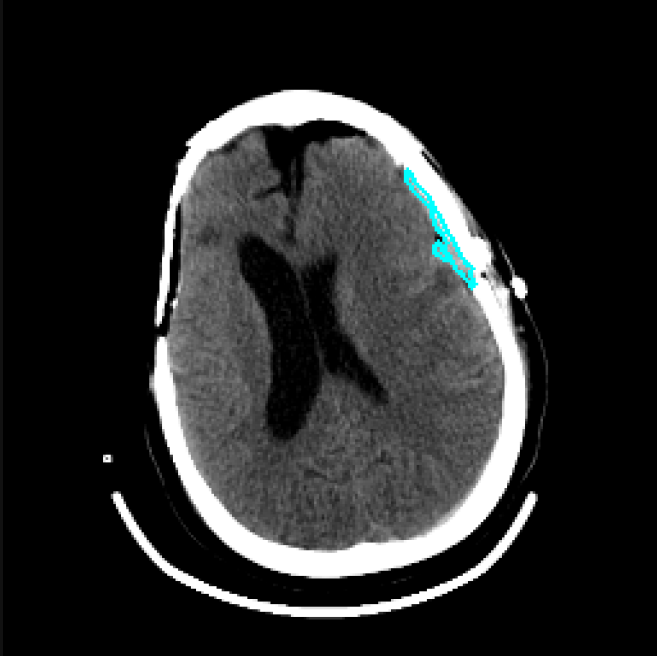

Axial (+3) Eval Composite



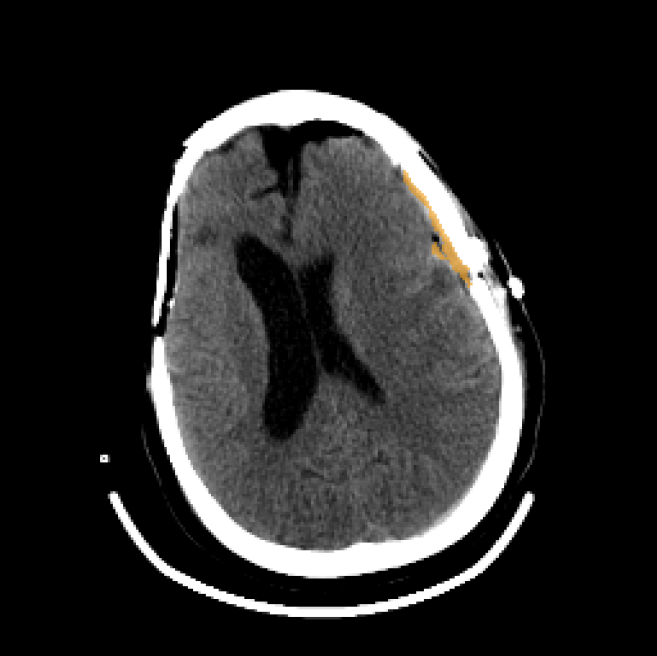

Patient: BHSD_0051
Dice: 0.0000 | IoU: 0.0000
Prec: 0.0000 | Rec: 0.0000 | Spec: 0.9999
TP:0 FP:608 FN:2713 TN:4190983

GT Vol: 13.30 mL | Pred Vol: 2.98 mL
RVD: -77.6%
HD95: 74.80 mm | ASSD: 40.73 mm

Lesions GT/Pred: 5/2
Lesion Sens/Prec: 0.00/0.00

Optimal Thresh: 0.30 (Dice 0.0000)

Diagnosis:
Severe under-segmentation; missed significant hemorrhage volume.
Multi-focal case: missed 5 of 5 distinct hemorrhage foci entirely, despite
detrimental pixel overlap on the detected ones. Boundary distance is
large (HD95=74.8mm), indicating localized regions of substantial
disagreement even where bulk overlap looks fine.

Legend:
True Positive
False Positive
False Negative
Ground Truth

Axial (Center) Image



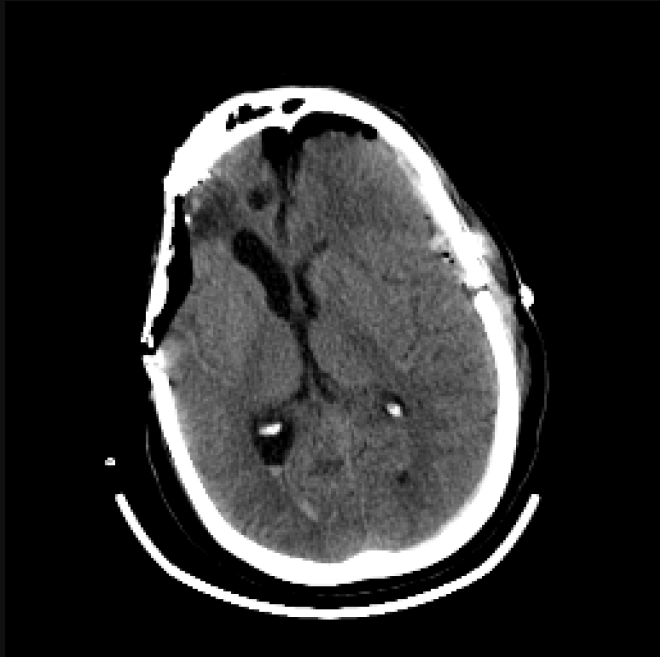

Axial (Center) Ground Truth



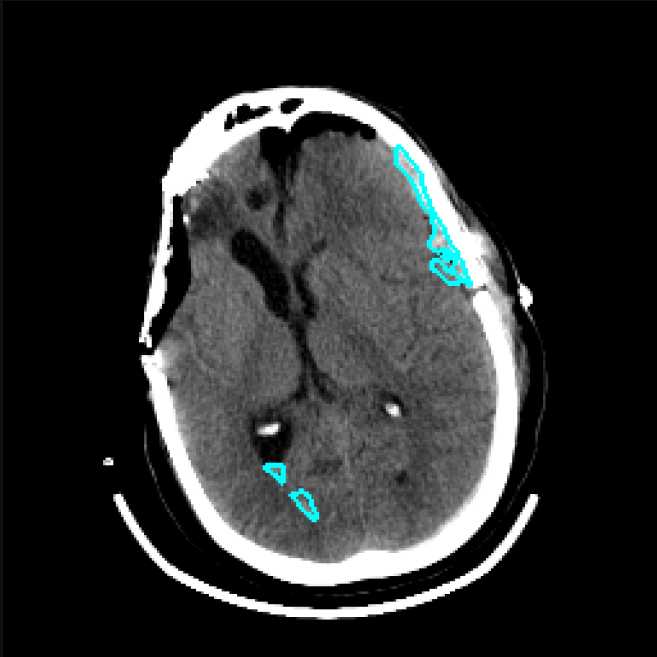

Axial (Center) Eval Composite



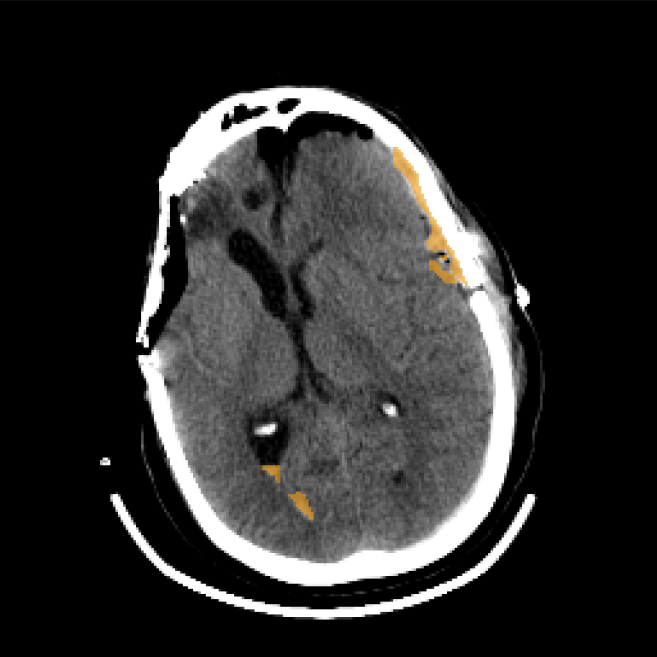

Axial (-3) Image



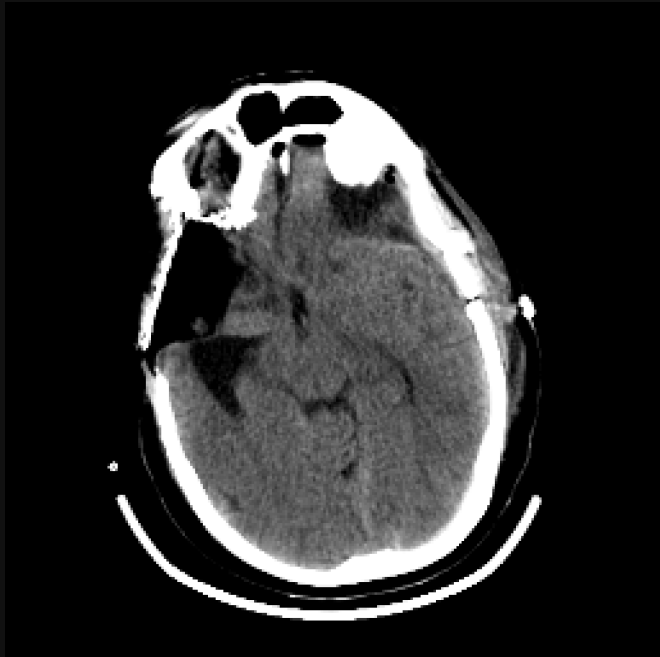

Axial (-3) Ground Truth



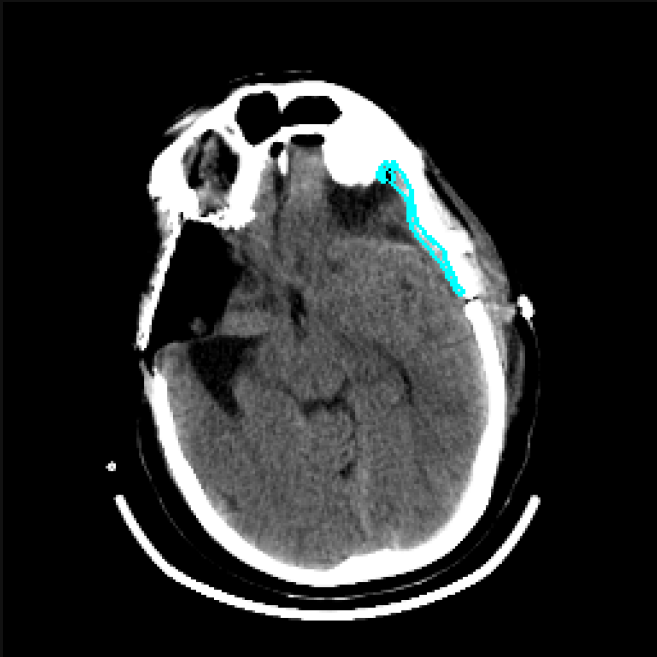

Axial (-3) Eval Composite

