Axial (+3) Image



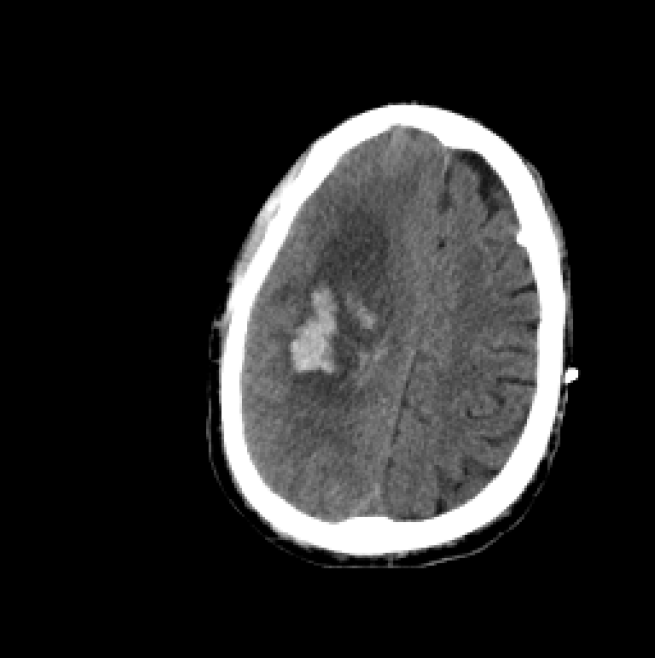

Axial (+3) Ground Truth



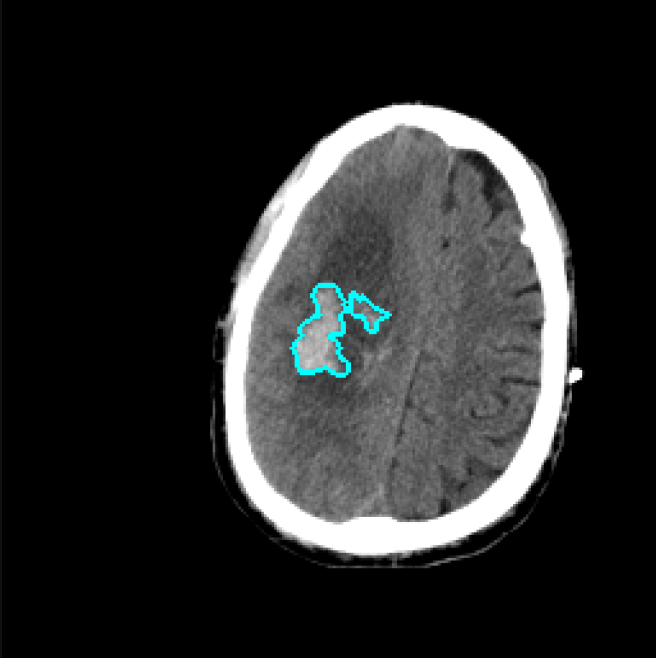

Axial (+3) Eval Composite



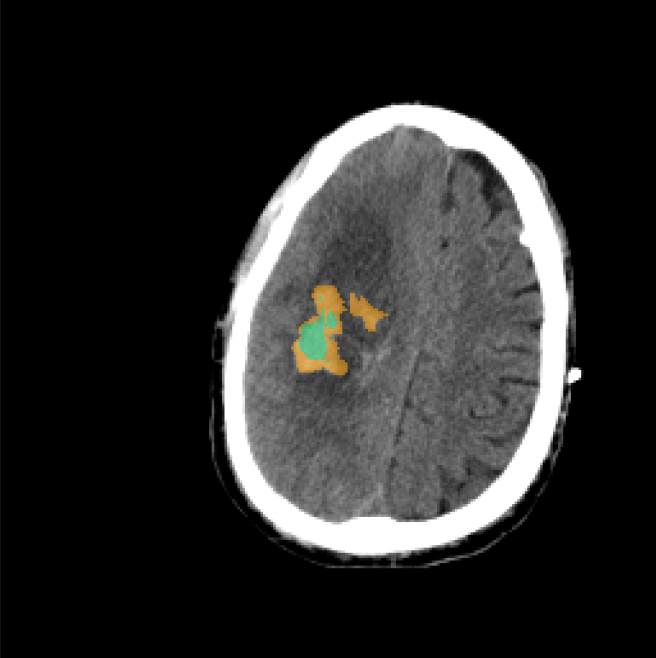

Patient: BHSD_0052
Dice: 0.6343 | IoU: 0.4644
Prec: 0.7224 | Rec: 0.5653 | Spec: 0.9992
TP:9029 FP:3469 FN:6943 TN:4174863

GT Vol: 76.16 mL | Pred Vol: 59.60 mL
RVD: -21.8%
HD95: 26.91 mm | ASSD: 5.70 mm

Lesions GT/Pred: 2/4
Lesion Sens/Prec: 0.50/0.25

Optimal Thresh: 0.30 (Dice 0.6364)

Diagnosis:
Tendency toward under-segmentation; missing lesion boundaries.
Multi-focal case: missed 1 of 2 distinct hemorrhage foci entirely, despite decent false positive overlap on the detected ones. Boundary distance is large (HD95=26.9mm), indicating localized regions of substantial disagreement even where bulk overlap looks fine.

True Positive

False Positive

False Negative

Ground Truth

Axial (Center) Image



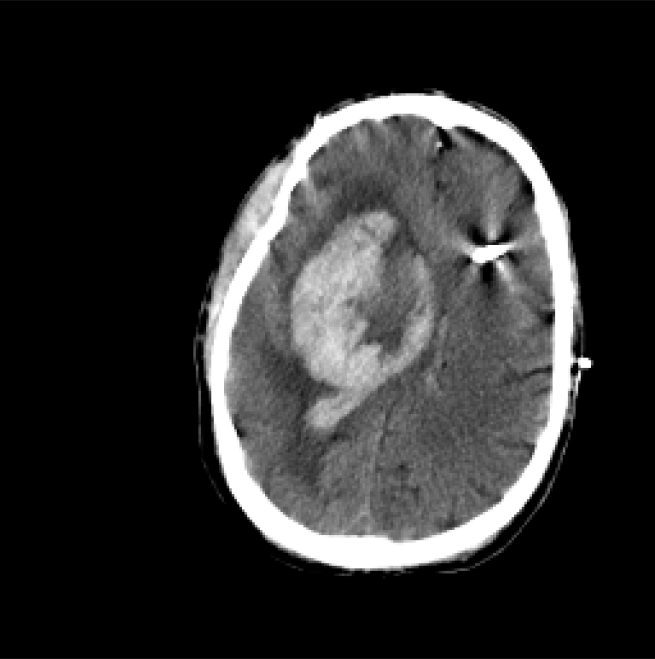

Axial (Center) Ground Truth



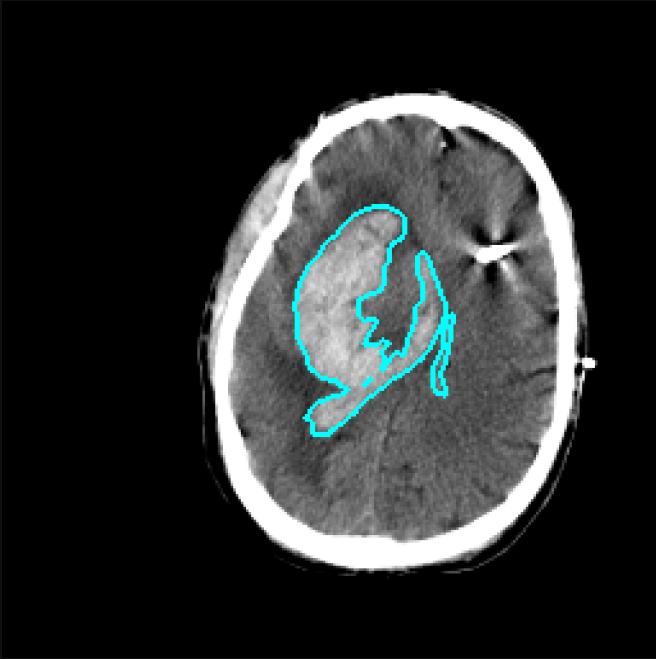

Axial (Center) Eval Composite



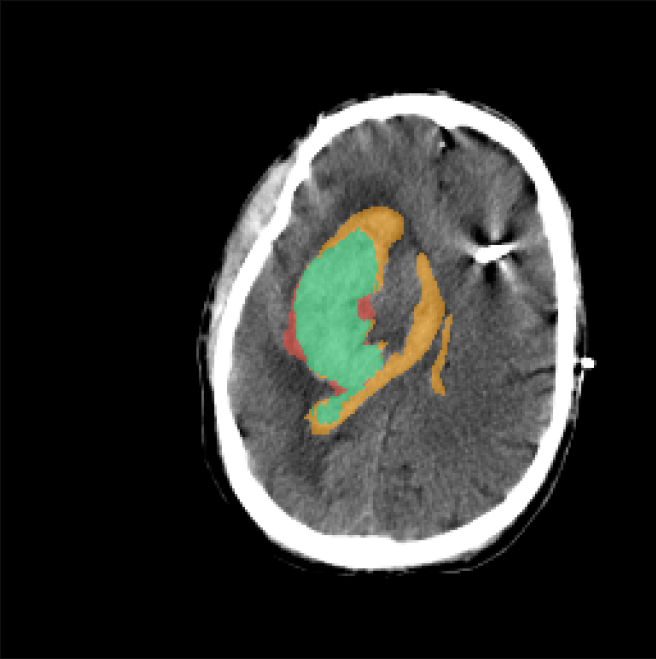

Axial (-3) Image



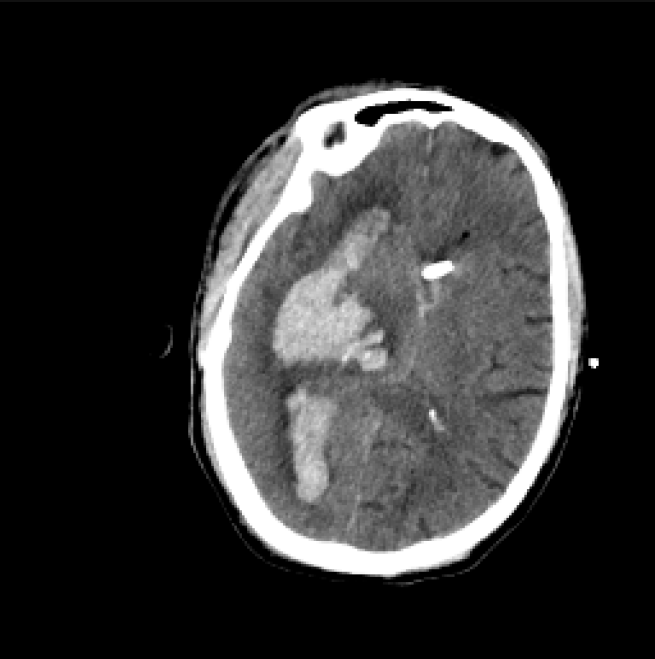

Axial (-3) Ground Truth



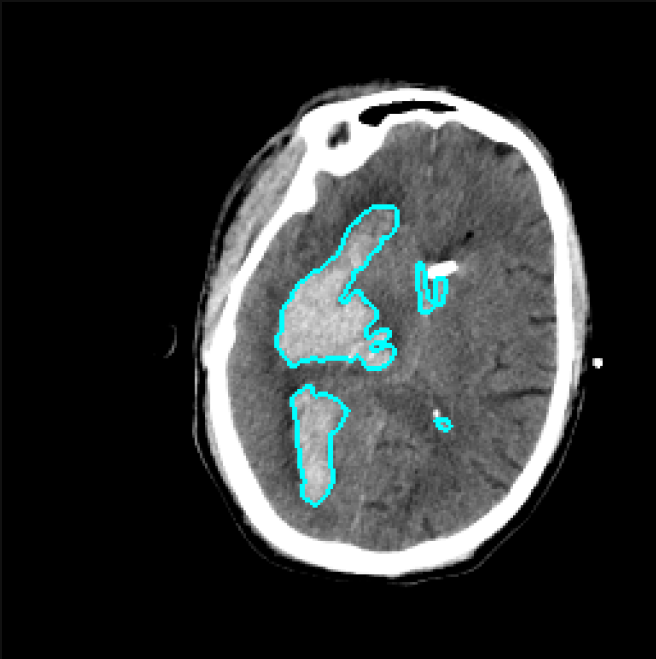

Axial (-3) Eval Composite

