Axial (+3) Image



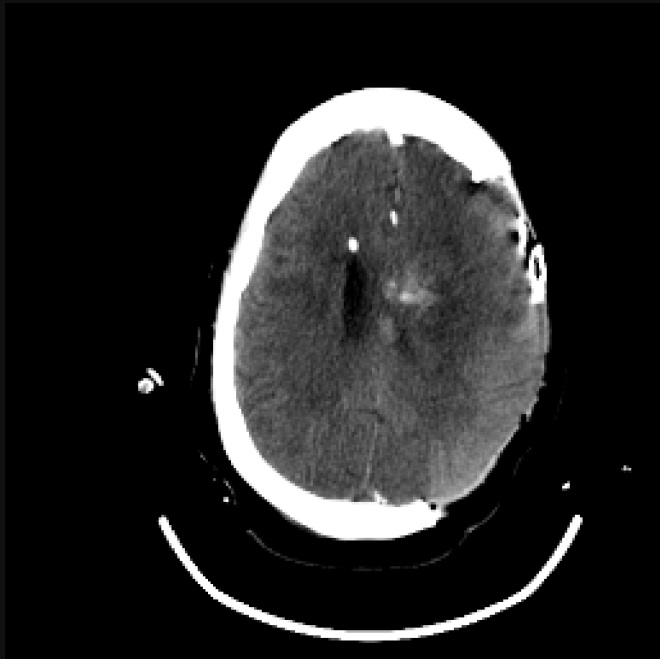

Axial (+3) Ground Truth



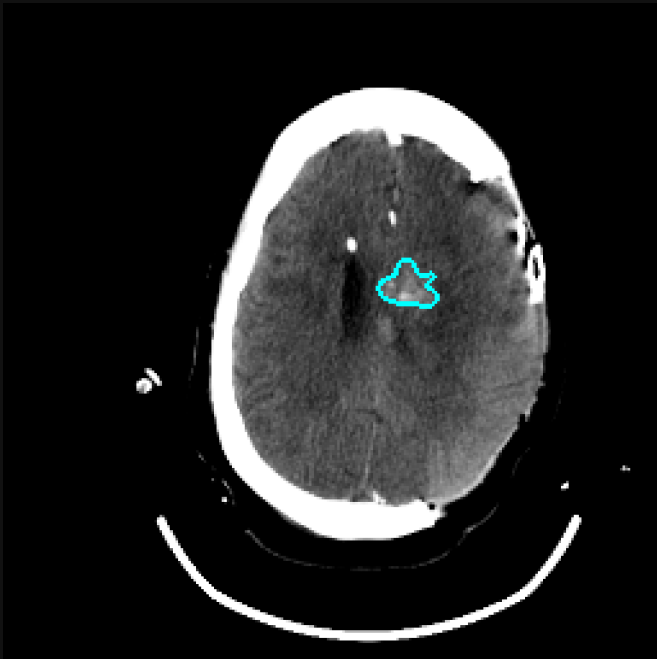

Axial (+3) Eval Composite



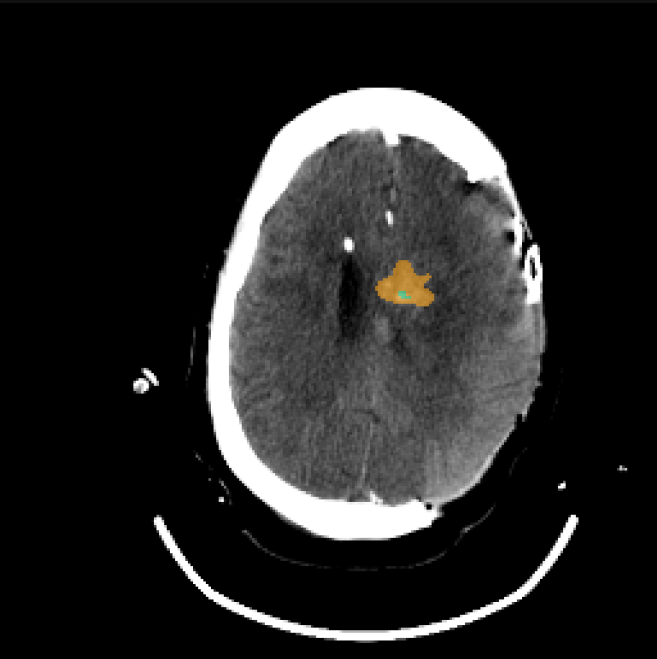

Patient: BHSD_0054
Dice: 0.6137 | IoU: 0.4427
Prec: 0.7973 | Rec: 0.4988 | Spec: 0.9998
TP:3363 FP:855 FN:3379 TN:4186707

GT Vol: 33.05 mL | Pred Vol: 20.68 mL
RVD: -37.4%
HD95: 90.55 mm | ASSD: 12.74 mm

Lesions GT/Pred: 4/4
Lesion Sens/Prec: 0.25/0.25

Optimal Thresh: 0.30 (Dice 0.6158)

Diagnosis:
Severe under-segmentation; missed significant hemorrhage volume.
Multi-focal case: missed 3 of 4 distinct hemorrhage foci entirely, despite
detrimental pixel-level overlap on the detected ones. Boundary distance is
large (HD95=90.6mm), indicating localized regions of substantial
disagreement even where bulk overlap looks fine.

Legend:
Green: True Positive
Red: False Positive
Orange: False Negative
Cyan: Ground Truth

Axial (Center) Image



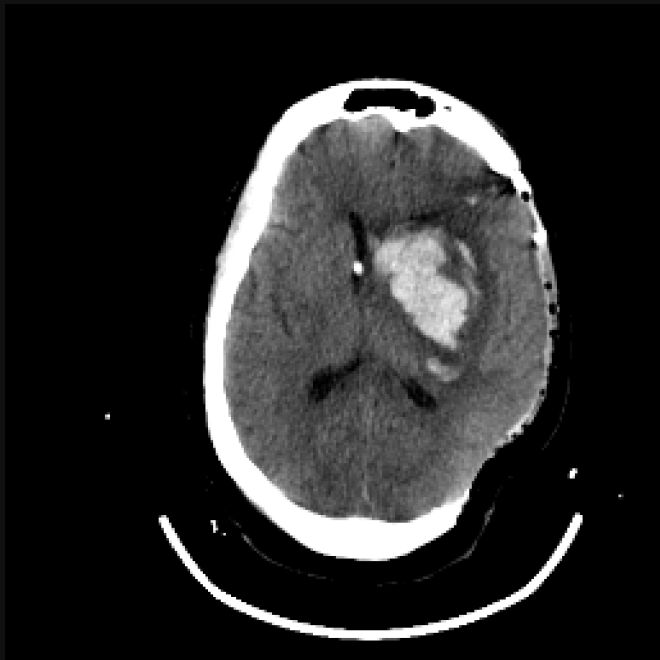

Axial (Center) Ground Truth



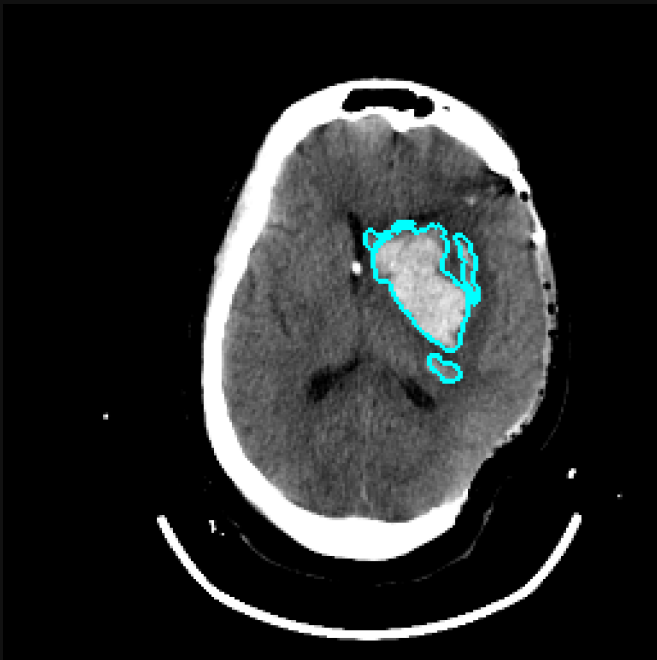

Axial (Center) Eval Composite



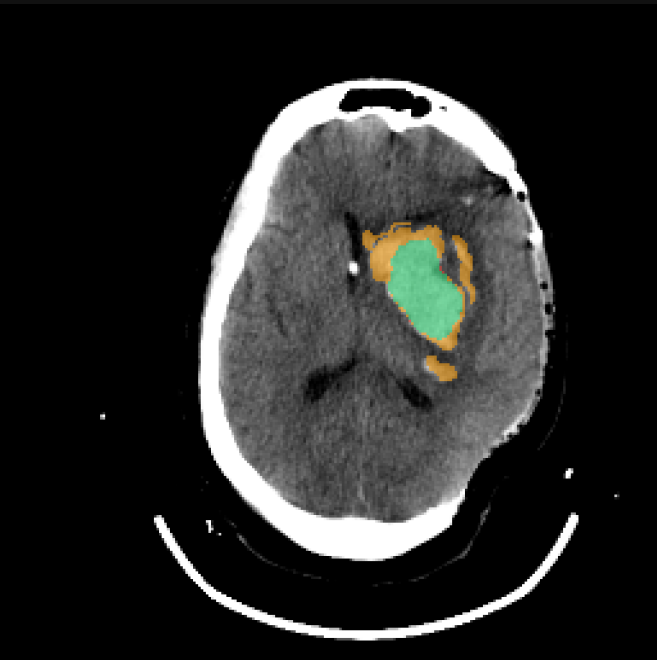

Axial (-3) Image



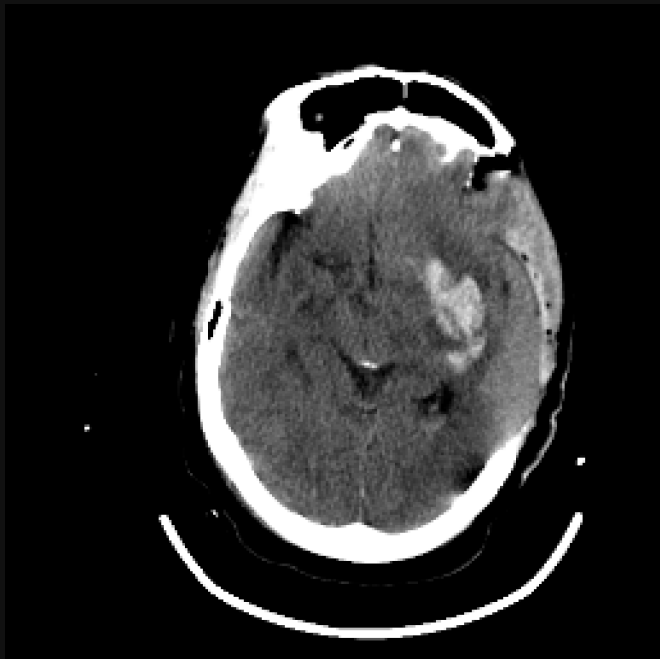

Axial (-3) Ground Truth



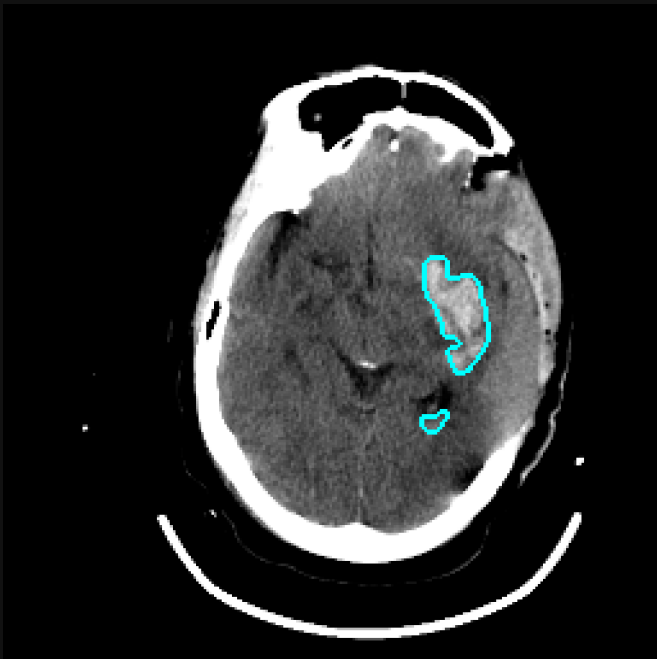

Axial (-3) Eval Composite

