Axial (+3) Image



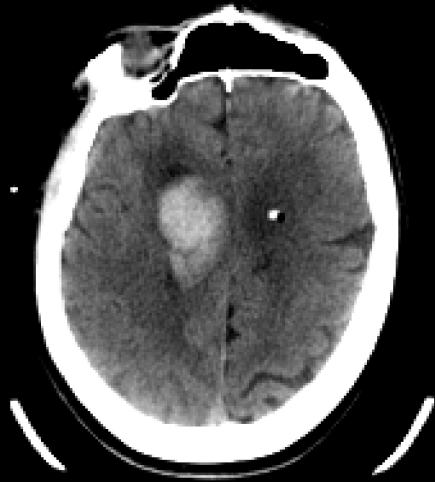

Axial (+3) Ground Truth



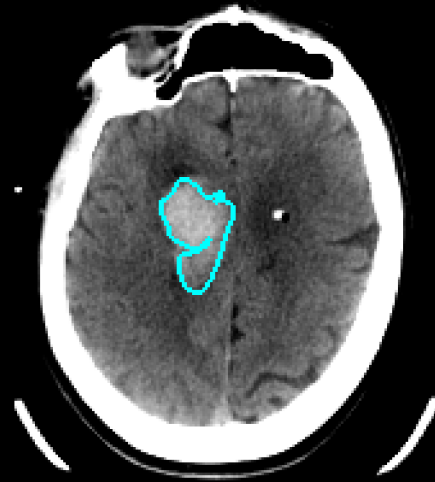

Axial (+3) Eval Composite



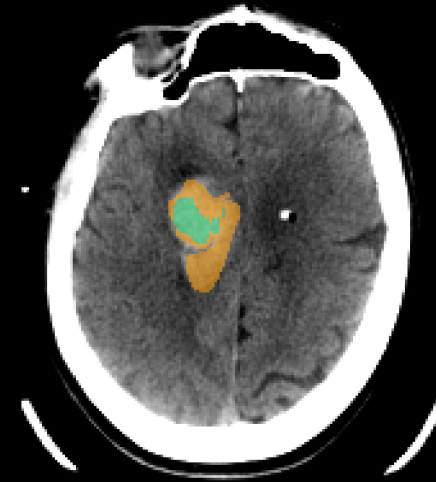

Patient: BHSD_0055
Dice: 0.3691 | IoU: 0.2263
Prec: 0.7857 | Rec: 0.2412 | Spec: 0.9998
TP:2724 FP:743 FN:8568 TN:4182269

GT Vol: 55.36 mL | Pred Vol: 17.00 mL
RVD: -69.3%
HD95: 38.40 mm | ASSD: 4.06 mm

Lesions GT/Pred: 3/4
Lesion Sens/Prec: 0.67/0.67

Optimal Thresh: 0.30 (Dice 0.4048)

Diagnosis:
Severe under-segmentation; missed significant hemorrhage volume.
Main focus missed 1 of 3 distinct hemorrhage foci entirely, despite
contrast level overlap on the detected ones. Boundary distance is
large (HD95 = 38.4mm), indicating localized regions of substantial
disagreement even where bulk overlap looks fine.

Axial (Center) Image



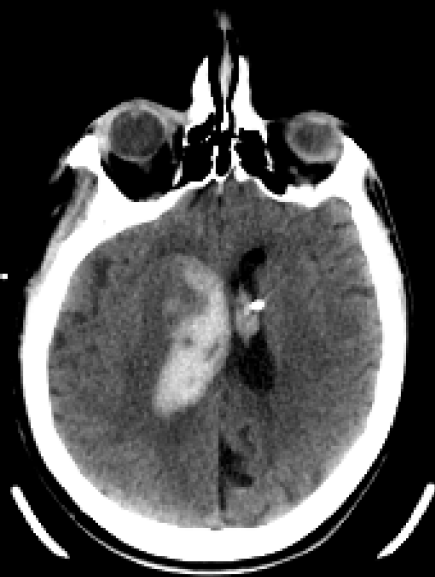

Axial (Center) Ground Truth



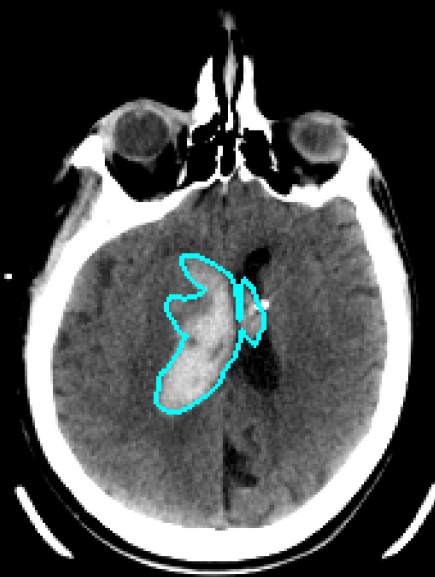

Axial (Center) Eval Composite



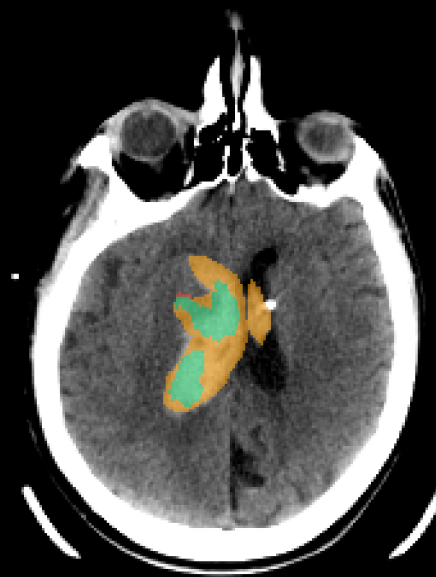

Axial (-3) Image



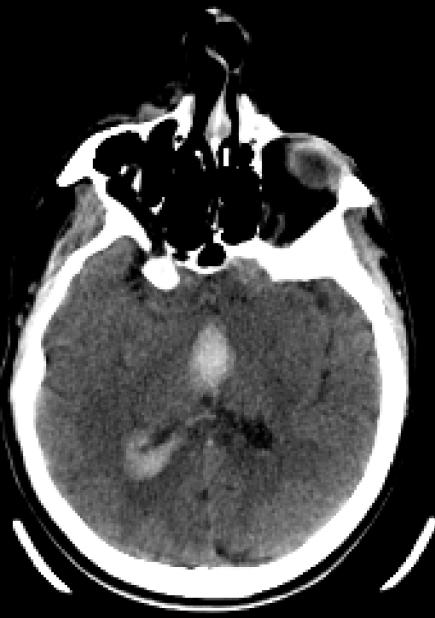

Axial (-3) Ground Truth



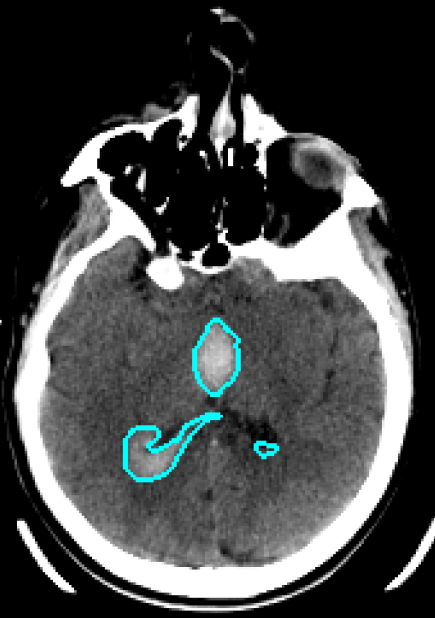

Axial (-3) Eval Composite

