Axial (+3) Image



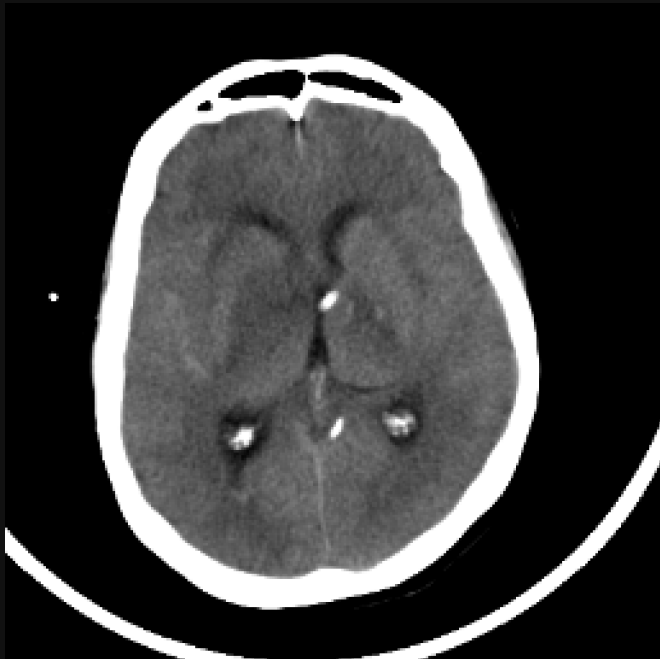

Axial (+3) Ground Truth



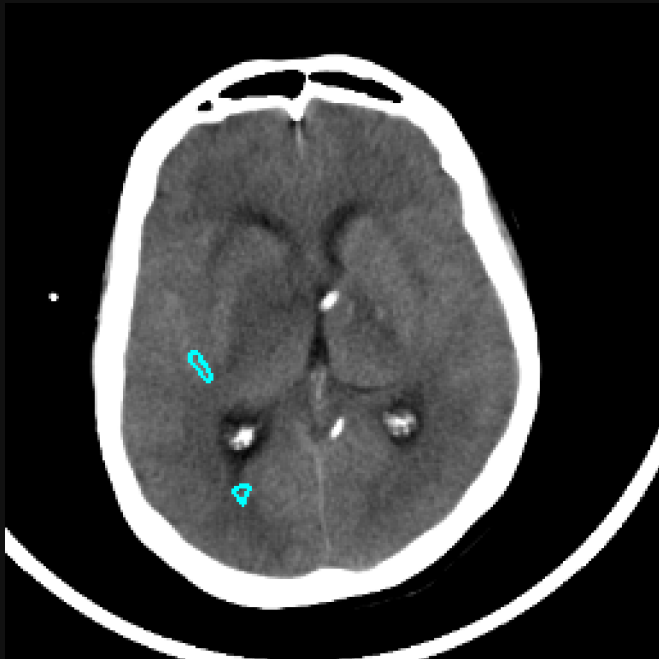

Axial (+3) Eval Composite



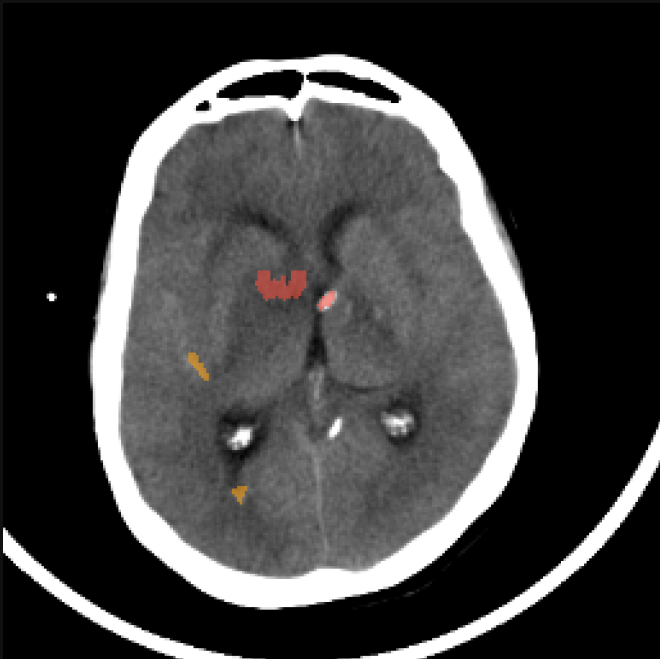

Patient: BHSD_0057
Dice: 0.0270 | IoU: 0.0137
Prec: 0.0144 | Rec: 0.2200 | Spec: 0.9975
TP:152 FP:10437 FN:539 TN:4183176

GT Vol: 2.57 mL | Pred Vol: 39.46 mL
RVD: +1432.4%
HD95: 63.37 mm | ASSD: 28.89 mm

Lesions GT/Pred: 3/3
Lesion Sens/Prec: 0.33/0.25

Optimal Thresh: 0.70 (Dice 0.0285)

Diagnosis:
Severe over-segmentation; spurious false-positive clusters present.
Multi-focal case: missed 2 of 3 distinct hemorrhage foci entirely, despite dense pixel-level overlap on the detected ones. Boundary distance is large (HD95=63.4mm), indicating localized regions of substantial disagreement even where bulk overlap looks fine.

Legend:
True Positive
False Positive
False Negative
Ground Truth

Axial (Center) Image



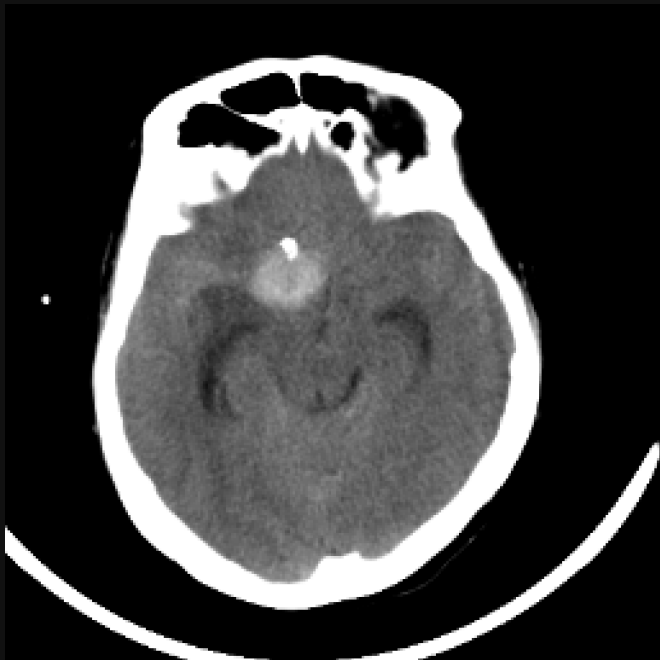

Axial (Center) Ground Truth



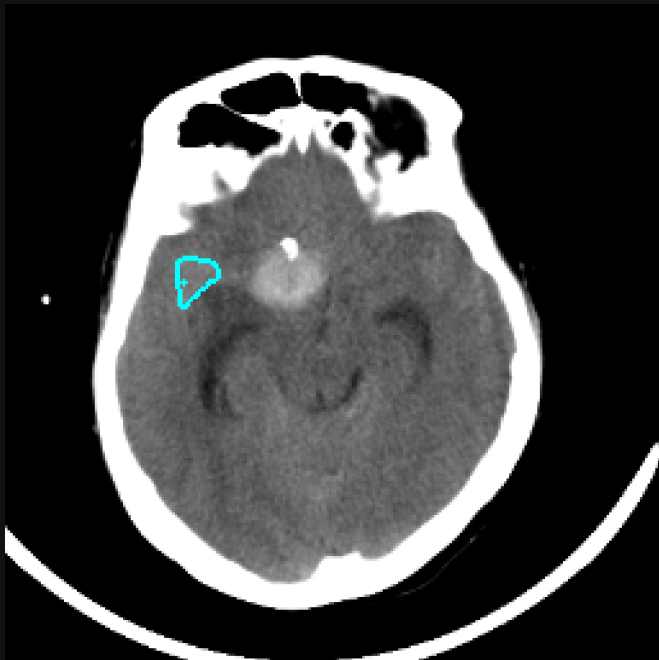

Axial (Center) Eval Composite



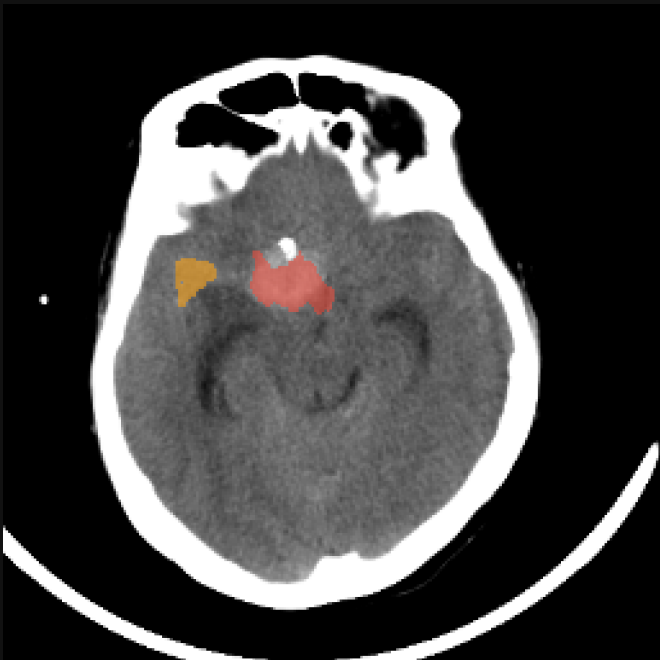

Axial (-3) Image



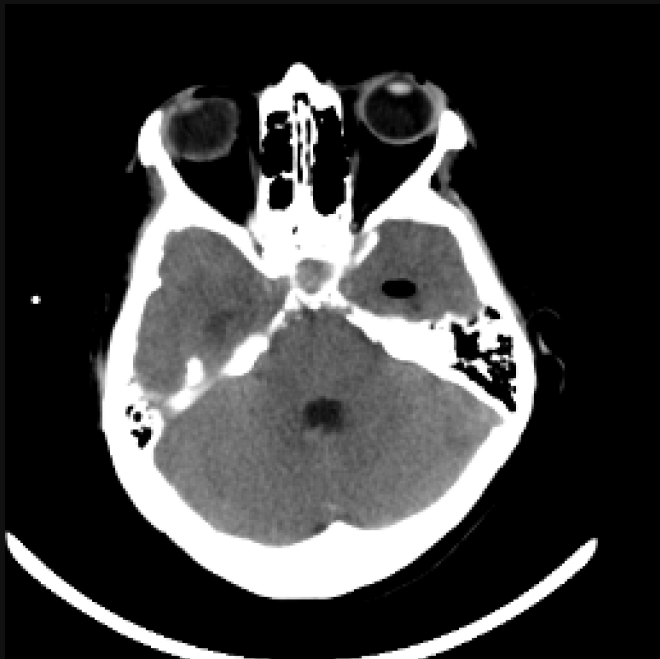

Axial (-3) Ground Truth



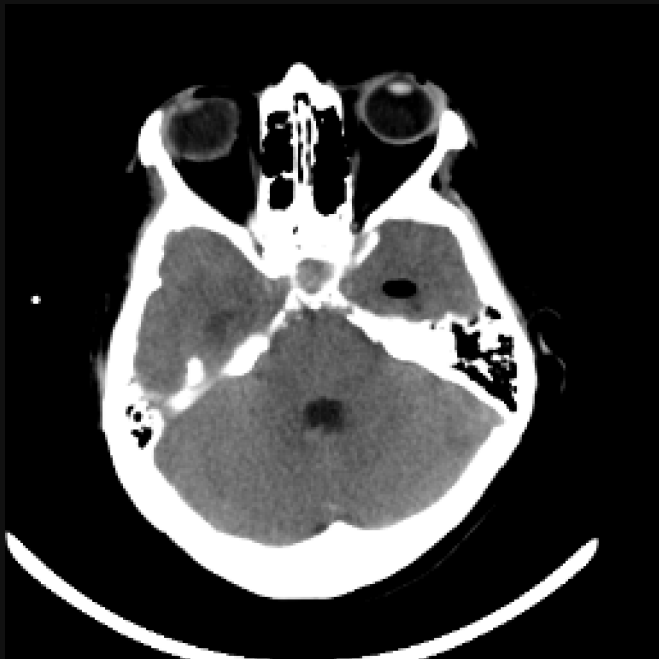

Axial (-3) Eval Composite

