Axial (+3) Image



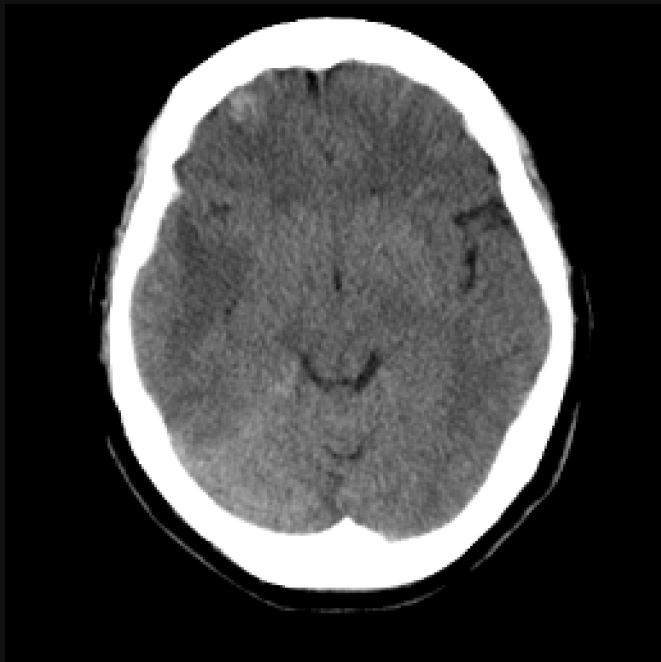

Axial (+3) Ground Truth



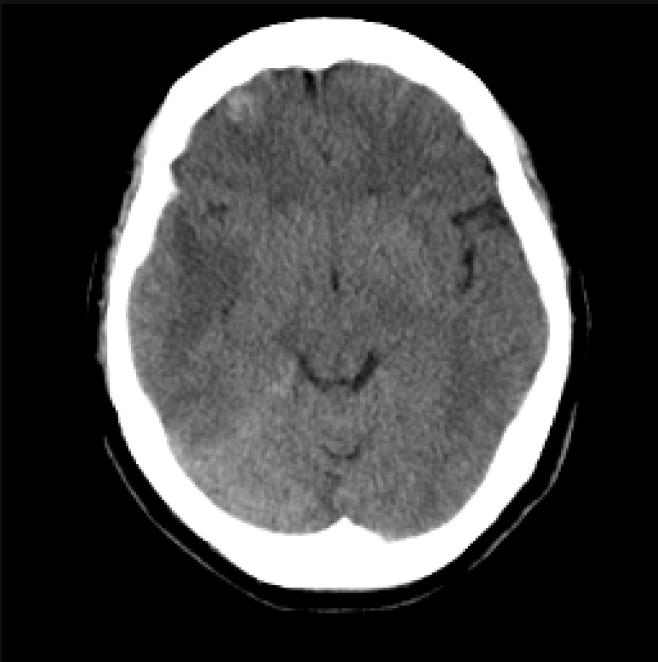

Axial (+3) Eval Composite



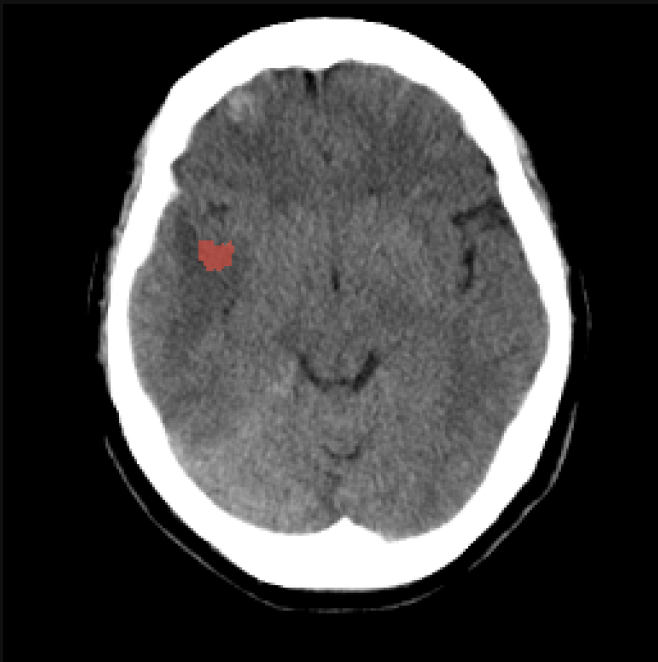

Patient: BHSD_0058
Dice: 0.0000 | IoU: 0.0000
Prec: 0.0000 | Rec: 0.0000 | Spec: 0.9988
TP:0 FP:5072 FN:211 TN:4189021

GT Vol: 0.68 mL | Pred Vol: 16.42 mL
RVD: +2303.8%
HD95: 63.16 mm | ASSD: 51.68 mm

Lesions GT/Pred: 1/4
Lesion Sens/Prec: 0.00/0.00

Optimal Thresh: 0.30 (Dice 0.0000)

Diagnosis:
Model struggled on a small lesion (GT volume 0.68 mL) — low Dice here is partly a size-effect artifact, not purely a model failure. Boundary distance is large (HD95=63.2mm), indicating localized regions of substantial disagreement even where bulk overlap looks fine.

True Positive

False Positive

False Negative

Ground Truth

Axial (Center) Image



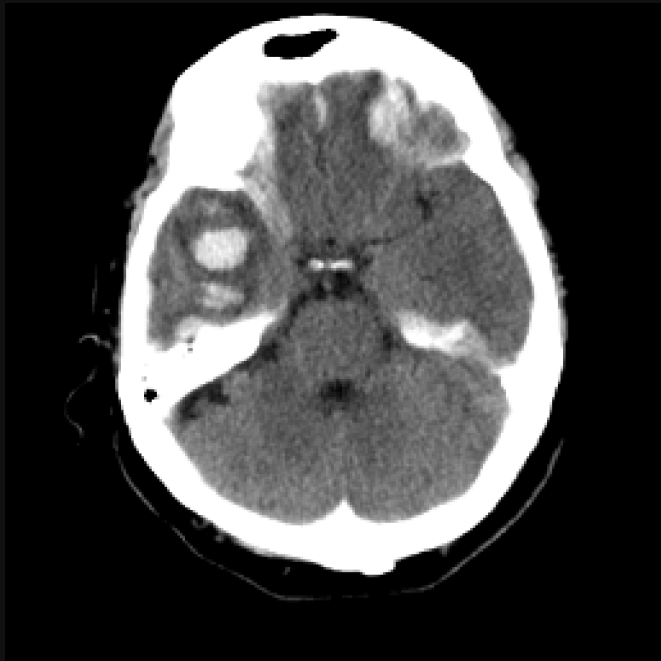

Axial (Center) Ground Truth



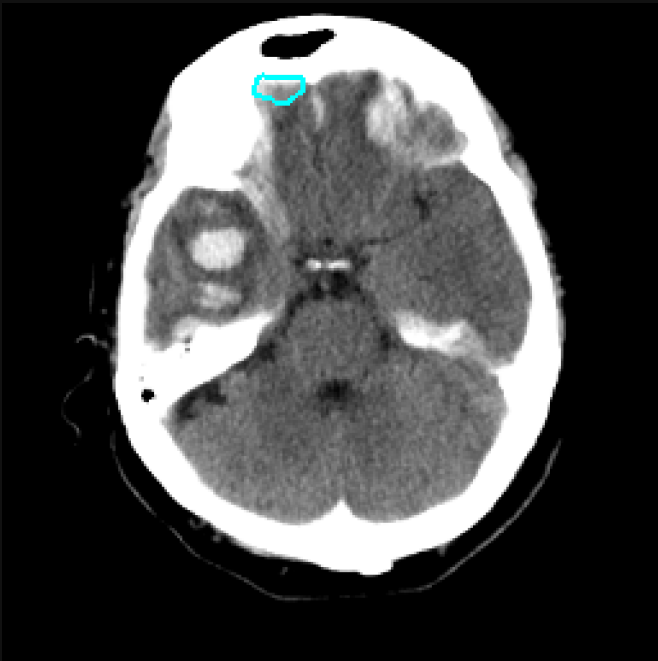

Axial (Center) Eval Composite



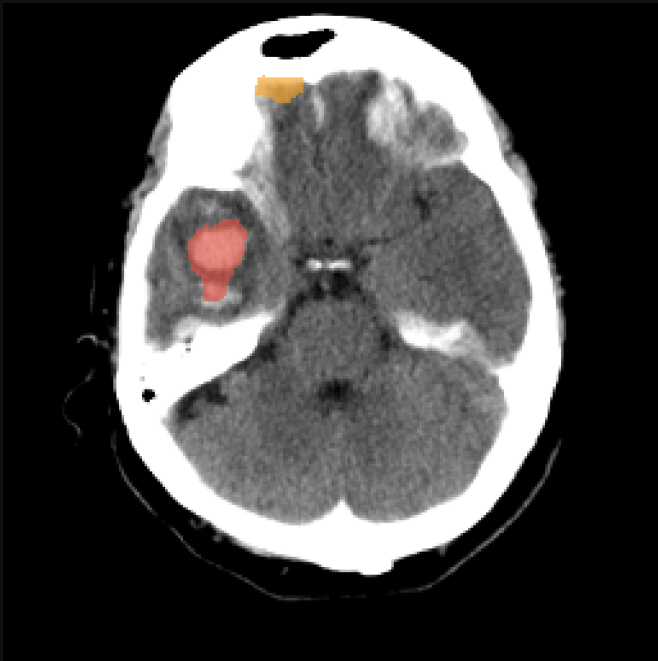

Axial (-3) Image



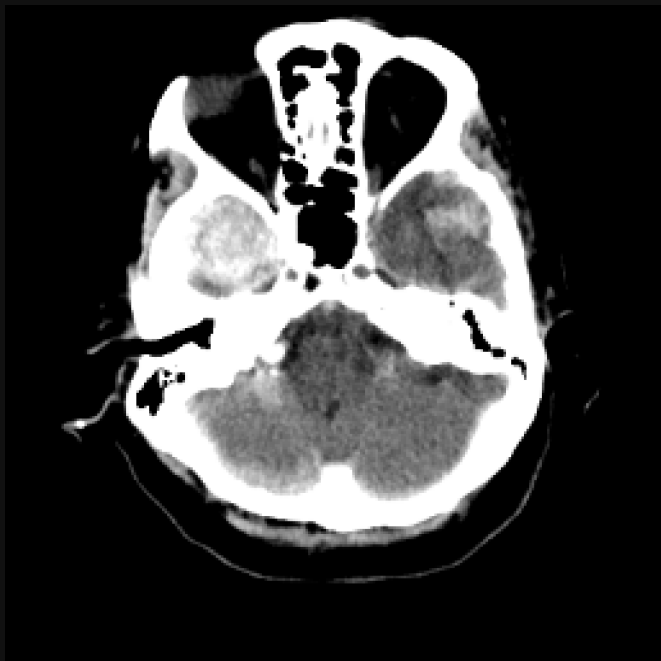

Axial (-3) Ground Truth



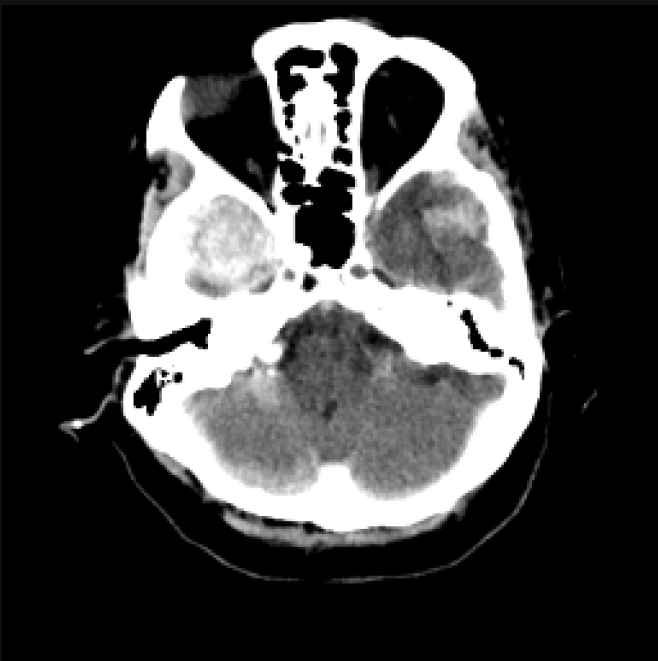

Axial (-3) Eval Composite

