Axial (+3) Image



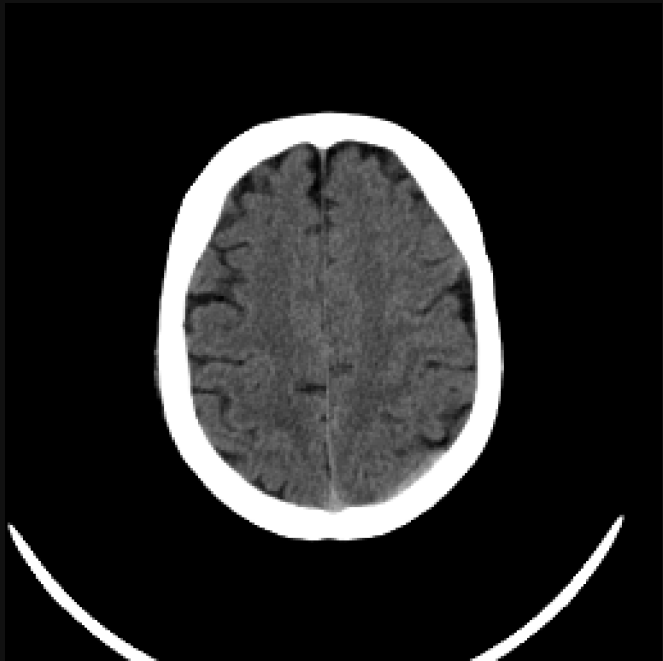

Axial (+3) Ground Truth



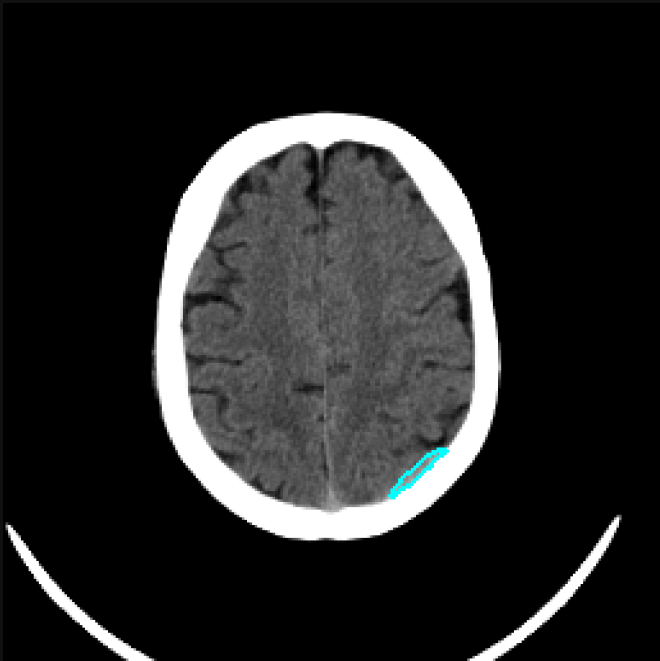

Axial (+3) Eval Composite



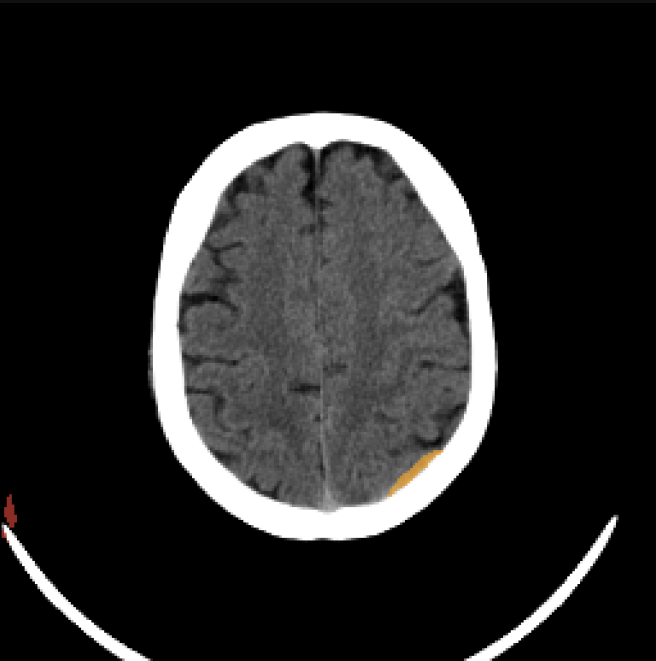

Patient: BHSD_0059
Dice: 0.0000 | IoU: 0.0000
Prec: 0.0000 | Rec: 0.0000 | Spec: 0.9997
TP:0 FP:1124 FN:1249 TN:4191931

GT Vol: 5.96 mL | Pred Vol: 5.36 mL
RVD: -10.0%
HD95: 143.24 mm | ASSD: 127.34 mm

Lesions GT/Pred: 4/7
Lesion Sens/Prec: 0.00/0.00

Optimal Thresh: 0.30 (Dice 0.0000)

Diagnosis:
Severe under-segmentation; missed significant hemorrhage volume.
Multi-focal case: missed 4 of 4 distinct hemorrhage foci entirely, despite
distant pixel-level overlap on the detected ones. Boundary distance is
large (HD95=143.2mm), indicating localized regions of substantial
disagreement even where bulk overlap looks fine.

Legend:
True Positive
False Positive
False Negative
Ground Truth

Axial (Center) Image



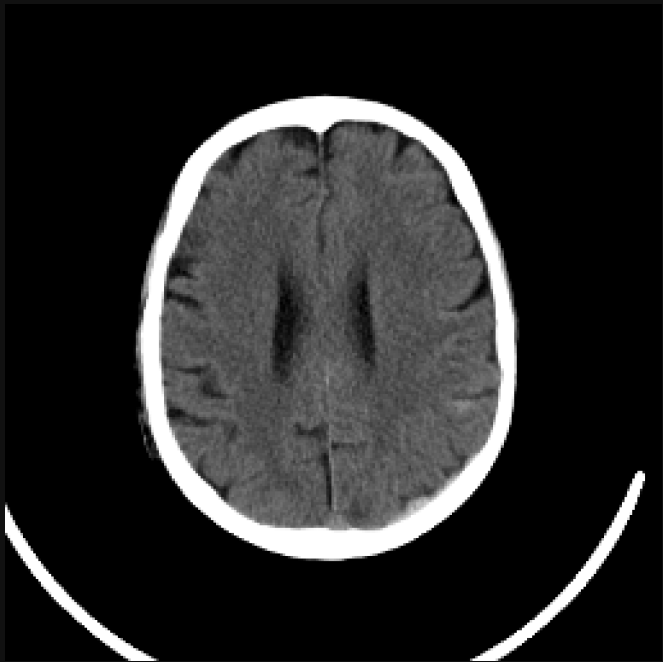

Axial (Center) Ground Truth



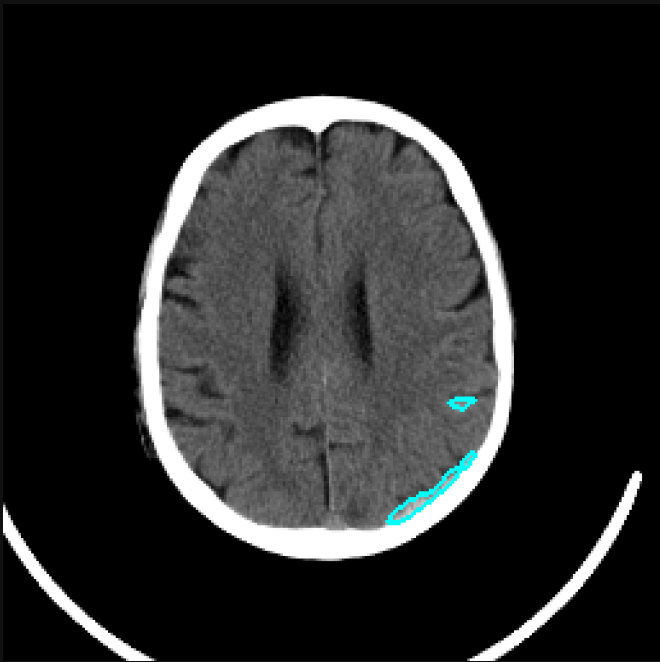

Axial (Center) Eval Composite



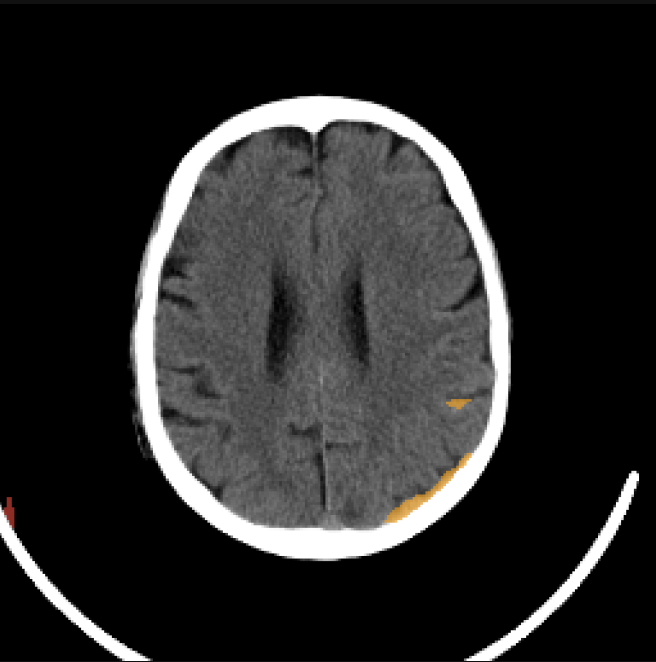

Axial (-3) Image



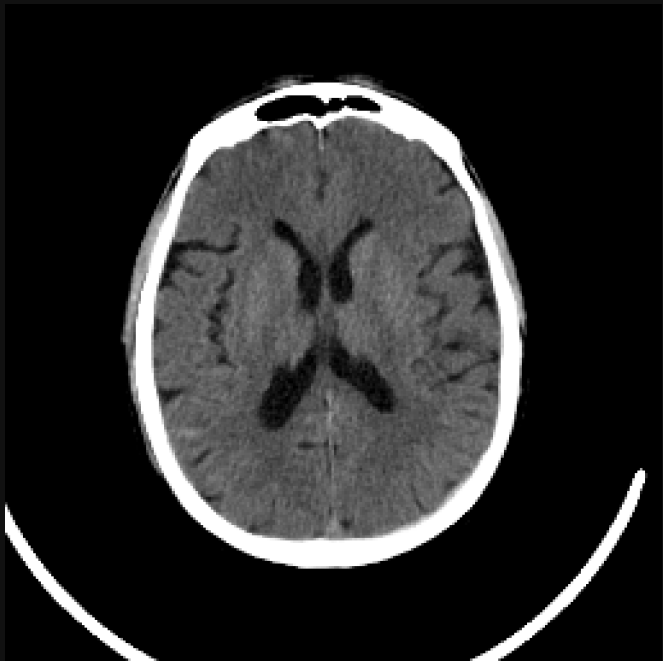

Axial (-3) Ground Truth



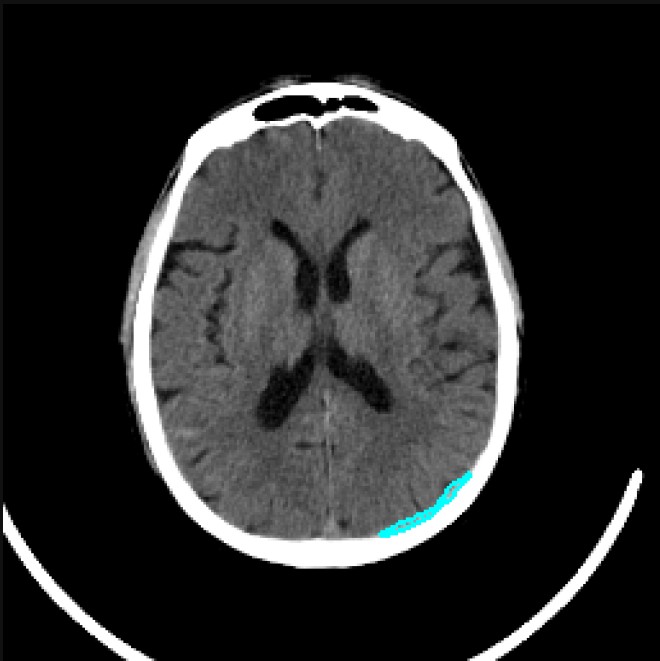

Axial (-3) Eval Composite

