

Axial (+3) Image



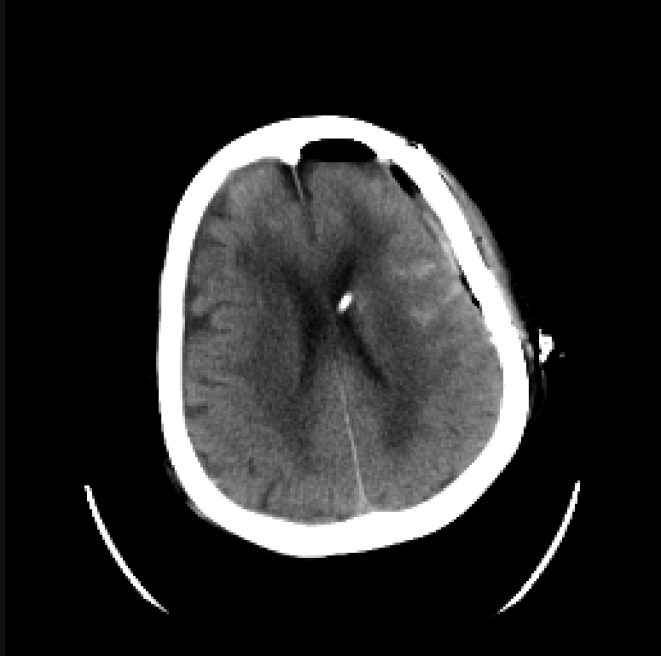

Axial (+3) Ground Truth



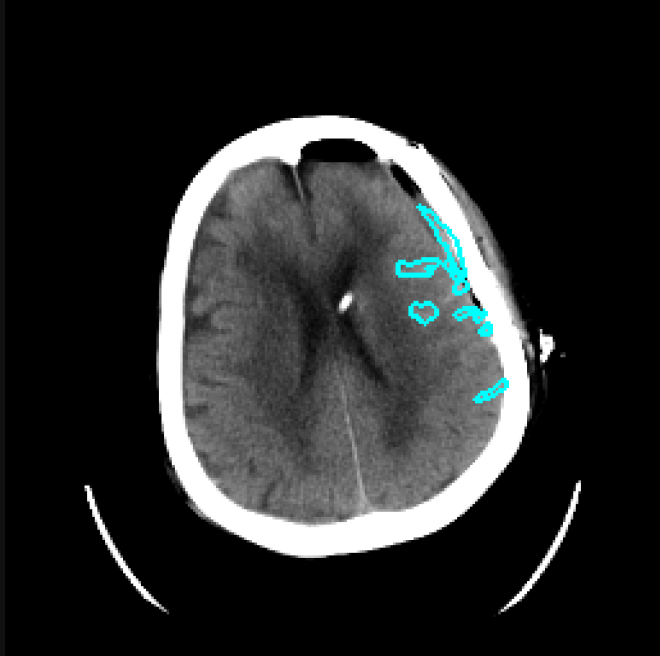

Axial (+3) Eval Composite



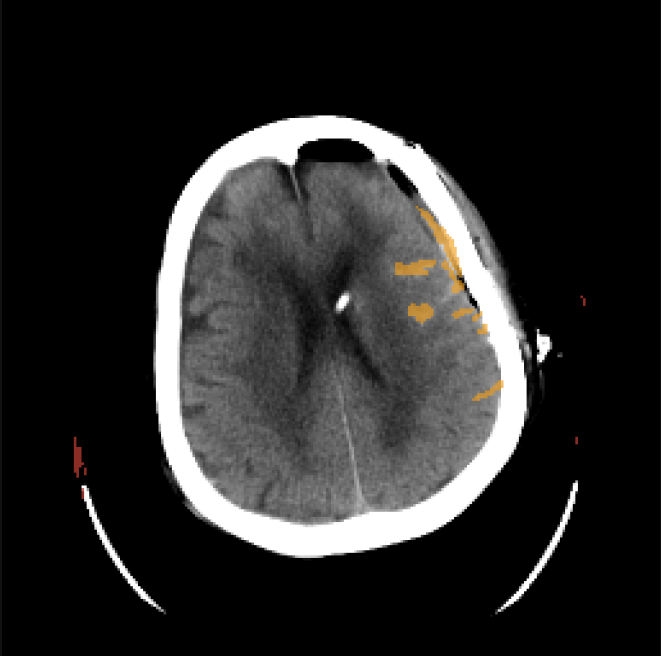

Patient: BHSD_0060
Dice: 0.0427 | IoU: 0.0218
Prec: 0.0783 | Rec: 0.0293 | Spec: 0.9996
TP:154 FP:1814 FN:5099 TN:4187237

GT Vol: 25.05 mL | Pred Vol: 9.38 mL
RVD: -62.5%
HD95: 97.14 mm | ASSD: 64.88 mm

Lesions GT/Pred: 10/16
Lesion Sens/Prec: 0.10/0.07

Optimal Thresh: 0.30 (Dice 0.0428)

Diagnosis:
Severe under-segmentation; missed significant hemorrhage volume.
Multi-focal case: missed 9 of 10 distinct hemorrhage foci entirely, despite decent pixel-level overlap on the detected ones. Boundary distance is large (HD95=97.1mm), indicating localized regions of substantial disagreement even where bulk overlap looks fine.

True Positive

False Positive

False Negative

Ground Truth

Axial (Center) Image



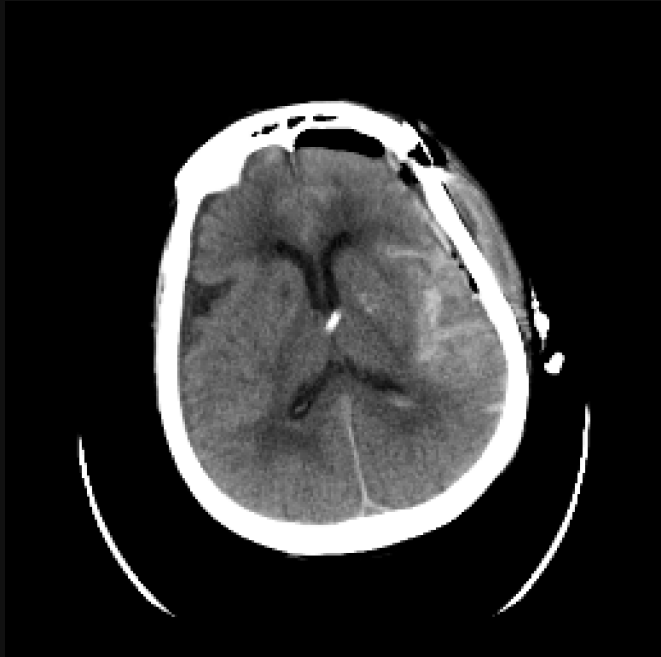

Axial (Center) Ground Truth



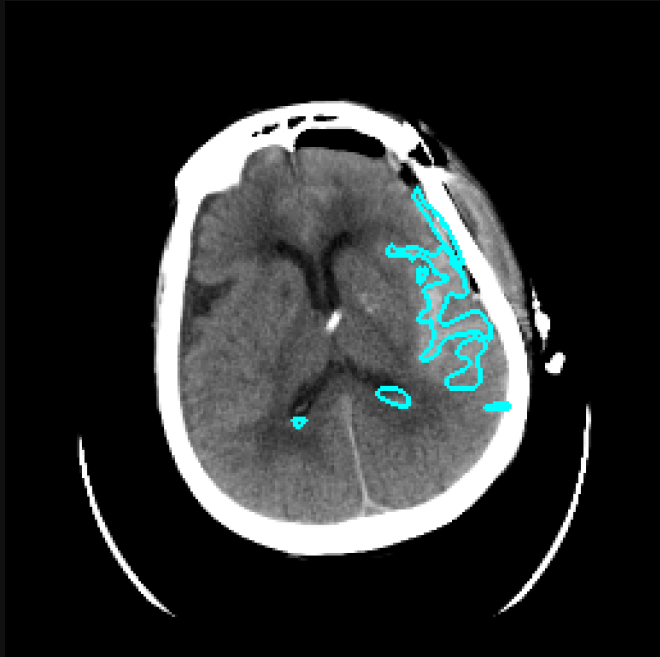

Axial (Center) Eval Composite



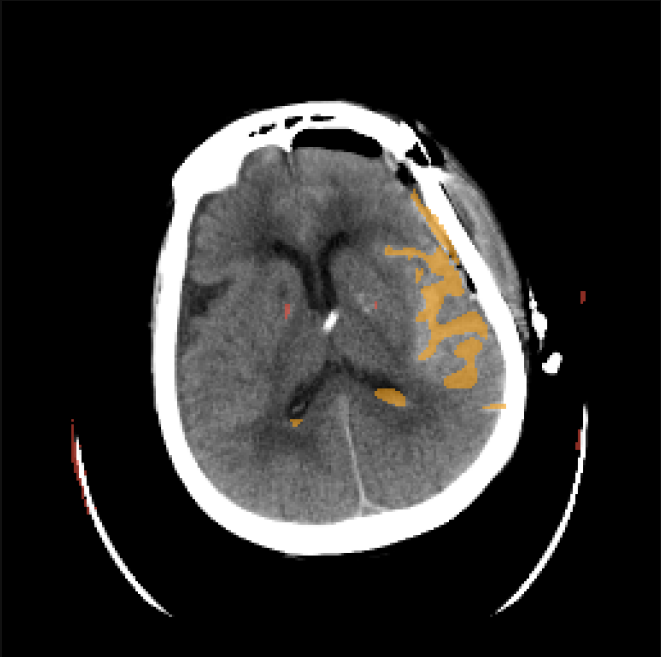

Axial (-3) Image



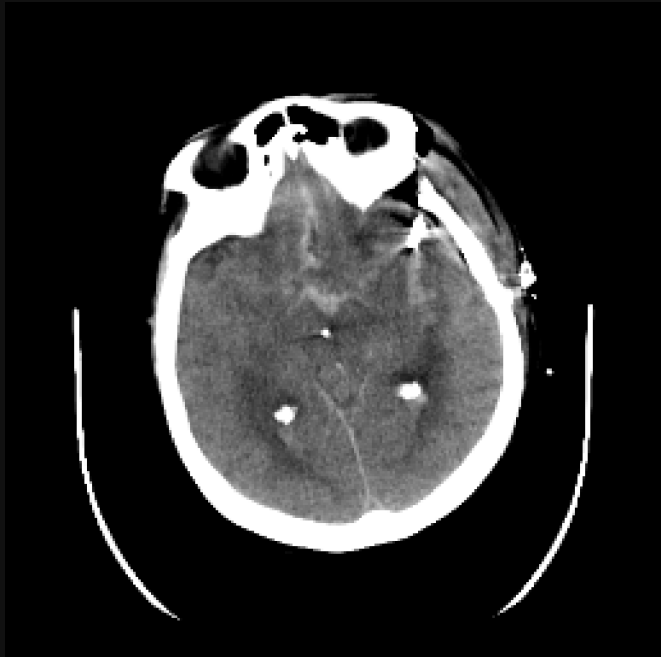

Axial (-3) Ground Truth



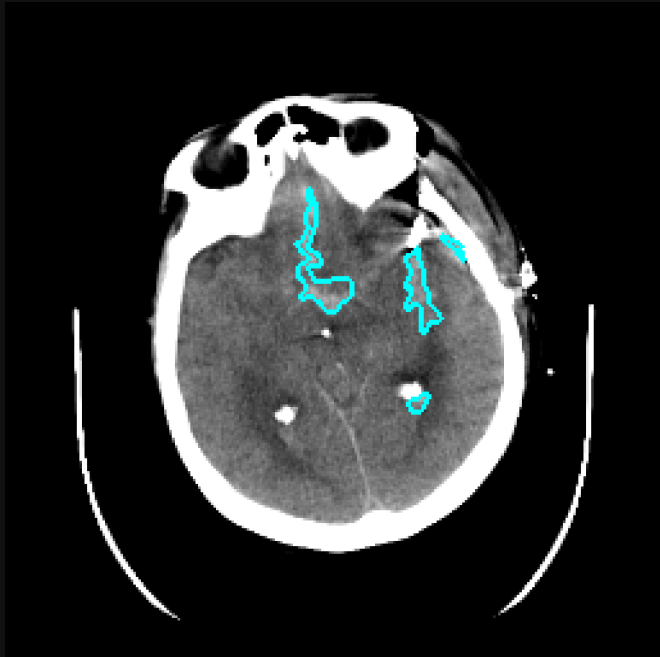

Axial (-3) Eval Composite

