Axial (+3) Image



Axial (+3) Ground Truth



Axial (+3) Eval Composite



Patient: BHSD_0061
Dice: 0.0012 | IoU: 0.0006
Prec: 0.0018 | Rec: 0.0009 | Spec: 0.9999
TP:1 FP:545 FN:1138 TN:4192620

GT Vol: 5.43 mL | Pred Vol: 2.60 mL
RVD: -52.1%
HD95: 81.57 mm | ASSD: 32.31 mm

Lesions GT/Pred: 13/12
Lesion Sens/Prec: 0.00/0.00

Optimal Thresh: 0.30 (Dice 0.0029)

Diagnosis:
Severe under-segmentation; missed significant hemorrhage volume.
Multi-focal case: missed 13 of 13 distinct hemorrhage foci entirely, despite
containing pixel overlap on the detected ones. Boundary distance is large
(HD95=81.6mm), indicating localized regions of substantial disagreement
even where bulk overlap looks fine.

Legend:
True Positive
False Positive
False Negative
Ground Truth

Axial (Center) Image



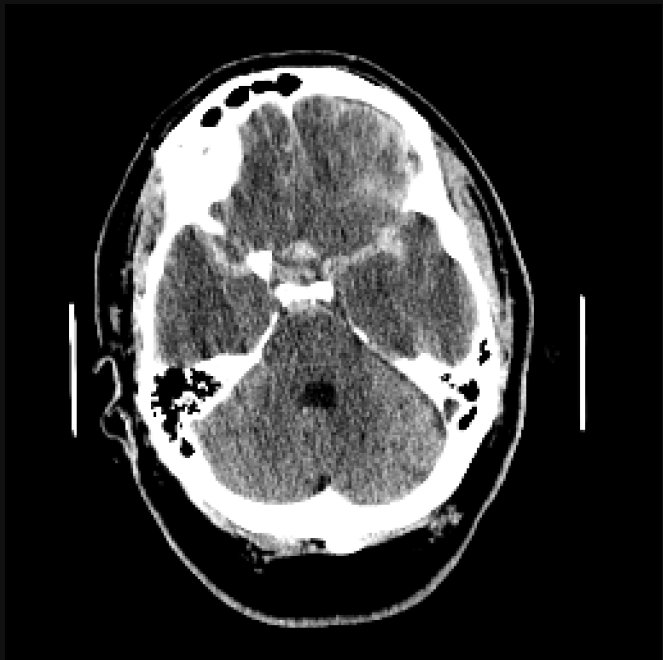

Axial (Center) Ground Truth



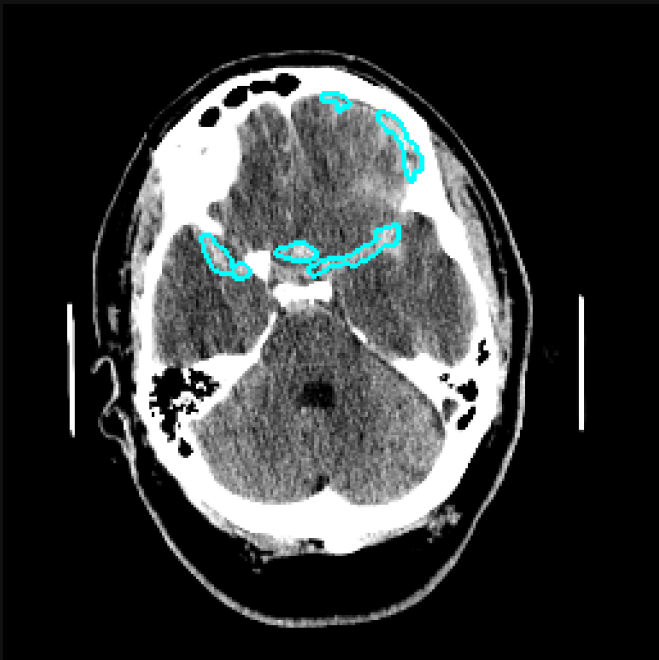

Axial (Center) Eval Composite



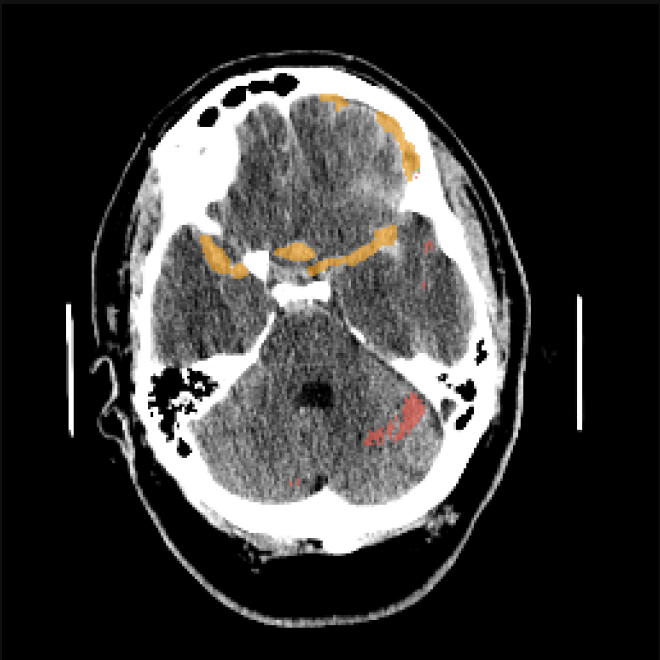

Axial (-3) Image



Axial (-3) Ground Truth



Axial (-3) Eval Composite

