Axial (+3) Image



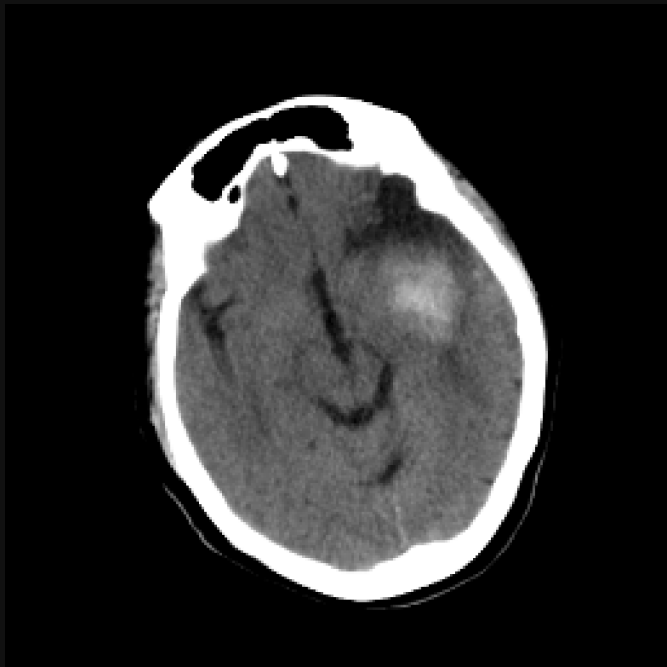

Axial (+3) Ground Truth



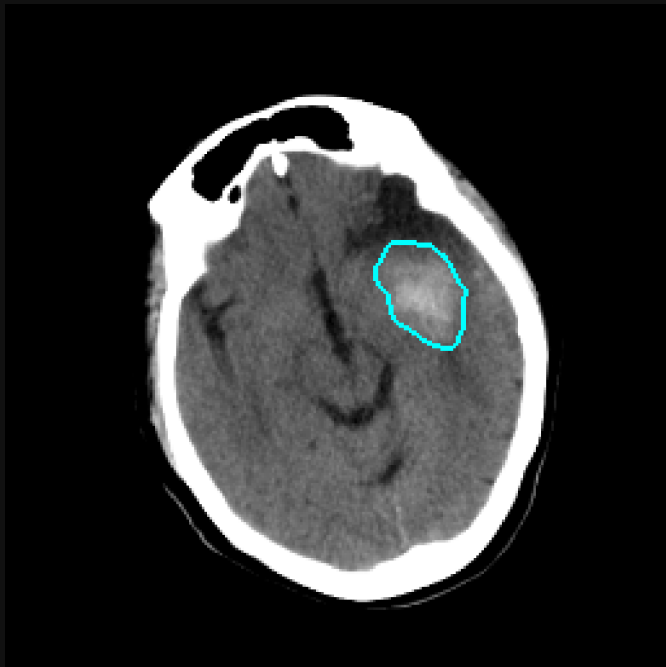

Axial (+3) Eval Composite



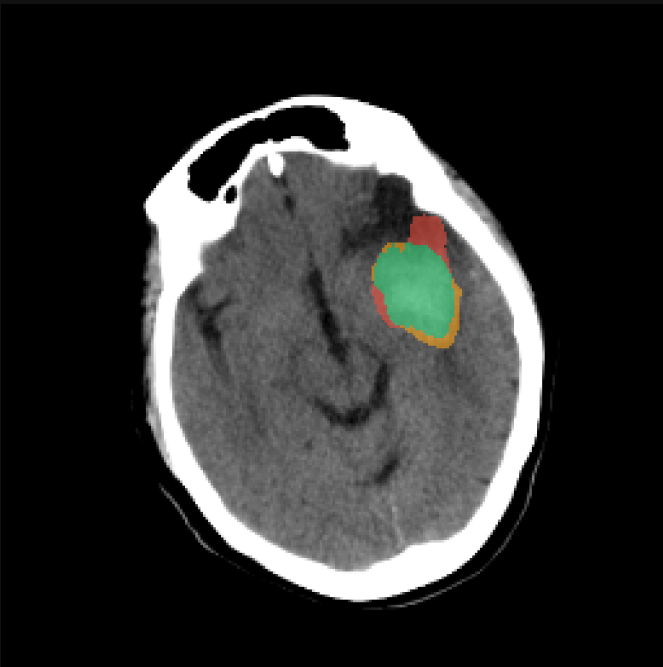

Patient: BHSD_0062
Dice: 0.7472 | IoU: 0.5964
Prec: 0.6595 | Rec: 0.8618 | Spec: 0.9992
TP:6365 FP:3286 FN:1021 TN:4183632

GT Vol: 31.65 mL | Pred Vol: 41.36 mL
RVD: +30.7%
HD95: 57.46 mm | ASSD: 9.63 mm

Lesions GT/Pred: 1/3
Lesion Sens/Prec: 1.00/0.33

Optimal Thresh: 0.70 (Dice 0.7627)

Diagnosis:
Tendency toward over-segmentation and false-positive boundaries.
Boundary distance is large (HD95=57.5mm), indicating localized regions of substantial mis-segment even where bulk overlap looks fine.

■ True Positive
■ False Positive
■ False Negative
■ Ground Truth

Axial (Center) Image



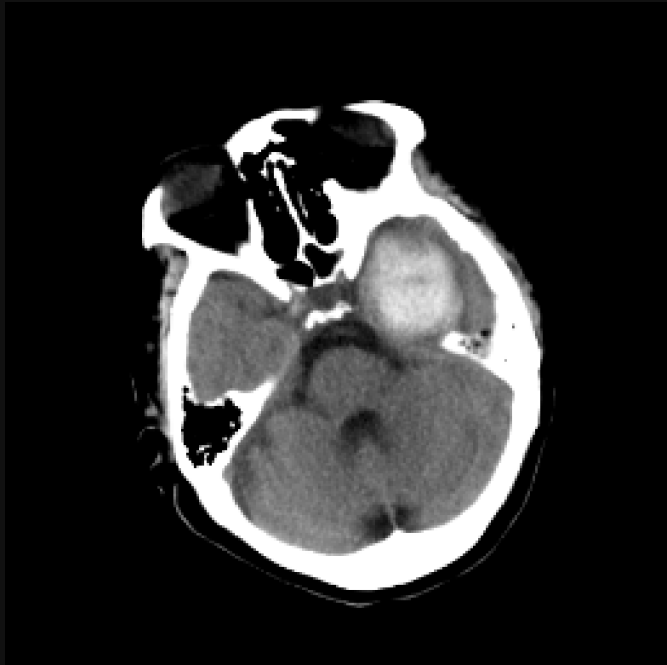

Axial (Center) Ground Truth



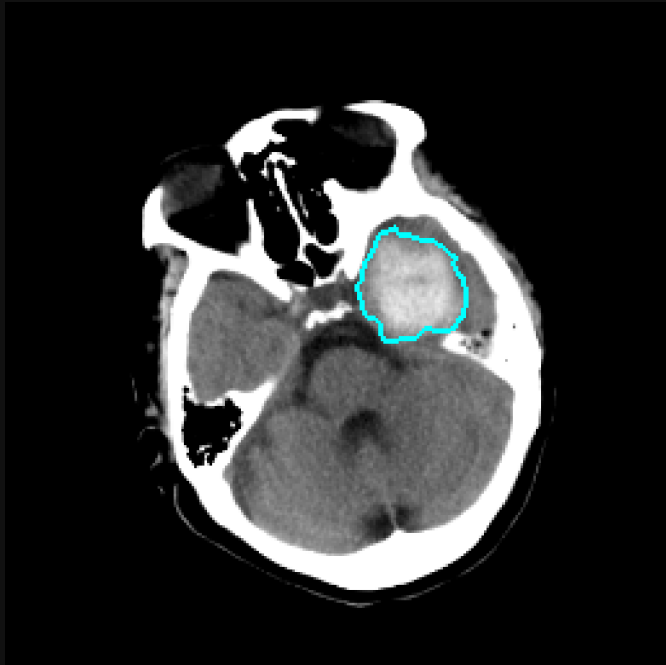

Axial (Center) Eval Composite



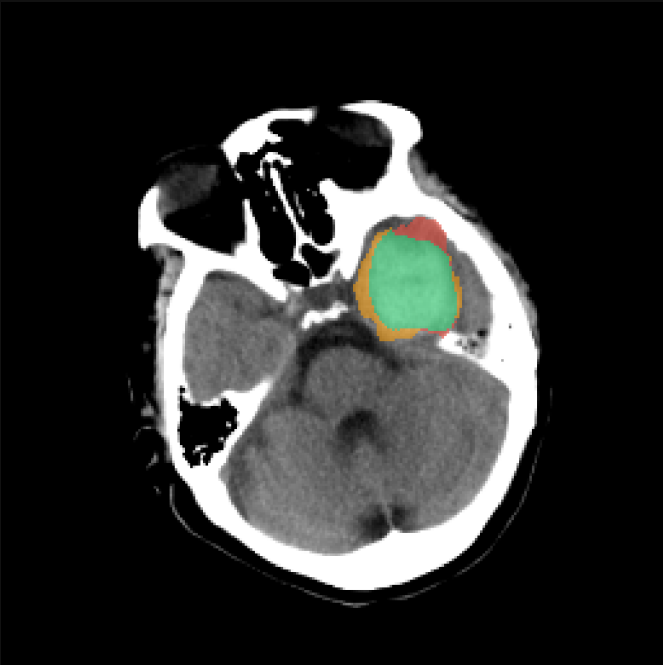

Axial (-3) Image



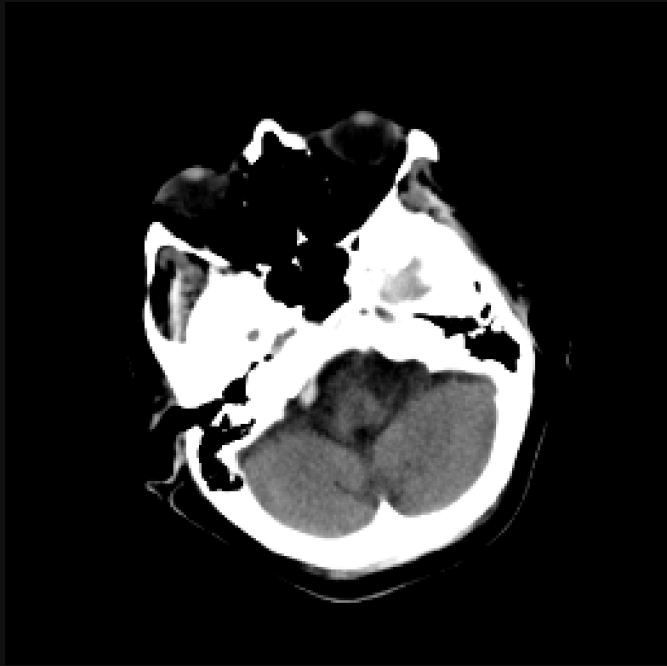

Axial (-3) Ground Truth



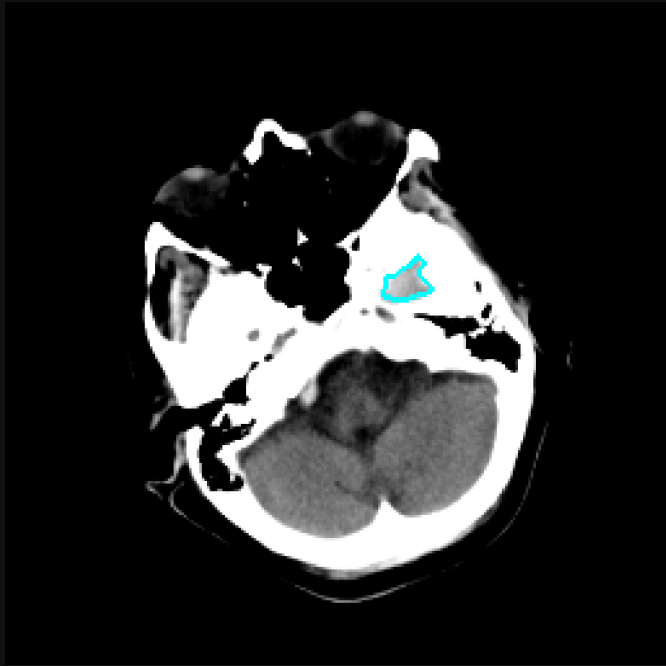

Axial (-3) Eval Composite

