

Axial (+3) Image



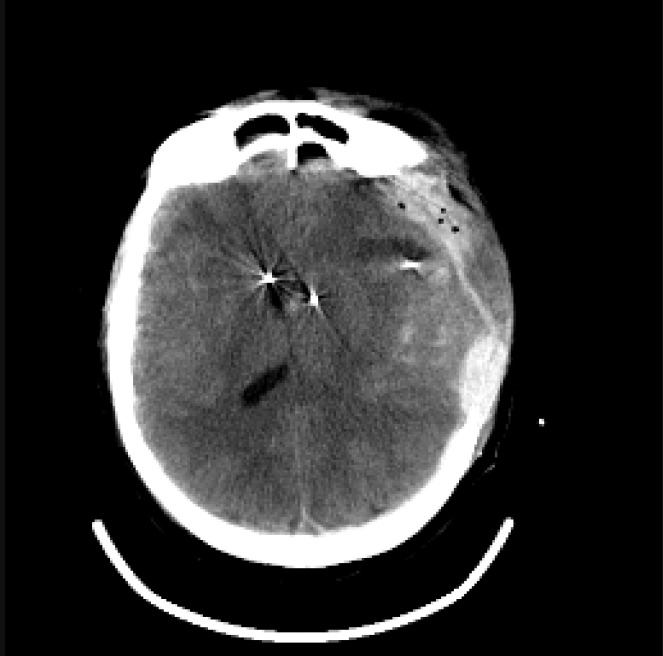

Axial (+3) Ground Truth



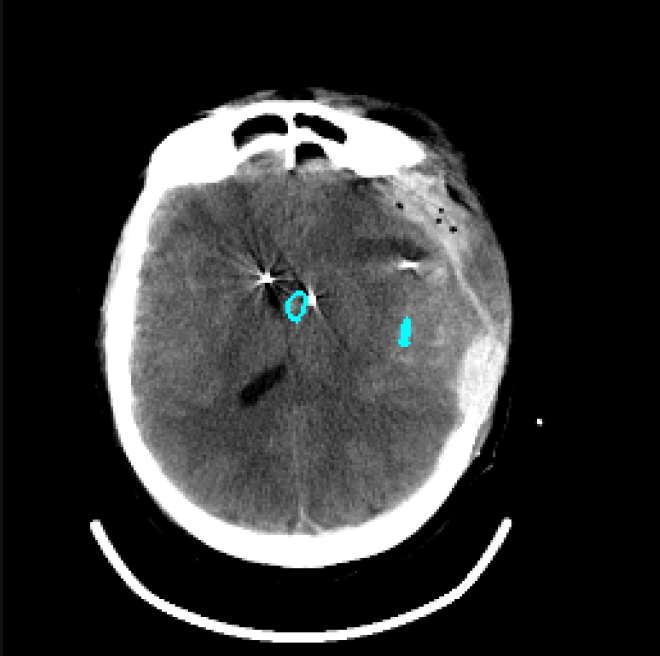

Axial (+3) Eval Composite



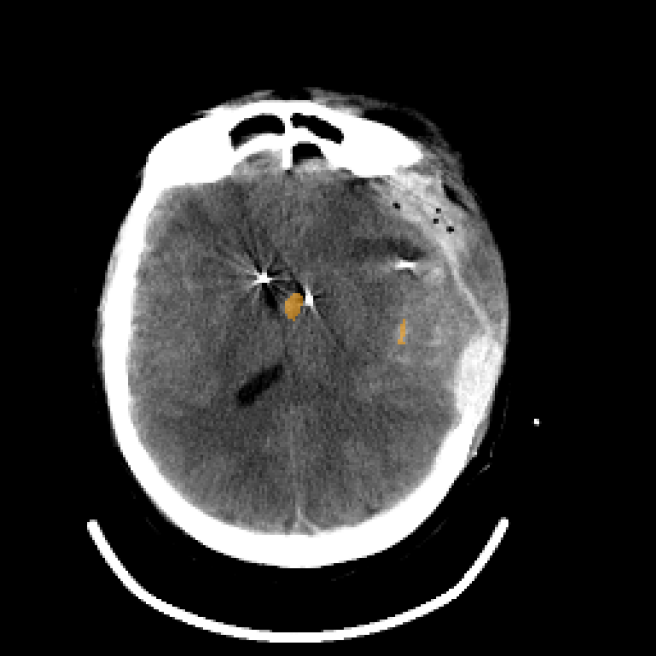

Patient: BHSD_0063
Dice: 0.0000 | IoU: 0.0000
Prec: 0.0000 | Rec: 0.0000 | Spec: 1.0000
TP:0 FP:15 FN:1286 TN:4193003

GT Vol: 6.31 mL | Pred Vol: 0.07 mL
RVD: -98.8%
HD95: 180.03 mm | ASSD: 77.96 mm

Lesions GT/Pred: 8/1
Lesion Sens/Prec: 0.00/0.00

Optimal Thresh: 0.30 (Dice 0.0000)

Diagnosis:
Severe under-segmentation; missed significant hemorrhage volume.
Multi-focal case: missed 8 of 8 distinct hemorrhage foci entirely, despite
detrimental false overlap on the detected ones. Boundary distance is
large (HD95=180.0mm), indicating localized regions of substantial
disagreement even where bulk overlap looks fine.

Legend:
True Positive
False Positive
False Negative
Ground Truth

Axial (Center) Image



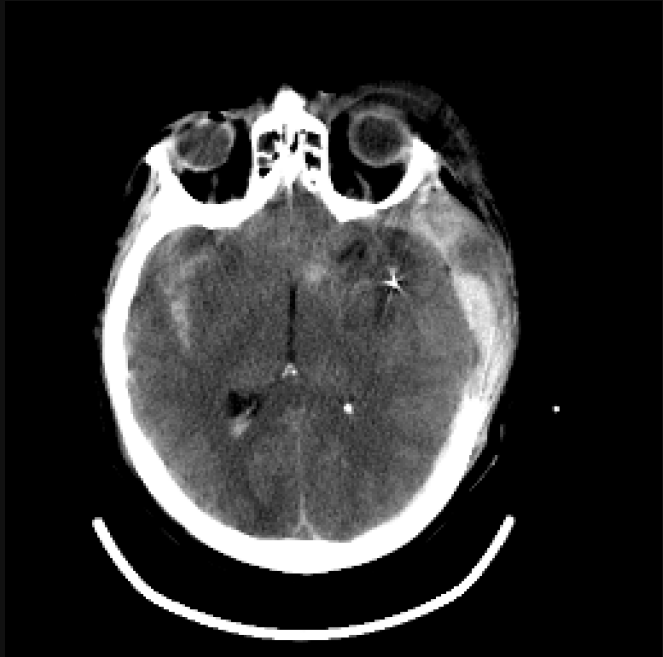

Axial (Center) Ground Truth



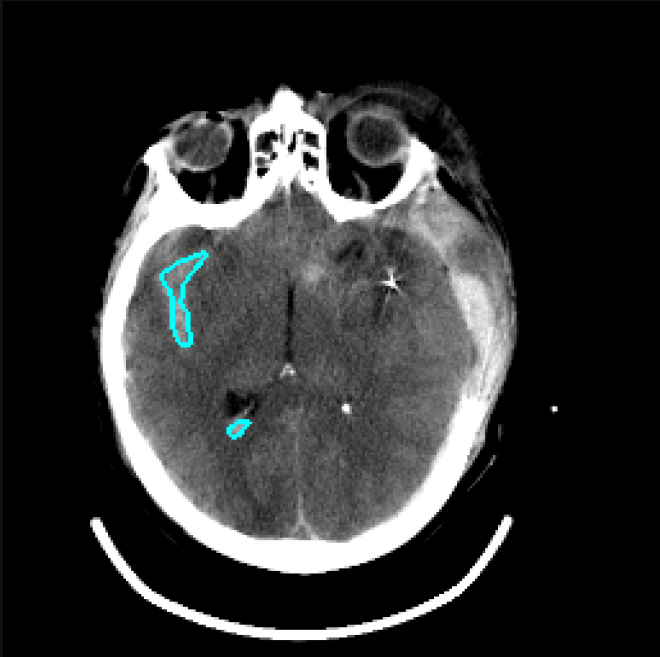

Axial (Center) Eval Composite



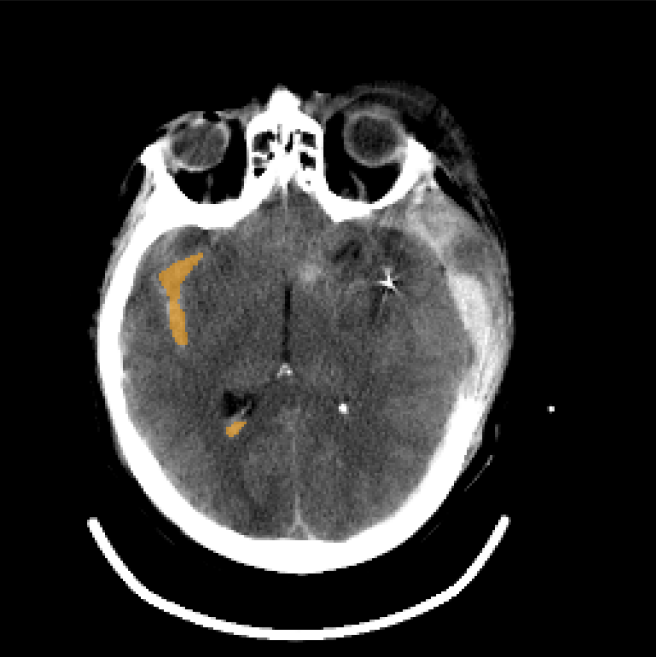

Axial (-3) Image



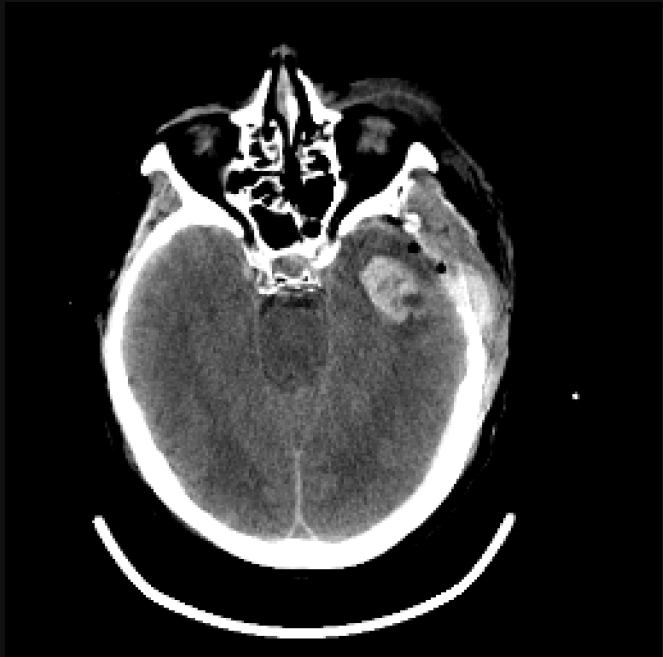

Axial (-3) Ground Truth



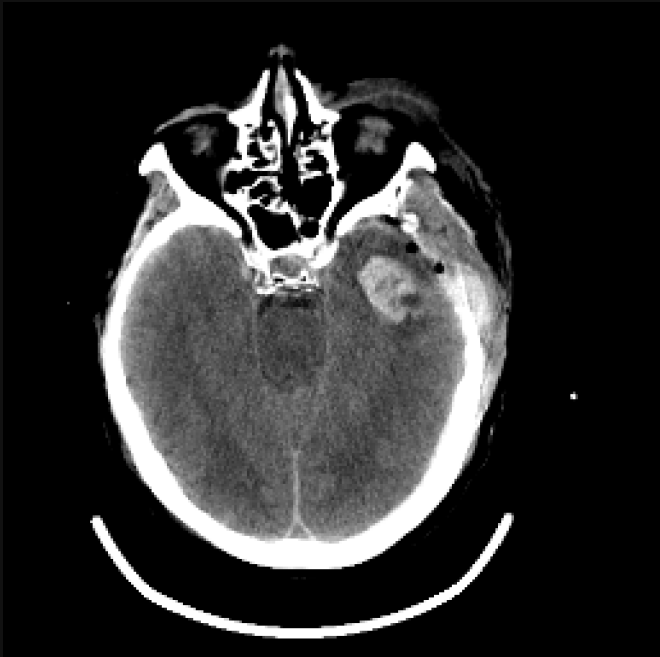

Axial (-3) Eval Composite

