Axial (+3) Image



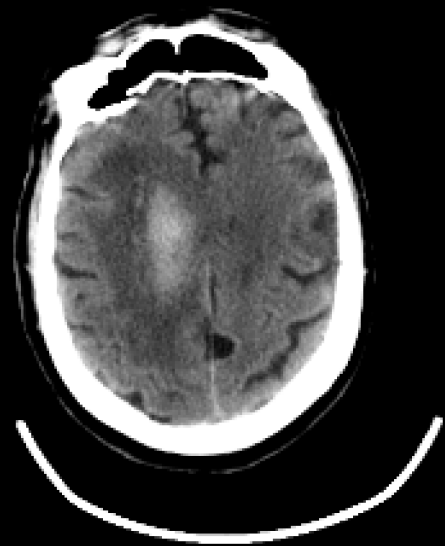

Axial (+3) Ground Truth



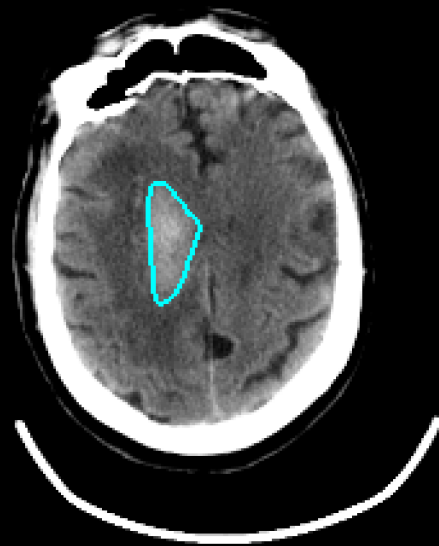

Axial (+3) Eval Composite



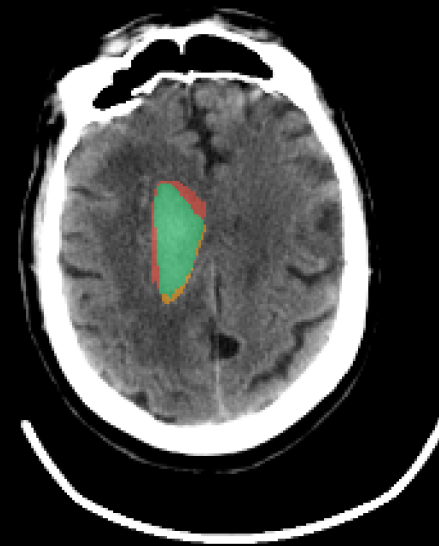

Patient: BHSD_0064
 Dice: 0.7285 | IoU: 0.5729
 Prec: 0.7131 | Rec: 0.7445 | Spec: 0.9994
 TP:5963 FP:2399 FN:2046 TN:4183896

GT Vol: 39.27 mL | Pred Vol: 41.00 mL
 RVD: +4.4%
 HD95: 20.82 mm | ASSD: 4.45 mm

Lesions GT/Pred: 1/5
 Lesion Sens/Prec: 1.00/0.20

Optimal Thresh: 0.70 (Dice 0.7334)

Diagnosis:
 Moderate agreement with mixed boundary discrepancies. Boundary distance is large (HD95=20.8mm), indicating localized regions of substantial disagreement even where bulk overlap looks fine.

True Positive
 False Positive
 False Negative
 Ground Truth

Axial (Center) Image



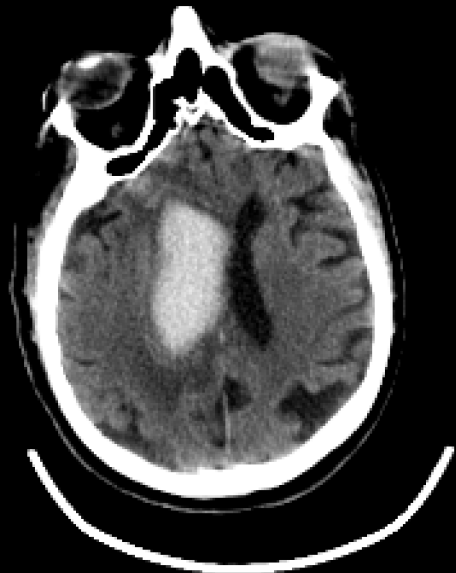

Axial (Center) Ground Truth



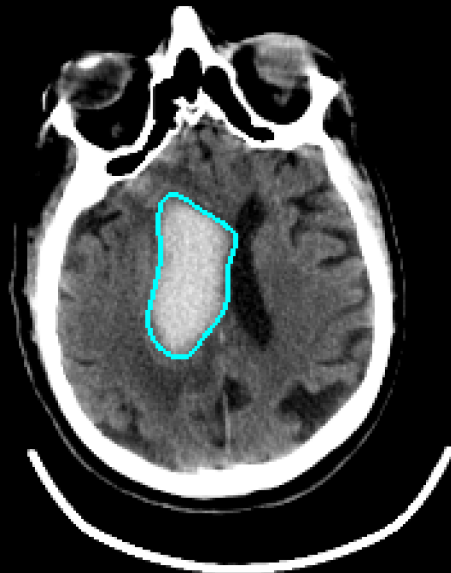

Axial (Center) Eval Composite



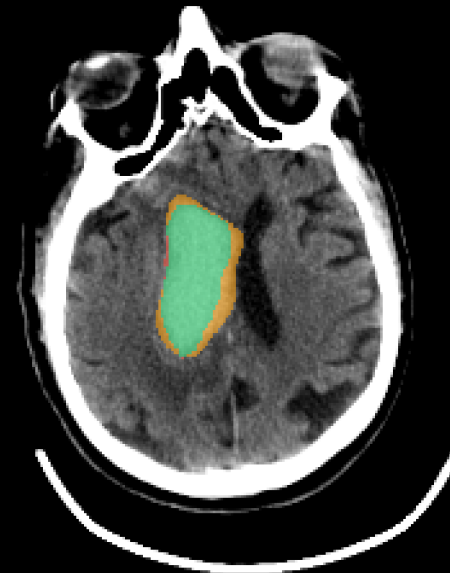

Axial (-3) Image



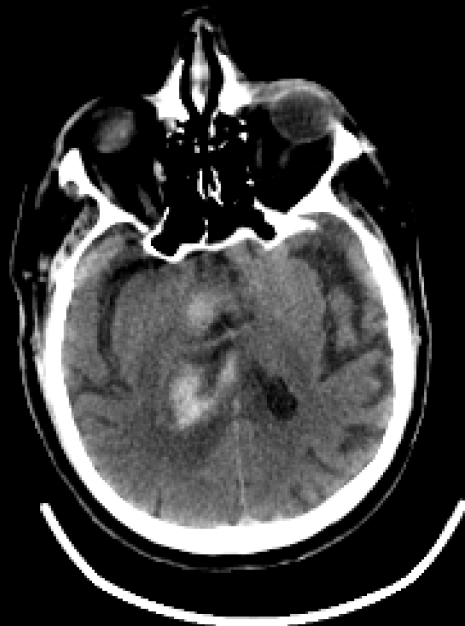

Axial (-3) Ground Truth



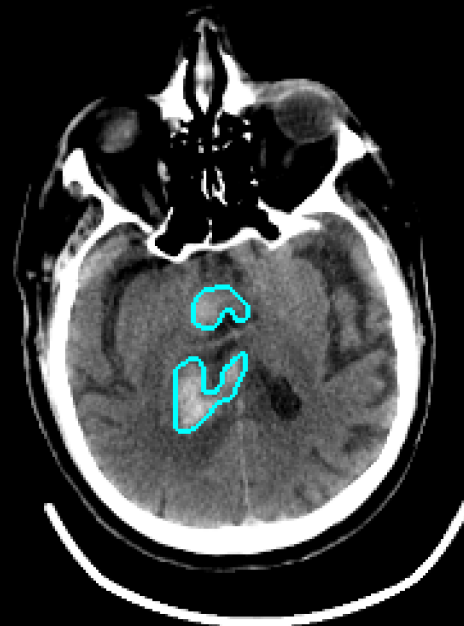

Axial (-3) Eval Composite

