Axial (+3) Image



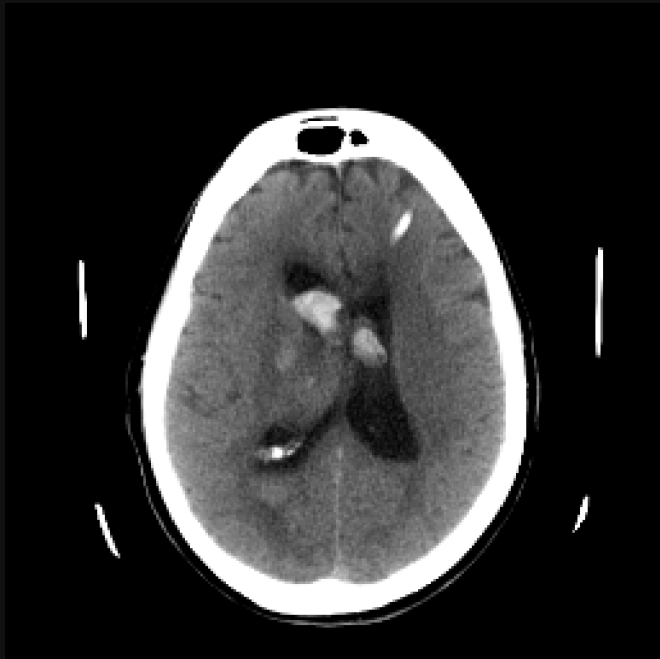

Axial (+3) Ground Truth



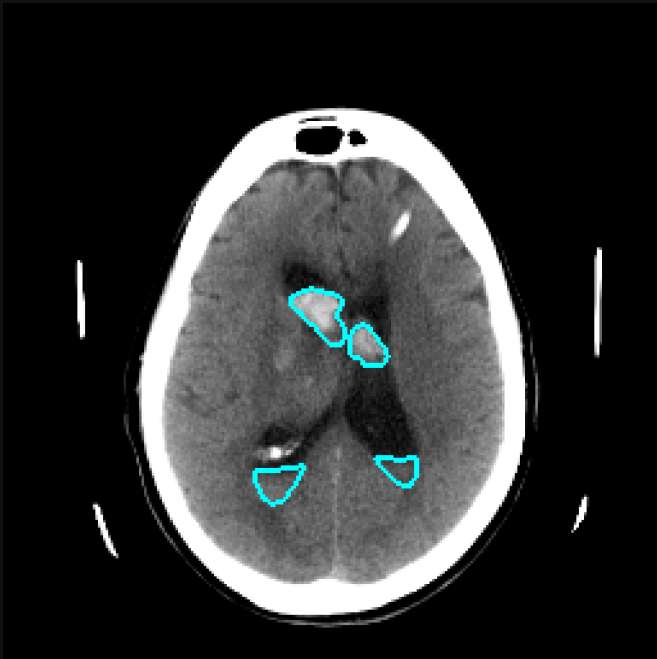

Axial (+3) Eval Composite



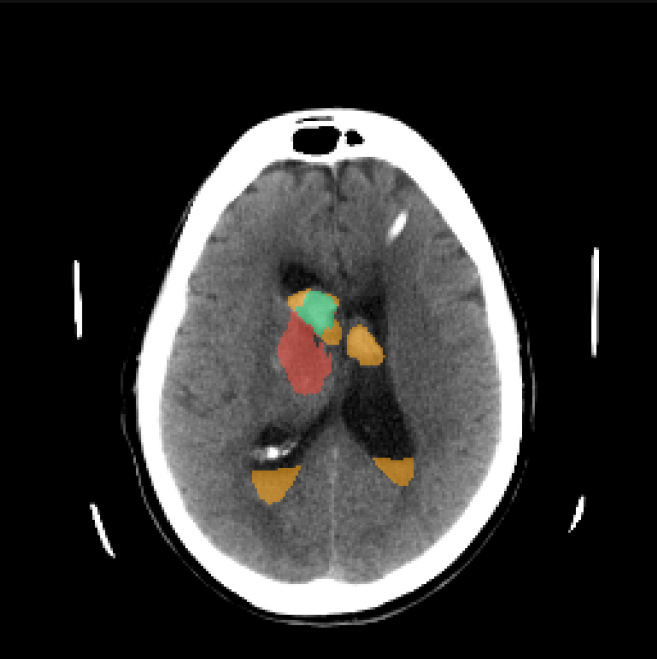

Patient: BHSD_0065
Dice: 0.2431 | IoU: 0.1384
Prec: 0.1976 | Rec: 0.3158 | Spec: 0.9985
TP:1541 FP:6257 FN:3339 TN:4183167

GT Vol: 23.27 mL | Pred Vol: 37.18 mL
RVD: +59.8%
HD95: 98.21 mm | ASSD: 38.22 mm

Lesions GT/Pred: 3/7
Lesion Sens/Prec: 0.33/0.14

Optimal Thresh: 0.70 (Dice 0.2586)

Diagnosis:
Severe over-segmentation; spurious false-positive clusters present.
Multi-focal case: missed 2 of 3 distinct hemorrhage foci entirely, despite
detrimental false overlap on the detected ones. Boundary distance is
large (HD95=98.2mm), indicating localized regions of substantial
disagreement even where bulk overlap looks fine.

Legend:
True Positive
False Positive
False Negative
Ground Truth

Axial (Center) Image



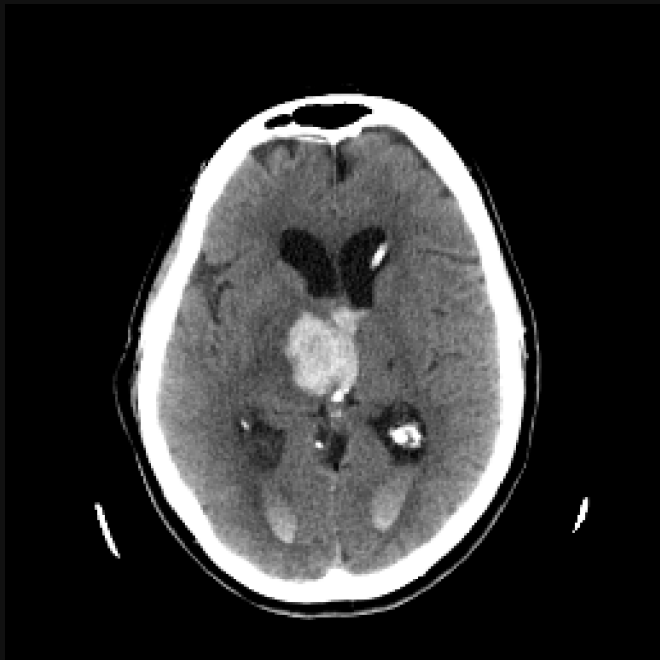

Axial (Center) Ground Truth



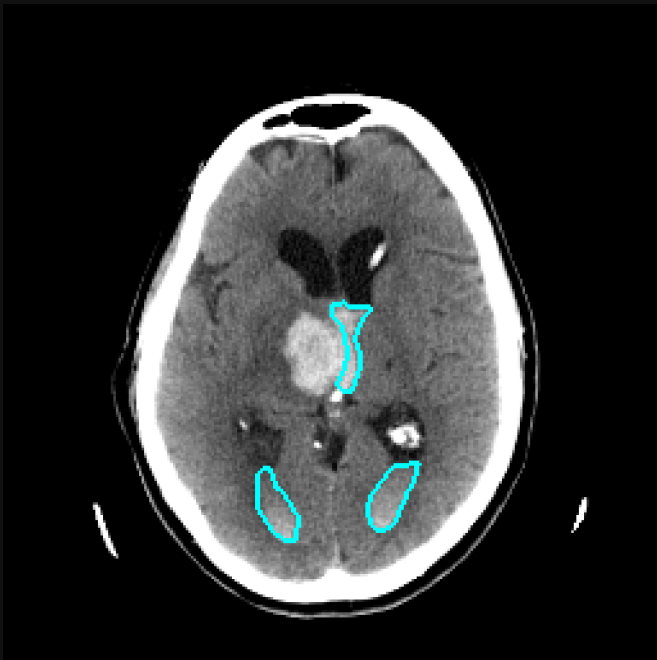

Axial (Center) Eval Composite



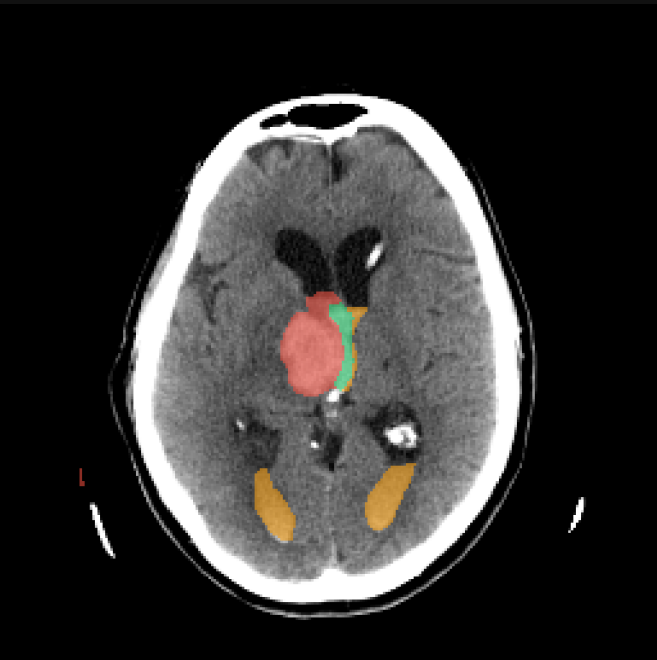

Axial (-3) Image



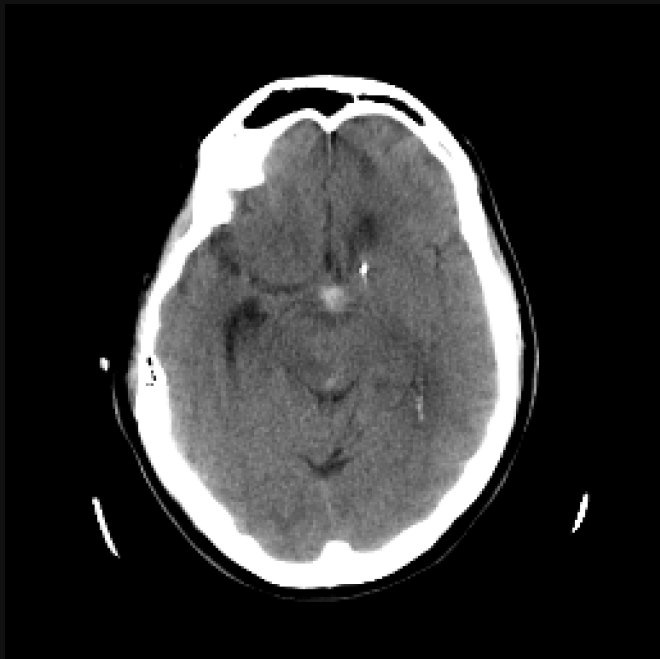

Axial (-3) Ground Truth



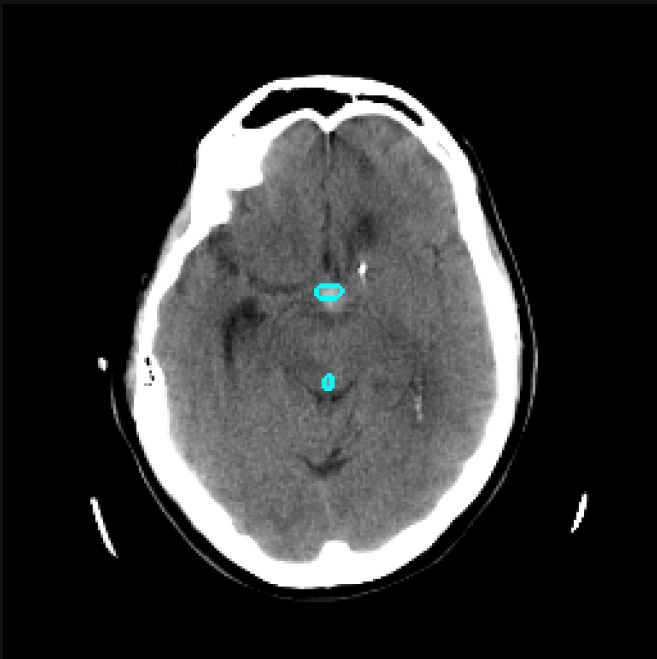

Axial (-3) Eval Composite

