Axial (+3) Image



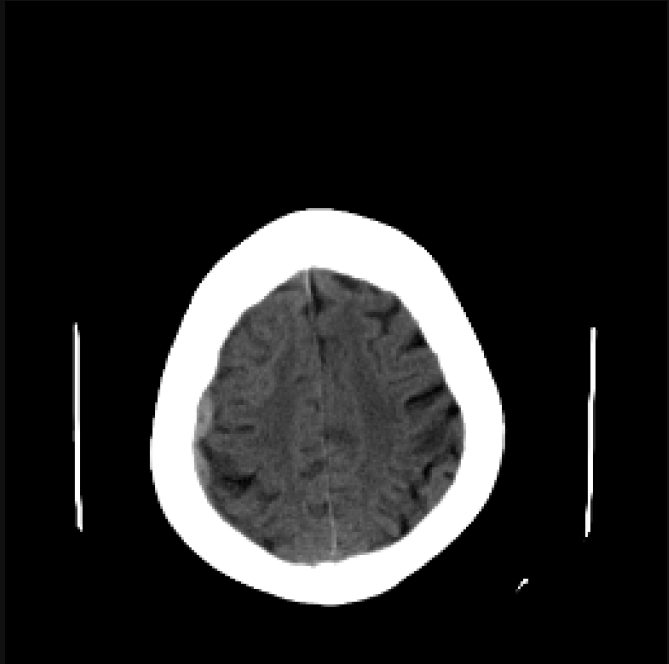

Axial (+3) Ground Truth



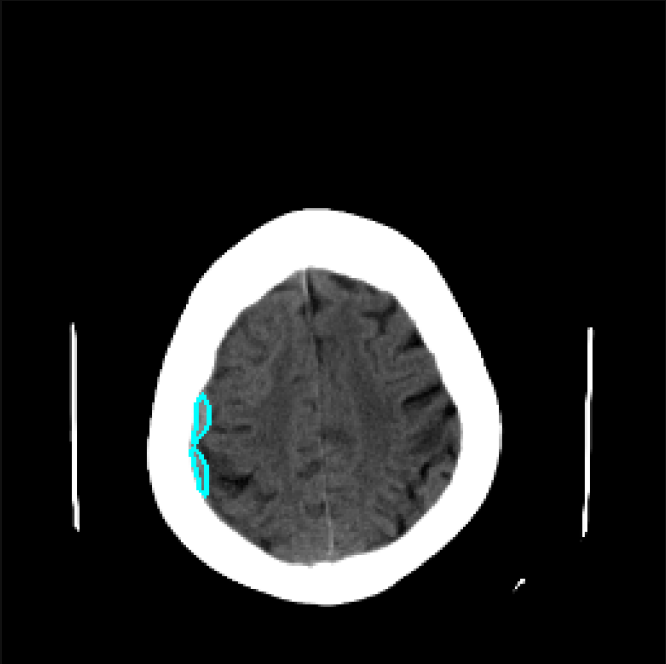

Axial (+3) Eval Composite



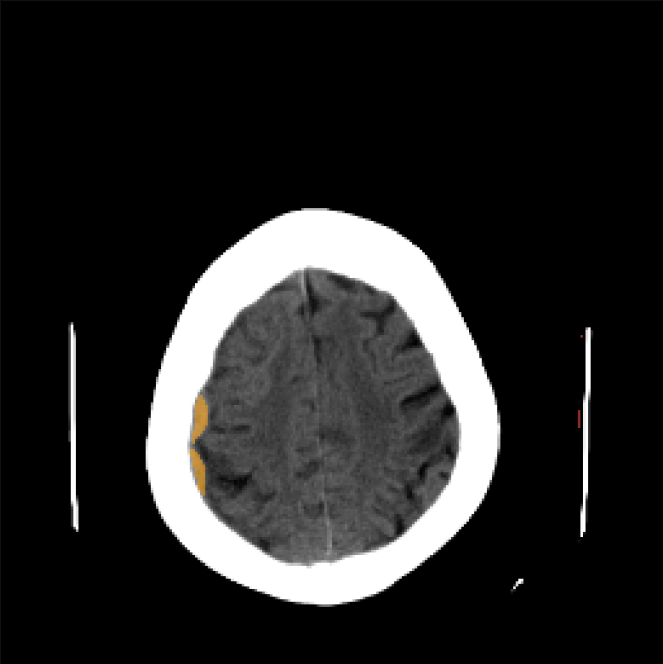

Patient: BHSD_0066
Dice: 0.0997 | IoU: 0.0525
Prec: 0.1717 | Rec: 0.0703 | Spec: 0.9997
TP:228 FP:1100 FN:3016 TN:4189960

GT Vol: 15.47 mL | Pred Vol: 6.33 mL
RVD: -59.1%
HD95: 154.92 mm | ASSD: 109.20 mm

Lesions GT/Pred: 1/4
Lesion Sens/Prec: 0.00/0.00

Optimal Thresh: 0.30 (Dice 0.1178)

Diagnosis:
Severe under-segmentation; missed significant hemorrhage volume.
Boundary distance is large (HD95=154.9mm), indicating localized regions of poor boundary agreement even where bulk overlap looks fine.

- False Positive
- False Negative
- Ground Truth

Axial (Center) Image



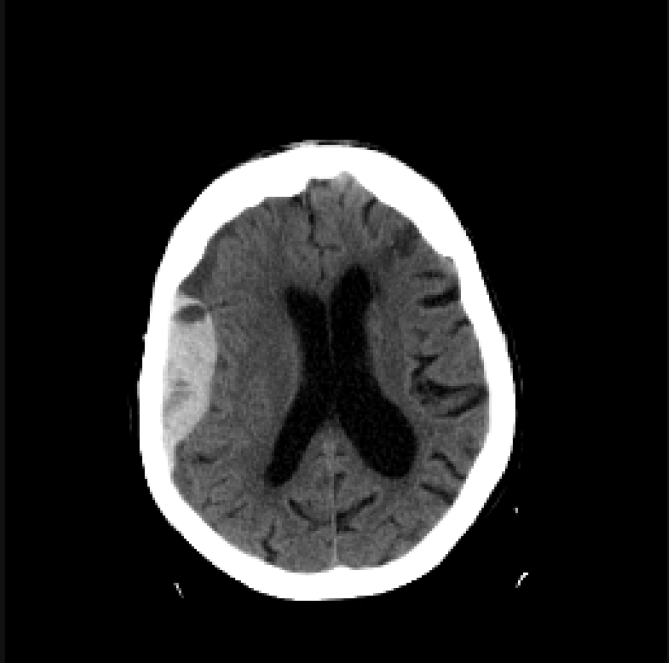

Axial (Center) Ground Truth



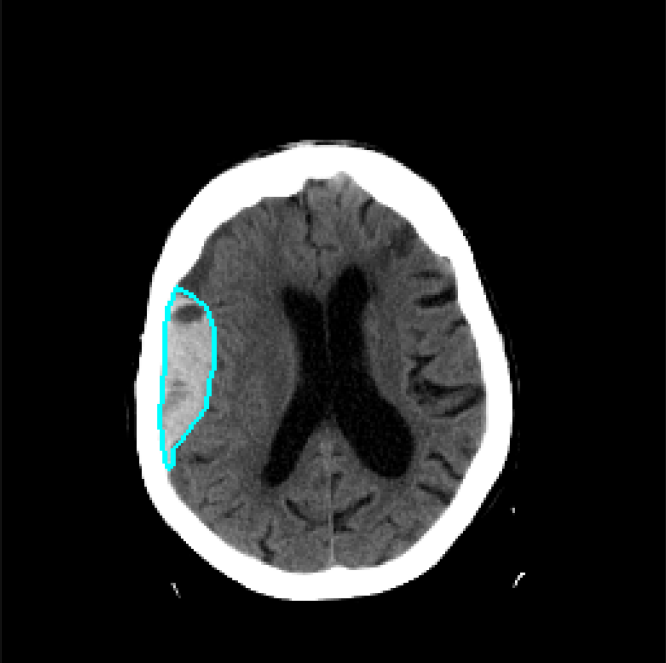

Axial (Center) Eval Composite



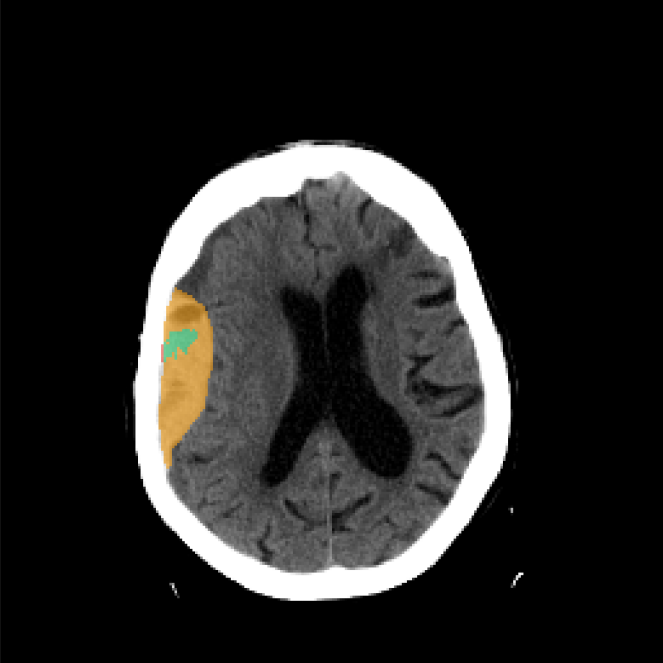

Axial (-3) Image



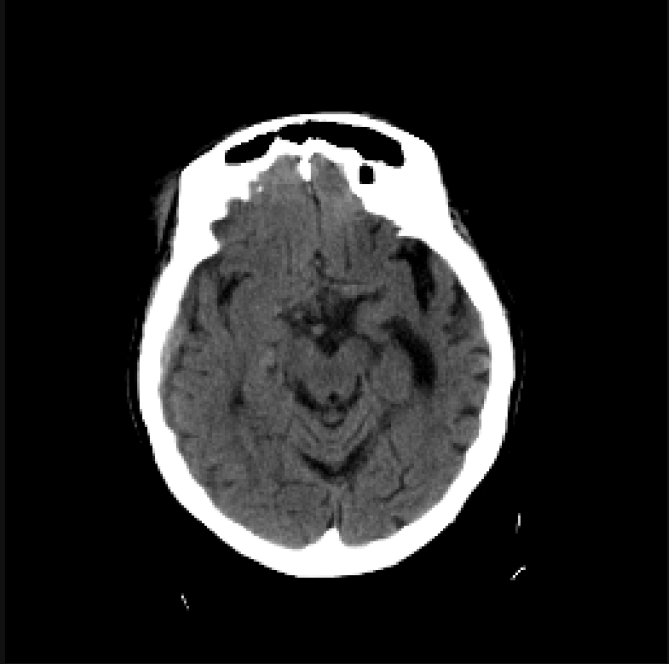

Axial (-3) Ground Truth



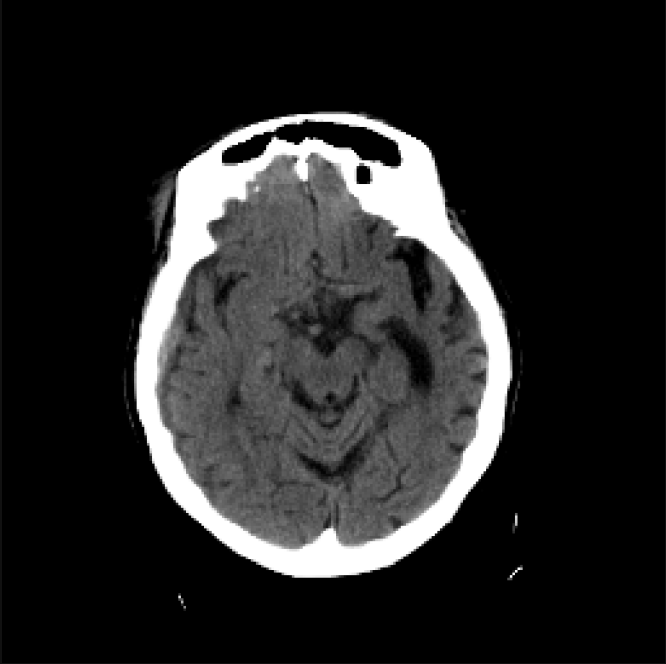

Axial (-3) Eval Composite

