Axial (+3) Image



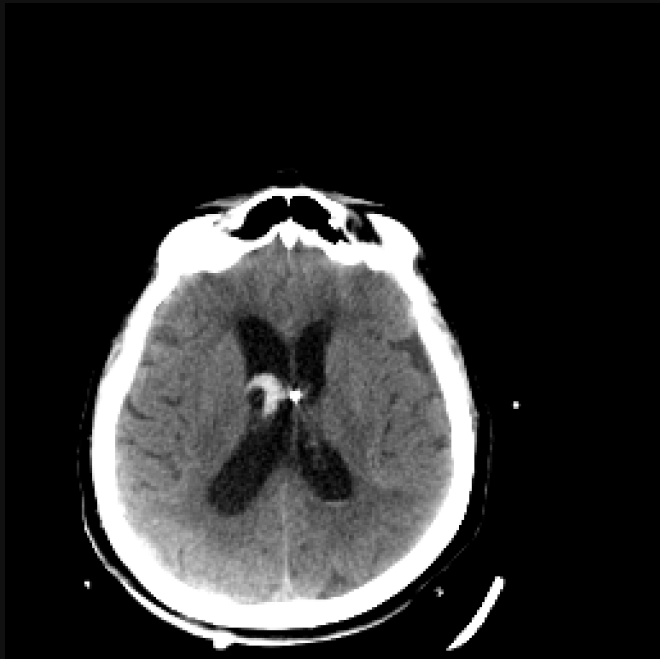

Axial (+3) Ground Truth



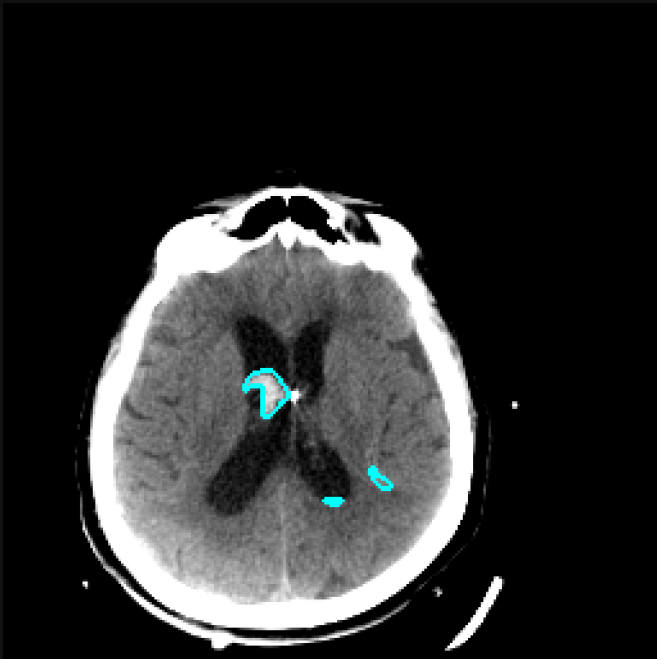

Axial (+3) Eval Composite



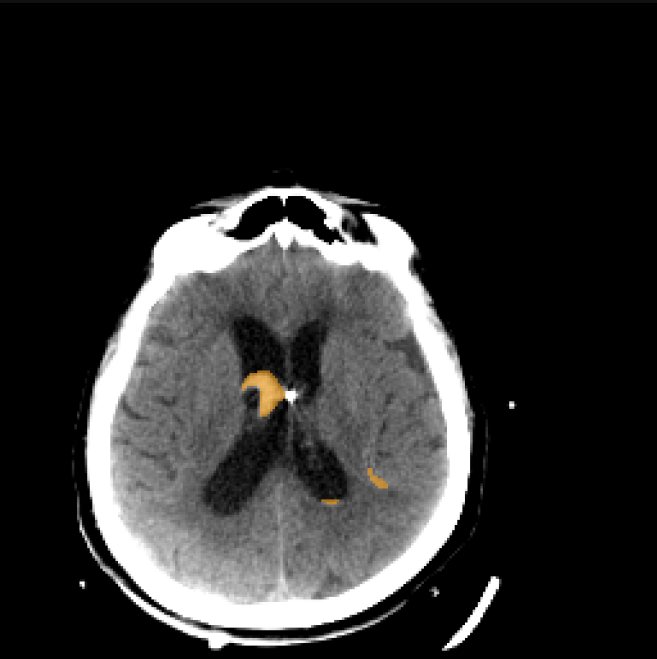

Patient: BHSD_0067
Dice: 0.1069 | IoU: 0.0565
Prec: 0.1412 | Rec: 0.0861 | Spec: 0.9998
TP:158 FP:961 FN:1678 TN:4191507

GT Vol: 9.00 mL | Pred Vol: 5.49 mL
RVD: -39.1%
HD95: 47.23 mm | ASSD: 9.42 mm

Lesions GT/Pred: 5/4
Lesion Sens/Prec: 0.20/0.33

Optimal Thresh: 0.30 (Dice 0.1148)

Diagnosis:
Severe under-segmentation; missed significant hemorrhage volume.
Multi-focal case: missed 4 of 5 distinct hemorrhage foci entirely, despite correct pixel-level overlap on the detected ones. Boundary distance is large (HD95=47.2mm), indicating localized regions of substantial disagreement even where bulk overlap looks fine.

True Positive

False Positive

False Negative

Ground Truth

Axial (Center) Image



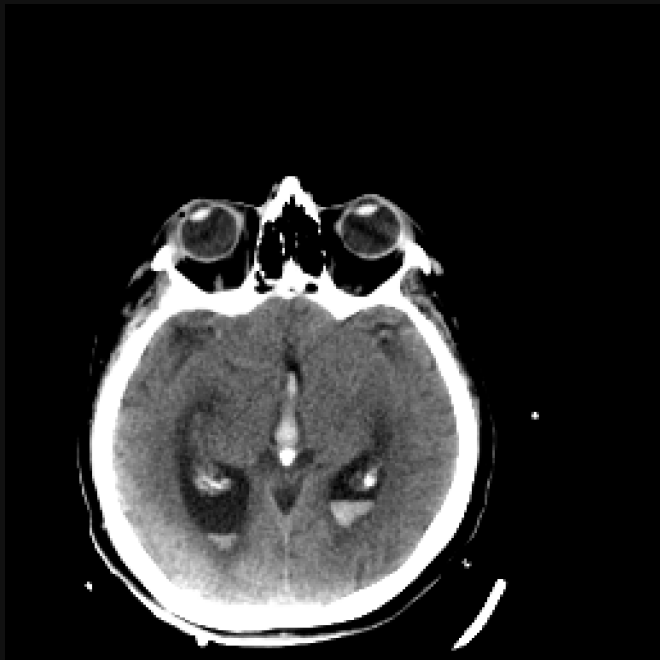

Axial (Center) Ground Truth



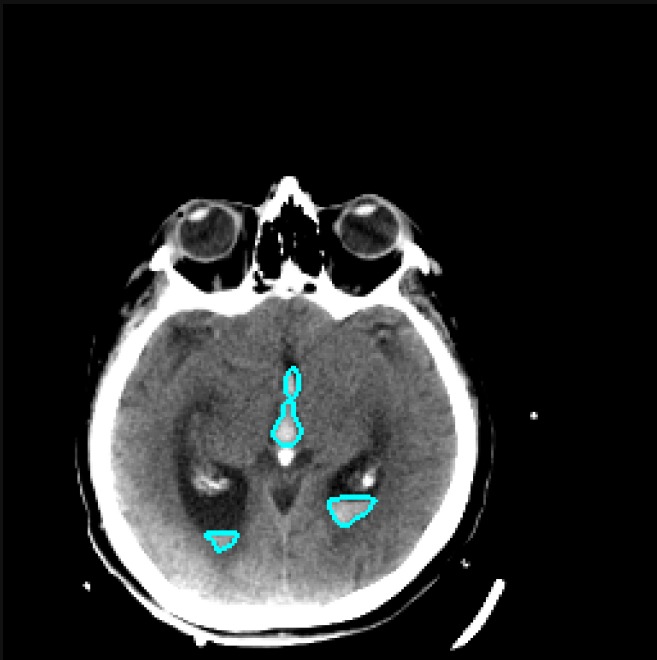

Axial (Center) Eval Composite



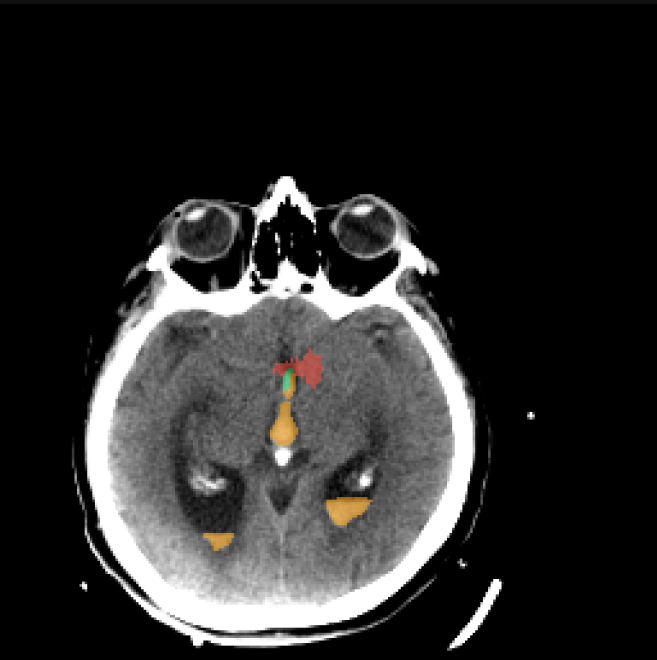

Axial (-3) Image



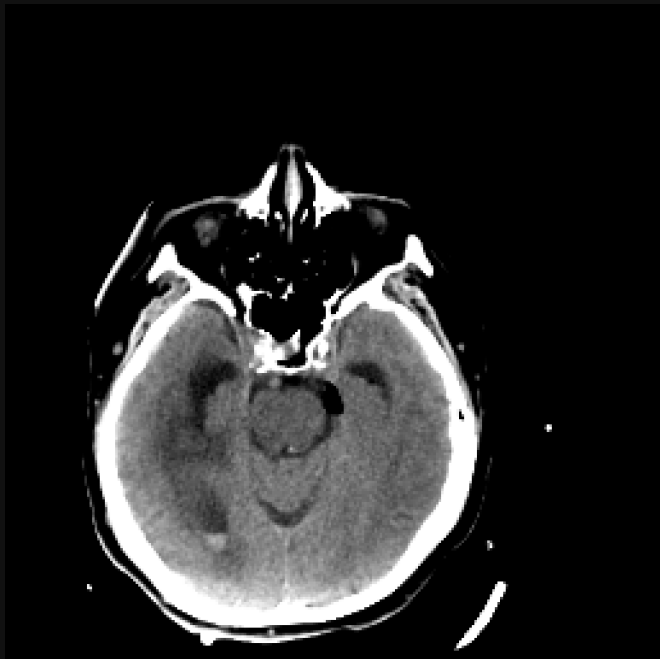

Axial (-3) Ground Truth



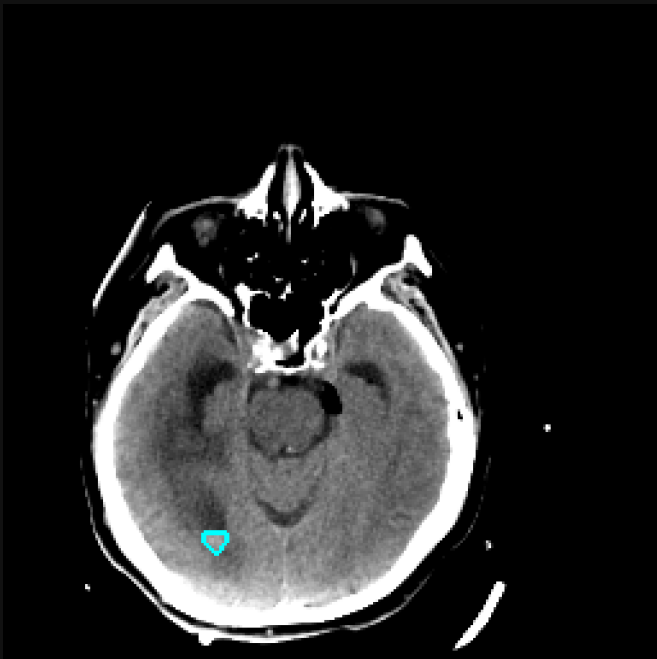

Axial (-3) Eval Composite

