Axial (+3) Image



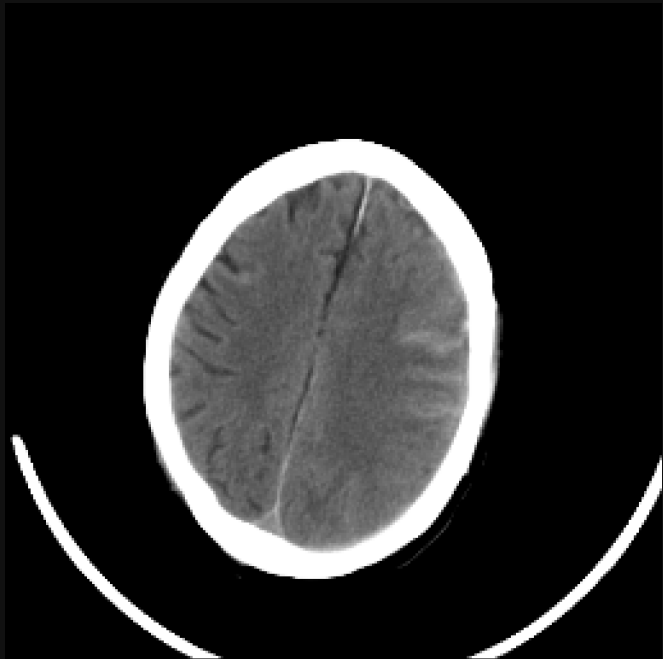

Axial (+3) Ground Truth



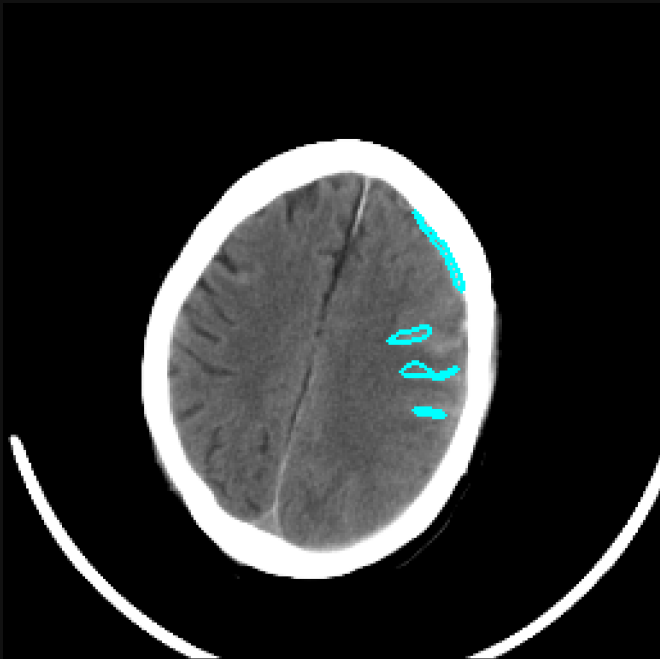

Axial (+3) Eval Composite



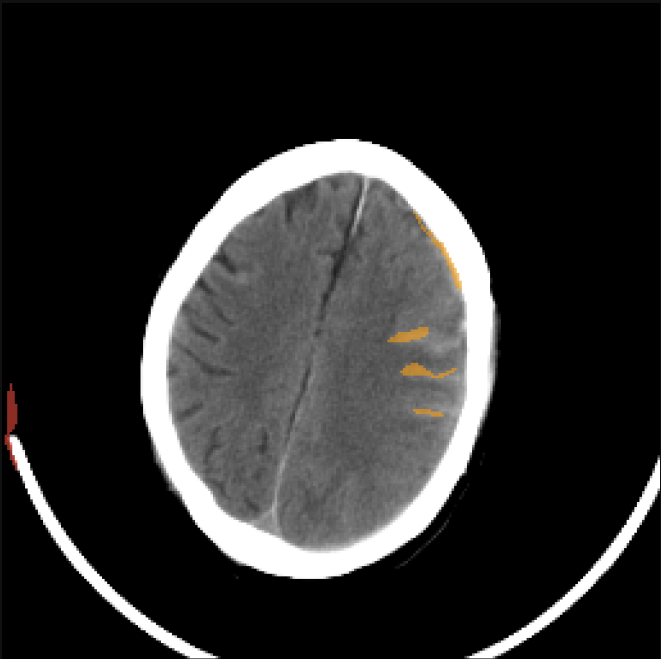

Patient: BHSD_0068
Dice: 0.0003 | IoU: 0.0001
Prec: 0.0003 | Rec: 0.0003 | Spec: 0.9993
TP:1 FP:3139 FN:3713 TN:4187451

GT Vol: 17.71 mL | Pred Vol: 14.97 mL
RVD: -15.5%
HD95: 149.80 mm | ASSD: 132.04 mm

Lesions GT/Pred: 20/3
Lesion Sens/Prec: 0.00/0.00

Optimal Thresh: 0.30 (Dice 0.0005)

Diagnosis:
Severe under-segmentation; missed significant hemorrhage volume.
Multi-focal case: Missed 20 of 20 distinct hemorrhage foci entirely, despite
distant false positive overlap on the detected ones. Boundary distance is large
(HD95=149.8mm), indicating localized regions of substantial disagreement
even where bulk overlap looks fine.

Legend:
True Positive
False Positive
False Negative
Ground Truth

Axial (Center) Image



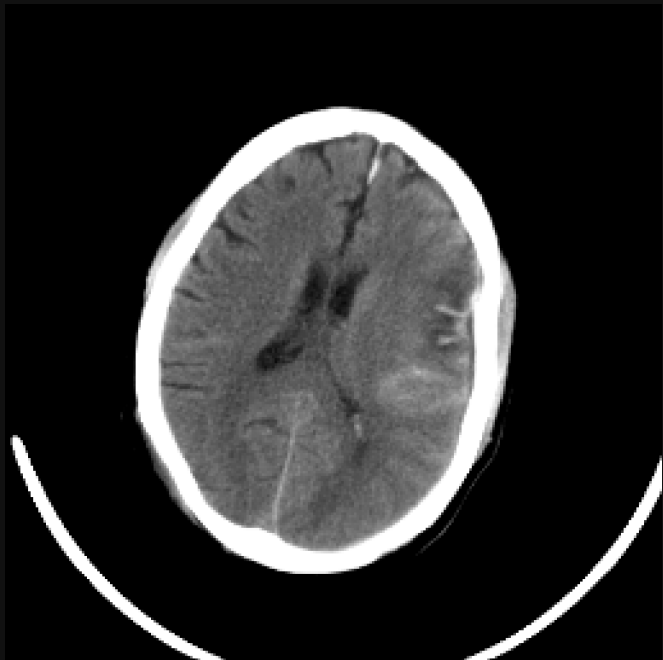

Axial (Center) Ground Truth



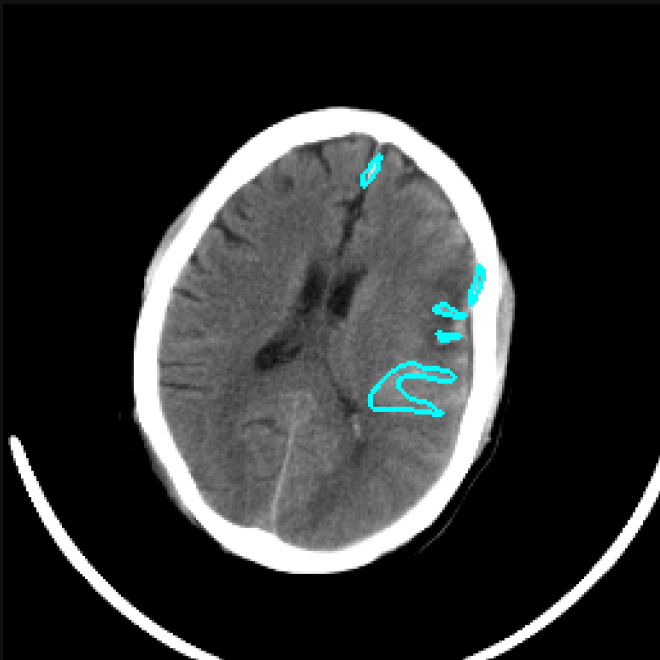

Axial (Center) Eval Composite



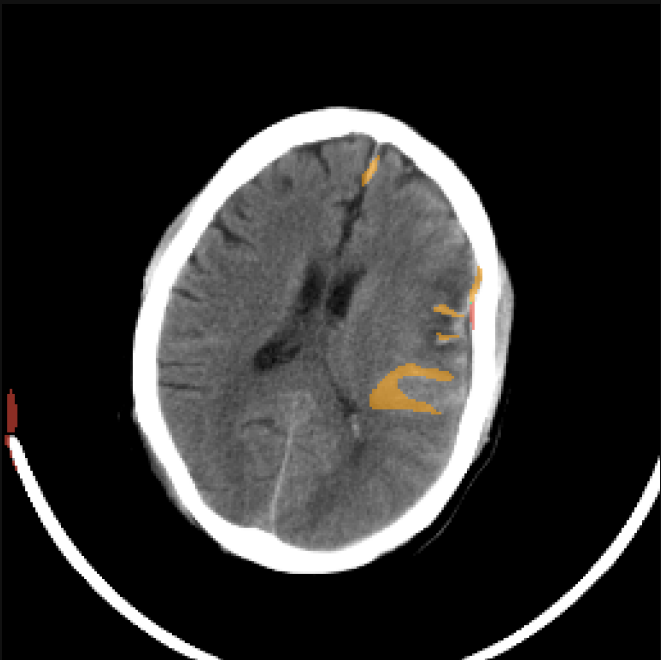

Axial (-3) Image



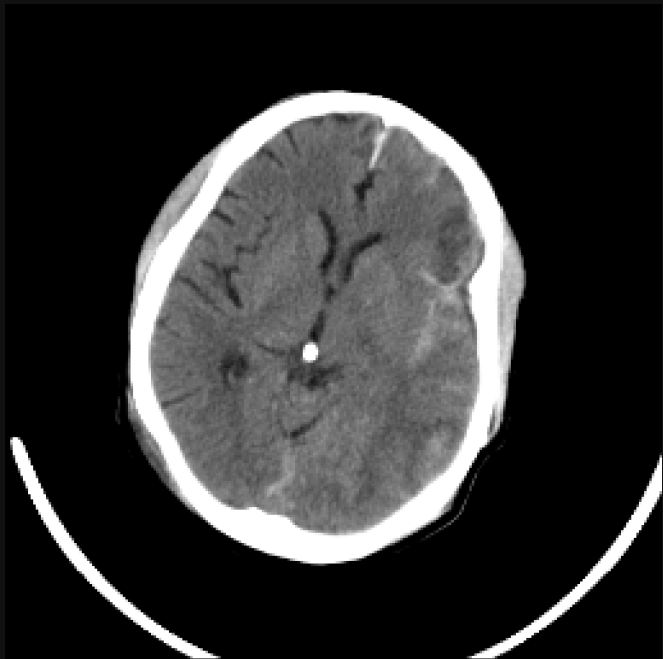

Axial (-3) Ground Truth



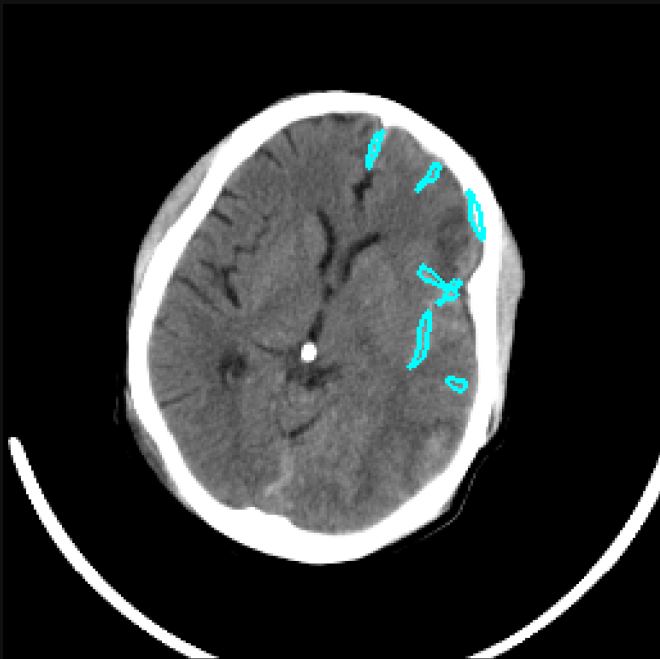

Axial (-3) Eval Composite

