

Axial (+3) Image



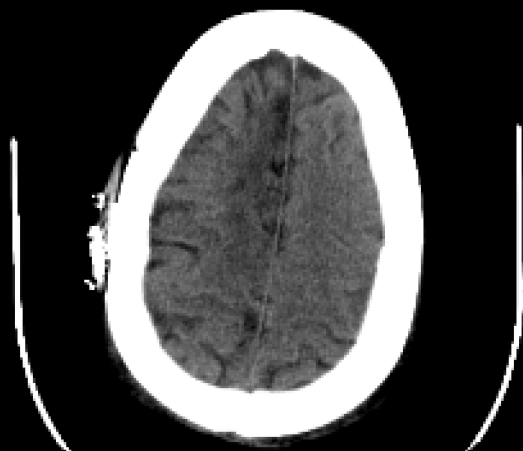

Axial (+3) Ground Truth



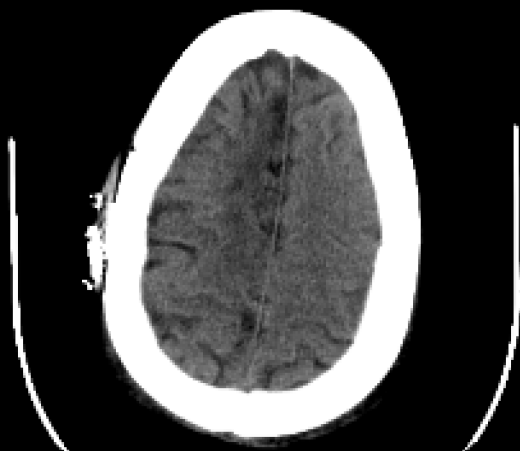

Axial (+3) Eval Composite



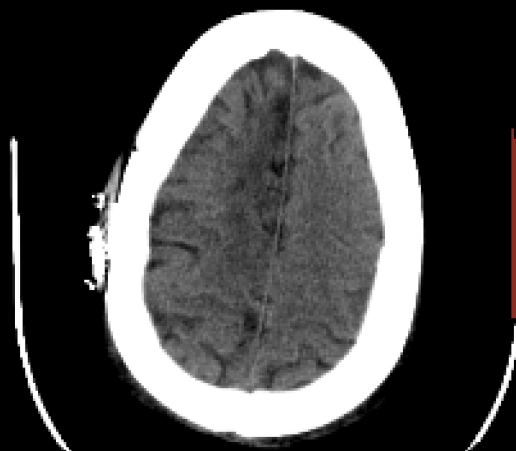

Patient: BHSD_0069
Dice: 0.0000 | IoU: 0.0000
Prec: 0.0000 | Rec: 0.0000 | Spec: 0.9989
TP:0 FP:4640 FN:1144 TN:418520

GT Vol: 5.46 mL | Pred Vol: 22.13 mL
RVD: +305.6%
HD95: 124.50 mm | ASSD: 94.87 mm

Lesions GT/Pred: 4/3
Lesion Sens/Prec: 0.00/0.00

Optimal Thresh: 0.30 (Dice 0.0000)

Diagnosis:
Severe over-segmentation; spurious false-positive clusters present.
Main force-positive missed 4 of 4 distinct hemorrhage foci entirely, despite
contrast-level overlap on the detected ones. Boundary distance is
large (HD95=124.5mm), indicating localized regions of substantial
disagreement even where bulk overlap looks fine.

Axial (Center) Image



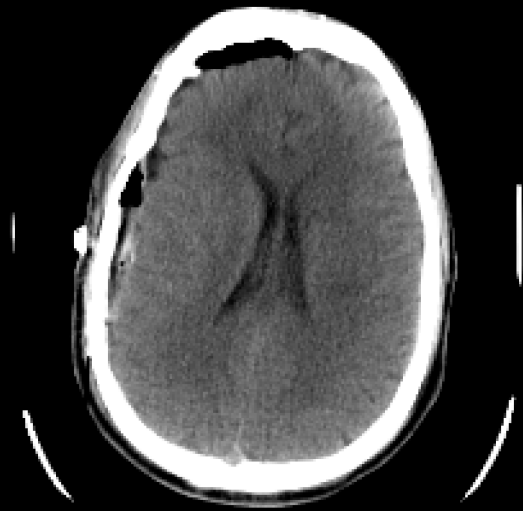

Axial (Center) Ground Truth



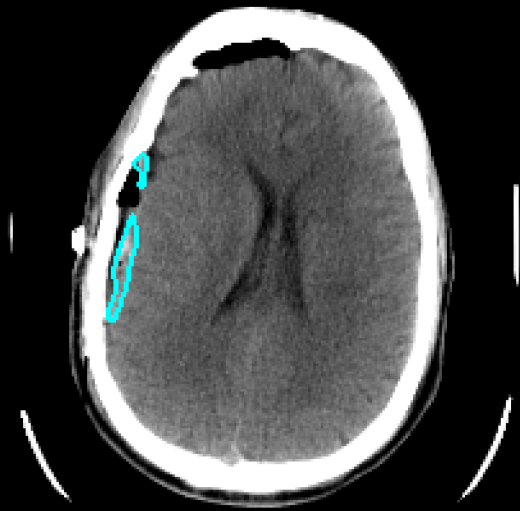

Axial (Center) Eval Composite



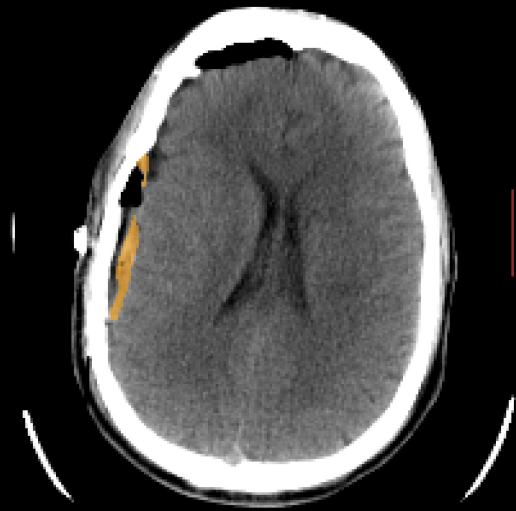

Axial (-3) Image



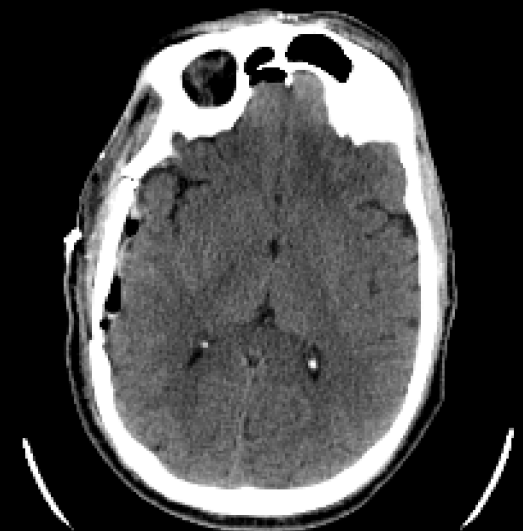

Axial (-3) Ground Truth



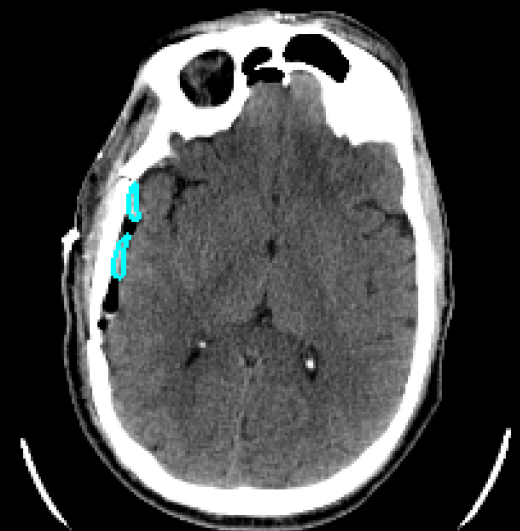

Axial (-3) Eval Composite

