Axial (+3) Image



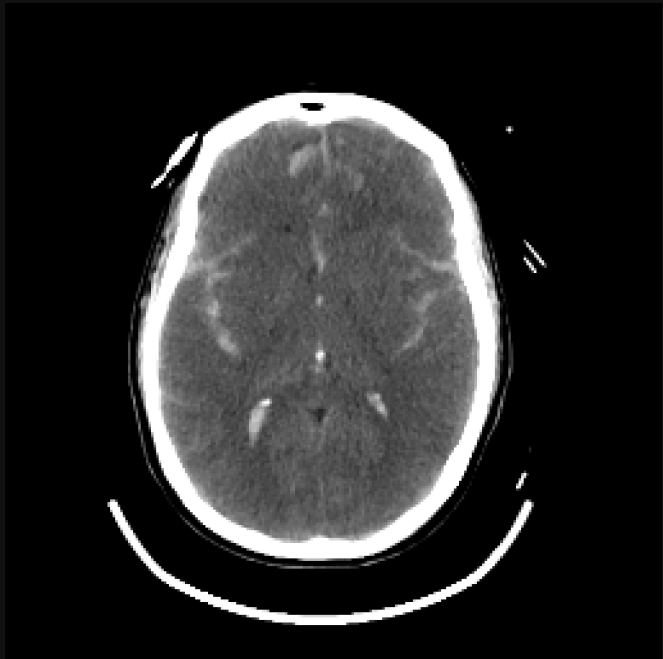

Axial (+3) Ground Truth



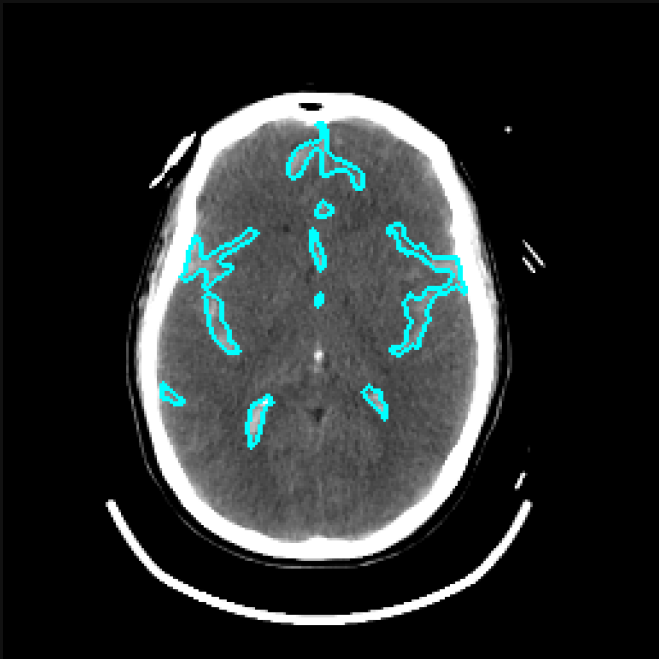

Axial (+3) Eval Composite



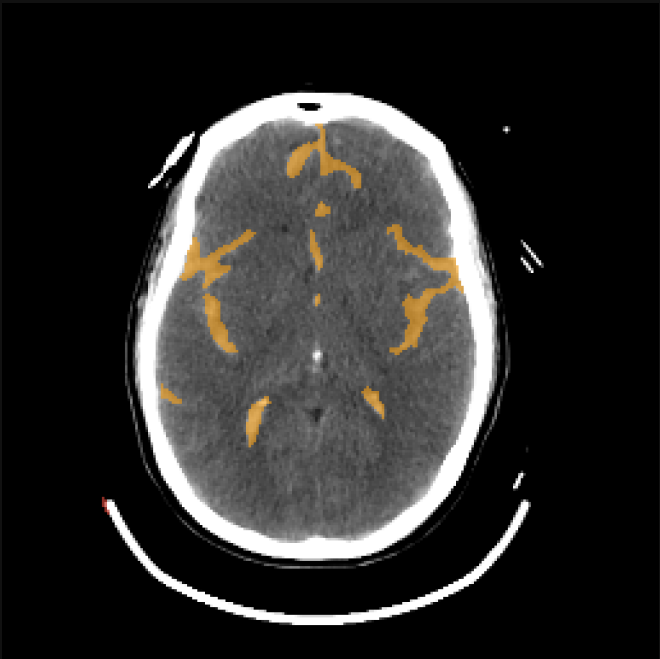

Patient: BHSD_0070
Dice: 0.0156 | IoU: 0.0078
Prec: 0.0469 | Rec: 0.0093 | Spec: 0.9993
TP:137 FP:2786 FN:14537 TN:4176844

GT Vol: 71.94 mL | Pred Vol: 14.33 mL
RVD: -80.1%
HD95: 87.11 mm | ASSD: 38.58 mm

Lesions GT/Pred: 22/13
Lesion Sens/Prec: 0.00/0.00

Optimal Thresh: 0.30 (Dice 0.0222)

Diagnosis:
Severe under-segmentation; missed significant hemorrhage volume.
True Positive: Missed 22 of 22 distinct hemorrhage foci entirely, despite
False Positive: Bulk overlap on the detected ones. Boundary distance is large
(HD95=87.1mm), indicating localized regions of substantial disagreement
False Negative: even where bulk overlap looks fine.
Ground Truth

Axial (Center) Image



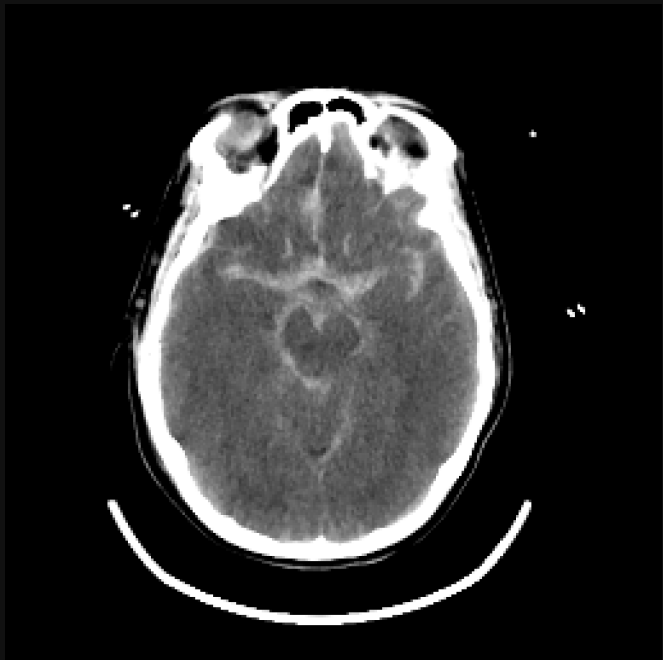

Axial (Center) Ground Truth



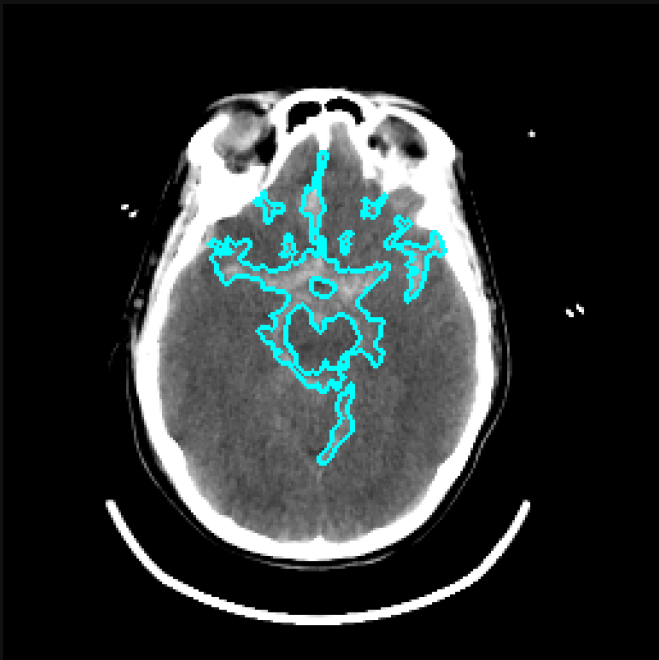

Axial (Center) Eval Composite



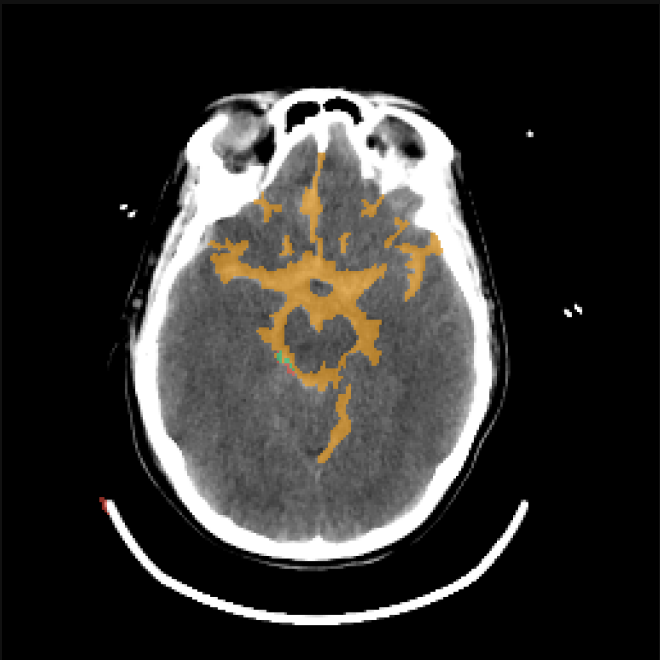

Axial (-3) Image



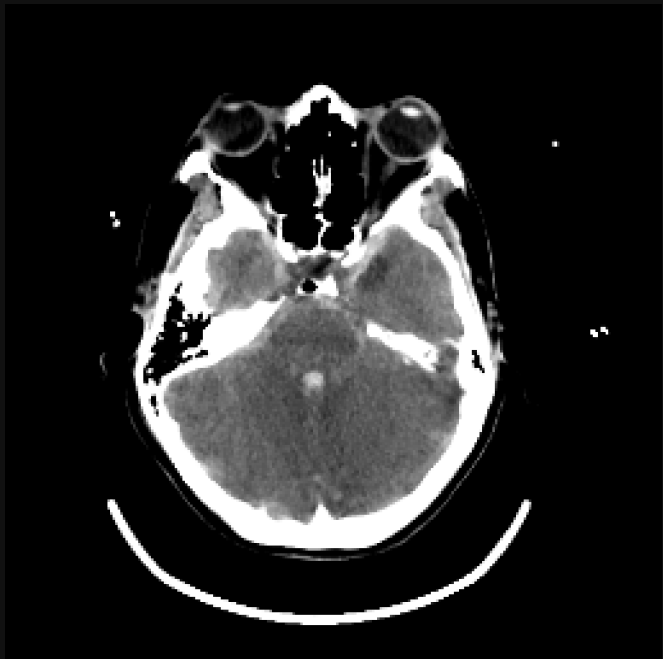

Axial (-3) Ground Truth



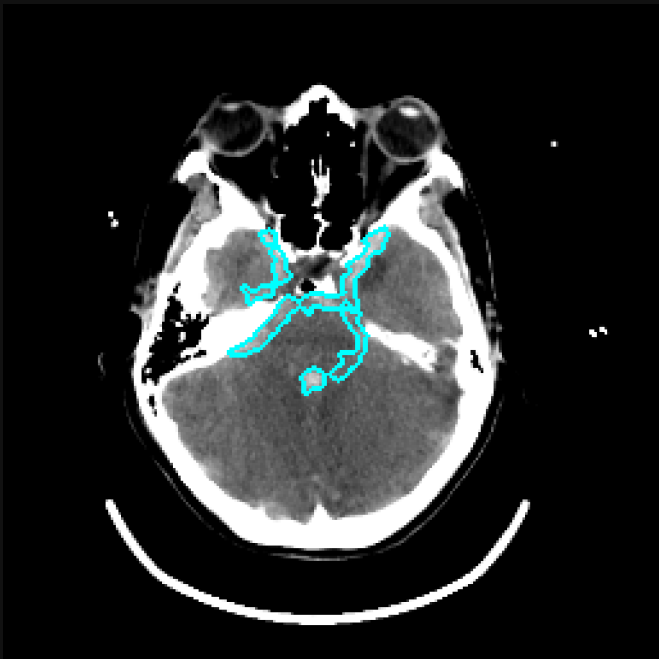

Axial (-3) Eval Composite

