Axial (+3) Image



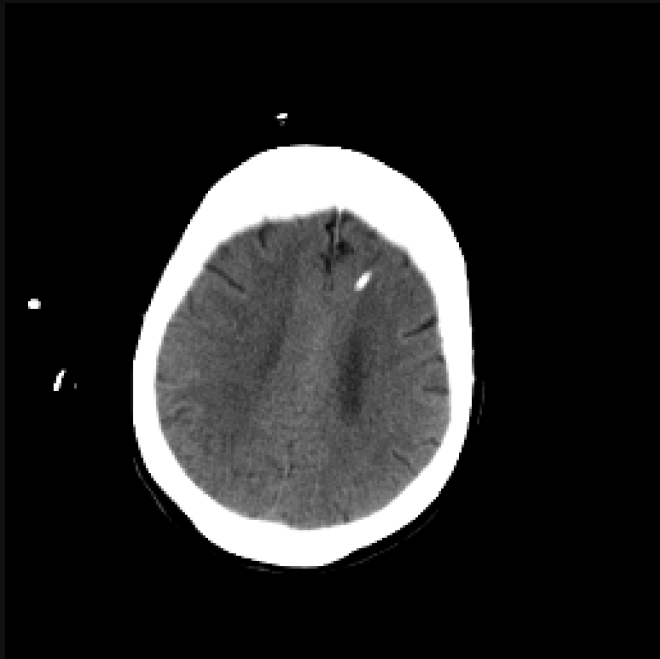

Axial (+3) Ground Truth



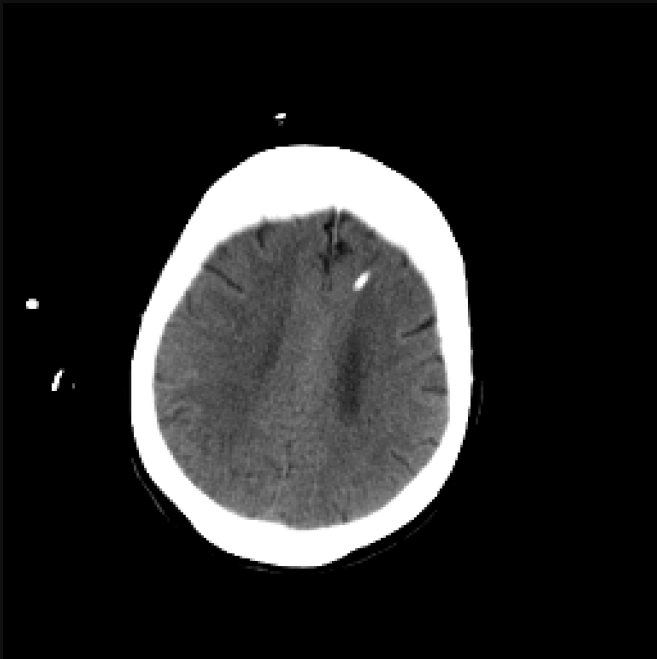

Axial (+3) Eval Composite



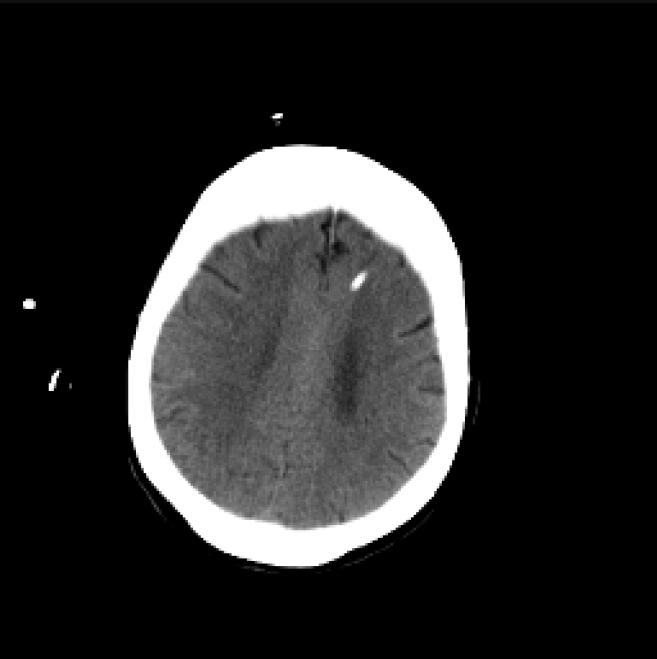

Patient: BHSD_0072
Dice: 0.0684 | IoU: 0.0354
Prec: 0.0396 | Rec: 0.2528 | Spec: 0.9987
TP:228 FP:5536 FN:674 TN:4187866

GT Vol: 5.13 mL | Pred Vol: 32.77 mL
RVD: +539.0%
HD95: 38.03 mm | ASSD: 18.68 mm

Lesions GT/Pred: 2/3
Lesion Sens/Prec: 0.50/0.33

Optimal Thresh: 0.30 (Dice 0.0748)

Diagnosis:
Severe over-segmentation; spurious false-positive clusters present.
Multi-focal case: missed 1 of 2 distinct hemorrhage foci entirely, despite dense false-positive overlap on the detected ones. Boundary distance is large (HD95=38.0mm), indicating localized regions of substantial disagreement even where bulk overlap looks fine.

Legend:
True Positive
False Positive
False Negative
Ground Truth

Axial (Center) Image



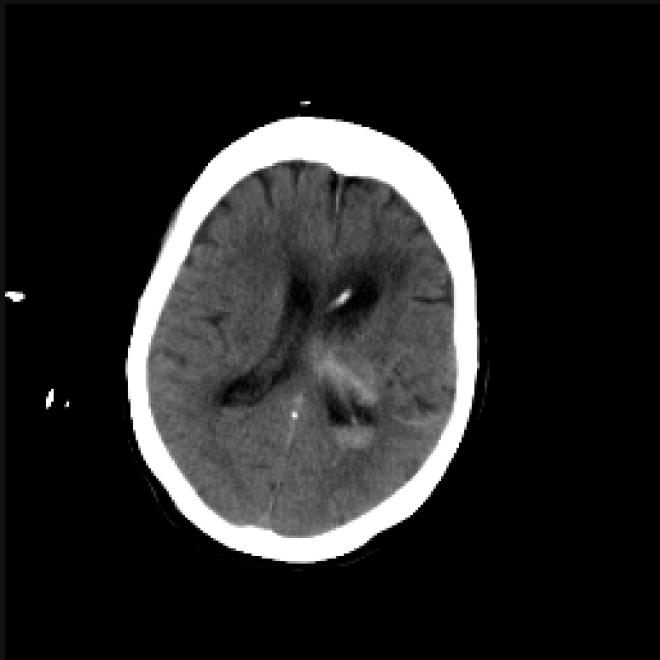

Axial (Center) Ground Truth



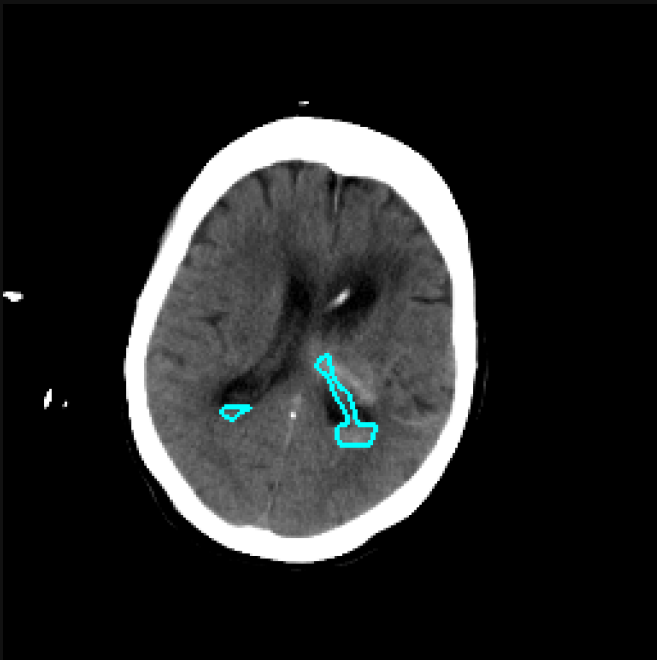

Axial (Center) Eval Composite



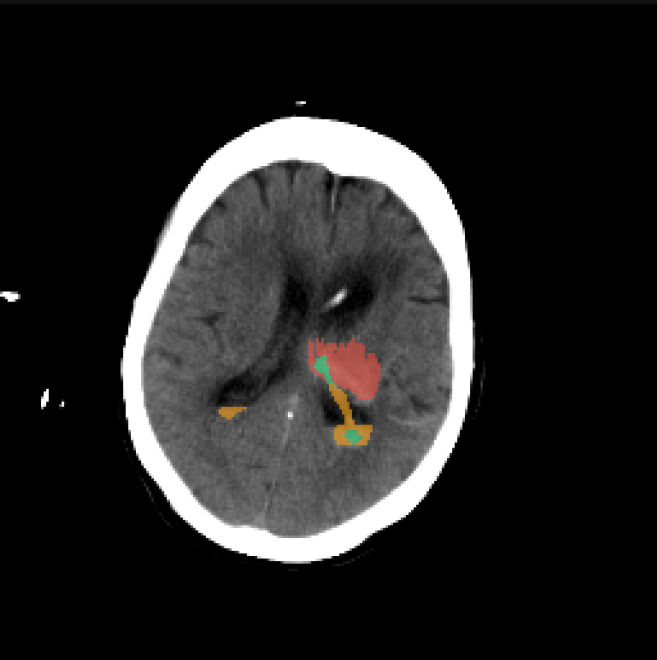

Axial (-3) Image



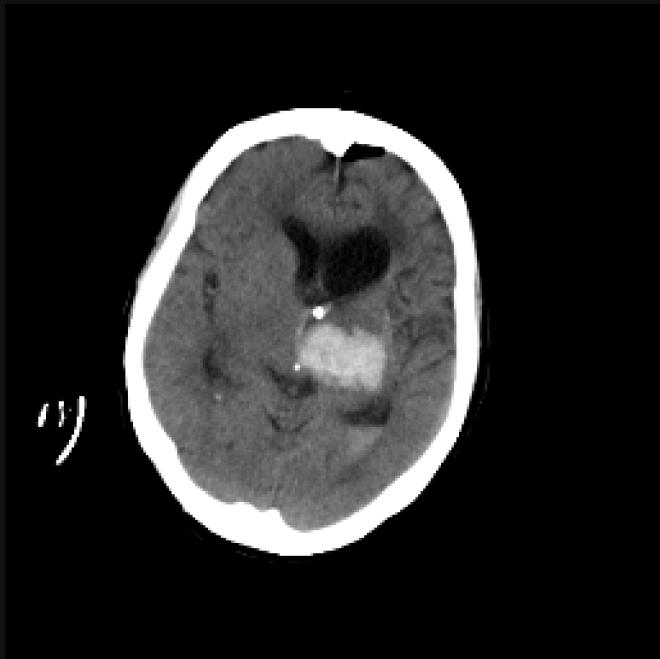

Axial (-3) Ground Truth



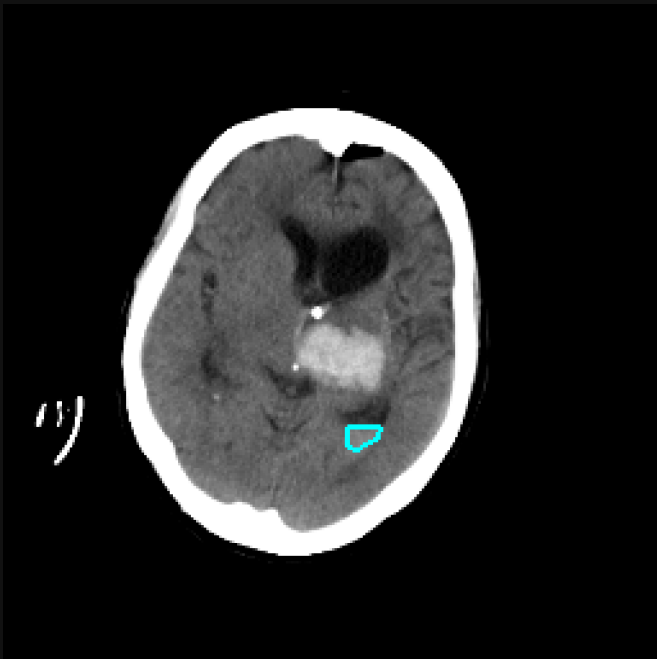

Axial (-3) Eval Composite

