Axial (+3) Image



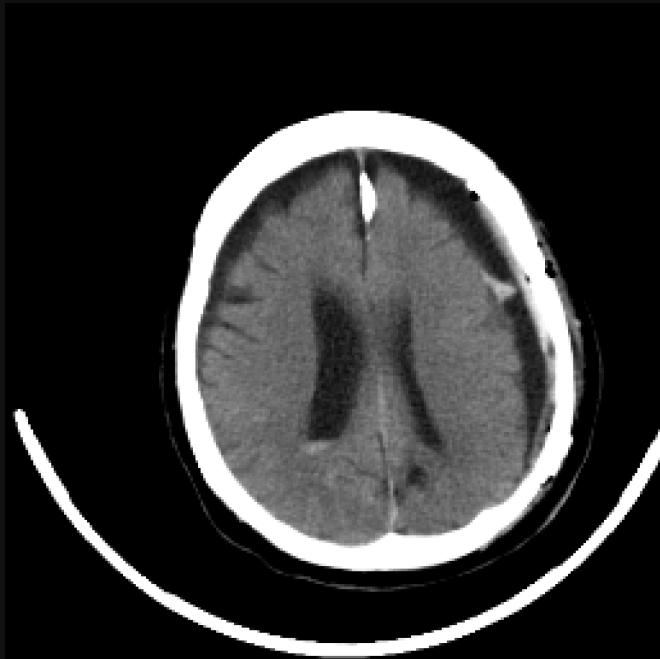

Axial (+3) Ground Truth



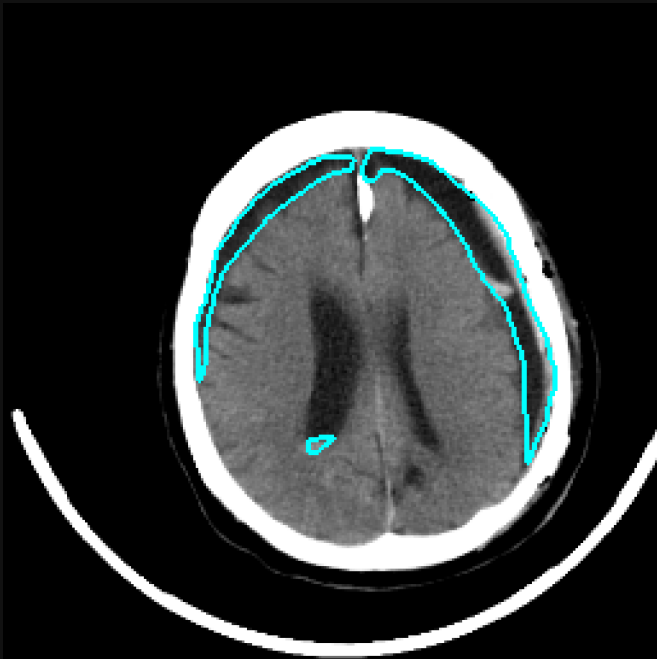

Axial (+3) Eval Composite



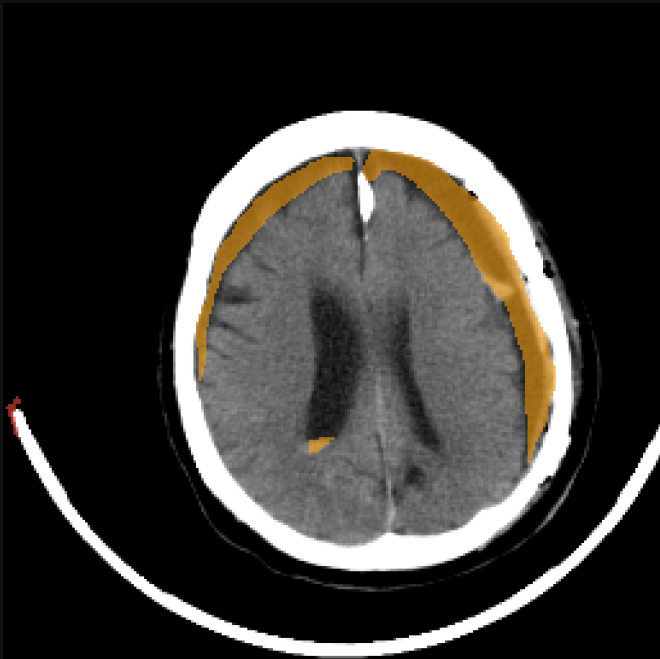

Patient: BHSD_0073
Dice: 0.0131 | IoU: 0.0066
Prec: 0.2304 | Rec: 0.0068 | Spec: 0.9997
TP:311 FP:1039 FN:45674 TN:4147280

GT Vol: 219.27 mL | Pred Vol: 6.44 mL
RVD: -97.1%
HD95: 101.17 mm | ASSD: 50.43 mm

Lesions GT/Pred: 9/4
Lesion Sens/Prec: 0.00/0.00

Optimal Thresh: 0.30 (Dice 0.0180)

Diagnosis:
Severe under-segmentation; missed significant hemorrhage volume.
Multi-focal case: missed 9 of 9 distinct hemorrhage foci entirely, despite
containing pixel-level overlap on the detected ones. Boundary distance is
large (HD95=101.2mm), indicating localized regions of substantial
disagreement even where bulk overlap looks fine.

Legend:
True Positive
False Positive
False Negative
Ground Truth

Axial (Center) Image



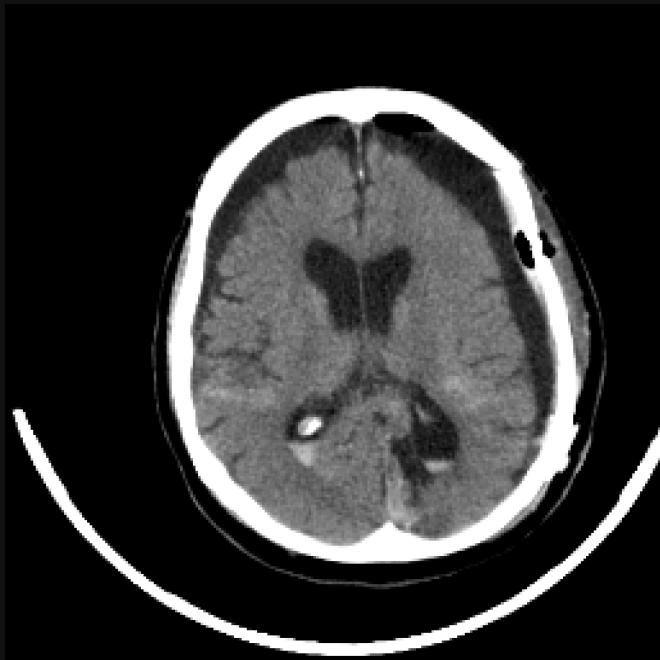

Axial (Center) Ground Truth



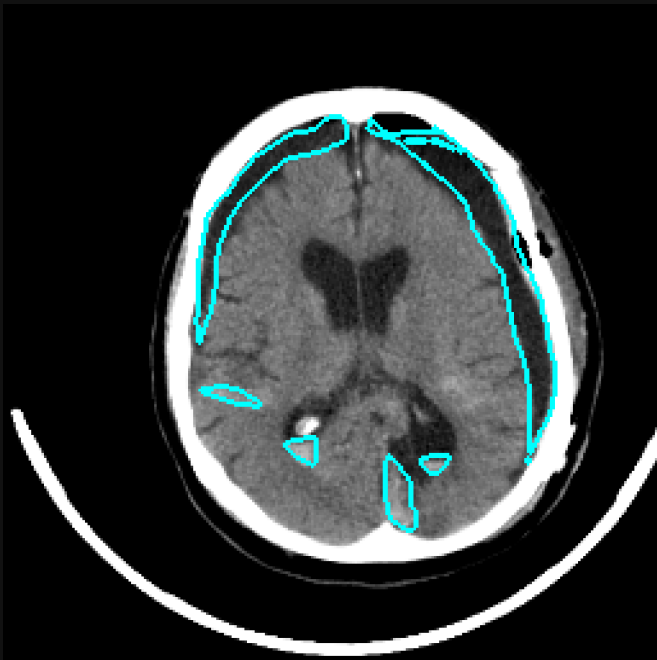

Axial (Center) Eval Composite



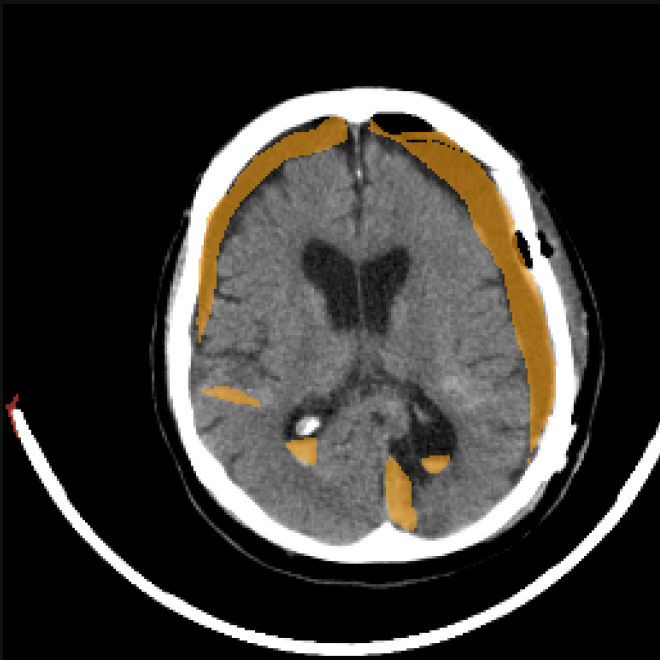

Axial (-3) Image



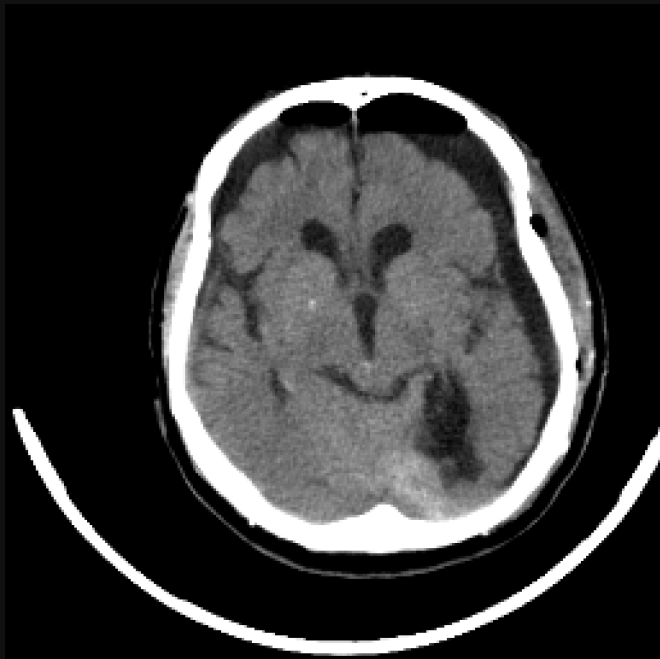

Axial (-3) Ground Truth



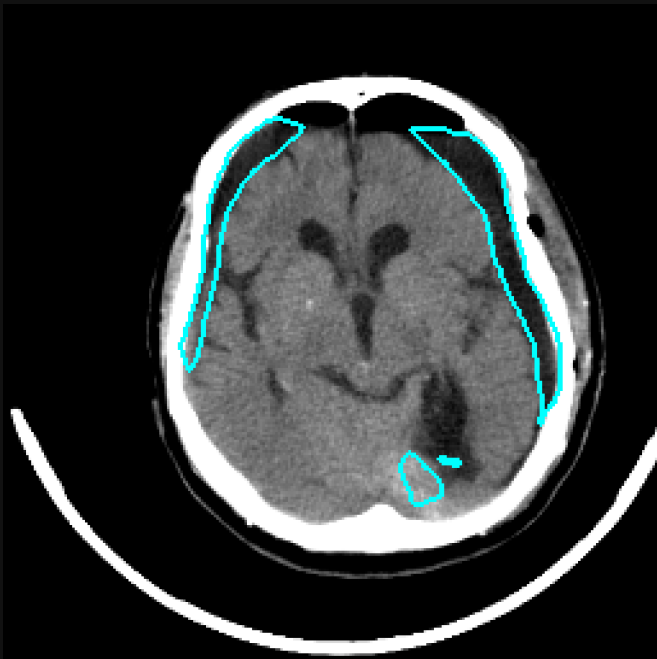

Axial (-3) Eval Composite

