Axial (+3) Image



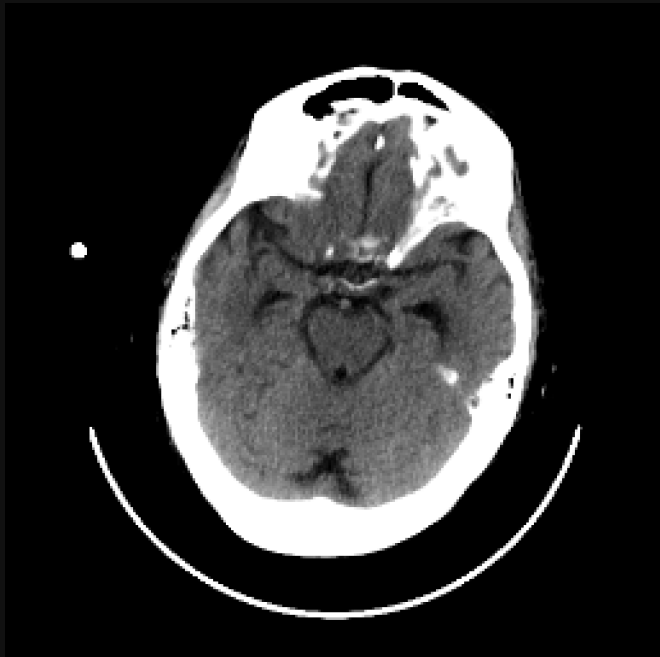

Axial (+3) Ground Truth



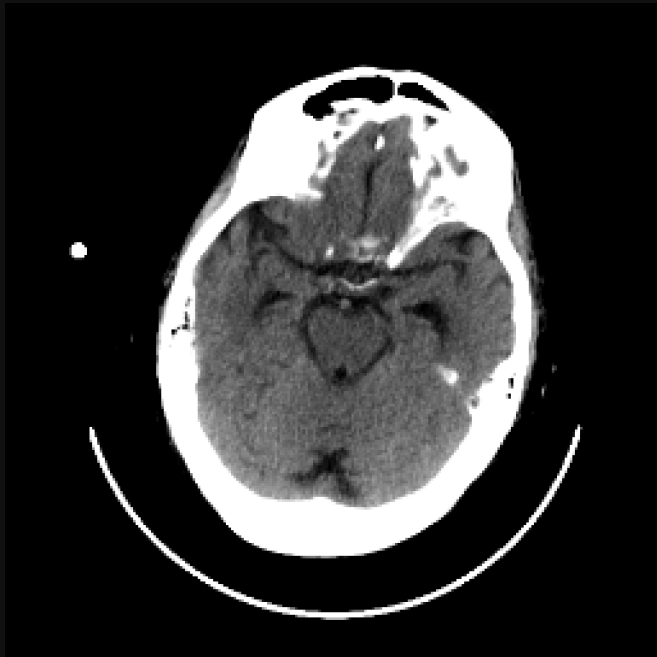

Axial (+3) Eval Composite



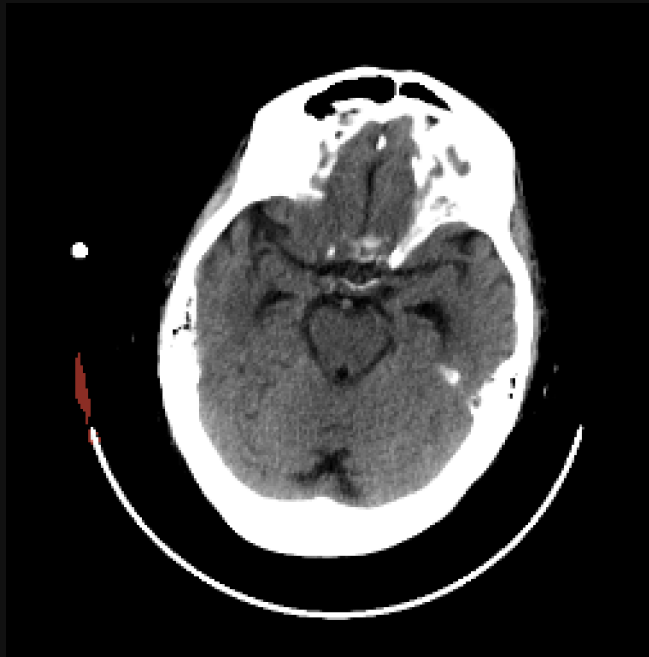

Patient: BHSD_0076
Dice: 0.0000 | IoU: 0.0000
Prec: 0.0000 | Rec: 0.0000 | Spec: 0.9993
TP:0 FP:2985 FN:1111 TN:4190208

GT Vol: 5.30 mL | Pred Vol: 14.23 mL
RVD: +168.7%
HD95: 138.38 mm | ASSD: 91.47 mm

Lesions GT/Pred: 4/9
Lesion Sens/Prec: 0.00/0.00

Optimal Thresh: 0.30 (Dice 0.0000)

Diagnosis:
Severe over-segmentation; spurious false-positive clusters present.
Main force false-positive missed 4 of 4 distinct hemorrhage foci entirely, despite
detractive false-positive overlap on the detected ones. Boundary distance is
large (HD95 = 138.4mm), indicating localized regions of substantial
disagreement even where bulk overlap looks fine.

Axial (Center) Image



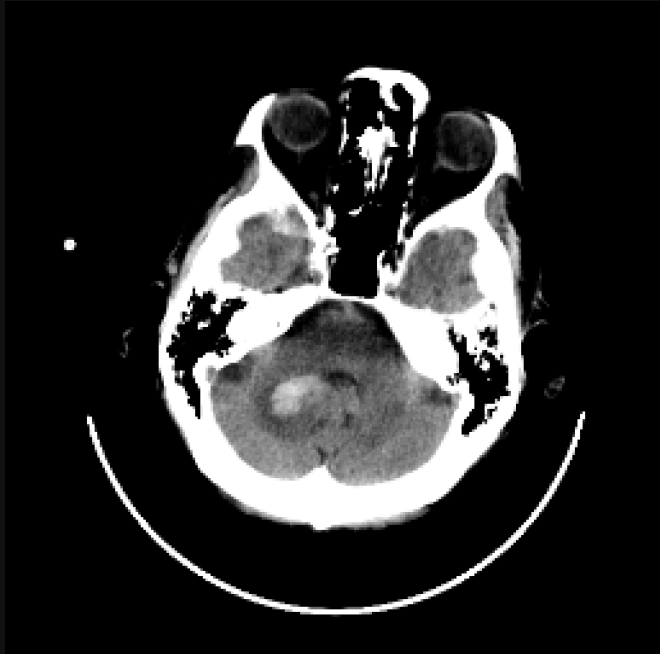

Axial (Center) Ground Truth



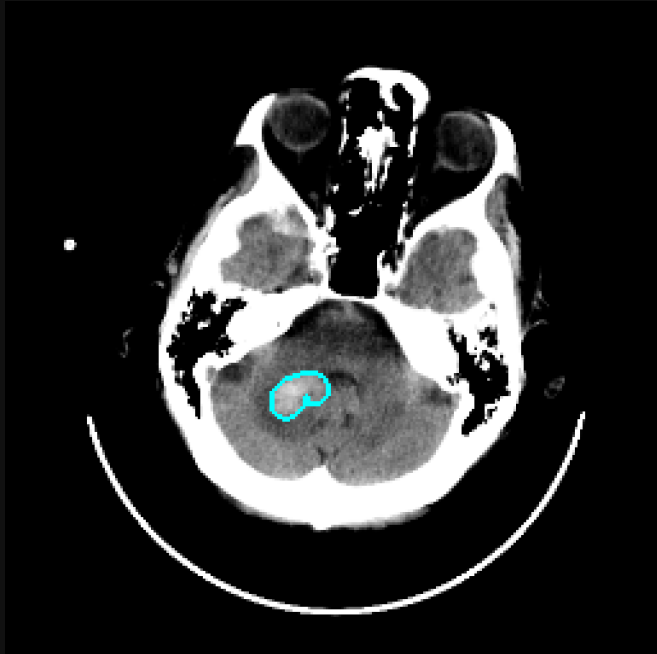

Axial (Center) Eval Composite



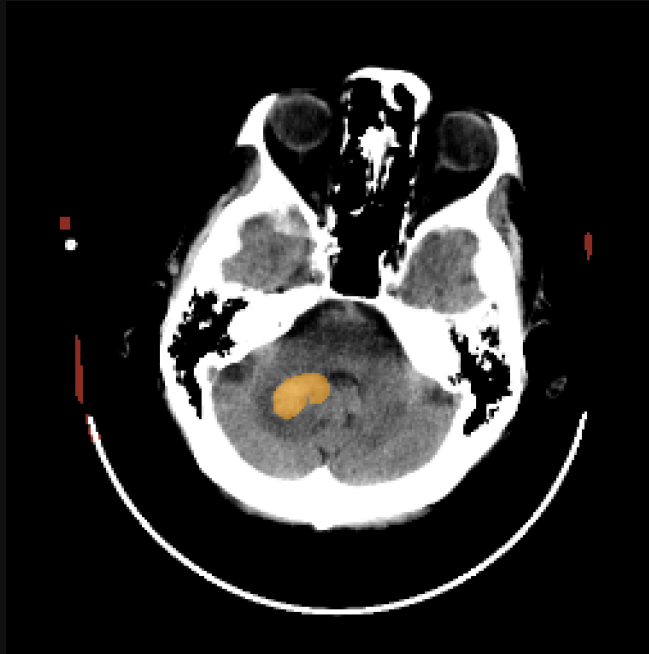

Axial (-3) Image



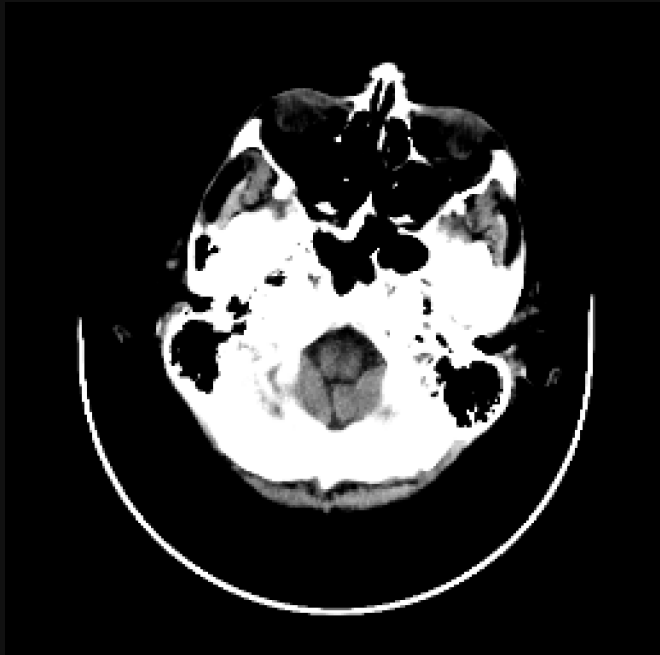

Axial (-3) Ground Truth



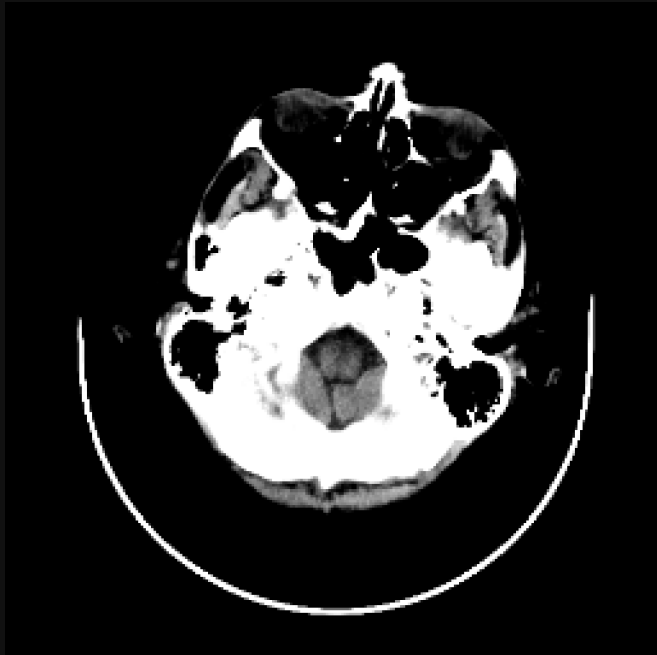

Axial (-3) Eval Composite

