Axial (+3) Image



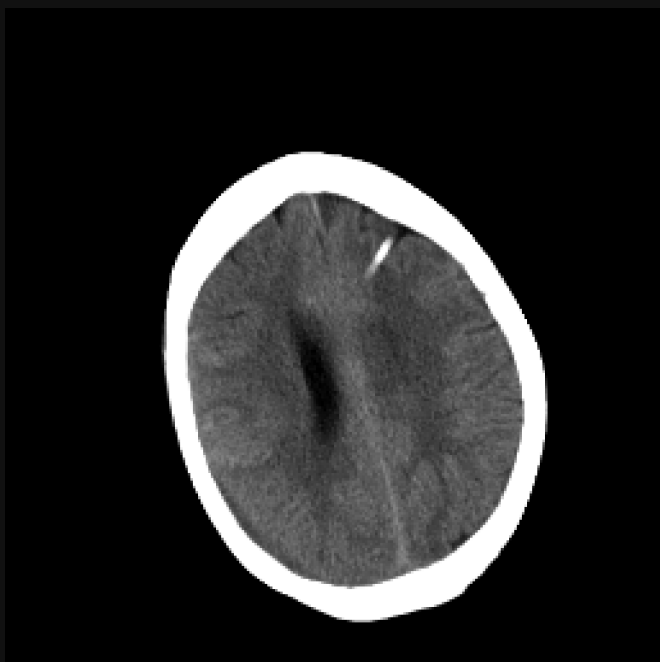

Axial (+3) Ground Truth



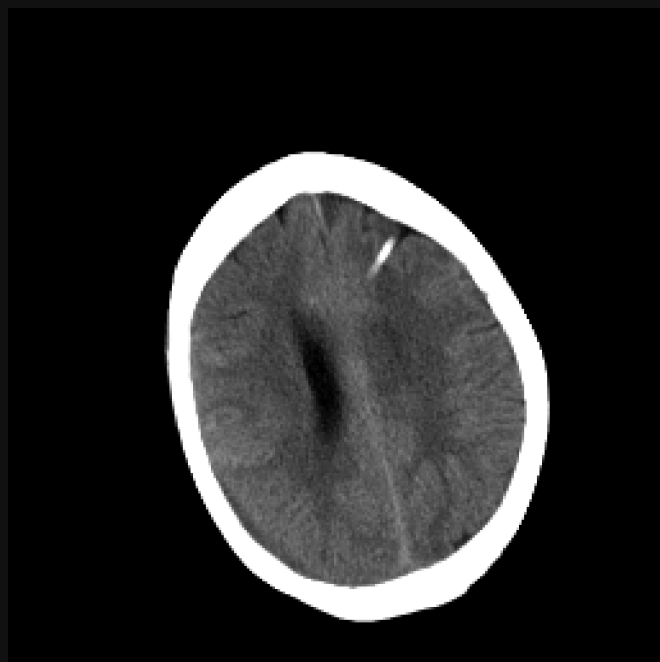

Axial (+3) Eval Composite



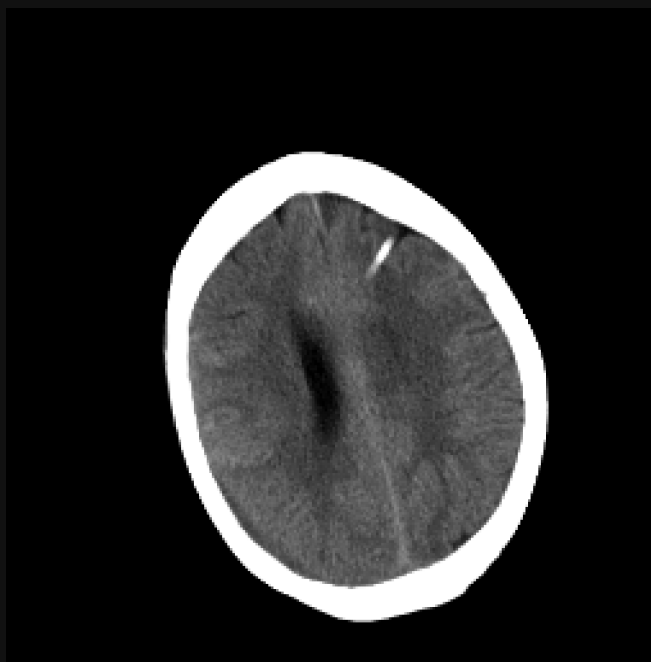

Patient: BHSD_0078
Dice: 0.0000 | IoU: 0.0000
Prec: 0.0000 | Rec: 0.0000 | Spec: 0.9996
TP:0 FP:1620 FN:252 TN:4192432

GT Vol: 1.20 mL | Pred Vol: 7.72 mL
RVD: +542.9%
HD95: 132.48 mm | ASSD: 104.84 mm

Lesions GT/Pred: 4/7
Lesion Sens/Prec: 0.00/0.00

Optimal Thresh: 0.30 (Dice 0.0000)

Diagnosis:

Severe over-segmentation; spurious false-positive clusters present. Many false-positive missed 4 of 4 distinct hemorrhage foci entirely, despite $\sim 20\%$ false-positive overlap on the detected ones. Boundary distance is large ($HD_{95} = 132.5\text{mm}$), indicating localized regions of substantial disagreement even where bulk overlap looks fine.

 Ground Truth

Axial (Center) Image



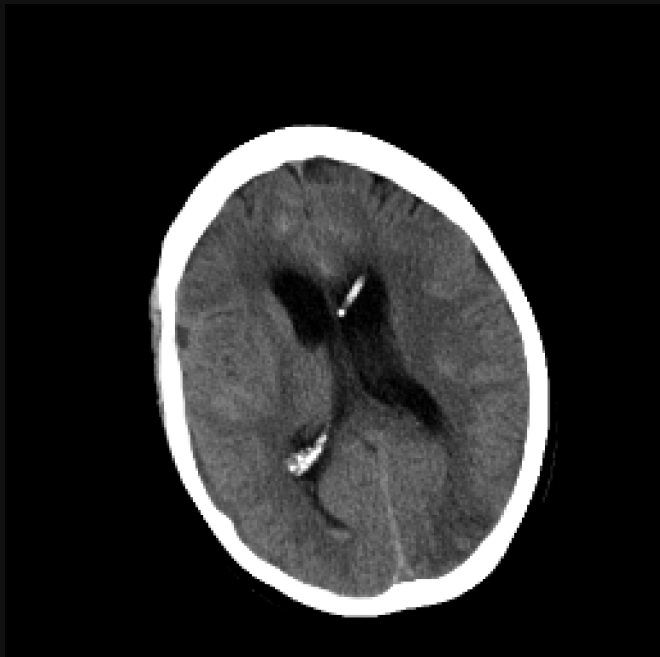

Axial (Center) Ground Truth



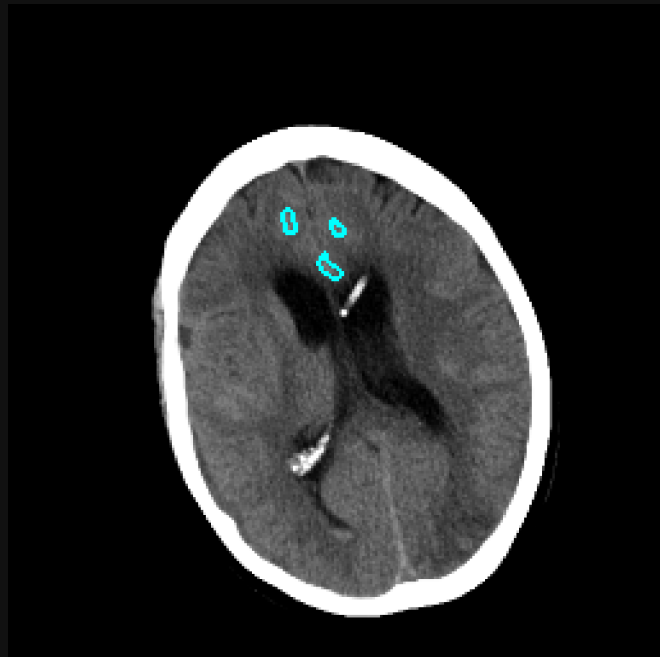

Axial (Center) Eval Composite



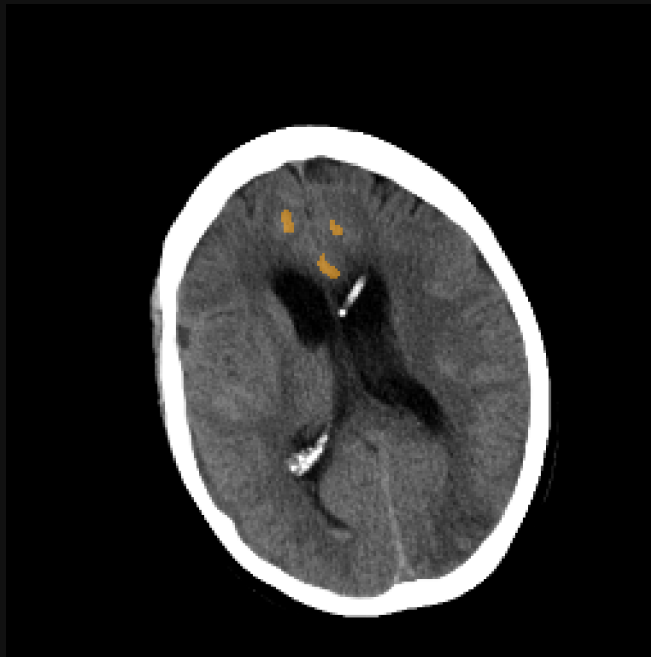

Axial (-3) Image



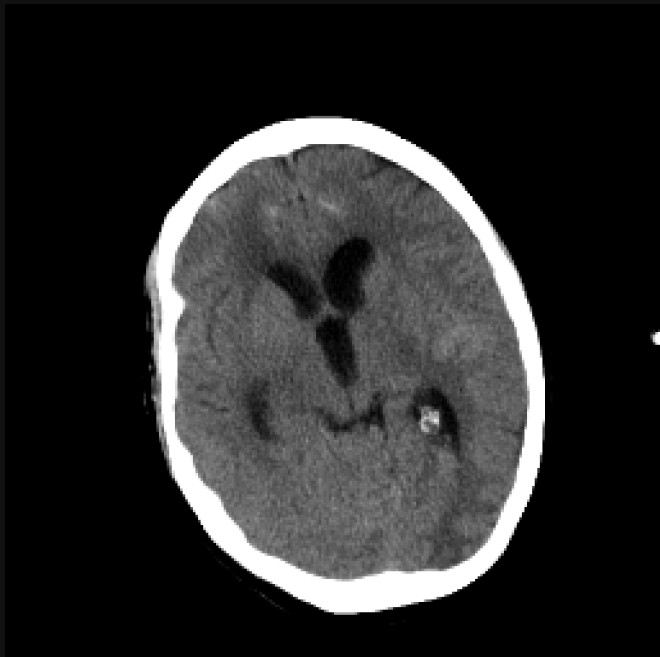

Axial (-3) Ground Truth



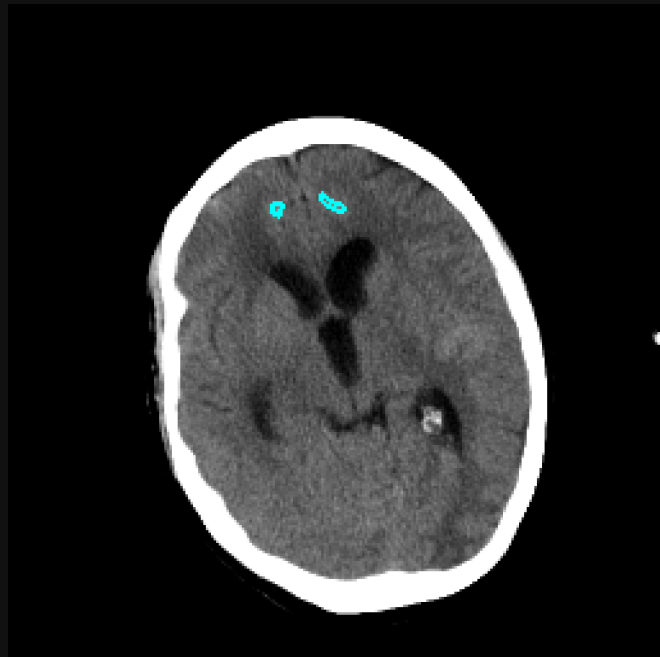

Axial (-3) Eval Composite

