

Axial (+3) Image



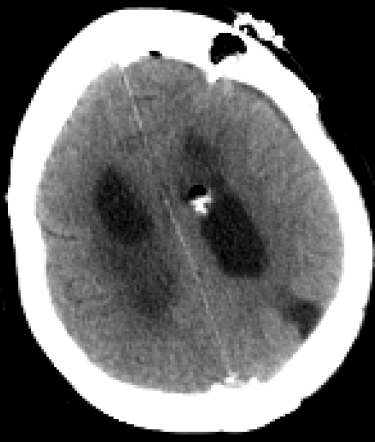

Axial (+3) Ground Truth



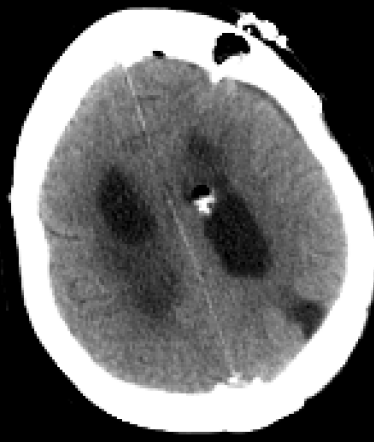

Axial (+3) Eval Composite



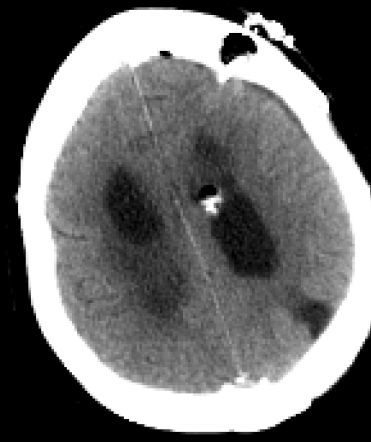

Patient: BHSD_0080
Dice: 0.0000 | IoU: 0.0000
Prec: 0.0000 | Rec: 0.0000 | Spec: 0.9997
TP:0 FP:1380 FN:2918 TN:4190006

GT Vol: 13.91 mL | Pred Vol: 6.58 mL
RVD: -52.7%
HD95: 99.40 mm | ASSD: 71.11 mm

Lesions GT/Pred: 3/7
Lesion Sens/Prec: 0.00/0.00

Optimal Thresh: 0.30 (Dice 0.0000)

Diagnosis:
Severe under-segmentation; missed significant hemorrhage volume.
Main focus: Bulk missed 3 of 3 distinct hemorrhage foci entirely, despite
certain false positive overlap on the detected ones. Boundary distance is
large (HD95 = 99.4mm), indicating localized regions of substantial
disagreement even where bulk overlap looks fine.
Ground Truth

Axial (Center) Image



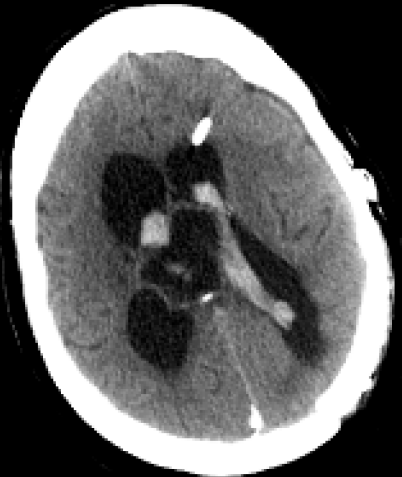

Axial (Center) Ground Truth



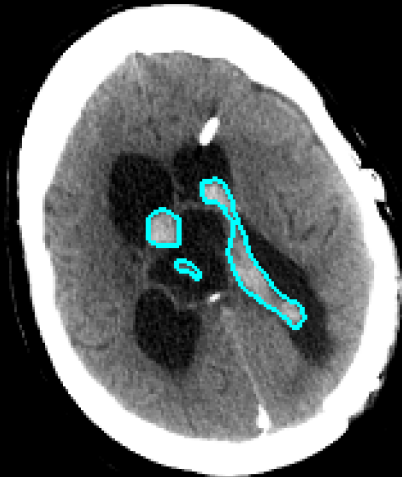

Axial (Center) Eval Composite



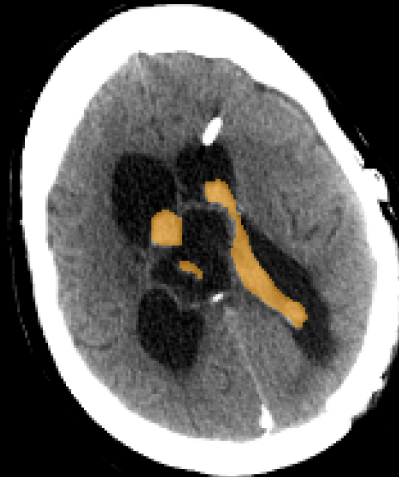

Axial (-3) Image



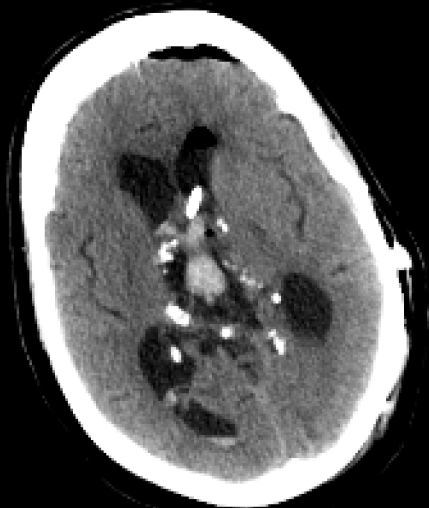

Axial (-3) Ground Truth



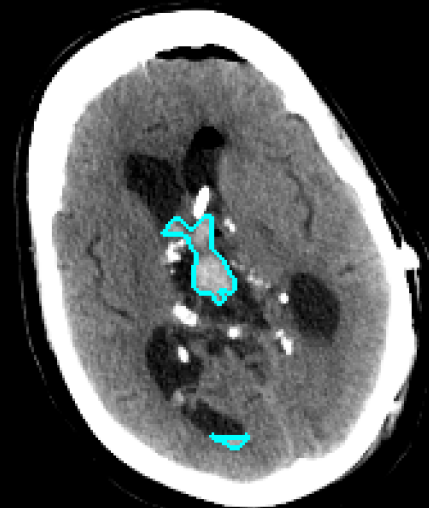

Axial (-3) Eval Composite

