Axial (+3) Image



Axial (+3) Ground Truth



Axial (+3) Eval Composite



Patient: BHSD_0081
Dice: 0.0000 | IoU: 0.0000
Prec: 0.0000 | Rec: 0.0000 | Spec: 0.9995
TP:0 FP:2266 FN:164 TN:4191874

GT Vol: 1.53 mL | Pred Vol: 21.18 mL
RVD: +1281.7%
HD95: 57.97 mm | ASSD: 35.51 mm

Lesions GT/Pred: 5/5
Lesion Sens/Prec: 0.00/0.00

Optimal Thresh: 0.30 (Dice 0.0000)

Diagnosis:
Severe over-segmentation; spurious false-positive clusters present.
True Positive
False Positive
False Negative
Ground Truth

Multi-focal case: missed 5 of 5 distinct hemorrhage foci entirely, despite center pixel overlap on the detected ones. Boundary distance is large (HD95=58.0mm), indicating localized regions of substantial disagreement even where bulk overlap looks fine.

Ground Truth

Axial (Center) Image



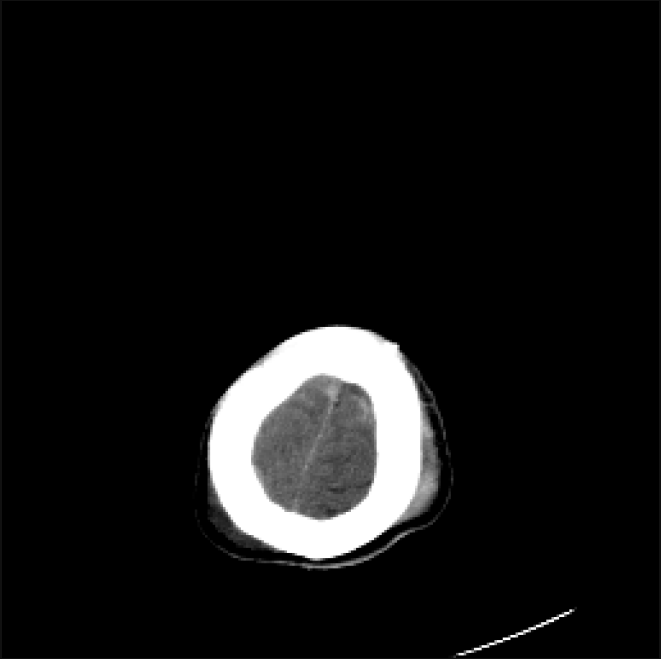

Axial (Center) Ground Truth



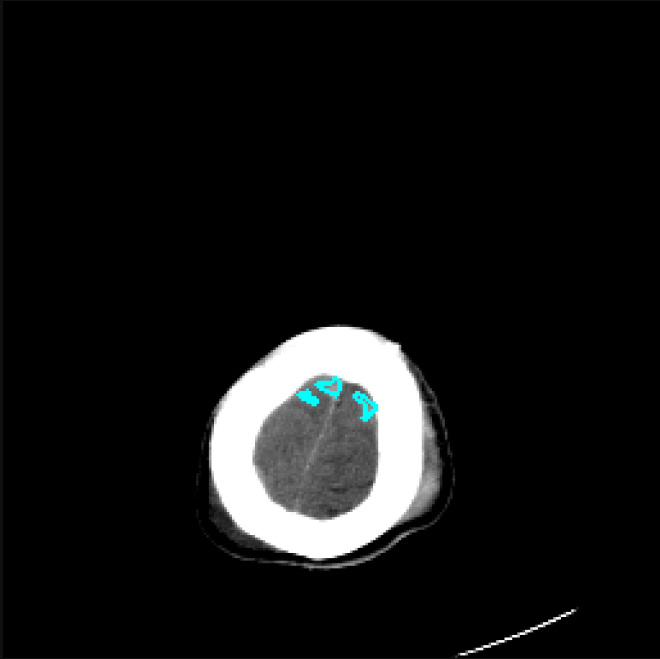

Axial (Center) Eval Composite



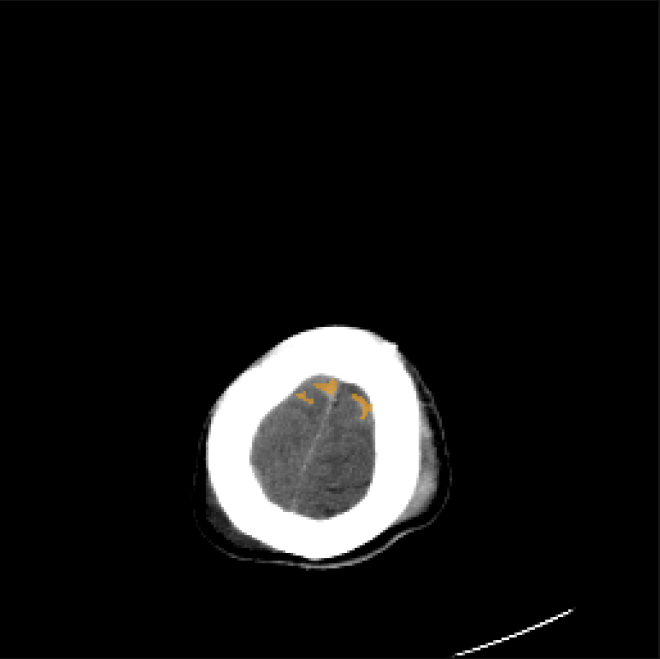

Axial (-3) Image



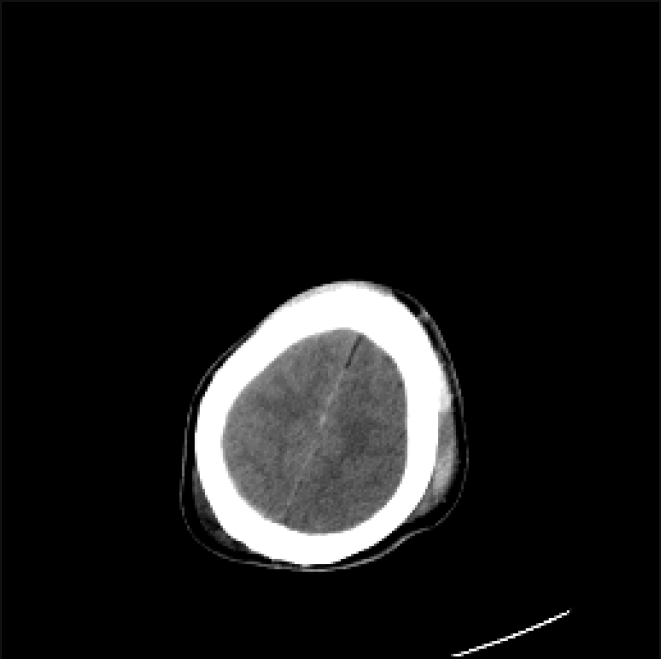

Axial (-3) Ground Truth



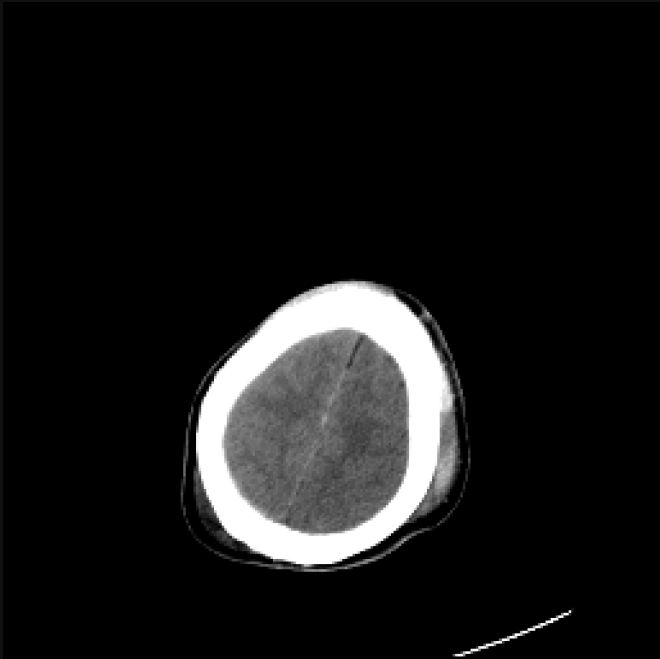

Axial (-3) Eval Composite

