Axial (+3) Image



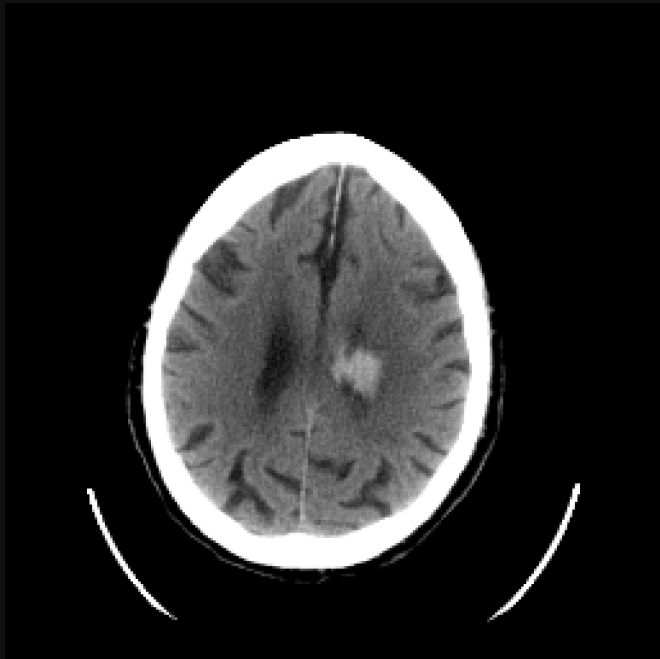

Axial (+3) Ground Truth



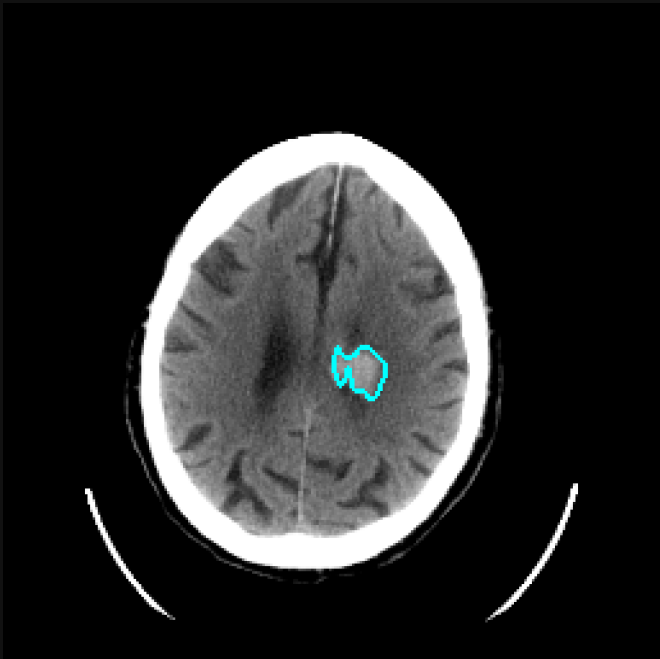

Axial (+3) Eval Composite



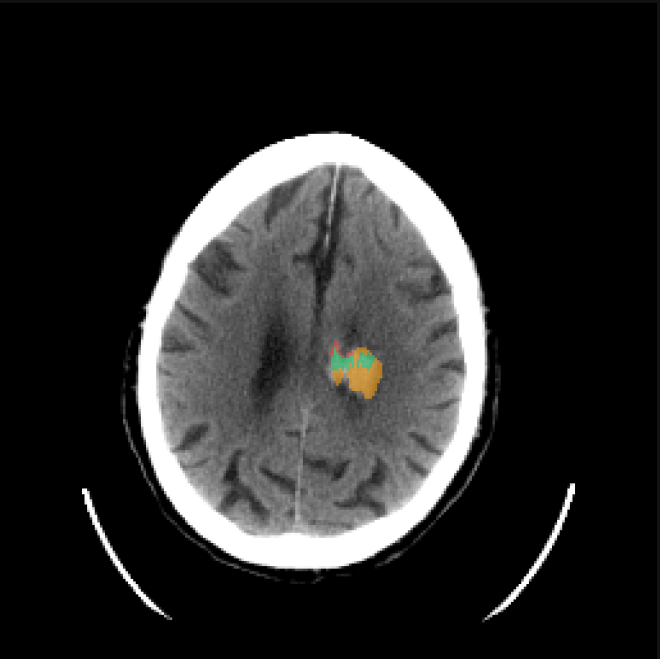

Patient: BHSD_0082
Dice: 0.3486 | IoU: 0.2111
Prec: 0.2565 | Rec: 0.5440 | Spec: 0.9989
TP:1583 FP:4589 FN:1327 TN:4186805

GT Vol: 13.88 mL | Pred Vol: 29.43 mL
RVD: +112.1%
HD95: 108.03 mm | ASSD: 65.40 mm

Lesions GT/Pred: 4/4
Lesion Sens/Prec: 0.25/0.25

Optimal Thresh: 0.70 (Dice 0.3715)

Diagnosis:
Severe over-segmentation; spurious false-positive clusters present.
Multi-focal case: missed 3 of 4 distinct hemorrhage foci entirely, despite dense pixel-level overlap on the detected ones. Boundary distance is large (HD95=108.0mm), indicating localized regions of substantial disagreement even where bulk overlap looks fine.

Legend:
True Positive
False Positive
False Negative
Ground Truth

Axial (Center) Image



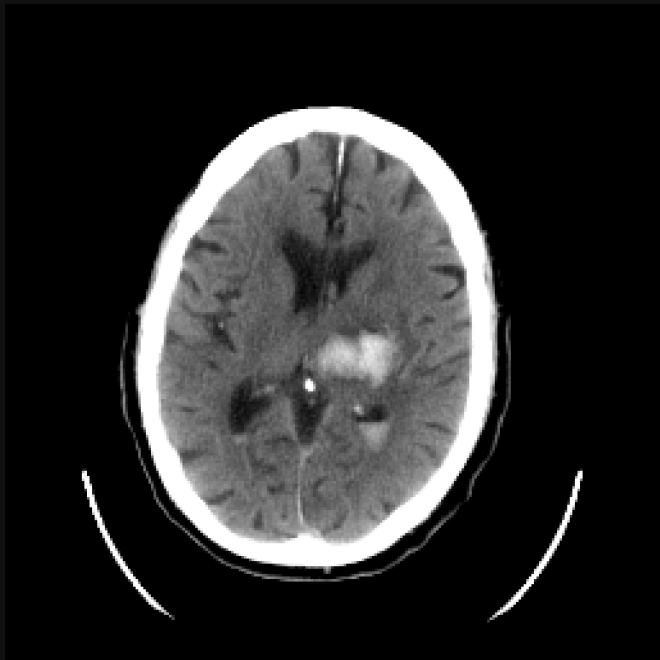

Axial (Center) Ground Truth



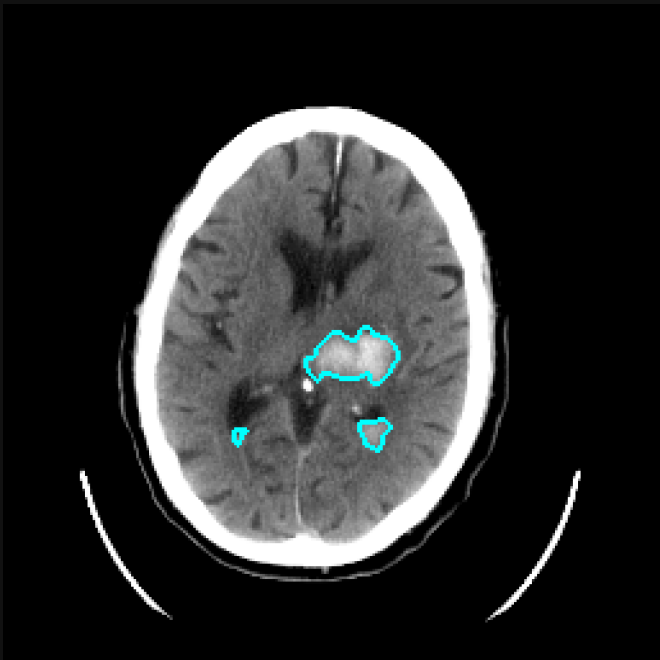

Axial (Center) Eval Composite



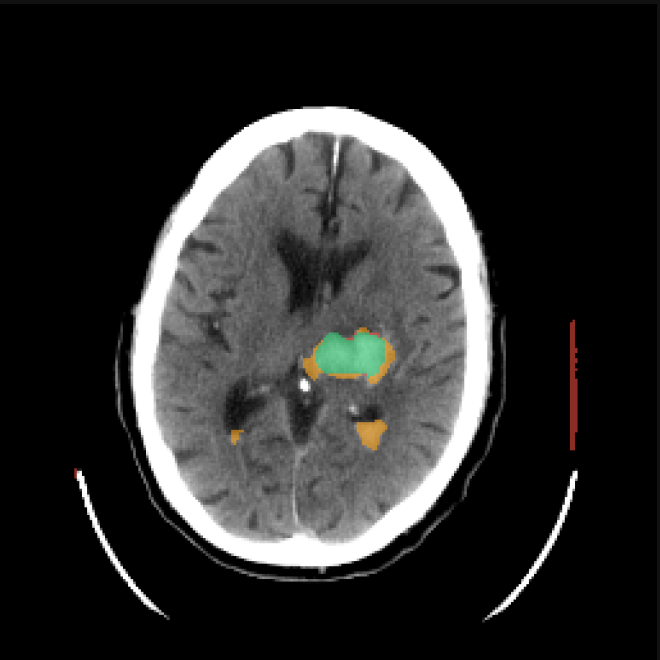

Axial (-3) Image



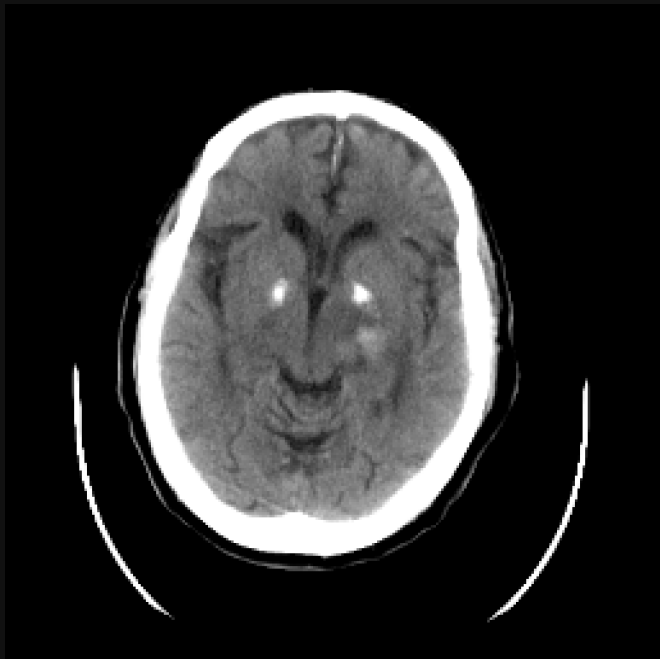

Axial (-3) Ground Truth



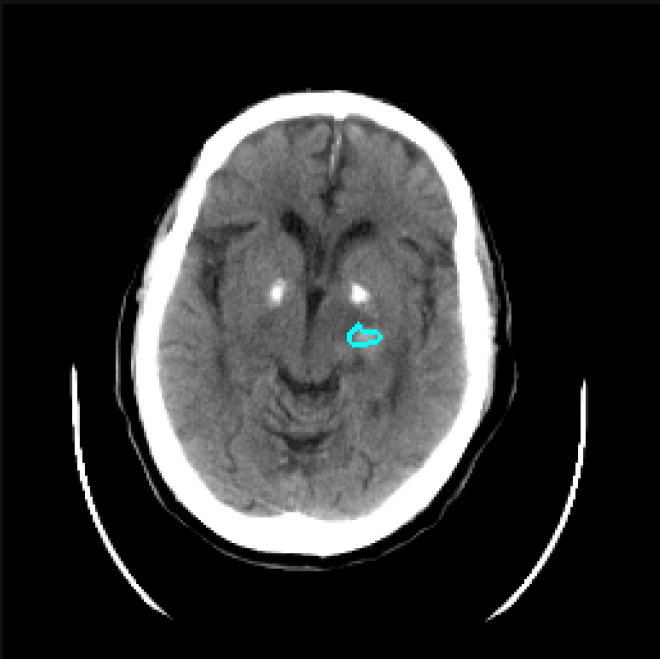

Axial (-3) Eval Composite

