Axial (+3) Image



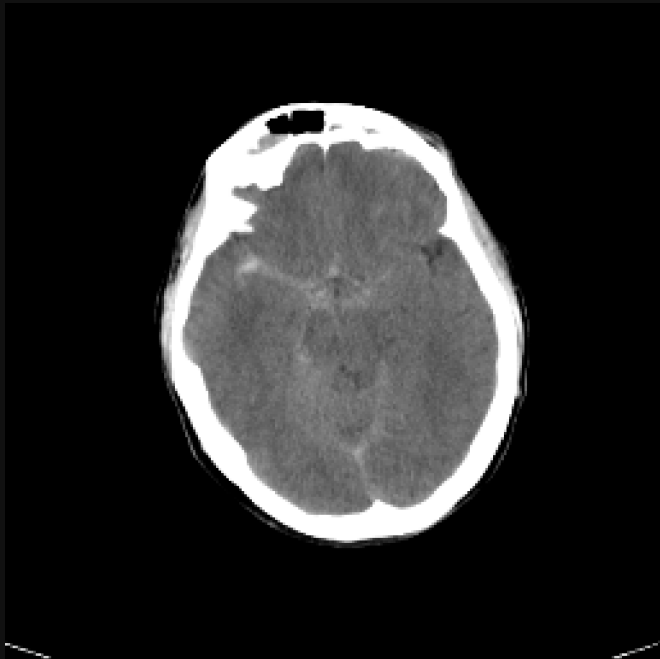

Axial (+3) Ground Truth



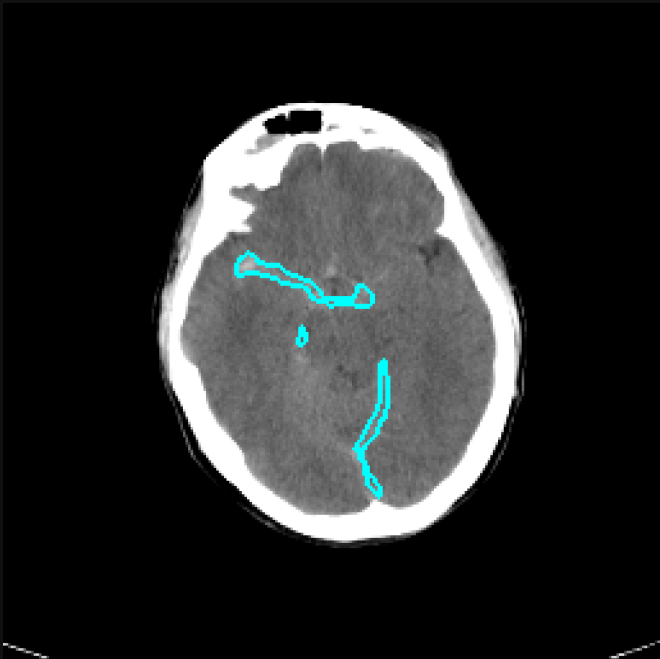

Axial (+3) Eval Composite



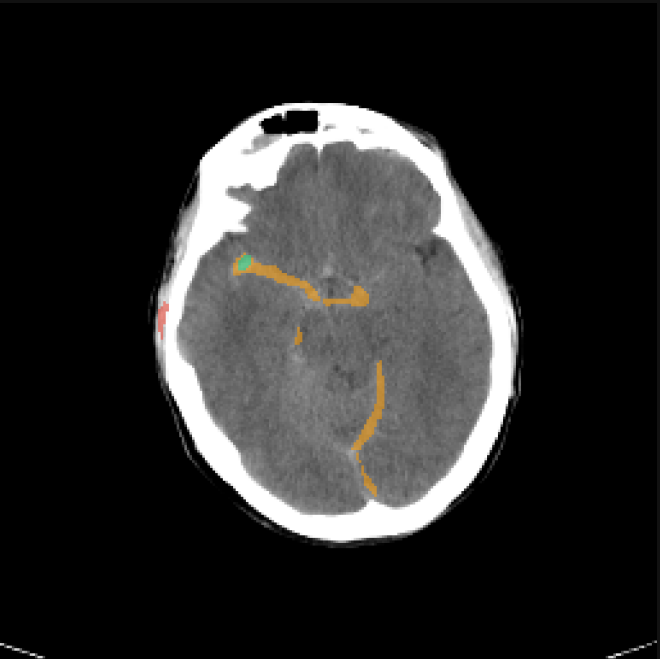

Patient: BHSD_0083
Dice: 0.0186 | IoU: 0.0094
Prec: 0.0721 | Rec: 0.0107 | Spec: 0.9999
TP:41 FP:528 FN:3801 TN:4189934

GT Vol: 23.98 mL | Pred Vol: 3.55 mL
RVD: -85.2%
HD95: 114.27 mm | ASSD: 45.57 mm

Lesions GT/Pred: 5/7
Lesion Sens/Prec: 0.00/0.00

Optimal Thresh: 0.30 (Dice 0.0204)

Diagnosis:
Severe under-segmentation; missed significant hemorrhage volume.
Multi-focal case: missed 5 of 5 distinct hemorrhage foci entirely, despite
distant false positive overlap on the detected ones. Boundary distance is
large (HD95=114.3mm), indicating localized regions of substantial
disagreement even where bulk overlap looks fine.

Legend:
True Positive
False Positive
False Negative
Ground Truth

Axial (Center) Image



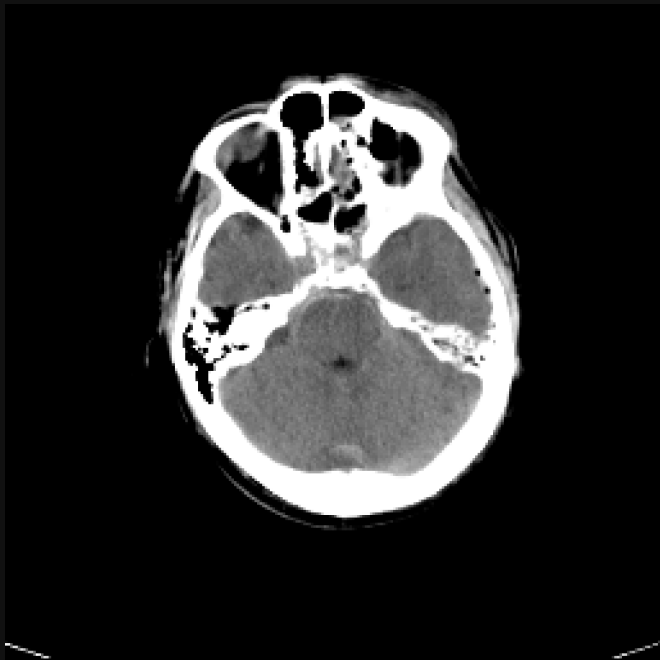

Axial (Center) Ground Truth



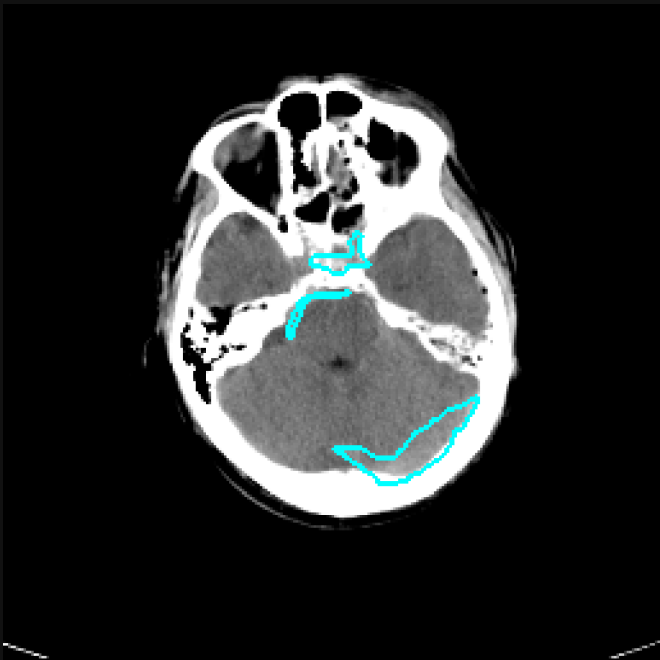

Axial (Center) Eval Composite



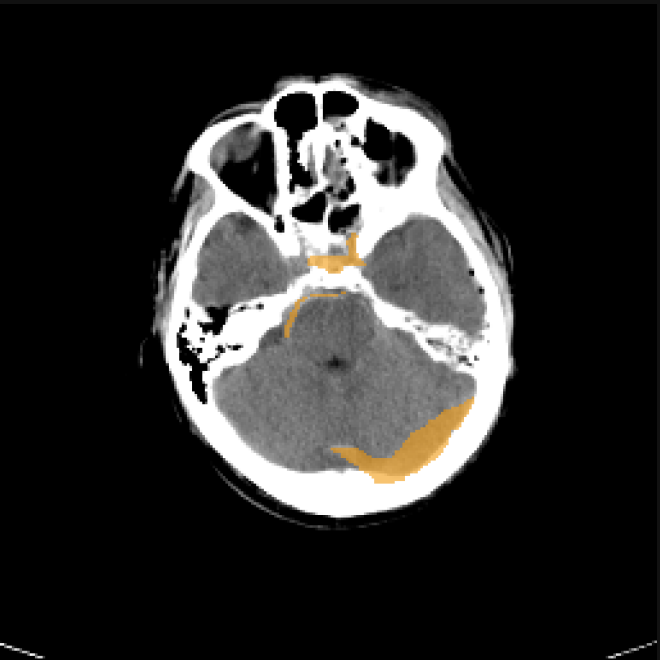

Axial (-3) Image



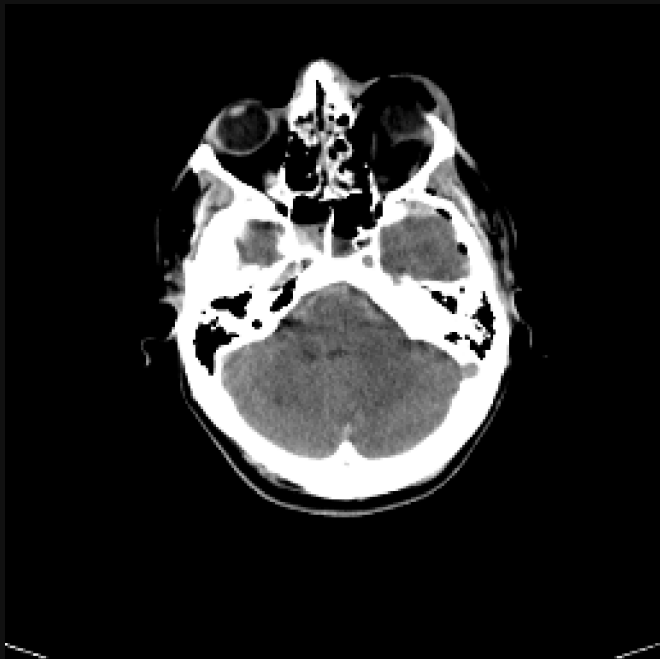

Axial (-3) Ground Truth



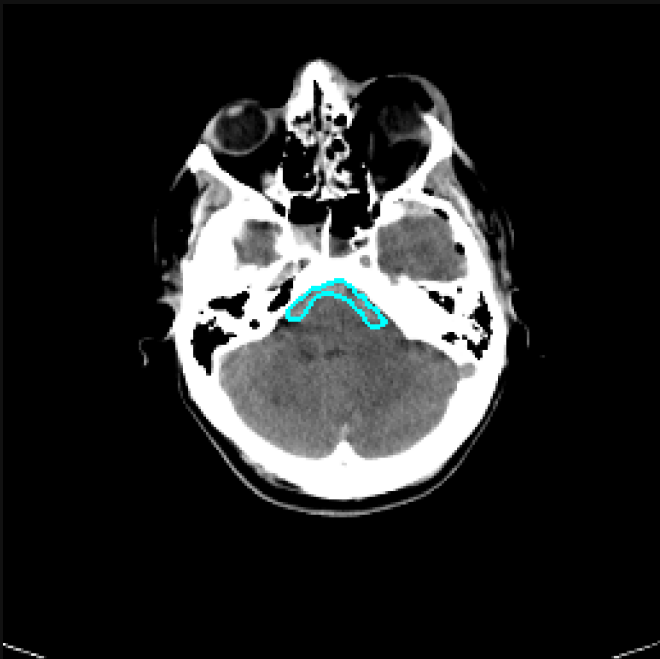

Axial (-3) Eval Composite

