Axial (+3) Image



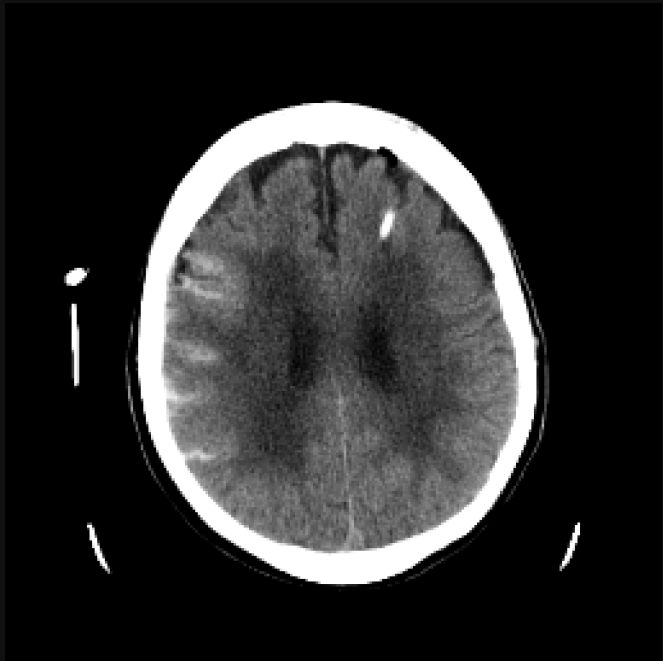

Axial (+3) Ground Truth



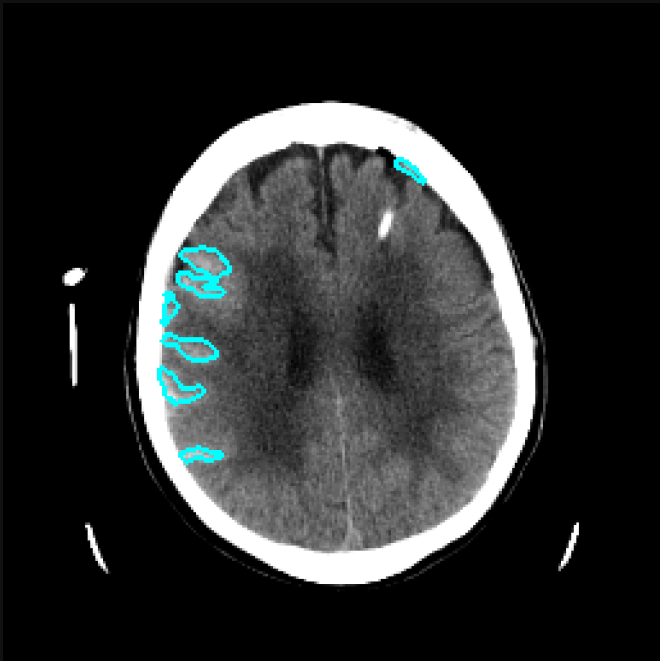

Axial (+3) Eval Composite



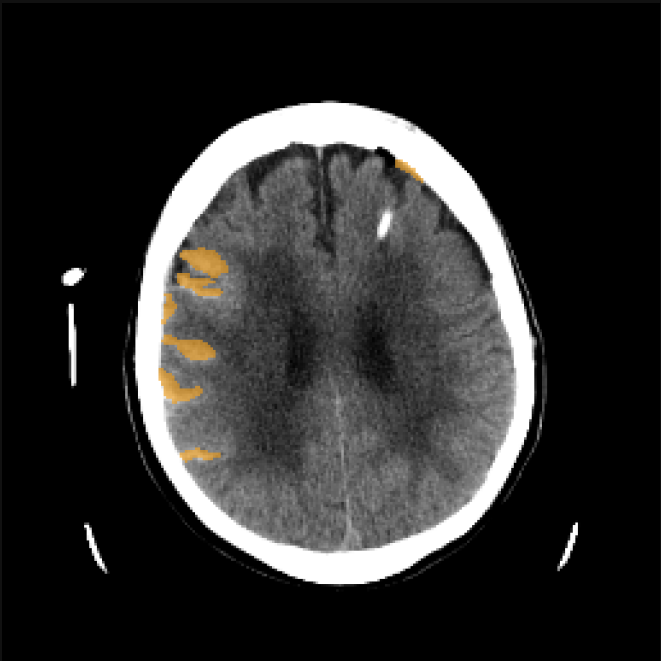

Patient: BHSD_0084
Dice: 0.1122 | IoU: 0.0595
Prec: 0.1841 | Rec: 0.0807 | Spec: 0.9990
TP:910 FP:4033 FN:10363 TN:4178998

GT Vol: 53.75 mL | Pred Vol: 23.57 mL
RVD: -56.2%
HD95: 86.89 mm | ASSD: 38.23 mm

Lesions GT/Pred: 28/10
Lesion Sens/Prec: 0.07/0.22

Optimal Thresh: 0.40 (Dice 0.1141)

Diagnosis:
Severe under-segmentation; missed significant hemorrhage volume.
Multi-focal case: missed 26 of 28 distinct hemorrhage foci entirely, despite decent pixel-level overlap on the detected ones. Boundary distance is large (HD95=86.9mm), indicating localized regions of substantial disagreement even where bulk overlap looks fine.

Legend:
True Positive
False Positive
False Negative
Ground Truth

Axial (Center) Image



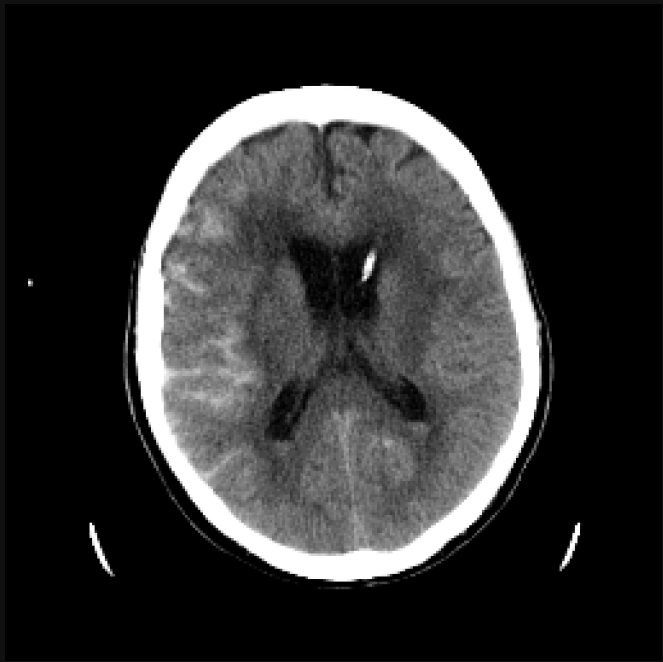

Axial (Center) Ground Truth



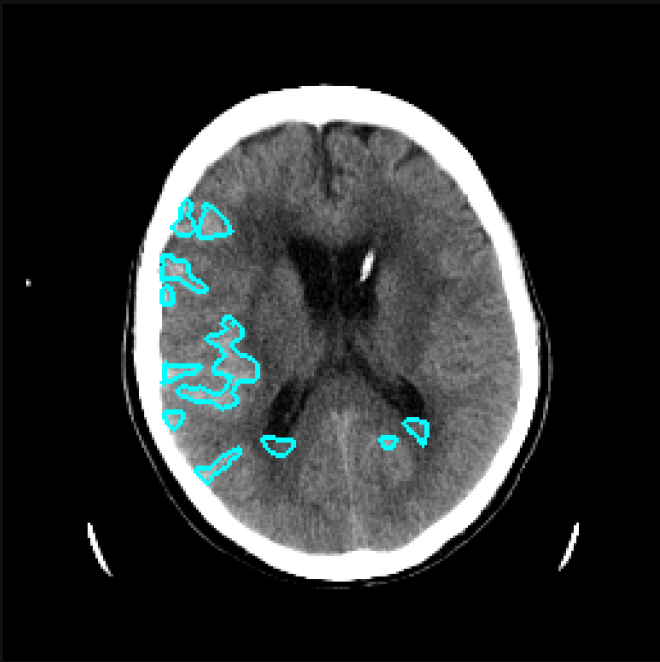

Axial (Center) Eval Composite



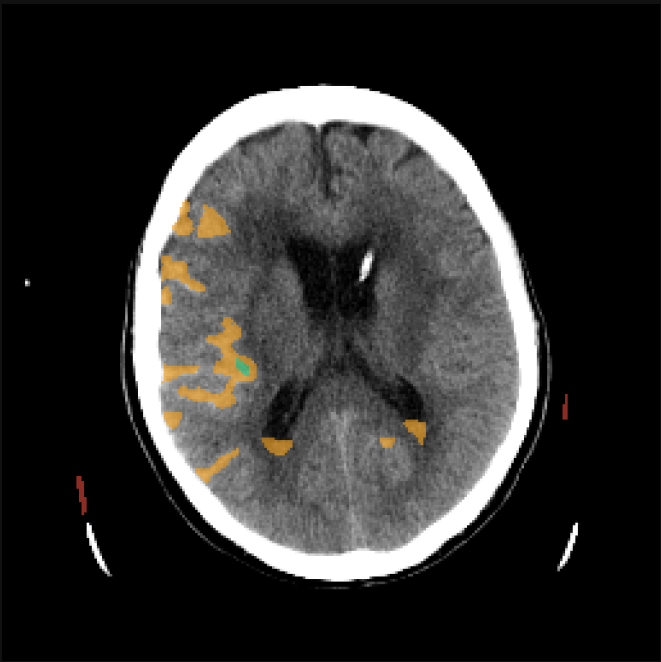

Axial (-3) Image



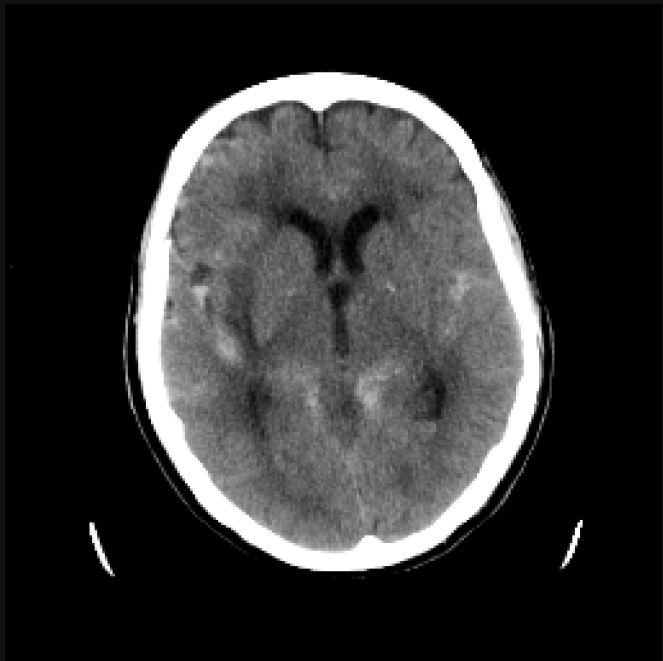

Axial (-3) Ground Truth



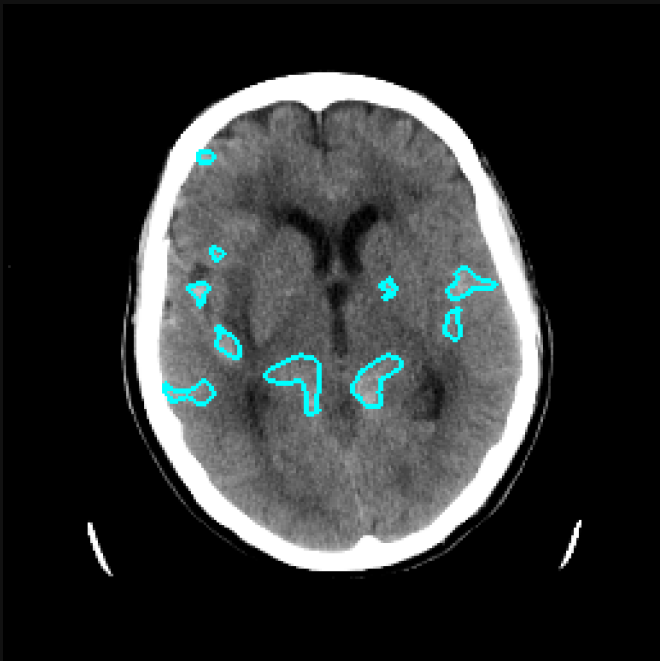

Axial (-3) Eval Composite

