Axial (+3) Image



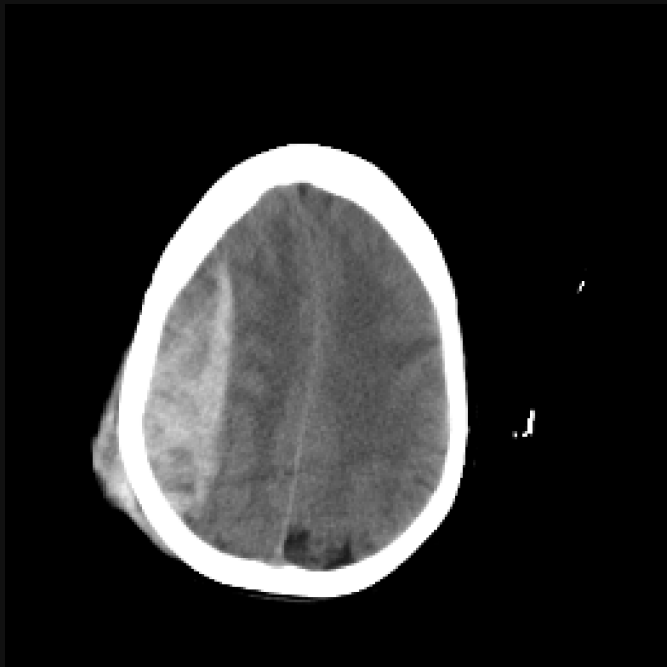

Axial (+3) Ground Truth



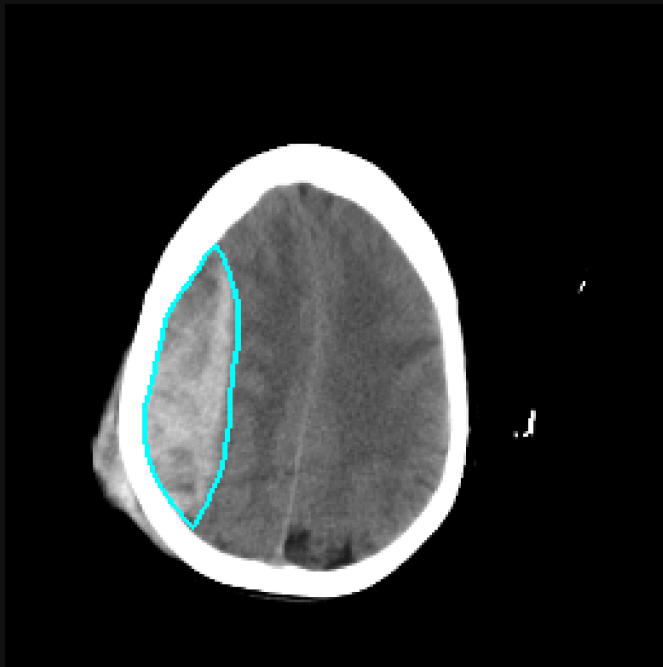

Axial (+3) Eval Composite



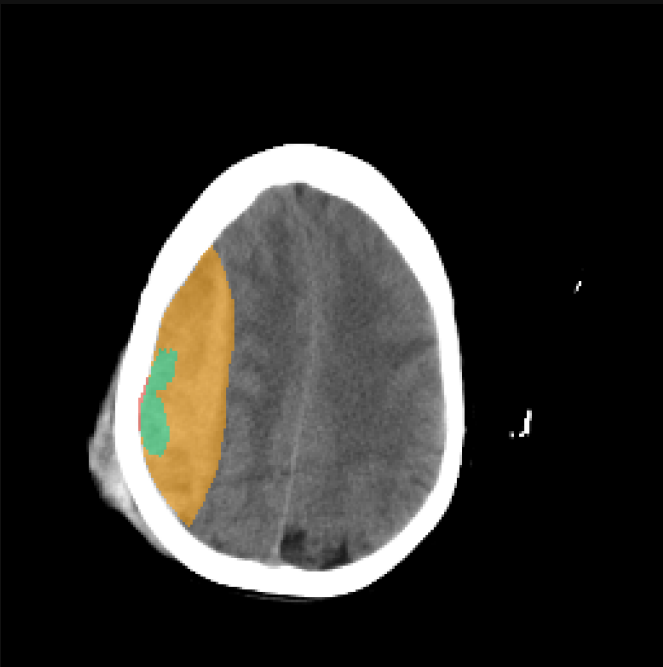

Patient: BHSD_0086
Dice: 0.4175 | IoU: 0.2638
Prec: 0.8912 | Rec: 0.2726 | Spec: 0.9998
TP:7825 FP:955 FN:20878 TN:4164646

GT Vol: 136.87 mL | Pred Vol: 41.87 mL
RVD: -69.4%
HD95: 33.62 mm | ASSD: 2.63 mm

Lesions GT/Pred: 1/1
Lesion Sens/Prec: 1.00/1.00

Optimal Thresh: 0.30 (Dice 0.4298)

Diagnosis:
Severe under-segmentation; missed significant hemorrhage volume.
Boundary distance is large (HD95=33.6mm), indicating localized regions of
substantial mis-segment even where bulk overlap looks fine.

True Positive
False Positive
False Negative
Ground Truth

Axial (Center) Image



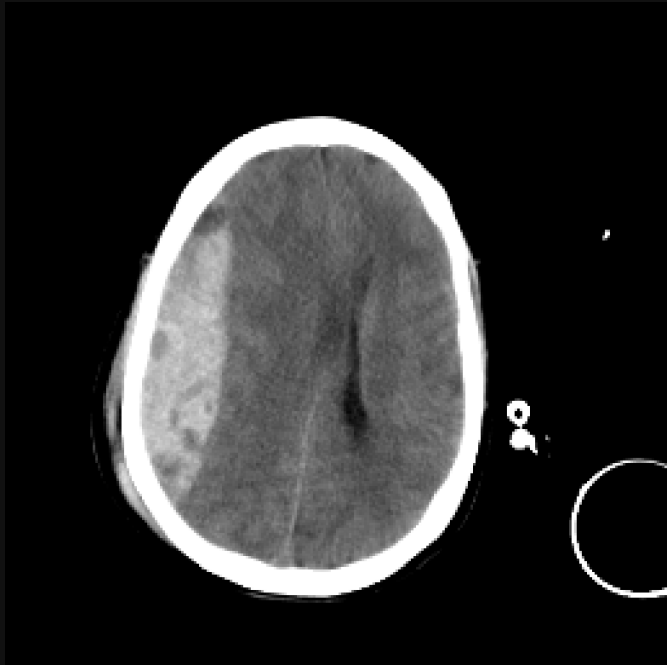

Axial (Center) Ground Truth



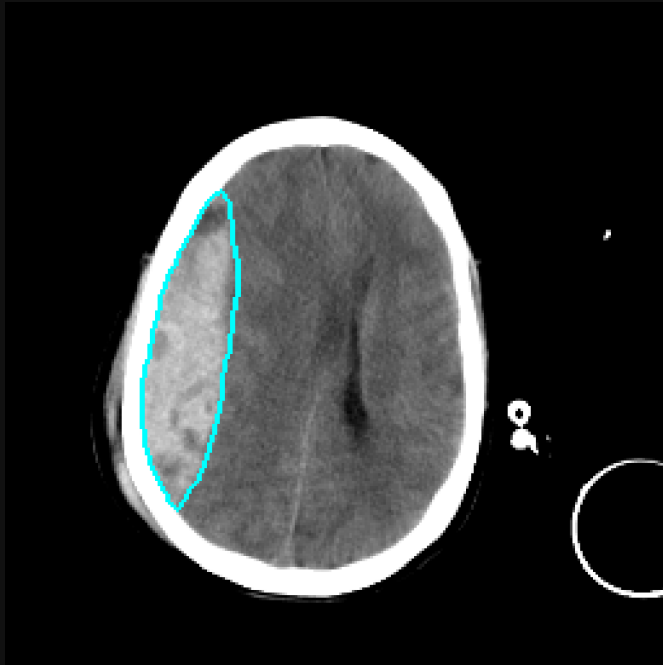

Axial (Center) Eval Composite



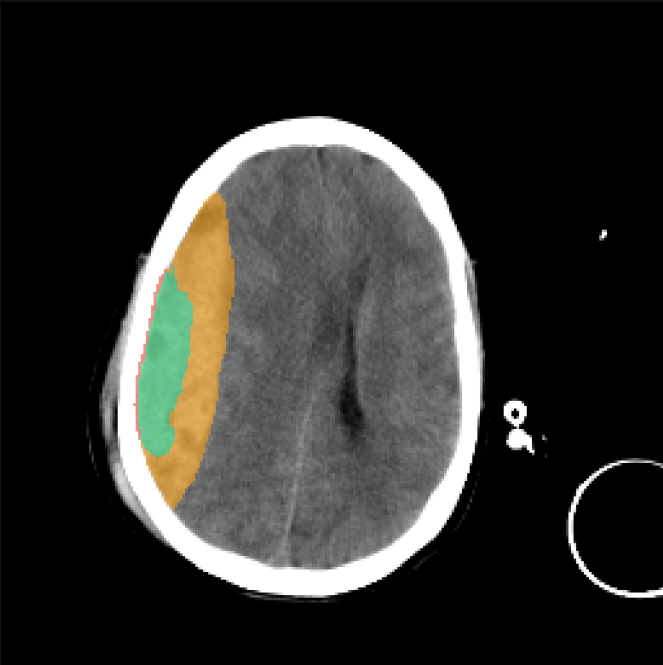

Axial (-3) Image



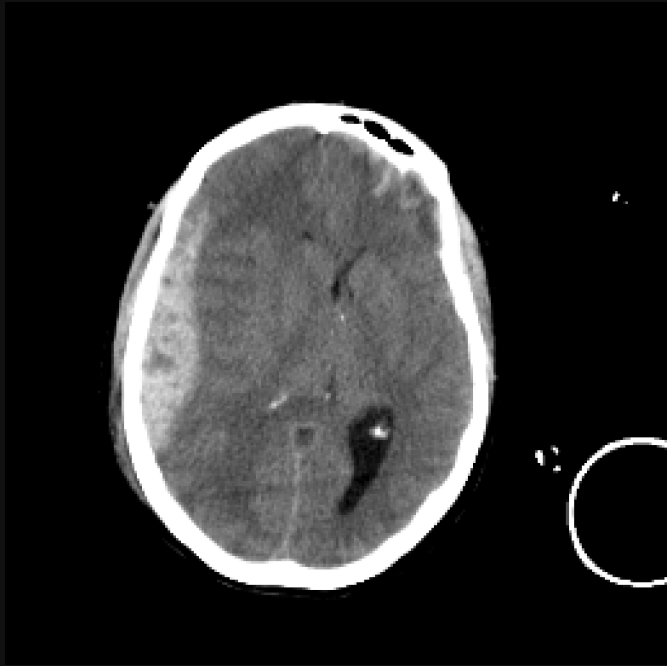

Axial (-3) Ground Truth



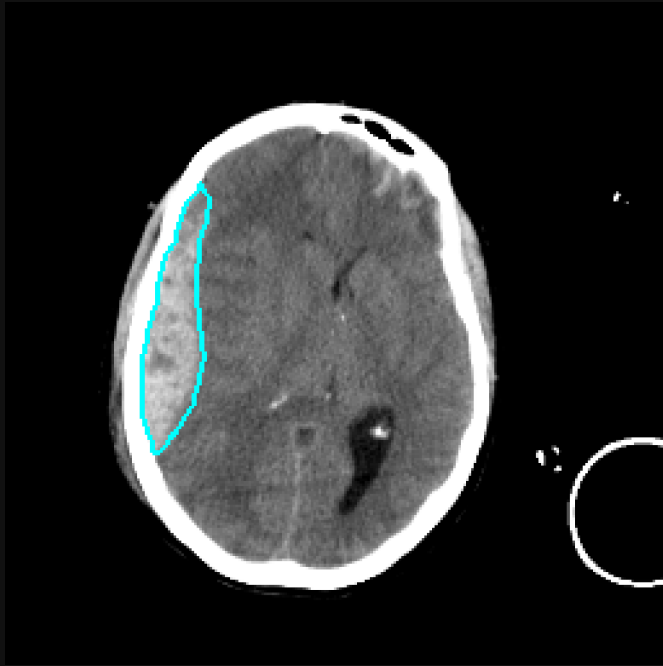

Axial (-3) Eval Composite

