Axial (+3) Image



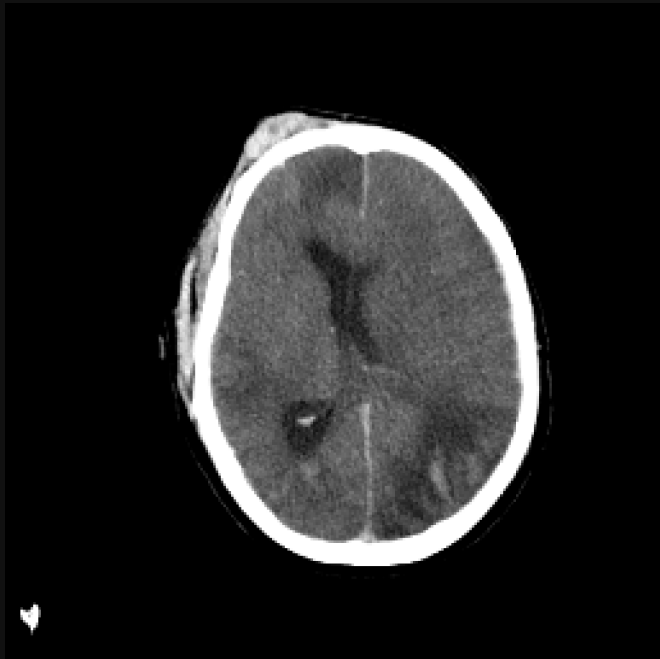

Axial (+3) Ground Truth



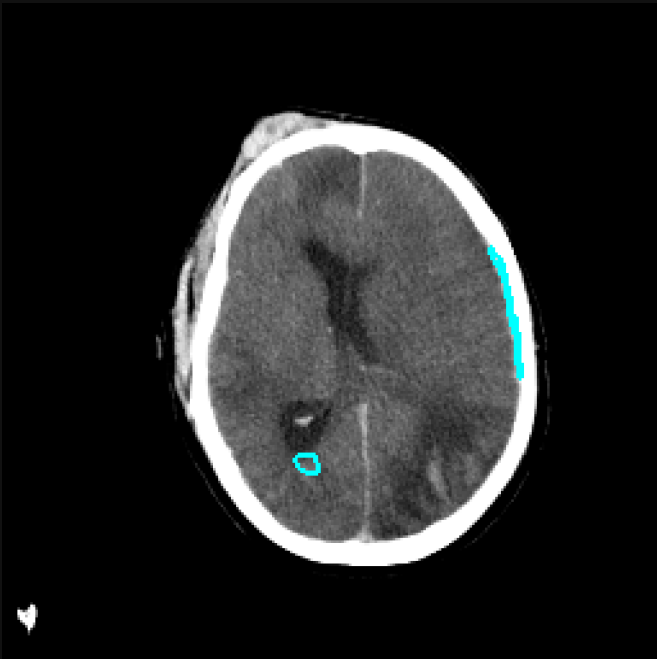

Axial (+3) Eval Composite



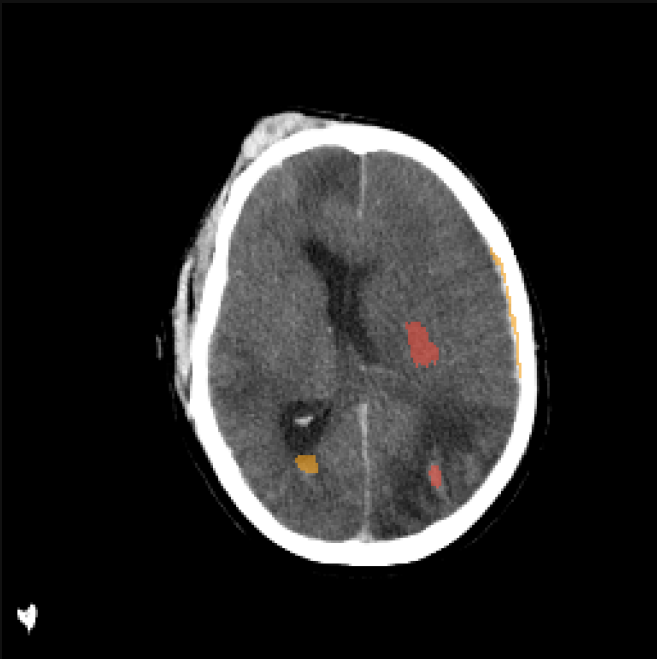

Patient: BHSD_0087
Dice: 0.0000 | IoU: 0.0000
Prec: 0.0000 | Rec: 0.0000 | Spec: 0.9990
TP:0 FP:4029 FN:2682 TN:4187593

GT Vol: 15.47 mL | Pred Vol: 23.25 mL
RVD: +50.2%
HD95: 68.29 mm | ASSD: 48.17 mm

Lesions GT/Pred: 10/8
Lesion Sens/Prec: 0.00/0.00

Optimal Thresh: 0.30 (Dice 0.0000)

Diagnosis:
Severe over-segmentation; spurious false-positive clusters present.
True Positive: Missed 10 of 10 distinct hemorrhage foci entirely, despite
False Positive: Notable overlap on the detected ones. Boundary distance is large
(HD95=68.3mm), indicating localized regions of substantial disagreement
False Negative: even where bulk overlap looks fine.
Ground Truth

Axial (Center) Image



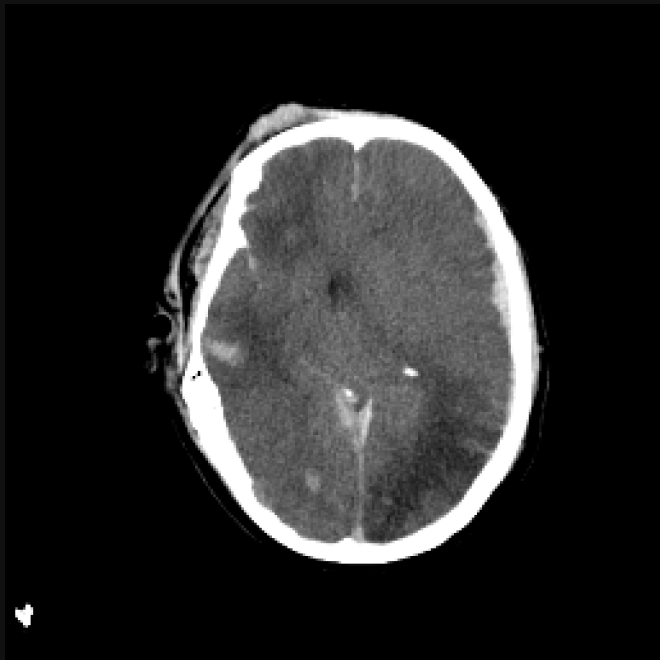

Axial (Center) Ground Truth



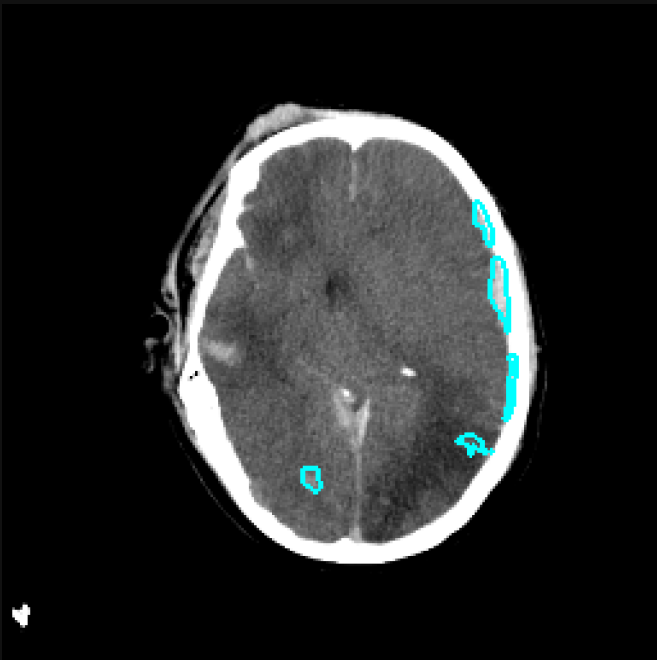

Axial (Center) Eval Composite



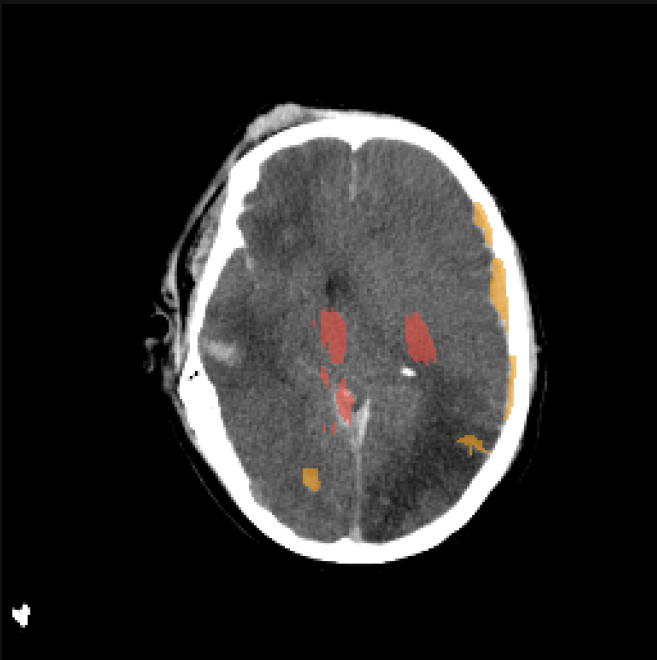

Axial (-3) Image



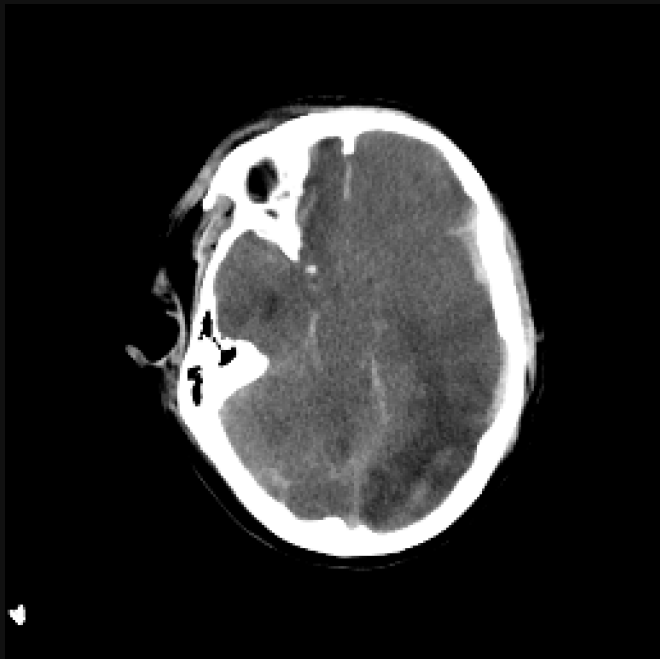

Axial (-3) Ground Truth



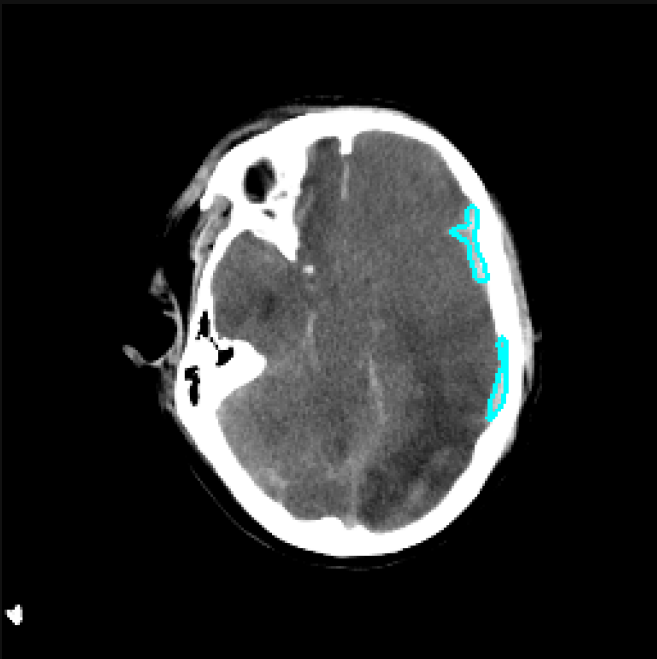

Axial (-3) Eval Composite

