Axial (+3) Image



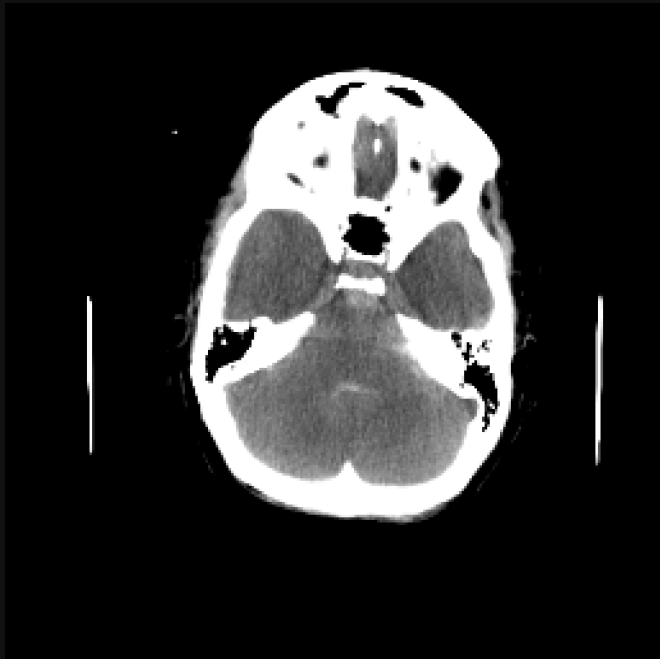

Axial (+3) Ground Truth



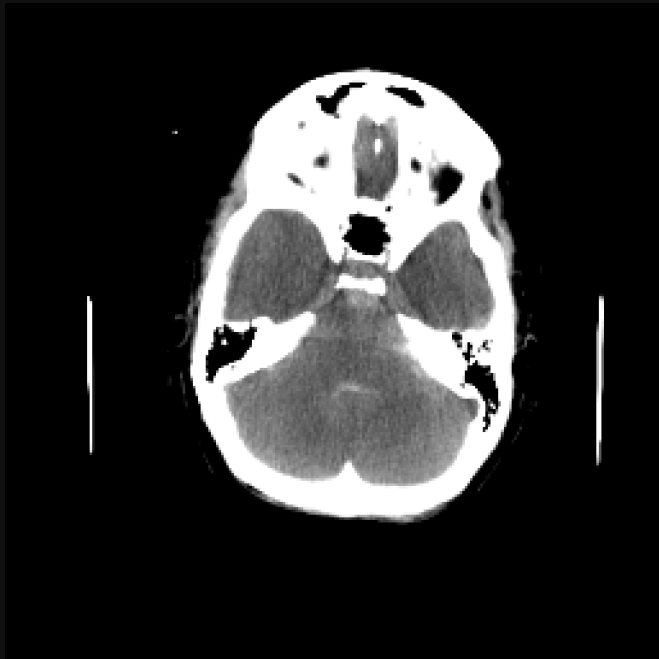

Axial (+3) Eval Composite



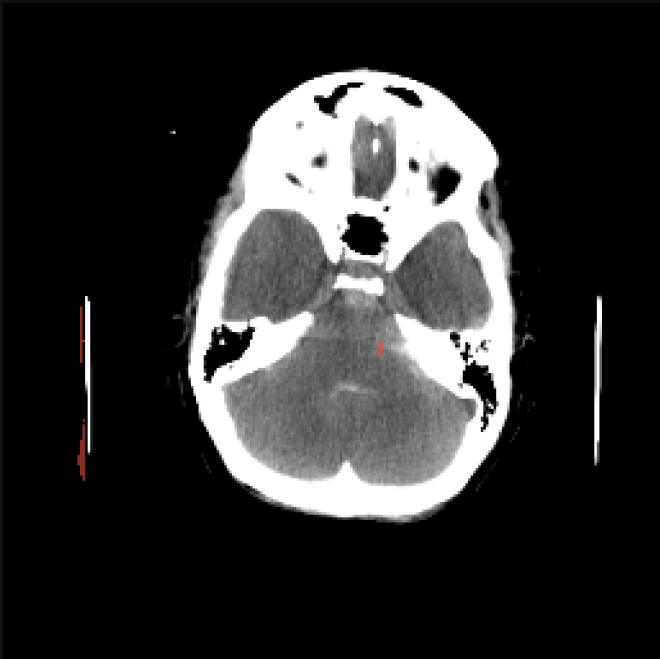

Patient: BHSD_0088
Dice: 0.2655 | IoU: 0.1531
Prec: 0.2002 | Rec: 0.3938 | Spec: 0.9990
TP:1040 FP:4154 FN:1601 TN:4187509

GT Vol: 12.59 mL | Pred Vol: 24.77 mL
RVD: +96.7%
HD95: 92.81 mm | ASSD: 64.27 mm

Lesions GT/Pred: 5/5
Lesion Sens/Prec: 0.20/0.20

Optimal Thresh: 0.70 (Dice 0.3044)

Diagnosis:
Severe over-segmentation; spurious false-positive clusters present.
True Positive
False Positive
False Negative
Ground Truth

Multi-focal case: missed 4 of 5 distinct hemorrhage foci entirely, despite decent pixel-level overlap on the detected ones. Boundary distance is large (HD95=92.8mm), indicating localized regions of substantial disagreement even where bulk overlap looks fine.

True Positive

False Positive

False Negative

Ground Truth

True Positive

False Positive

False Negative

Ground Truth

True Positive

False Positive

False Negative

Ground Truth

True Positive

False Positive

False Negative

Ground Truth

True Positive

False Positive

False Negative

Ground Truth

True Positive

False Positive

False Negative

Ground Truth

True Positive

False Positive

False Negative

Ground Truth

True Positive

False Positive

False Negative

Ground Truth

True Positive

False Positive

False Negative

Ground Truth

True Positive

False Positive

False Negative

Ground Truth

True Positive

False Positive

False Negative

Ground Truth

True Positive

False Positive

False Negative

Ground Truth

True Positive

False Positive

False Negative

Ground Truth

True Positive

False Positive

False Negative

Ground Truth

True Positive

False Positive

False Negative

Ground Truth

True Positive

False Positive

False Negative

Ground Truth

True Positive

False Positive

False Negative

Ground Truth

True Positive

False Positive

False Negative

Ground Truth

True Positive

False Positive

False Negative

Ground Truth

True Positive

False Positive

False Negative

Ground Truth

True Positive

False Positive

False Negative

Ground Truth

True Positive

False Positive

False Negative

Ground Truth

True Positive

False Positive

False Negative

Ground Truth

True Positive

False Positive

False Negative

Ground Truth

True Positive

False Positive

False Negative

Ground Truth

True Positive

False Positive

False Negative

Ground Truth

True Positive

False Positive

False Negative

Ground Truth

True Positive

False Positive

False Negative

Ground Truth

True Positive

False Positive

False Negative

Ground Truth

True Positive

False Positive

False Negative

Ground Truth

True Positive

False Positive

False Negative

Ground Truth

True Positive

False Positive

False Negative

Ground Truth

True Positive

False Positive

False Negative

Ground Truth

True Positive

False Positive

False Negative

Ground Truth

True Positive

False Positive

False Negative

Ground Truth

True Positive

False Positive

False Negative

Ground Truth

True Positive

False Positive

False Negative

Ground Truth

True Positive

False Positive

False Negative

Ground Truth

True Positive

False Positive

False Negative

Ground Truth

True Positive

False Positive

False Negative

Ground Truth

True Positive

False Positive

False Negative

Ground Truth

True Positive

False Positive

False Negative

Ground Truth

True Positive

False Positive

False Negative

Ground Truth

True Positive

False Positive

False Negative

Ground Truth

True Positive

False Positive

False Negative

Ground Truth

True Positive

False Positive

False Negative

Ground Truth

True Positive

False Positive

False Negative

Ground Truth

True Positive

False Positive

False Negative

Ground Truth

True Positive

False Positive

False Negative

Ground Truth

True Positive

False Positive

False Negative

Ground Truth

True Positive

False Positive

False Negative

Ground Truth

True Positive

False Positive

False Negative

Ground Truth

True Positive

False Positive

False Negative

Ground Truth

True Positive

False Positive

False Negative

Ground Truth

True Positive

False Positive

False Negative

Ground Truth

True Positive

False Positive

False Negative

Ground Truth

True Positive

False Positive

False Negative

Ground Truth

True Positive

False Positive

False Negative

Ground Truth

True Positive

False Positive

False Negative

Ground Truth

True Positive

False Positive

False Negative

Ground Truth

True Positive

False Positive

False Negative

Ground Truth

True Positive

False Positive

False Negative

Ground Truth

True Positive

False Positive

False Negative

Ground Truth

True Positive

False Positive

False Negative

Ground Truth

True Positive

False Positive

False Negative

Ground Truth

True Positive

False Positive

False Negative

Ground Truth

True Positive

False Positive

False Negative

Ground Truth

True Positive

False Positive

False Negative

Ground Truth

True Positive

False Positive

False Negative

Ground Truth

True Positive

False Positive

False Negative

Ground Truth

True Positive

False Positive

False Negative

Ground Truth

True Positive

False Positive

False Negative

Ground Truth

True Positive

False Positive

False Negative

Ground Truth

True Positive

False Positive

False Negative

Ground Truth

True Positive

False Positive

False Negative

Ground Truth

True Positive

False Positive

False Negative

Ground Truth

True Positive

False Positive

False Negative

Ground Truth

True Positive

False Positive

False Negative

Ground Truth

True Positive

False Positive

False Negative

Ground Truth

True Positive

False Positive

False Negative

Ground Truth

True Positive

False Positive

False Negative