Axial (+3) Image



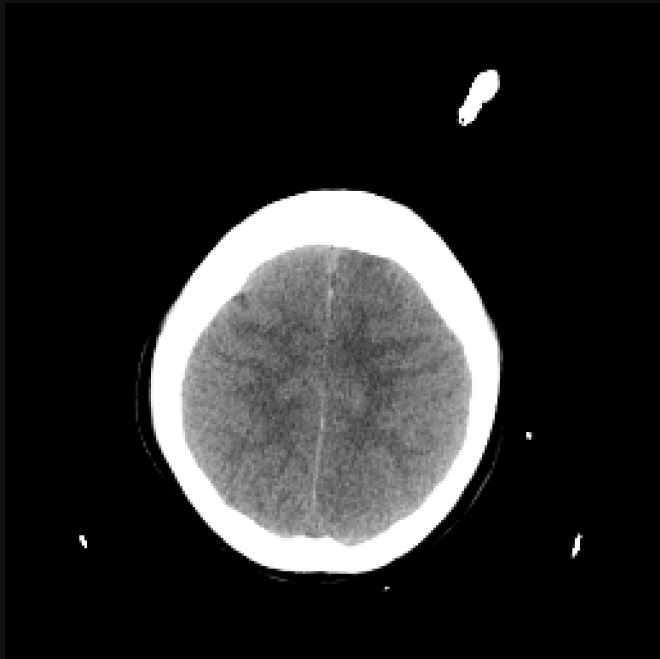

Axial (+3) Ground Truth



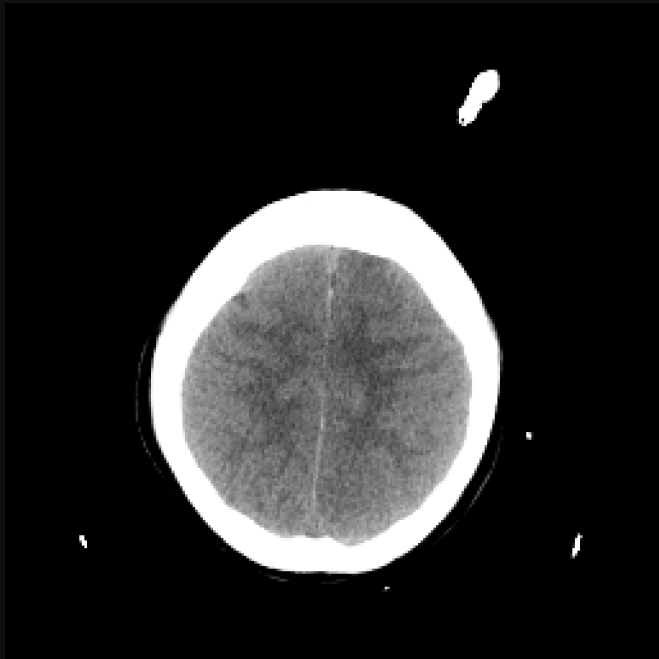

Axial (+3) Eval Composite



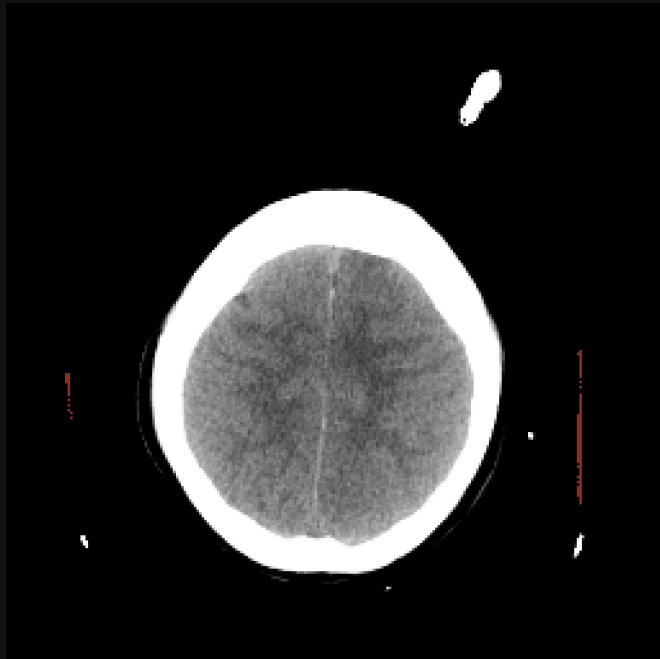

Patient: BHSD_0089
Dice: 0.0000 | IoU: 0.0000
Prec: 0.0000 | Rec: 0.0000 | Spec: 0.9995
TP:0 FP:2205 FN:935 TN:4191164

GT Vol: 4.46 mL | Pred Vol: 10.51 mL
RVD: +135.8%
HD95: 124.37 mm | ASSD: 78.25 mm

Lesions GT/Pred: 3/5
Lesion Sens/Prec: 0.00/0.00

Optimal Thresh: 0.30 (Dice 0.0000)

Diagnosis:
Severe over-segmentation; spurious false-positive clusters present.
Multi-focal case: Missed 3 of 3 distinct hemorrhage foci entirely, despite
contiguous false-positive overlap on the detected ones. Boundary distance is
large (HD95 = 124.4mm), indicating localized regions of substantial
disagreement even where bulk overlap looks fine.
Ground Truth

Axial (Center) Image



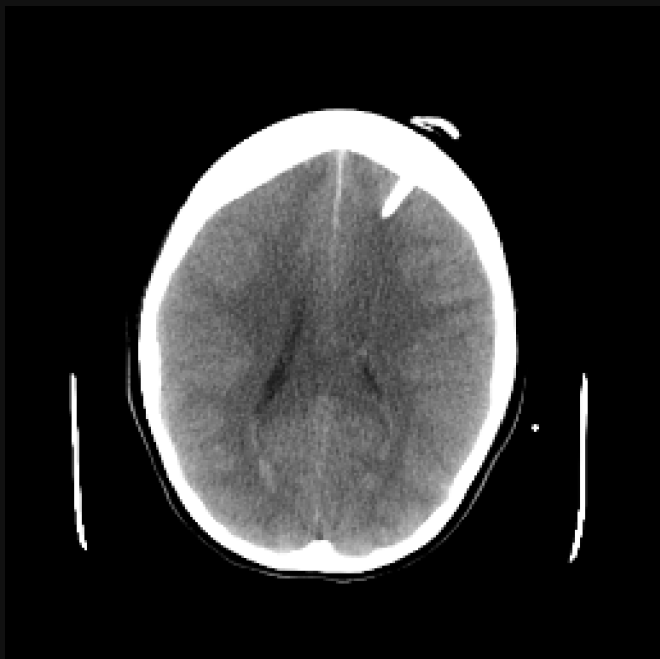

Axial (Center) Ground Truth



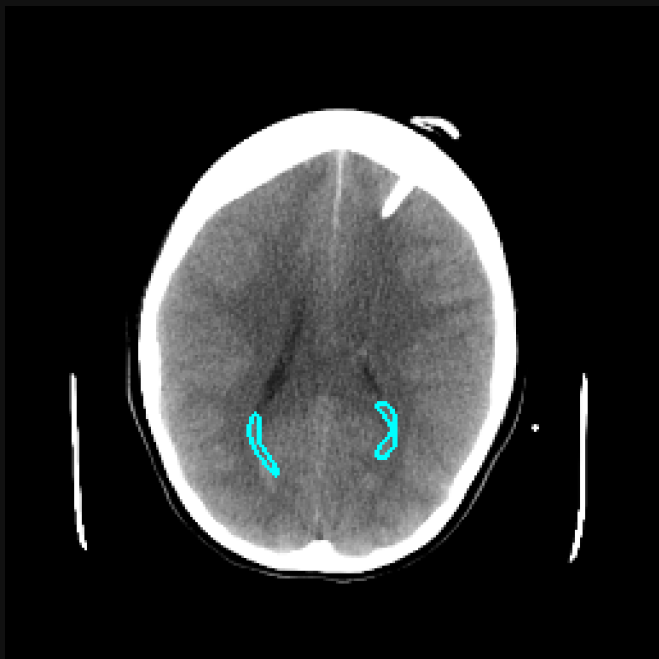

Axial (Center) Eval Composite



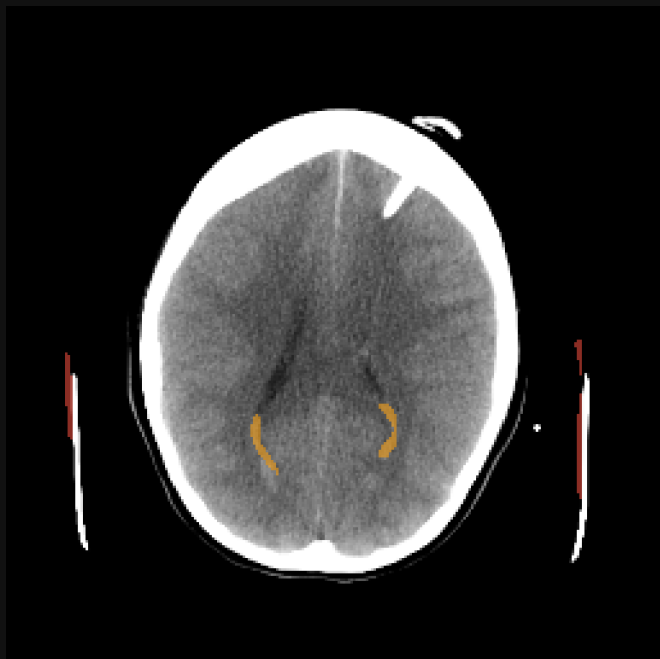

Axial (-3) Image



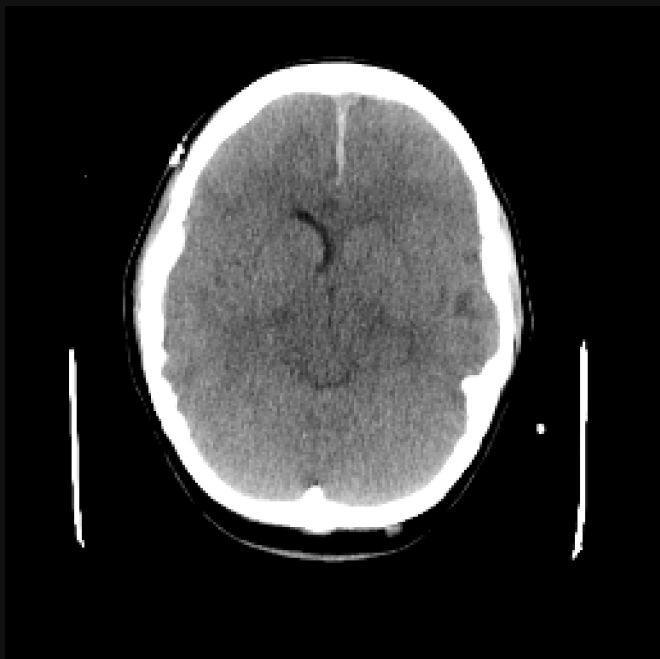

Axial (-3) Ground Truth



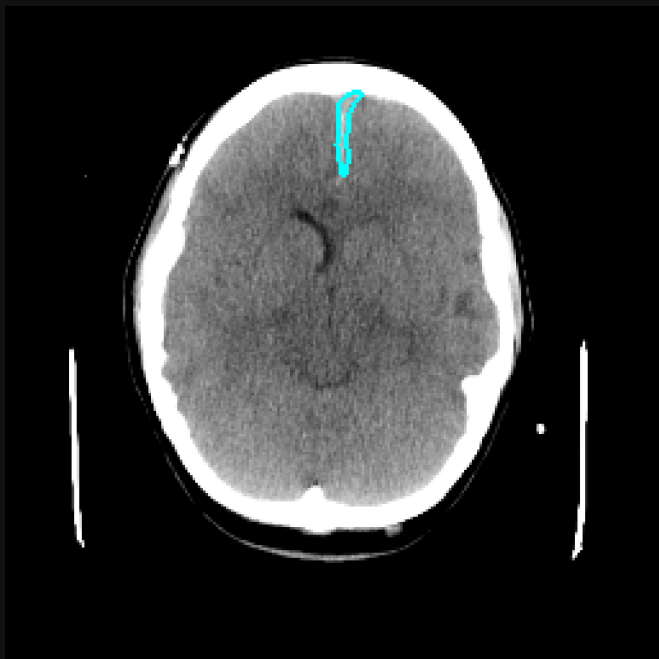

Axial (-3) Eval Composite

