Axial (+3) Image



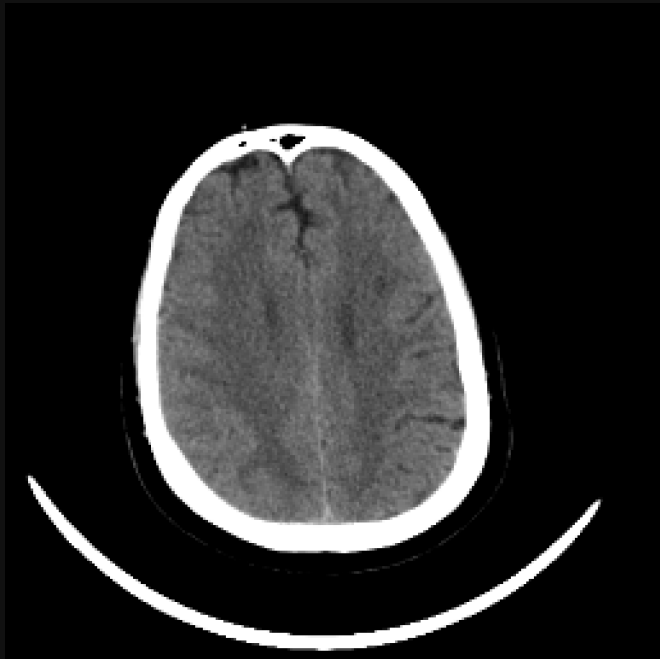

Axial (+3) Ground Truth



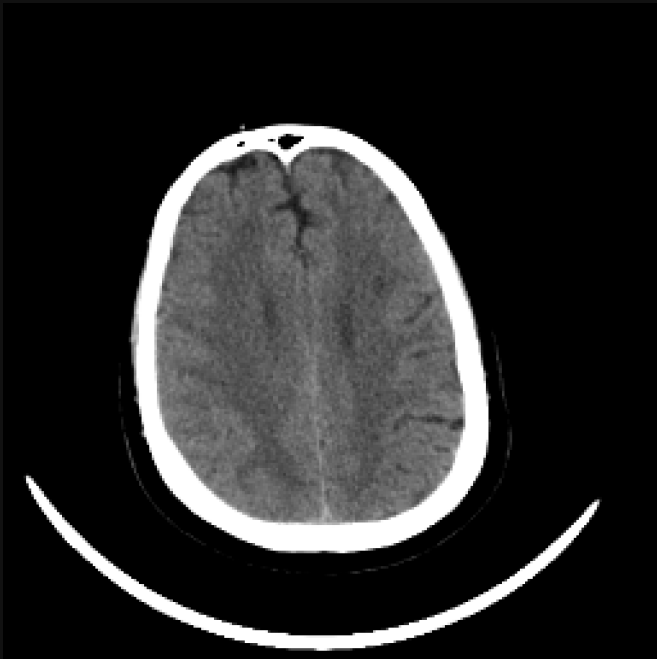

Axial (+3) Eval Composite



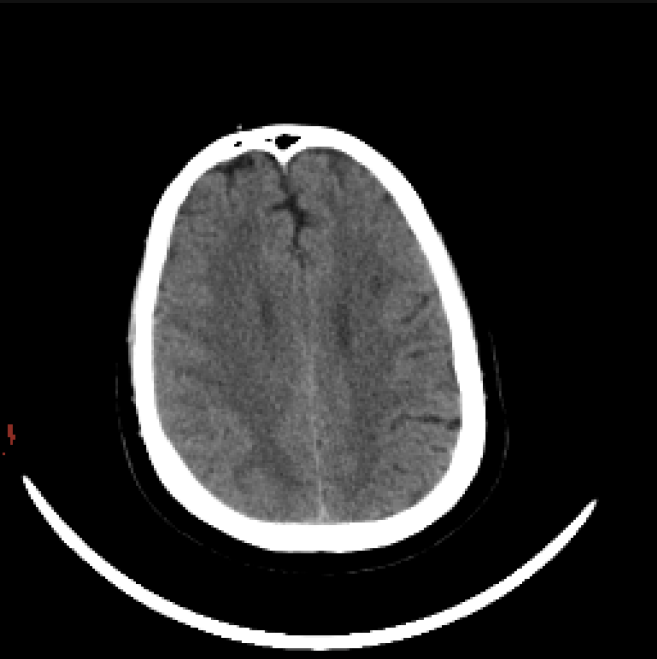

Patient: BHSD\_0093  
Dice: 0.0446 | IoU: 0.0228  
Prec: 0.0255 | Rec: 0.1777 | Spec: 0.9972  
TP:304 FP:11607 FN:1407 TN:4180986

GT Vol: 8.16 mL | Pred Vol: 56.80 mL  
RVD: +596.1%  
HD95: 89.21 mm | ASSD: 25.42 mm

Lesions GT/Pred: 6/3  
Lesion Sens/Prec: 0.17/0.25

Optimal Thresh: 0.50 (Dice 0.0446)

Diagnosis:  
Severe over-segmentation; spurious false-positive clusters present.  
True Positive  
False Positive  
False Negative  
Ground Truth

Multi-focal case: missed 5 of 6 distinct hemorrhage foci entirely, despite decent pixel-level overlap on the detected ones. Boundary distance is large (HD95=89.2mm), indicating localized regions of substantial disagreement even where bulk overlap looks fine.

Ground Truth

Axial (Center) Image



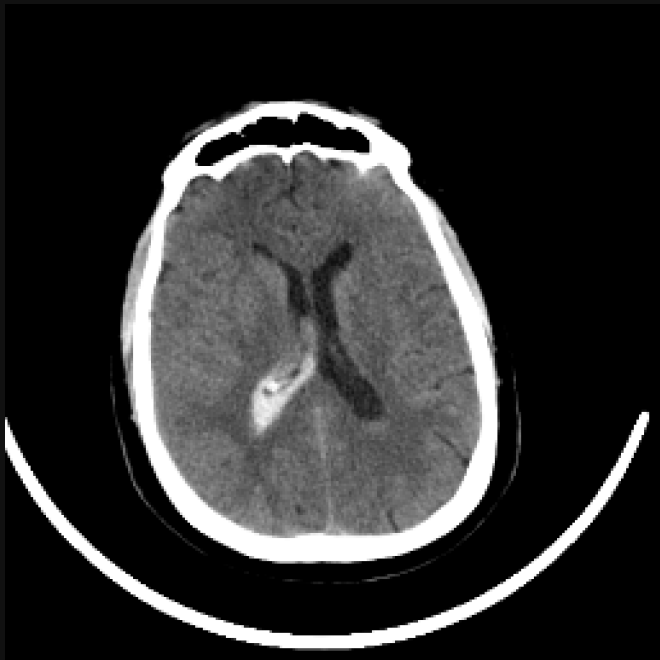

Axial (Center) Ground Truth



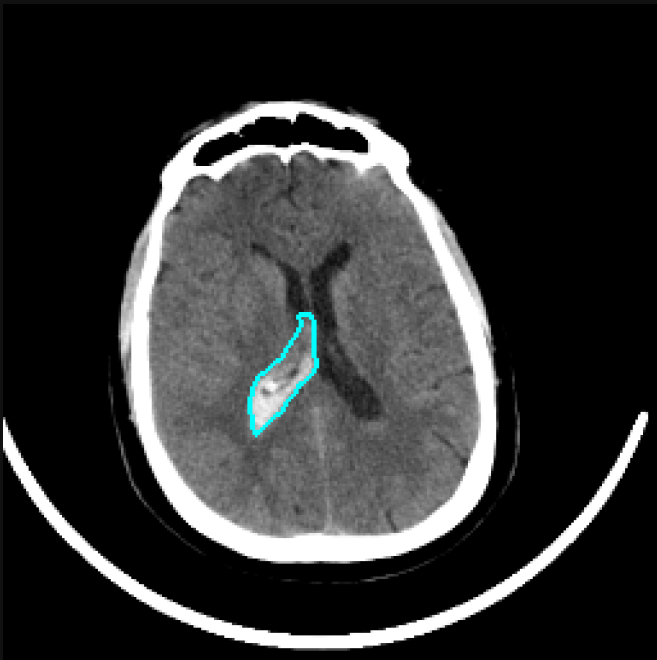

Axial (Center) Eval Composite



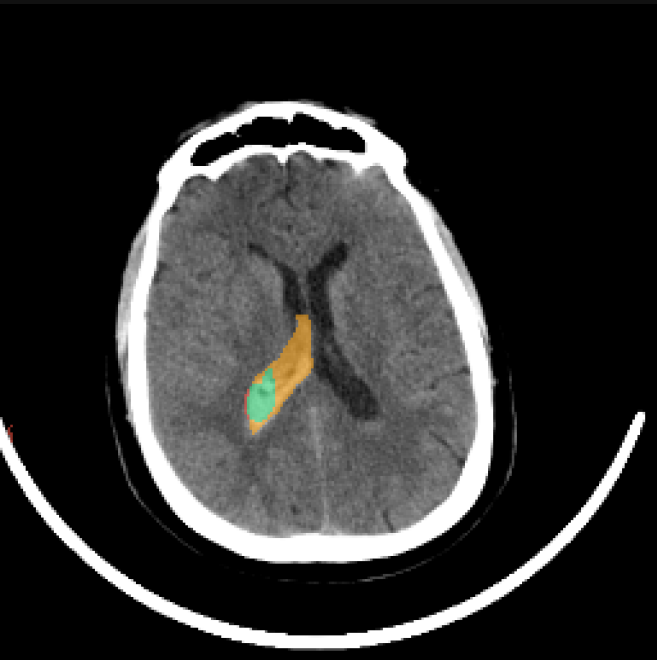

Axial (-3) Image



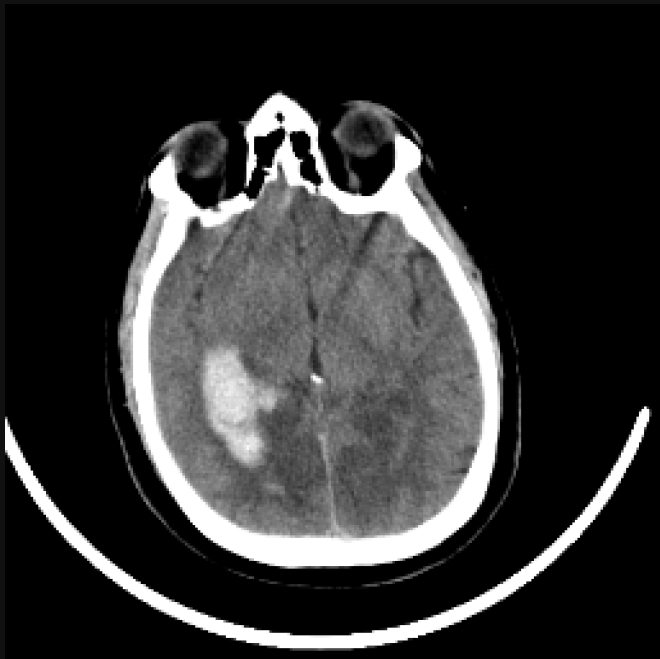

Axial (-3) Ground Truth



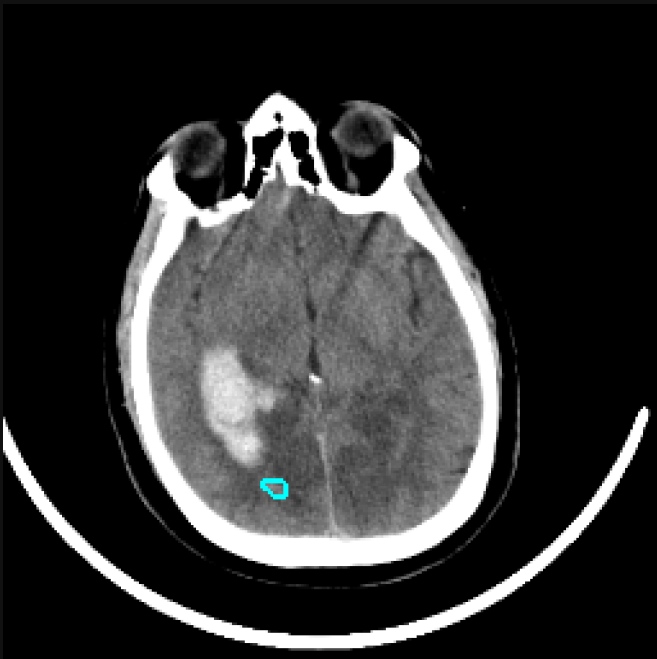

Axial (-3) Eval Composite

