

Axial (+3) Image

Axial (+3) Ground Truth

Axial (+3) Eval Composite

Patient: BHSD_0094
Dice: 0.0000 | IoU: 0.0000
Prec: 0.0000 | Rec: 0.0000 | Spec: 0.9997
TP:0 FP:1132 FN:974 TN:4192198

GT Vol: 4.64 mL | Pred Vol: 5.40 mL
RVD: +16.2%
HD95: 111.34 mm | ASSD: 87.04 mm

Lesions GT/Pred: 2/7
Lesion Sens/Prec: 0.00/0.00

Optimal Thresh: 0.30 (Dice 0.0000)

Diagnosis:
Severe over-segmentation; spurious false-positive clusters present.
True Positive: Missed 2 of 2 distinct hemorrhage foci entirely, despite
False Positive: Large overlap on the detected ones. Boundary distance is
large (HD95 = 111.3mm), indicating localized regions of substantial
disagreement even where bulk overlap looks fine.
False Negative
Ground Truth

Axial (Center) Image



Axial (Center) Ground Truth



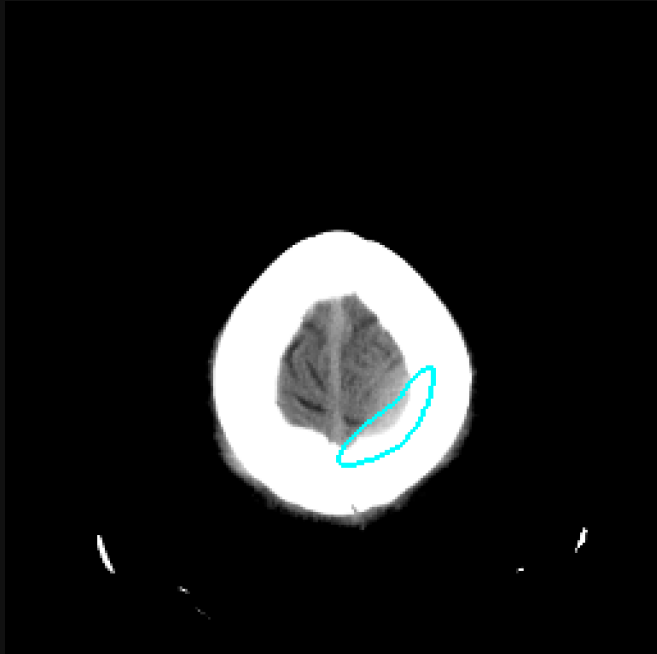

Axial (Center) Eval Composite



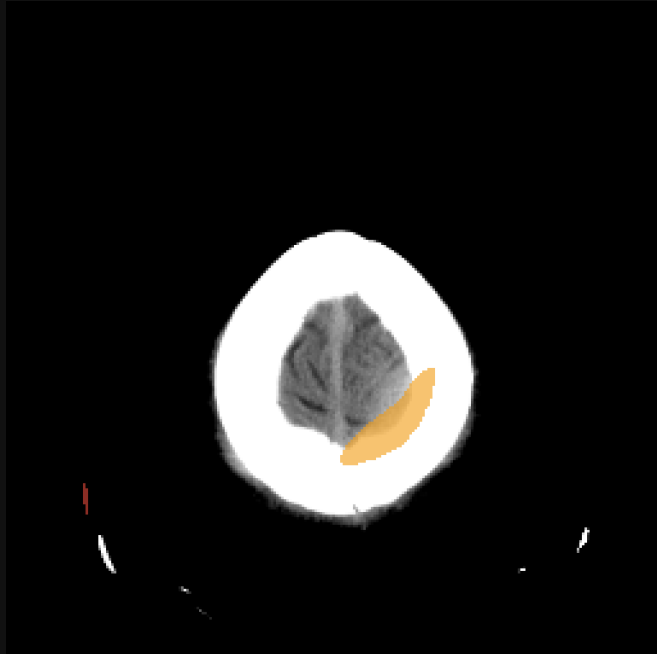

Axial (-3) Image



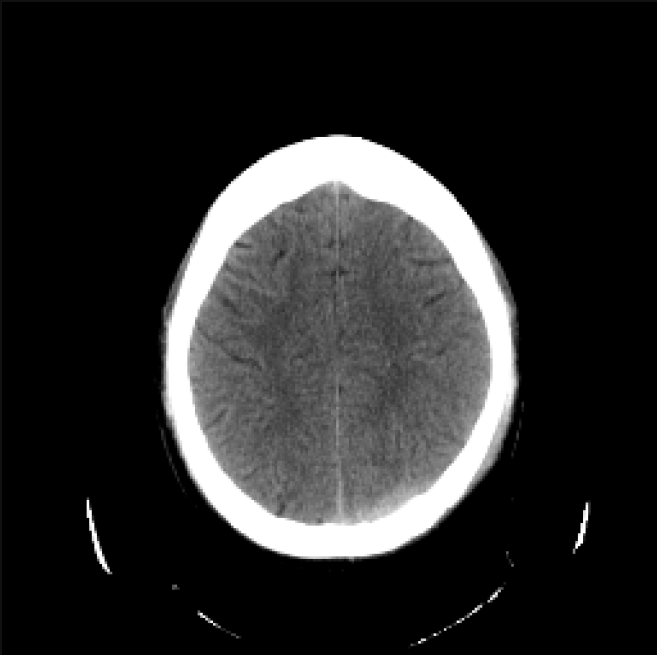

Axial (-3) Ground Truth



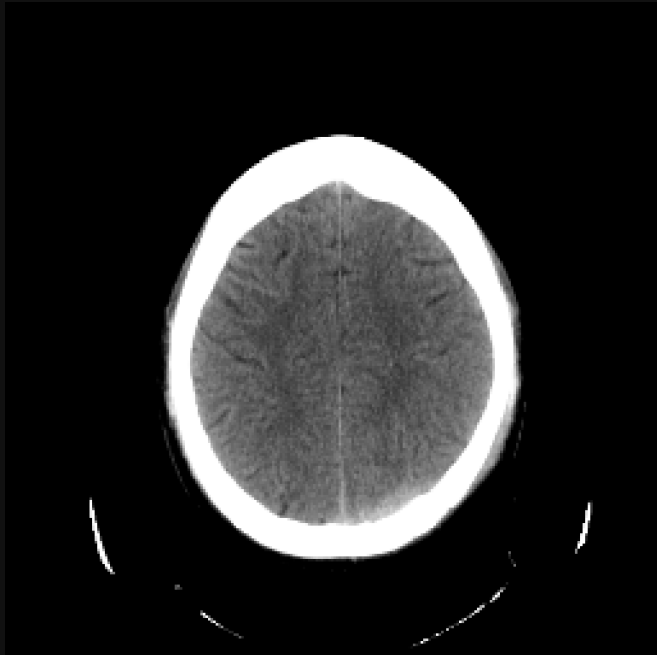

Axial (-3) Eval Composite

