Axial (+3) Image



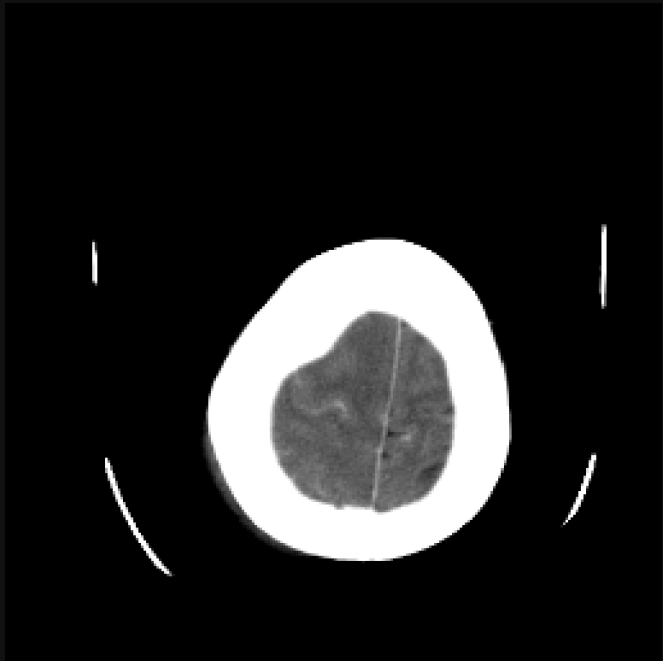

Axial (+3) Ground Truth



Axial (+3) Eval Composite



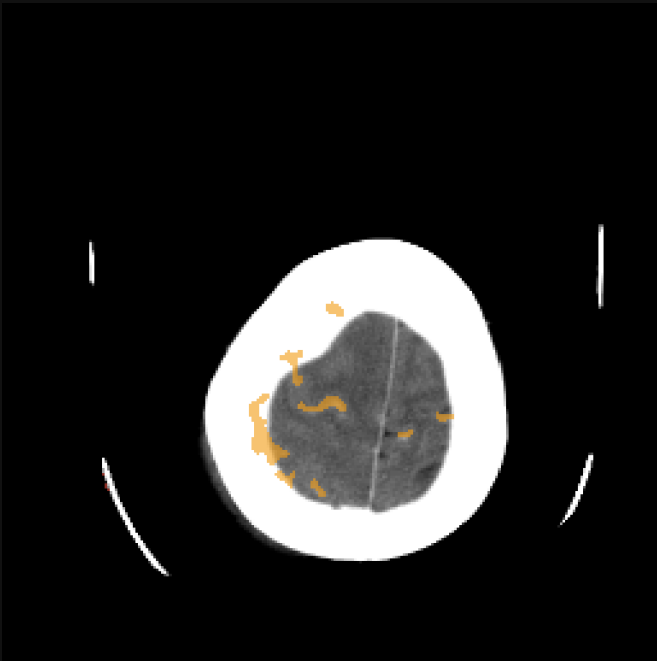

Patient: BHSD_0095
Dice: 0.0075 | IoU: 0.0038
Prec: 0.0055 | Rec: 0.0115 | Spec: 0.9973
TP:64 FP:11481 FN:5519 TN:4177240

GT Vol: 26.62 mL | Pred Vol: 55.05 mL
RVD: +106.8%
HD95: 79.44 mm | ASSD: 43.86 mm

Lesions GT/Pred: 27/4
Lesion Sens/Prec: 0.04/0.20

Optimal Thresh: 0.30 (Dice 0.0089)

Diagnosis:
Severe over-segmentation; spurious false-positive clusters present.
True Positive: 64
False Positive: 11481
False Negative: 5519
Ground Truth: 26.62 mL
Prediction: 55.05 mL
Boundary distance is large (HD95=79.44mm), indicating localized regions of substantial disagreement even where bulk overlap looks fine.

Axial (Center) Image



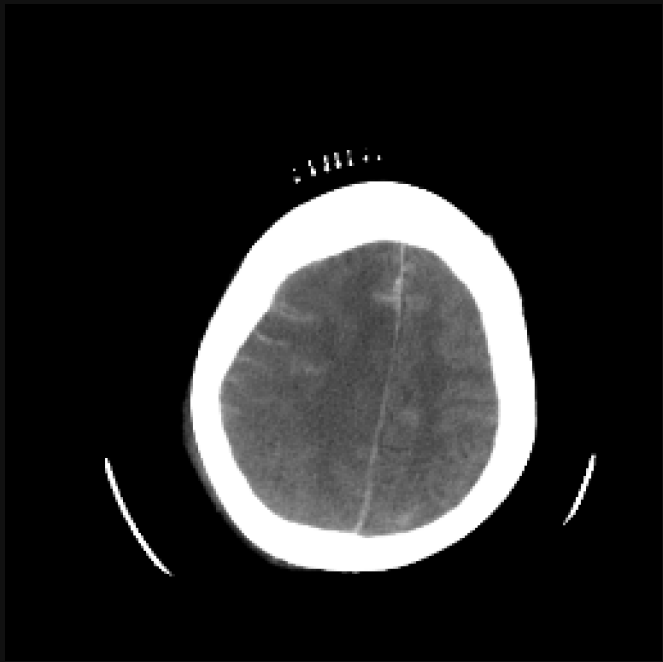

Axial (Center) Ground Truth



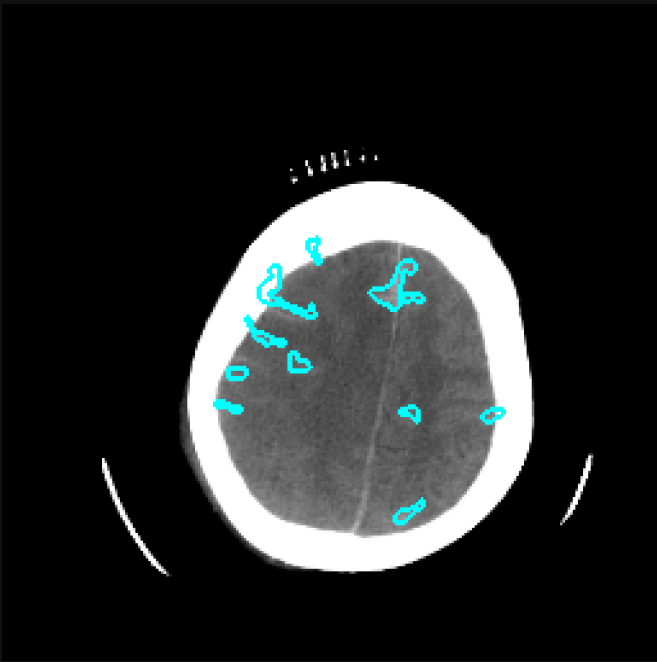

Axial (Center) Eval Composite



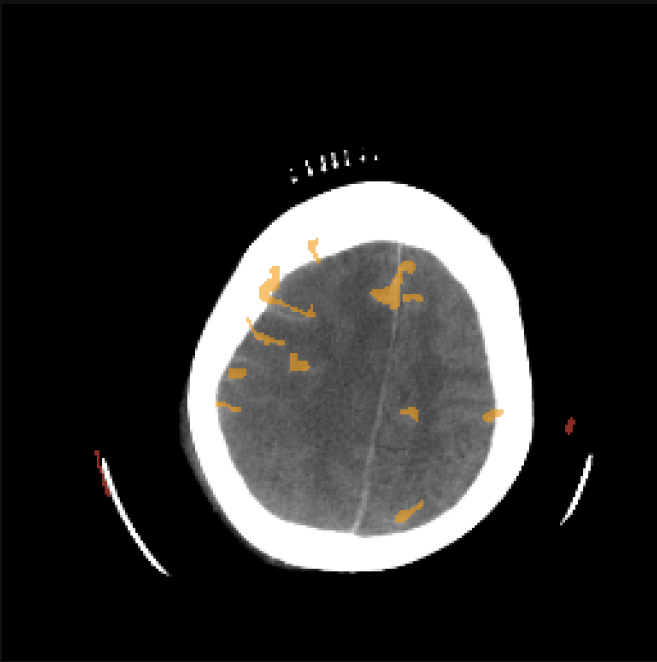

Axial (-3) Image



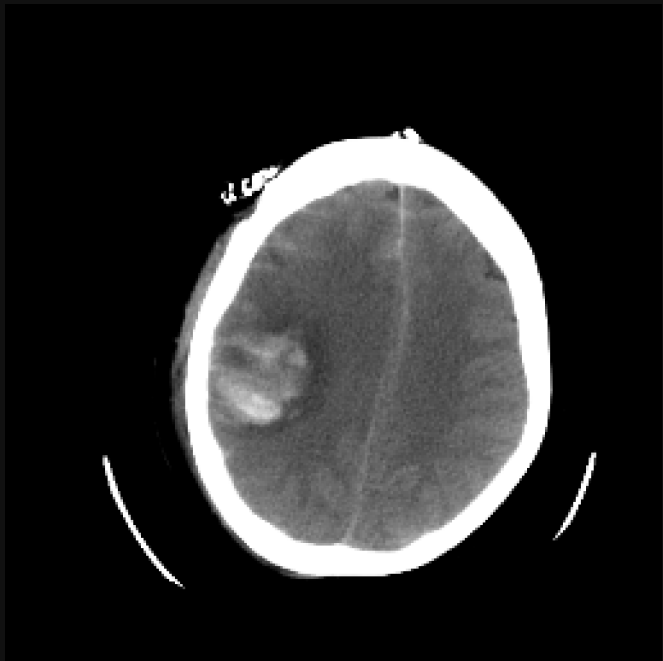

Axial (-3) Ground Truth



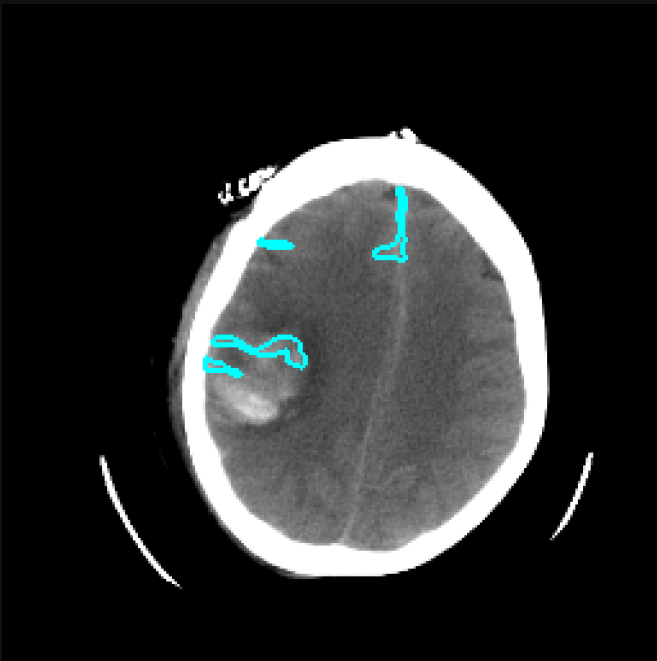

Axial (-3) Eval Composite

