Axial (+3) Image



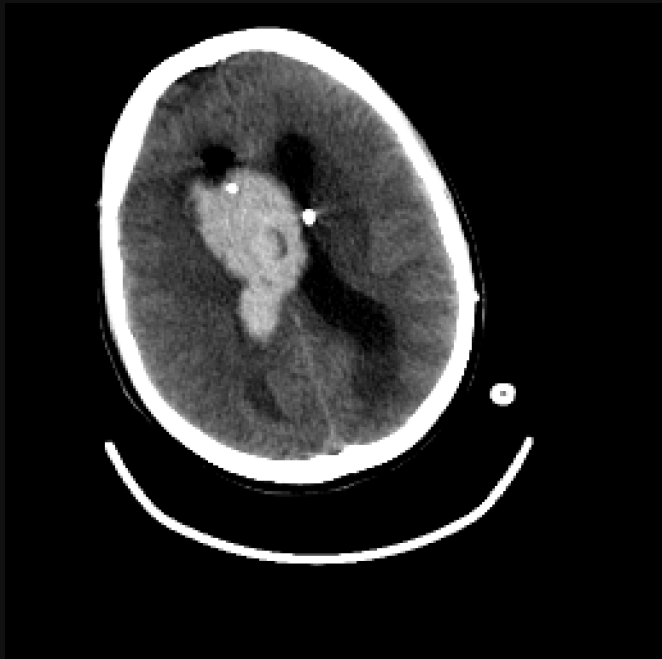

Axial (+3) Ground Truth



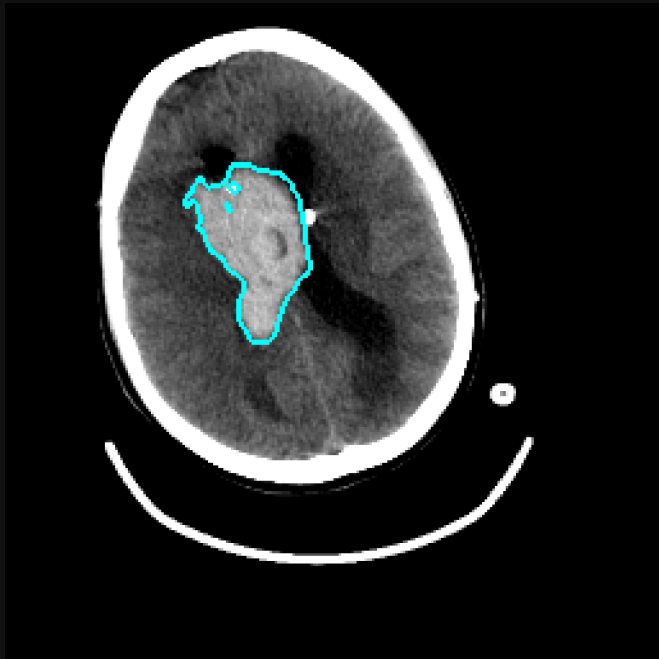

Axial (+3) Eval Composite



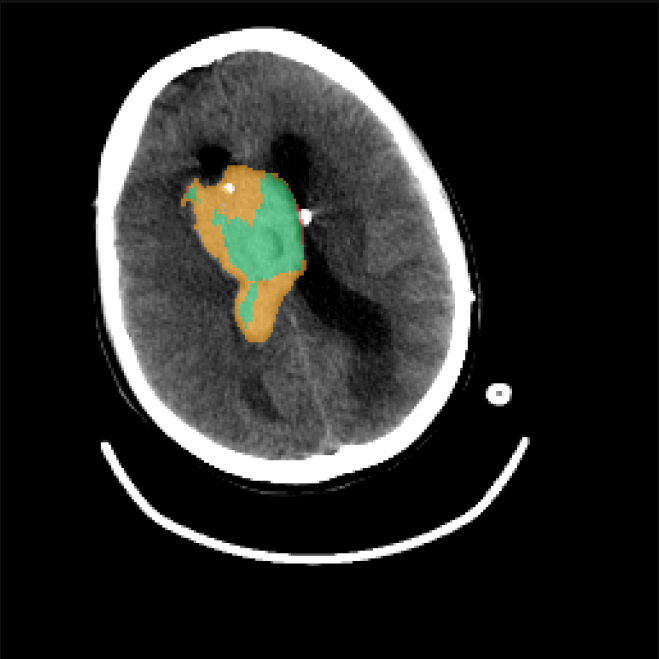

Patient: BHSD_0097
Dice: 0.7322 | IoU: 0.5775
Prec: 0.8612 | Rec: 0.6368 | Spec: 0.9995
TP:12591 FP:2030 FN:7180 TN:4172503

GT Vol: 96.93 mL | Pred Vol: 71.68 mL
RVD: -26.0%
HD95: 31.92 mm | ASSD: 4.91 mm

Lesions GT/Pred: 2/4
Lesion Sens/Prec: 0.50/0.25

Optimal Thresh: 0.30 (Dice 0.7457)

Diagnosis:
Tendency toward under-segmentation; missing lesion boundaries.
Multi-focal case: missed 1 of 2 distinct hemorrhage foci entirely, despite decent false positive overlap on the detected ones. Boundary distance is large (HD95=31.9mm), indicating localized regions of substantial disagreement even where bulk overlap looks fine.

Legend:
Green: True Positive
Red: False Positive
Blue: False Negative
Red: Ground Truth

Axial (Center) Image



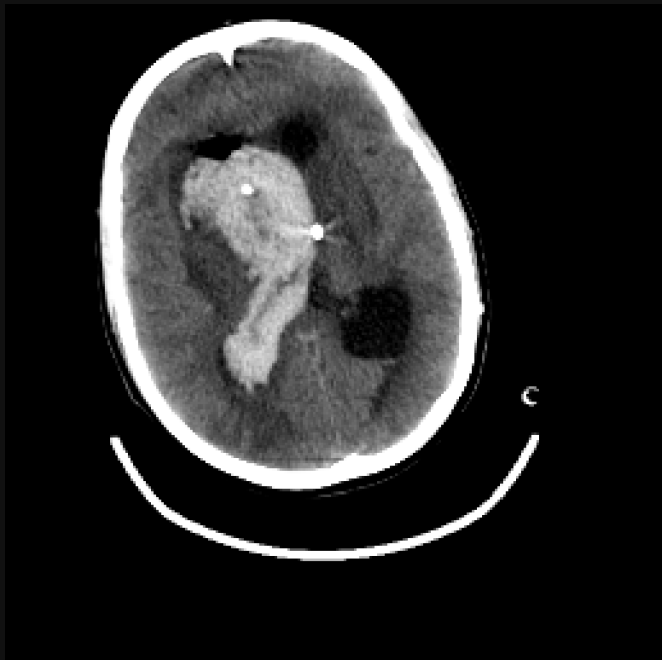

Axial (Center) Ground Truth



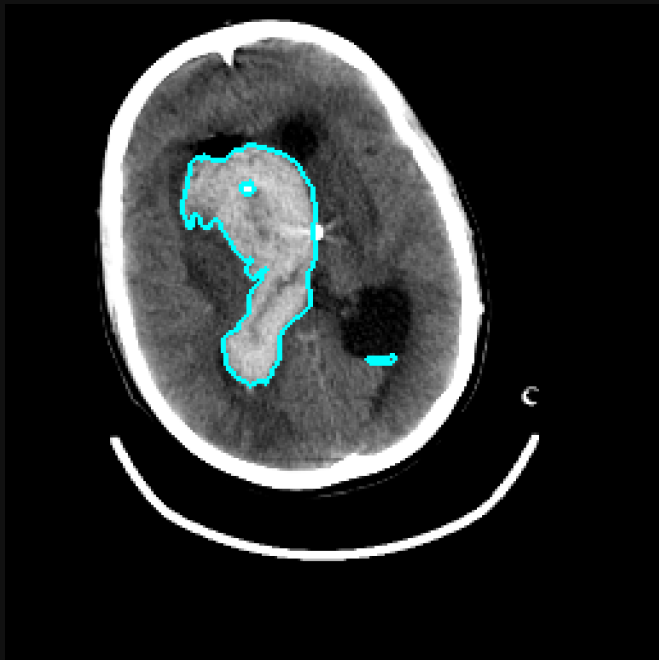

Axial (Center) Eval Composite



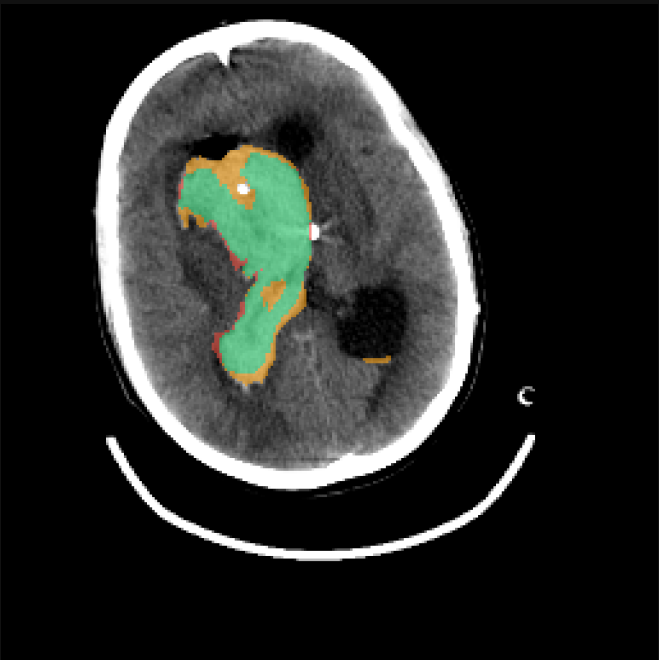

Axial (-3) Image



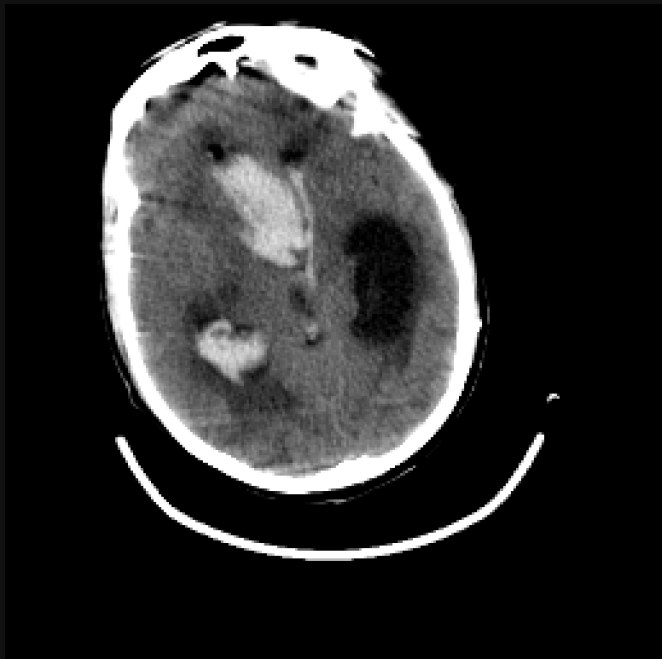

Axial (-3) Ground Truth



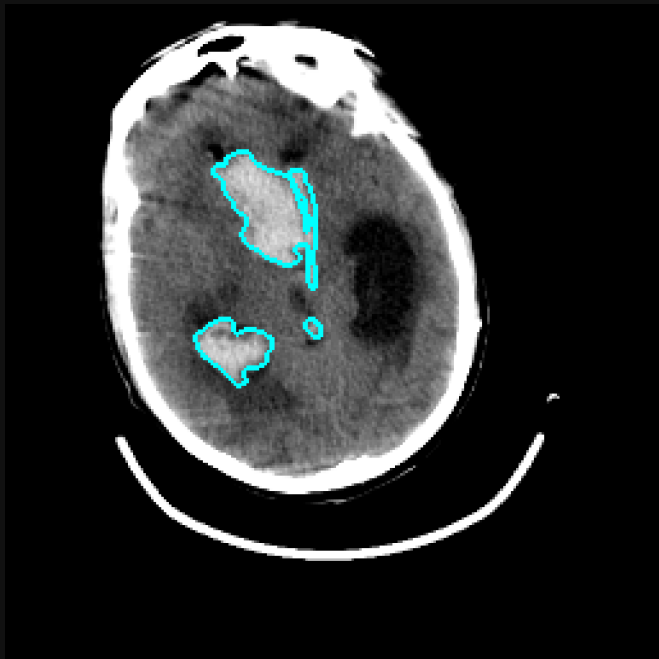

Axial (-3) Eval Composite

