Axial (+3) Image



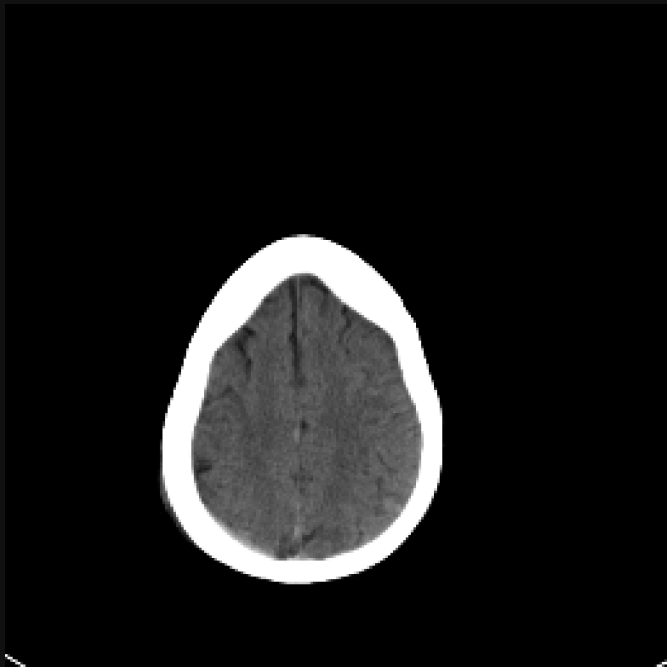

Axial (+3) Ground Truth



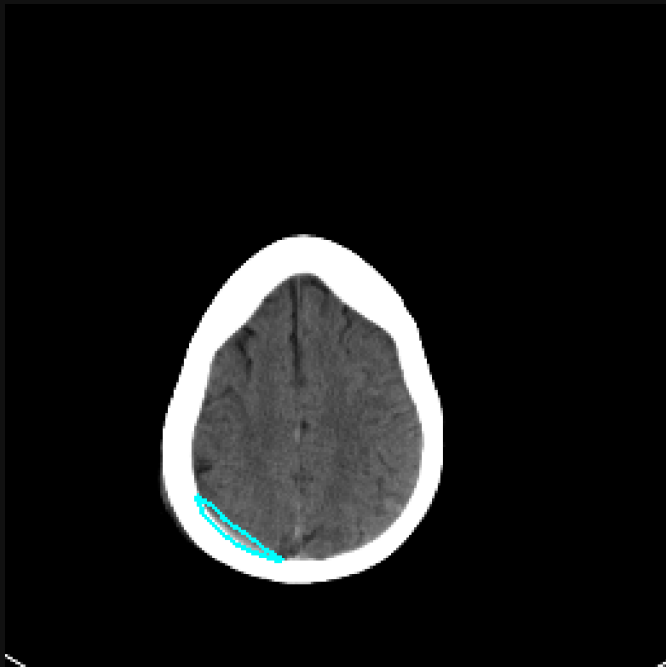

Axial (+3) Eval Composite



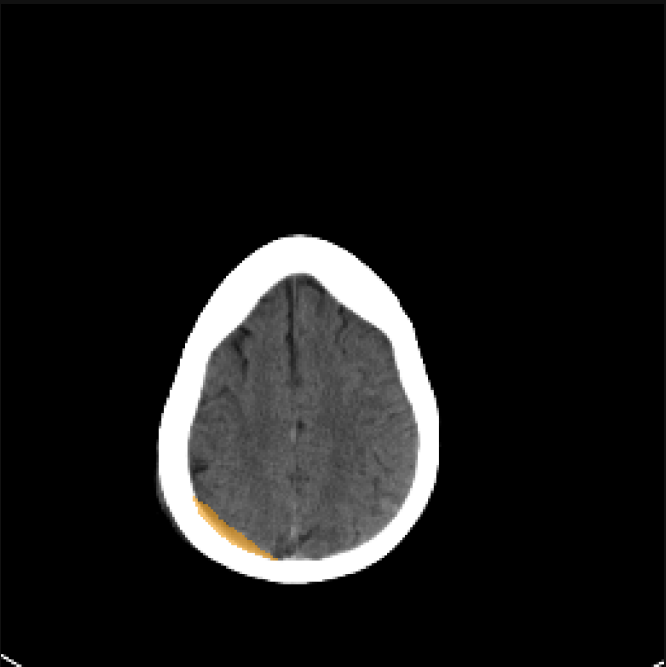

Patient: BHSD_0098
Dice: 0.4267 | IoU: 0.2712
Prec: 0.5270 | Rec: 0.3584 | Spec: 0.9998
TP:848 FP:761 FN:1518 TN:4191177

GT Vol: 18.48 mL | Pred Vol: 12.57 mL
RVD: -32.0%
HD95: 48.23 mm | ASSD: 22.95 mm

Lesions GT/Pred: 1/4
Lesion Sens/Prec: 1.00/0.25

Optimal Thresh: 0.40 (Dice 0.4301)

Diagnosis:
Severe under-segmentation; missed significant hemorrhage volume.
Boundary distance is large (HD95=48.2mm), indicating localized regions of
substantial under-segment even where bulk overlap looks fine.

True Positive
False Positive
False Negative
Ground Truth

Axial (Center) Image



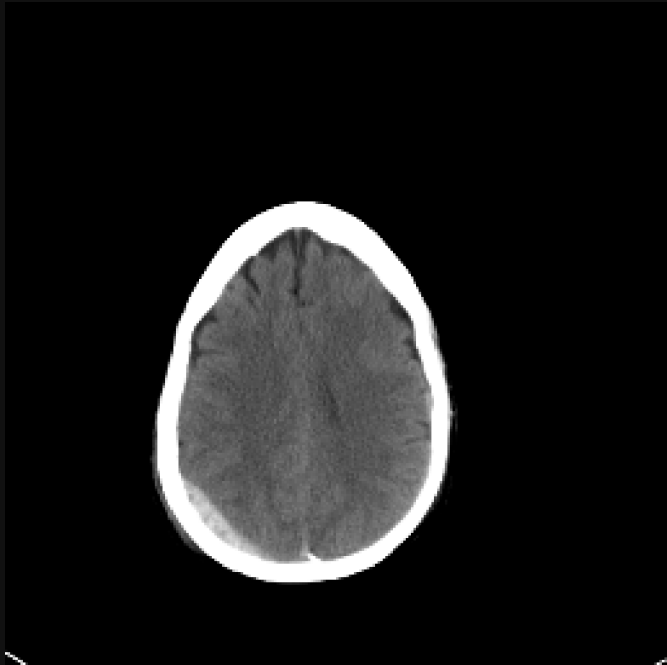

Axial (Center) Ground Truth



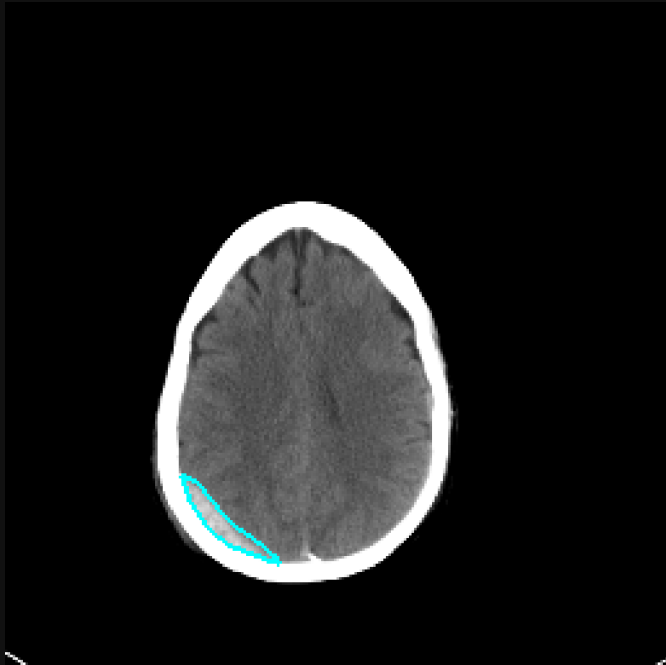

Axial (Center) Eval Composite



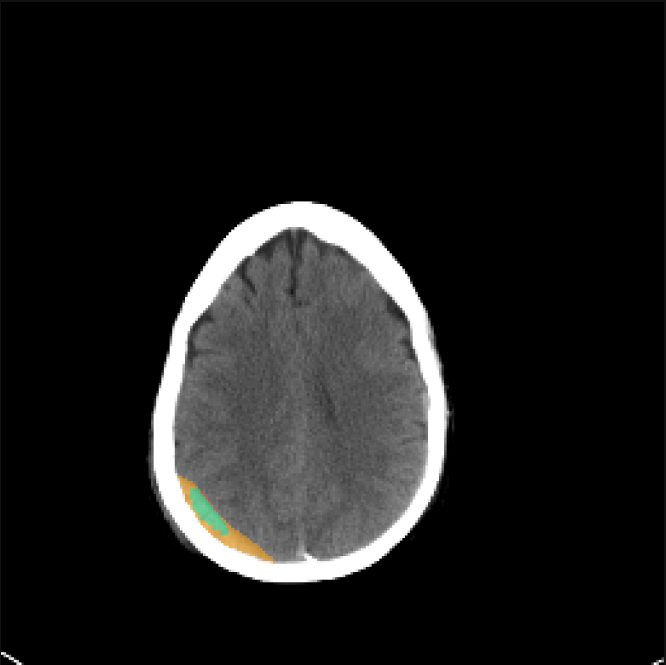

Axial (-3) Image



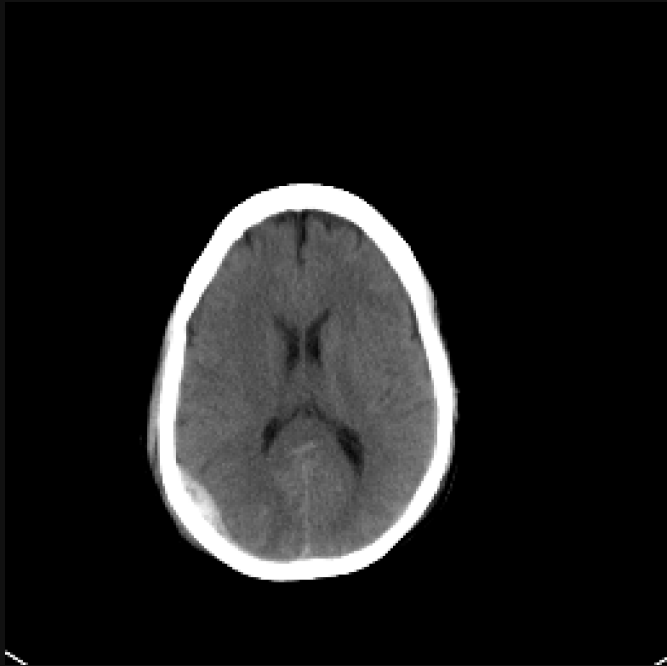

Axial (-3) Ground Truth



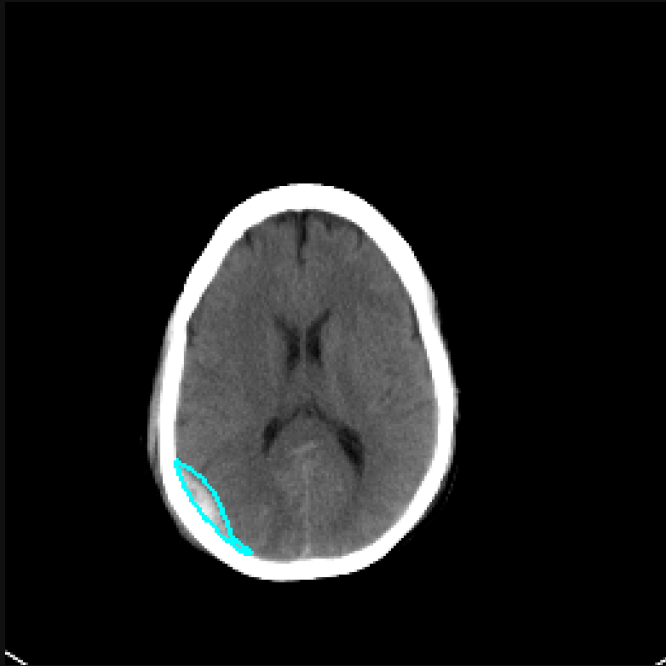

Axial (-3) Eval Composite

